

RADIOLOGY

Dr.khaled Teama



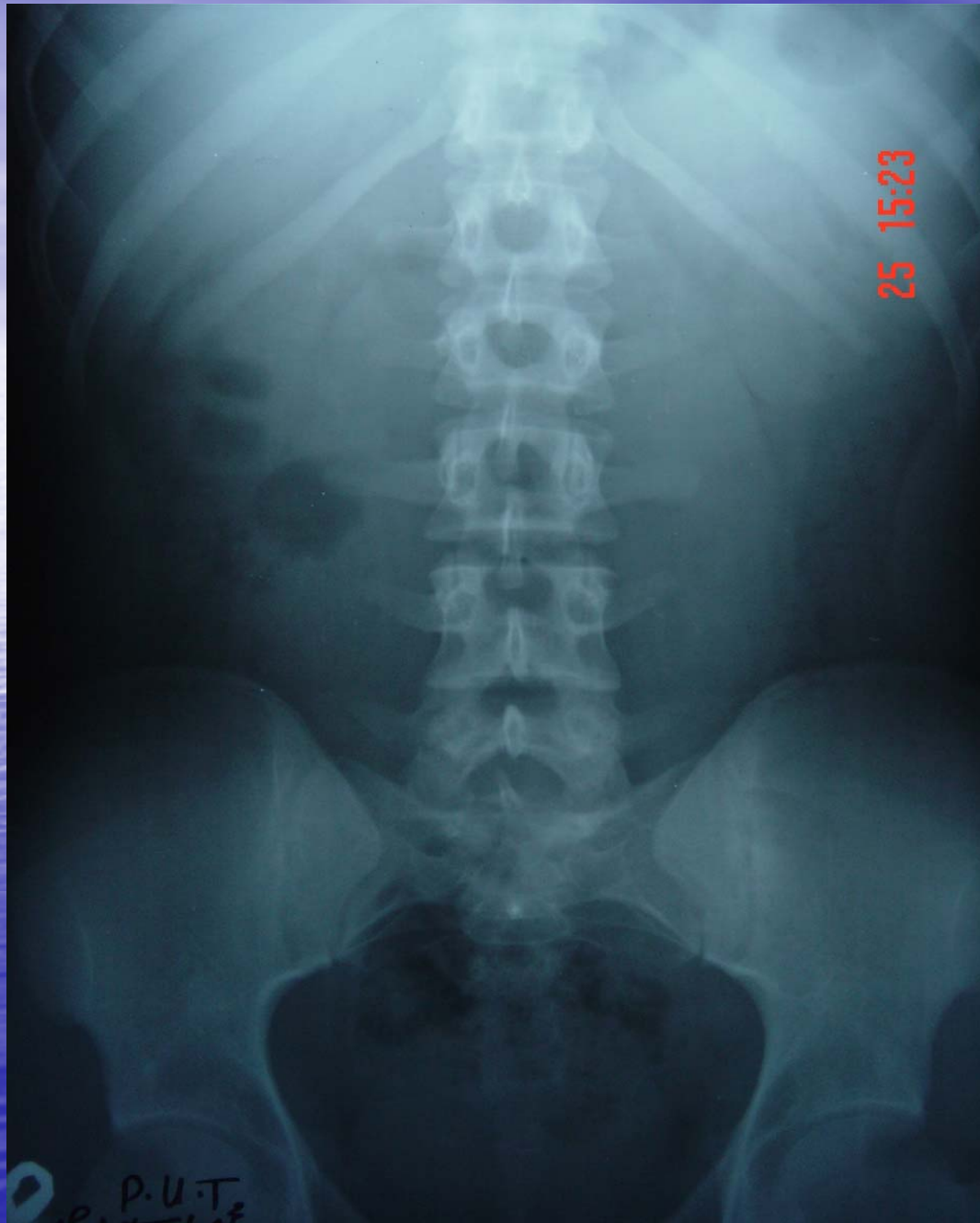

- renal shadow
- Bony course of the ureter
- counting
- ROS
- Abnormal calcification
- Psoas shadow
- Spina bifida.
- Bone metastasis
- Old fractures
- Disc lesions
- Abnormalities of vertebral column











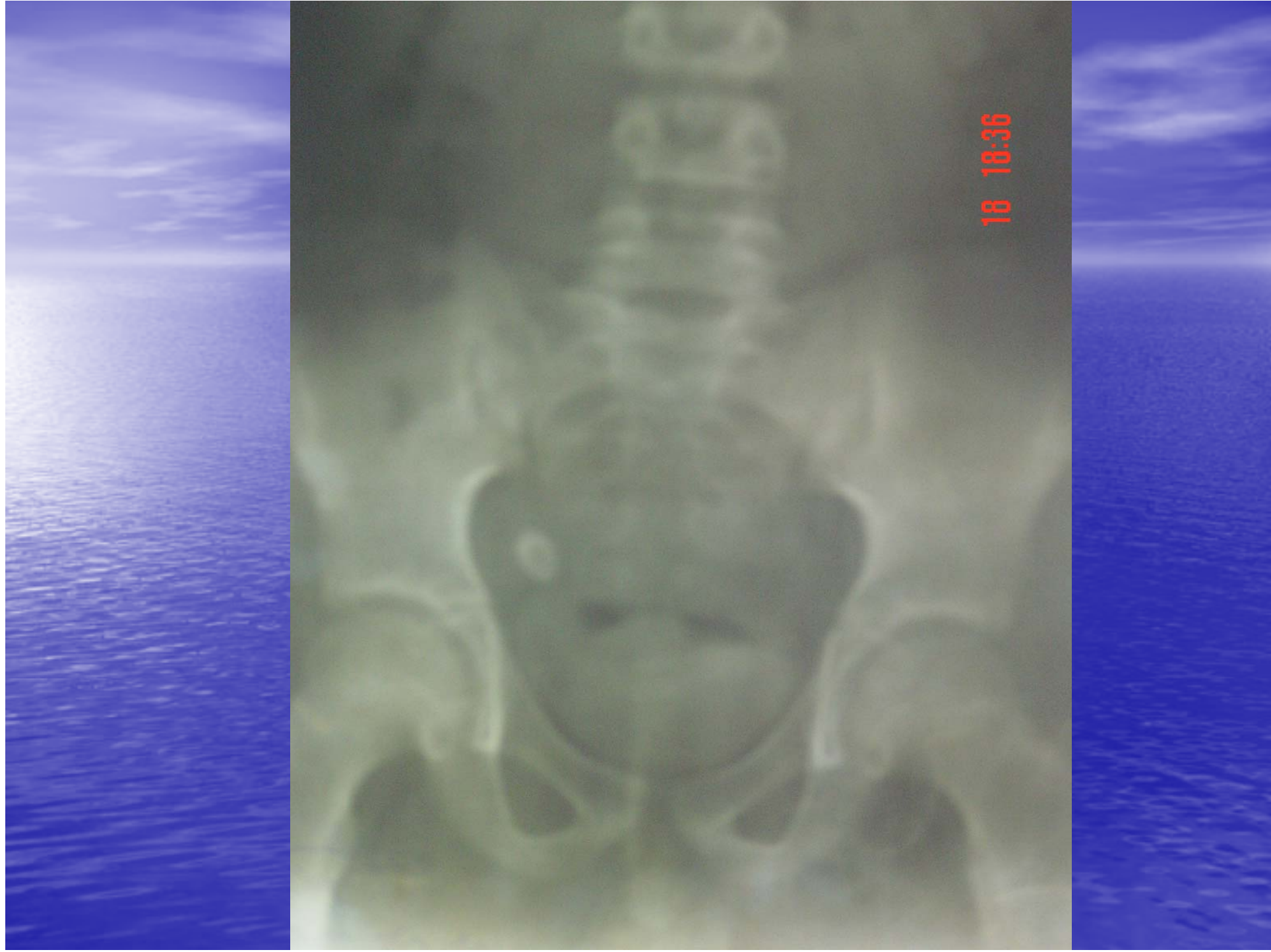

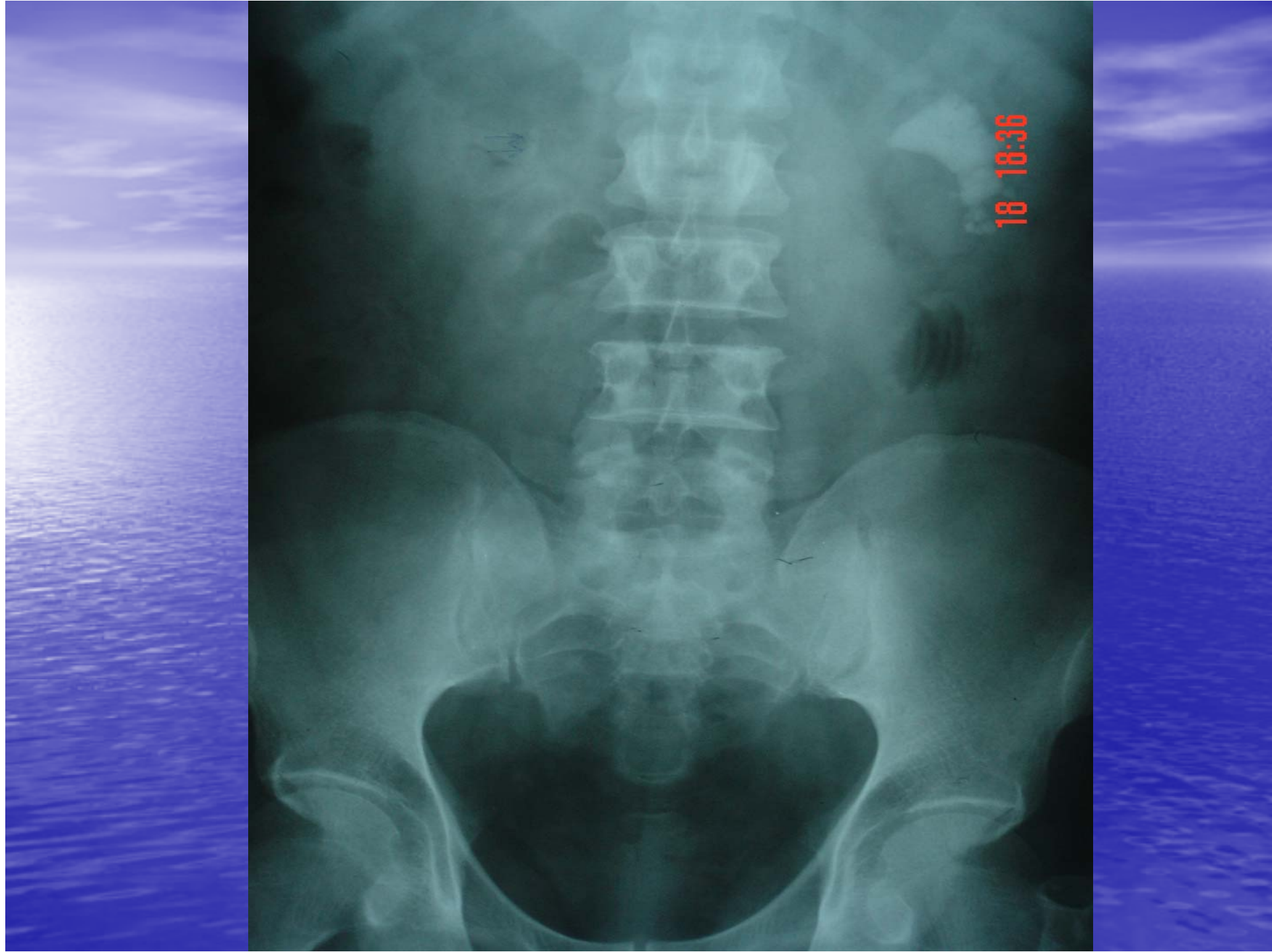

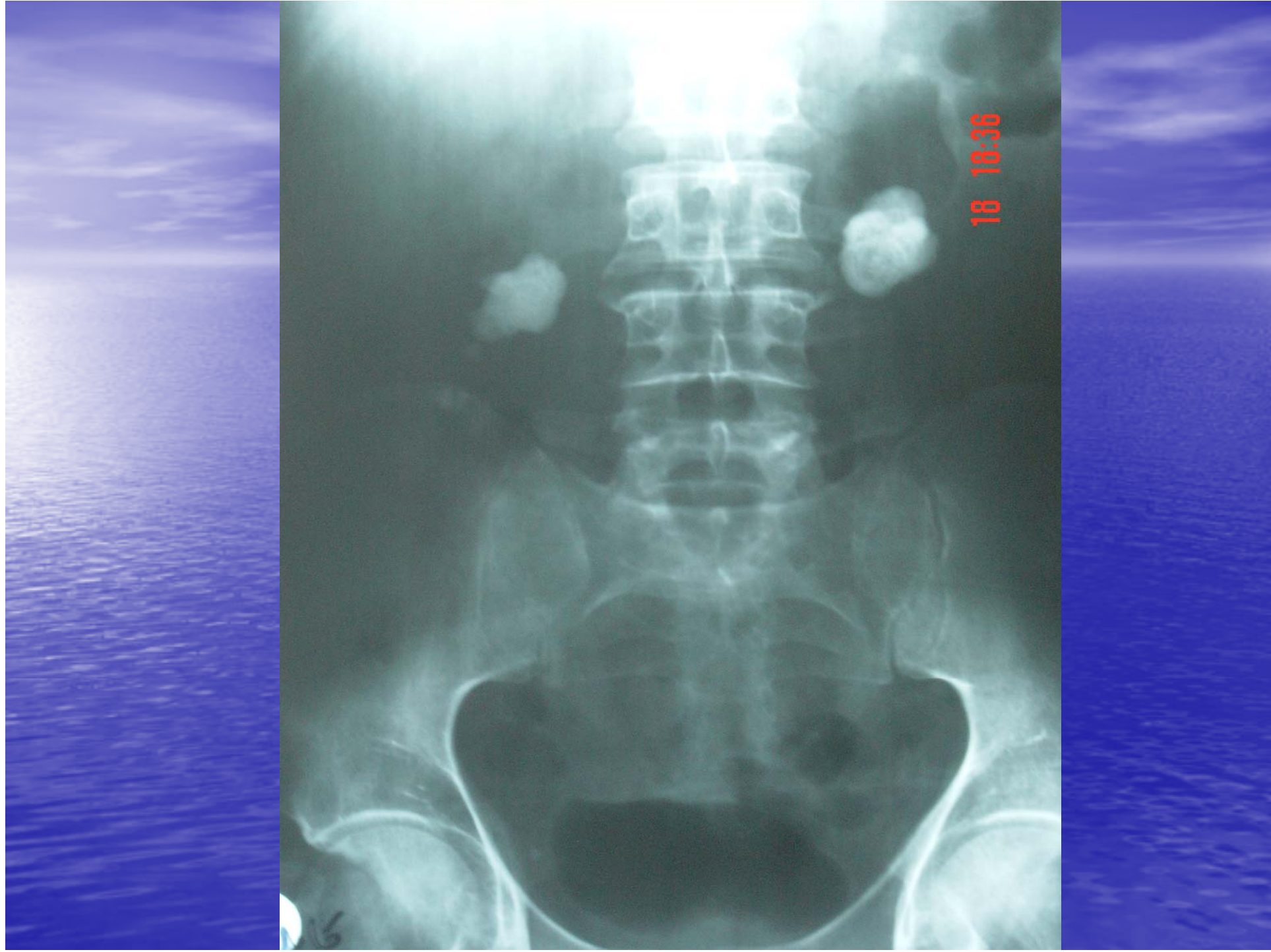

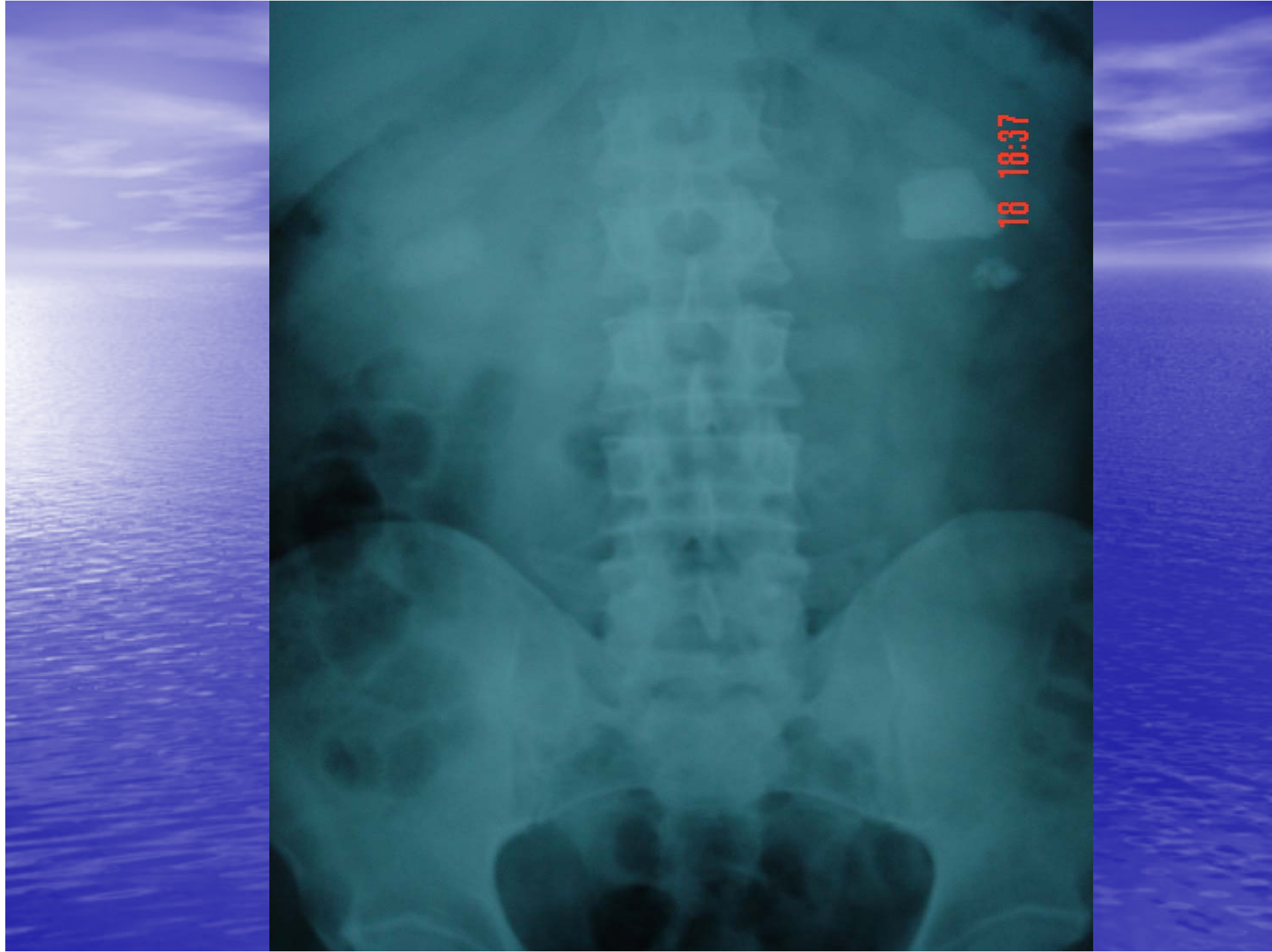

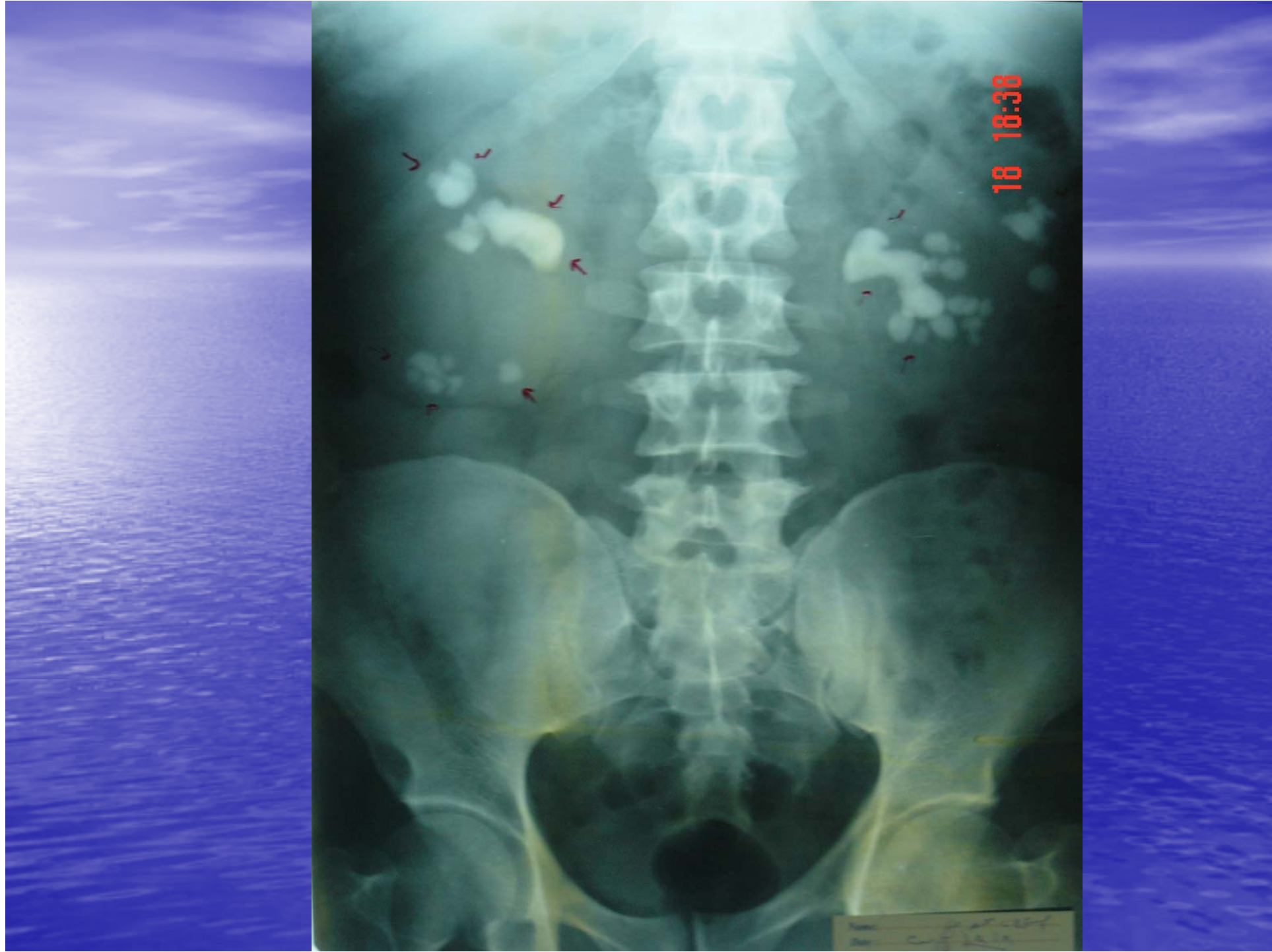

د. ف. ز. ا.
1-2003
P47

18 18:39



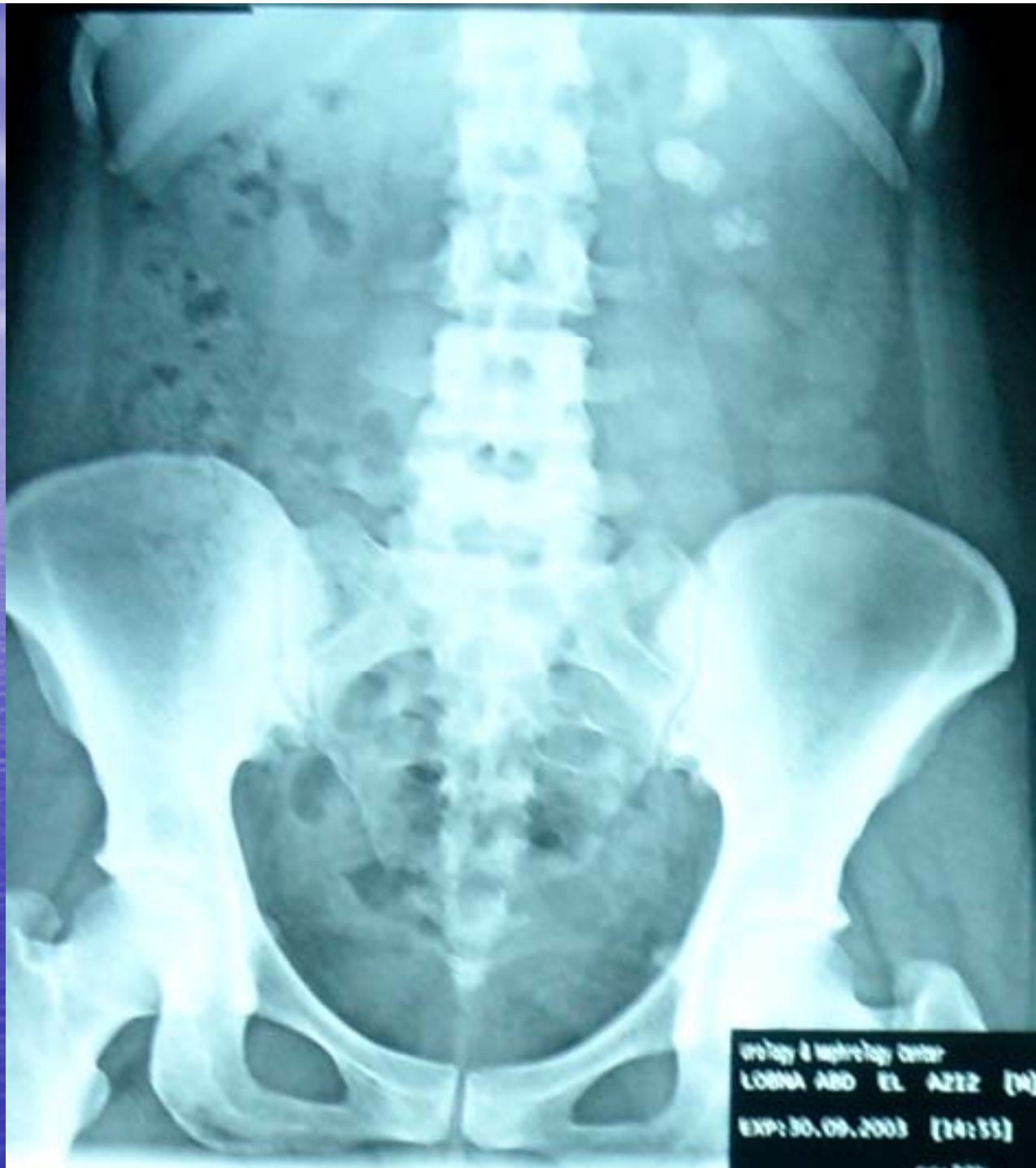

urology & nephrology center
LOHNA ABD EL AZIZ [14]
EXP: 30.09.2003 [14:53]

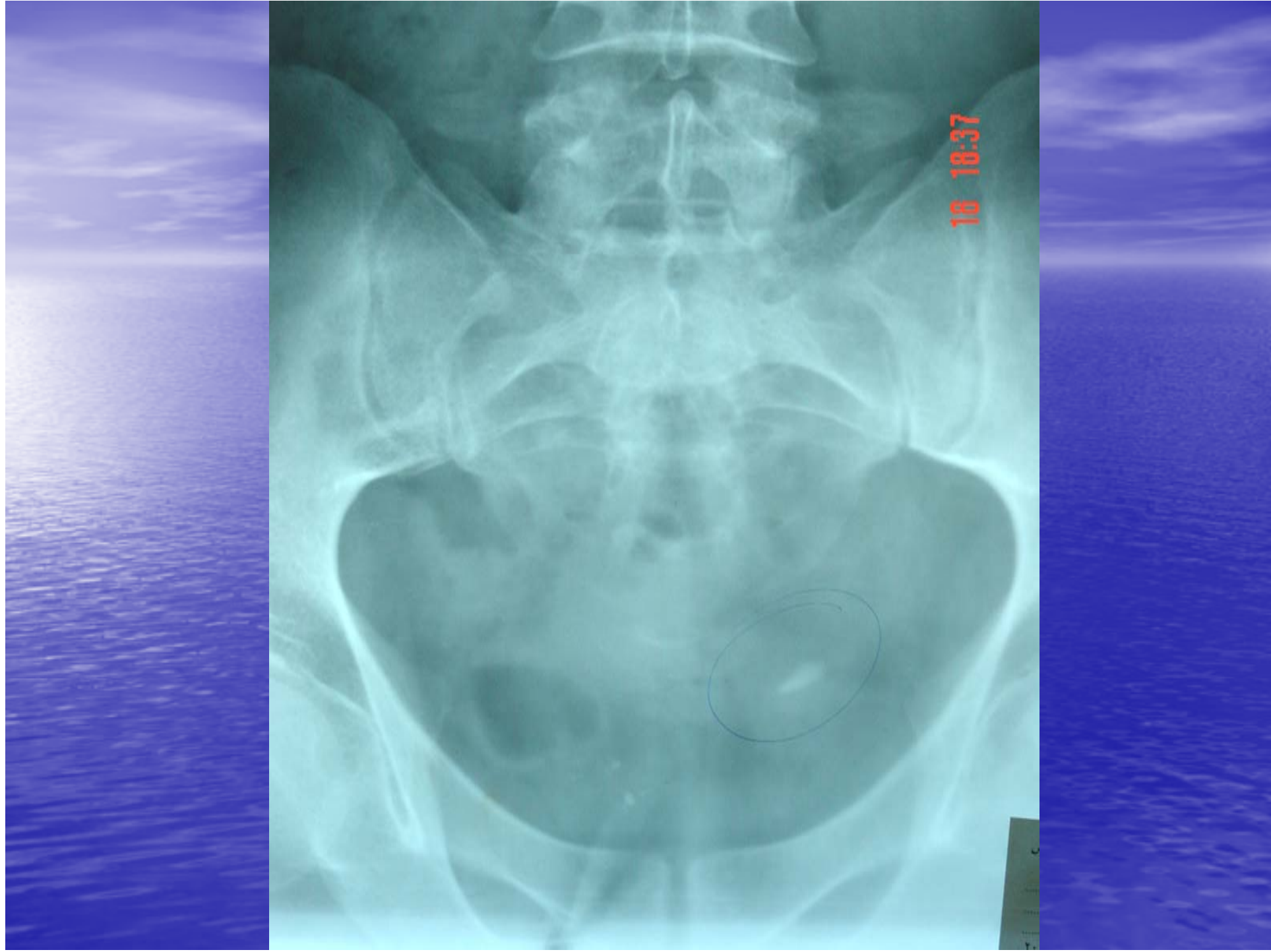

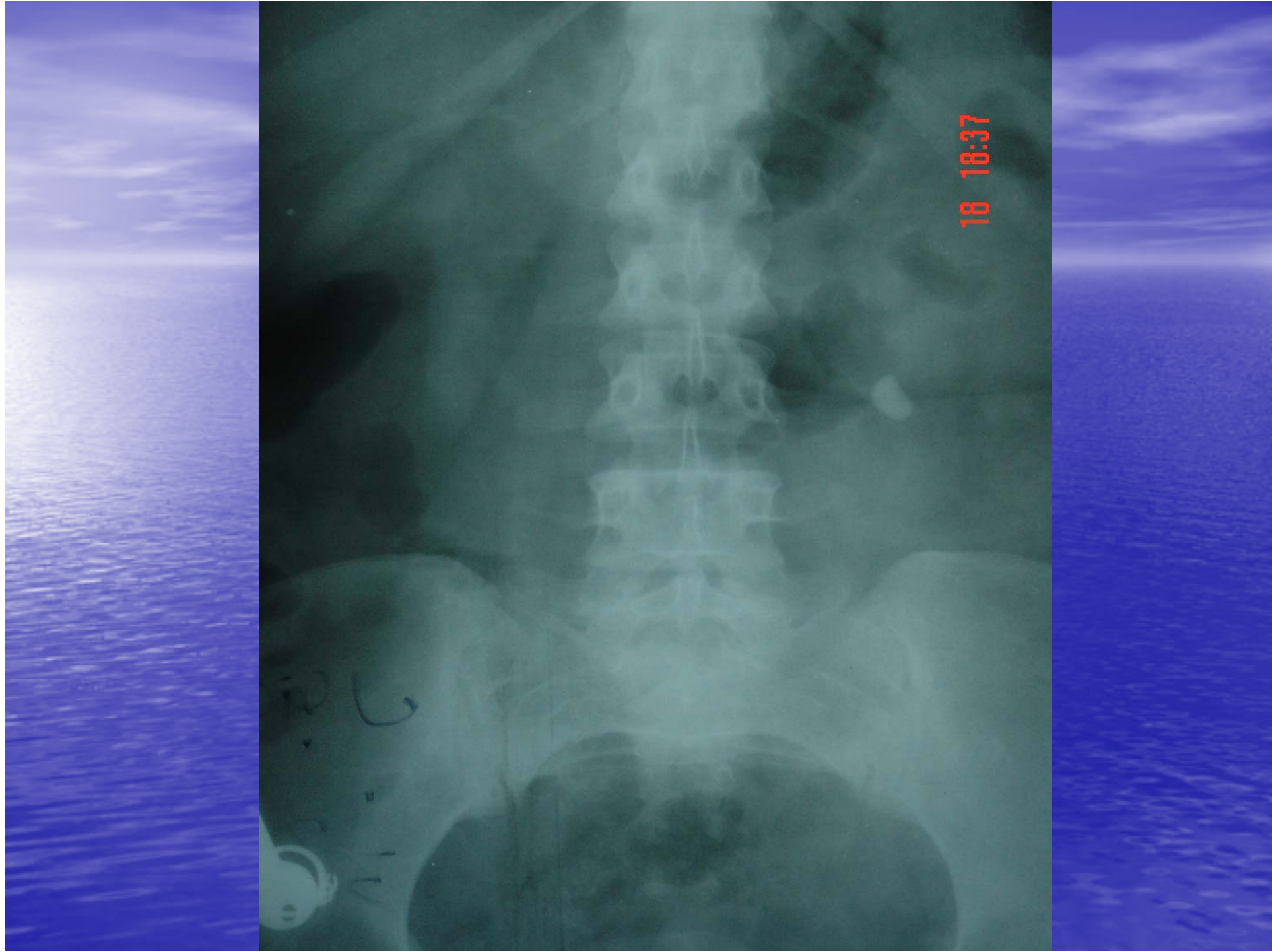

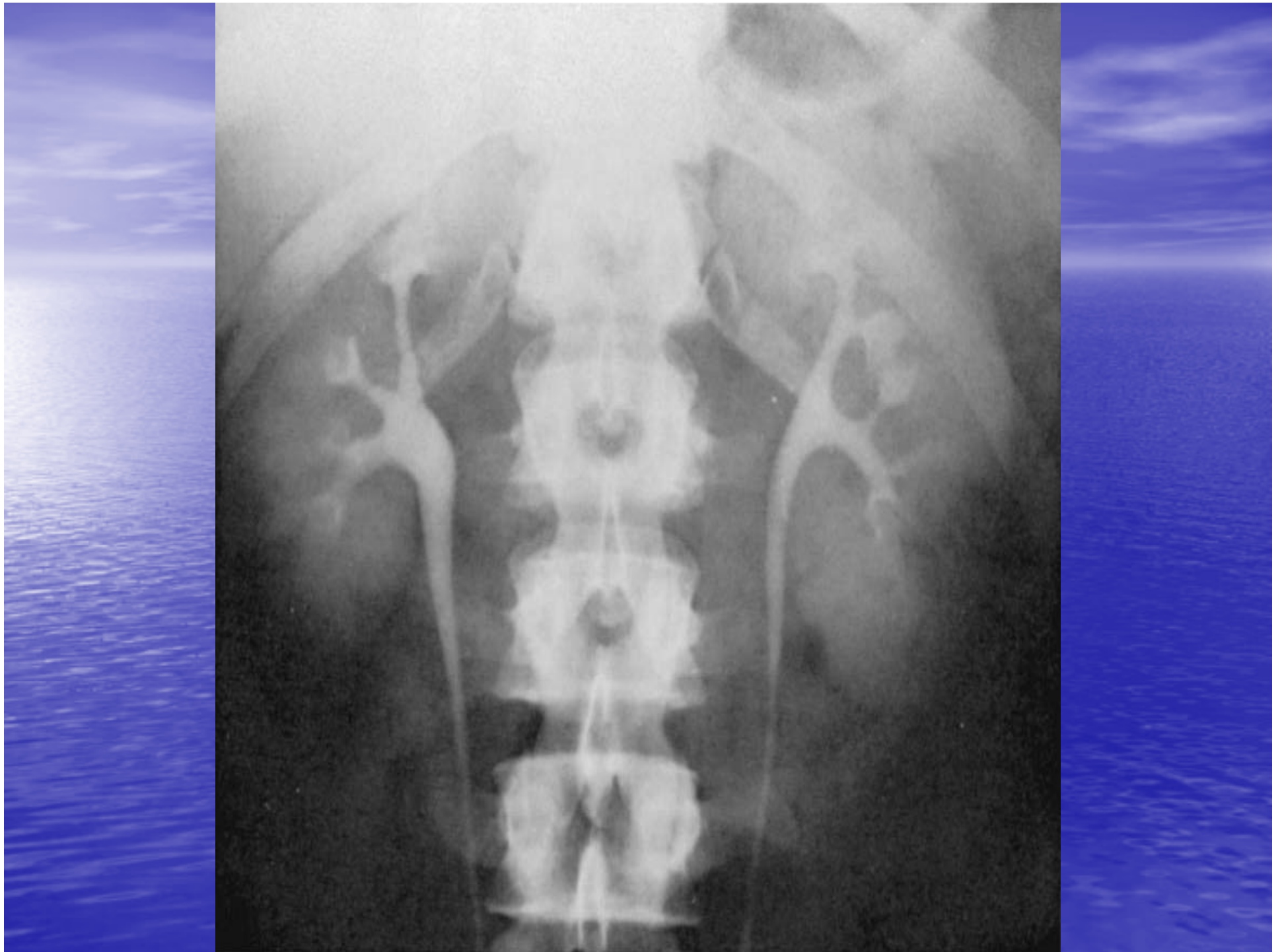

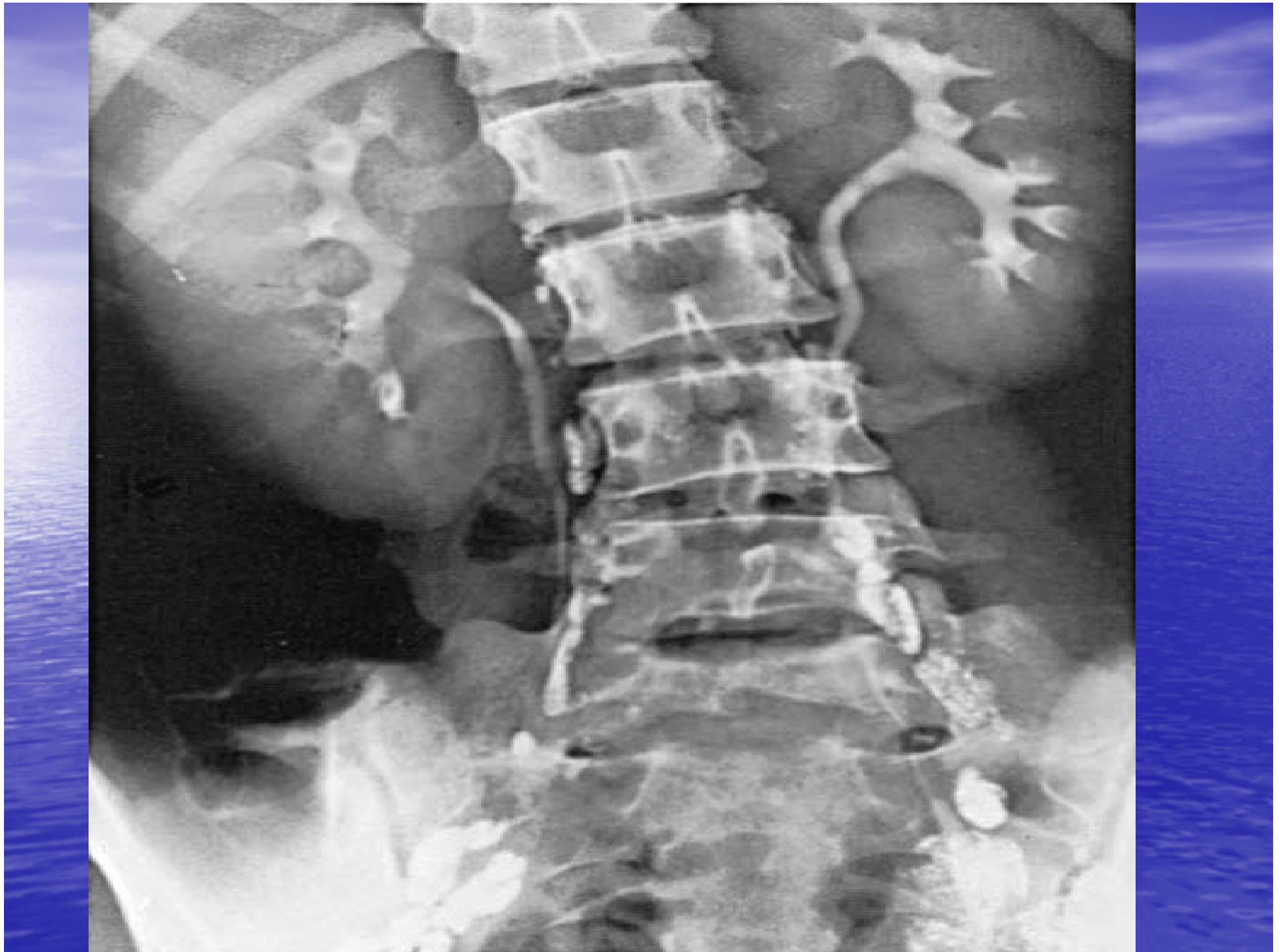

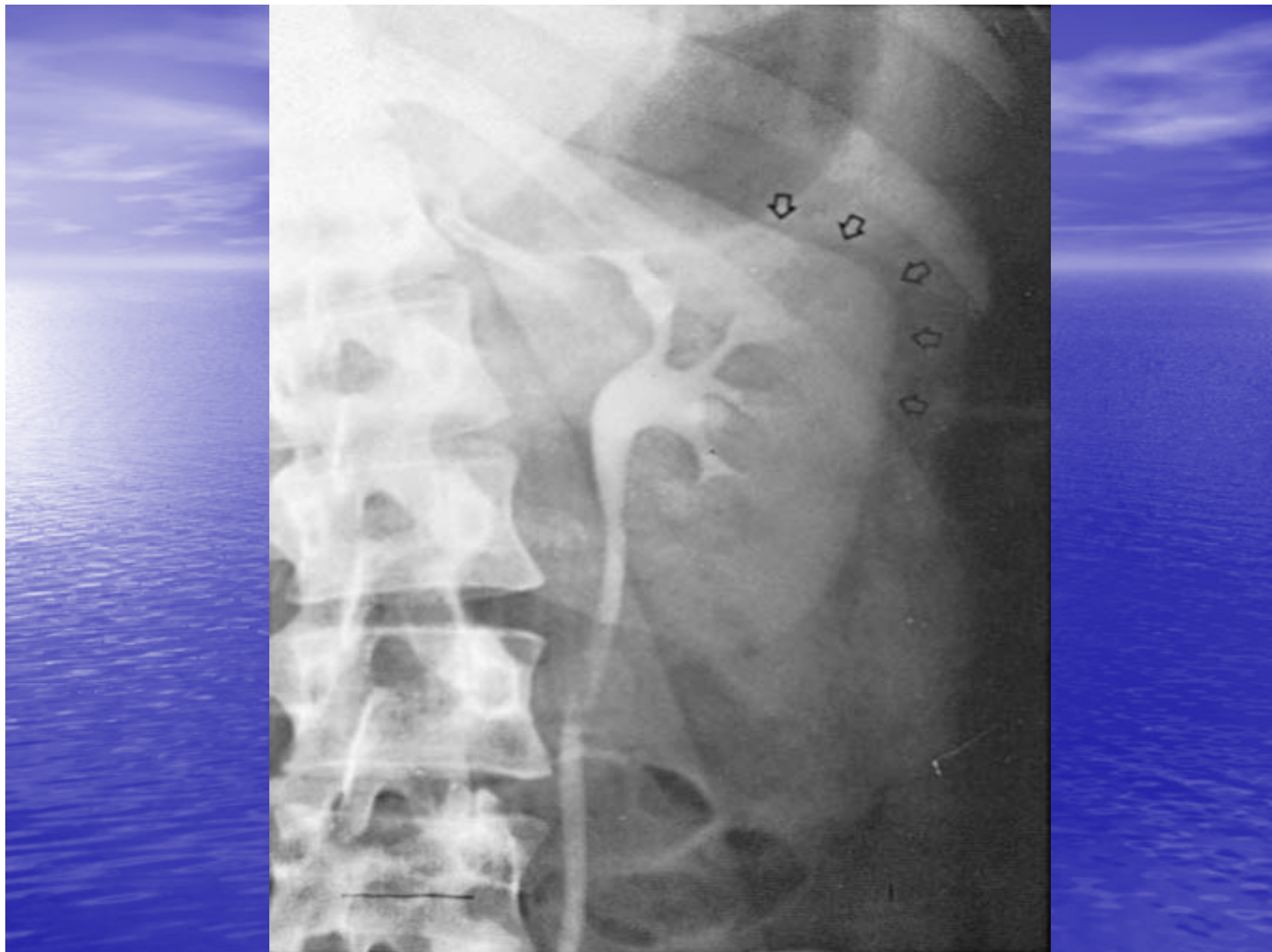

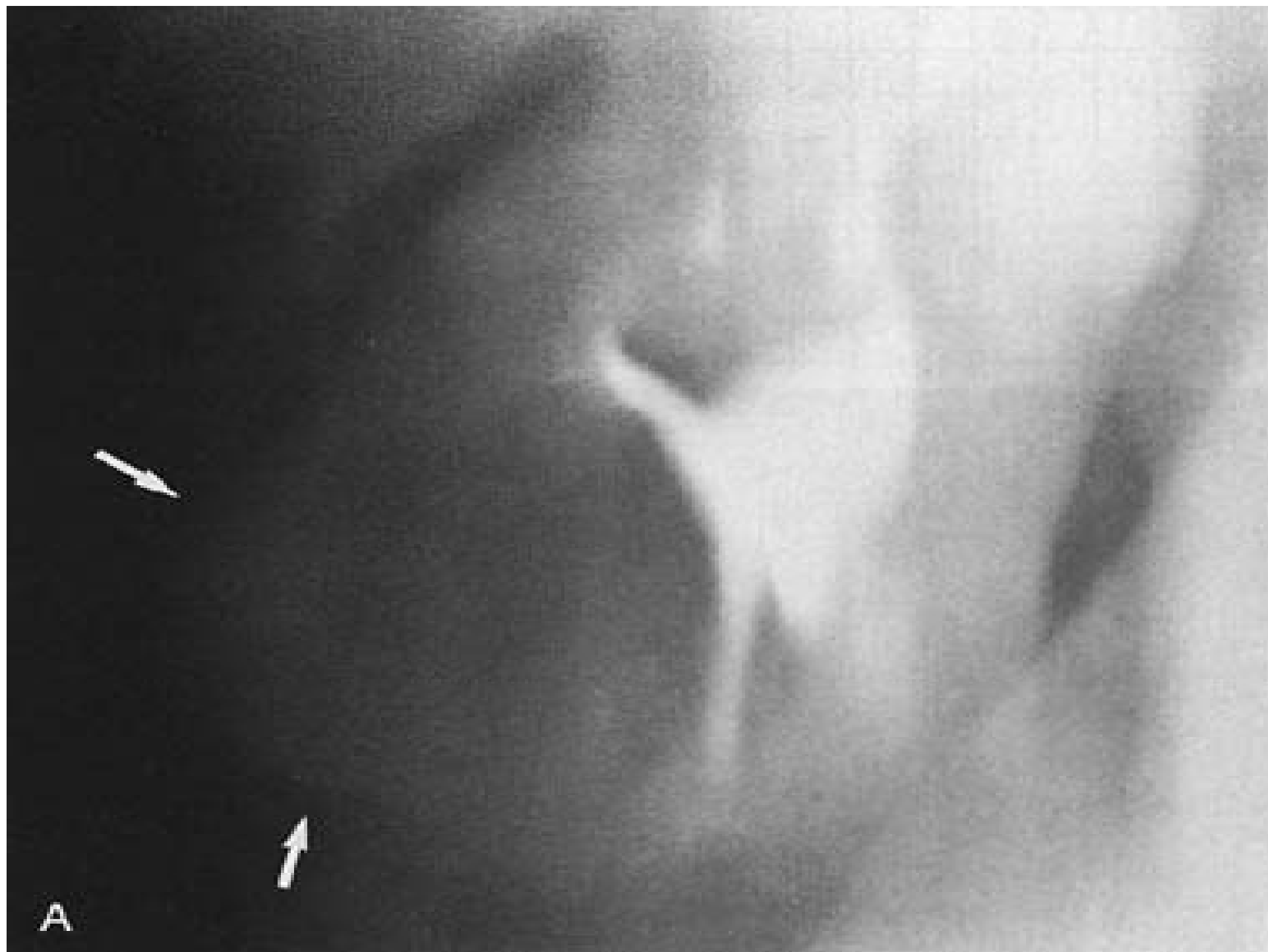

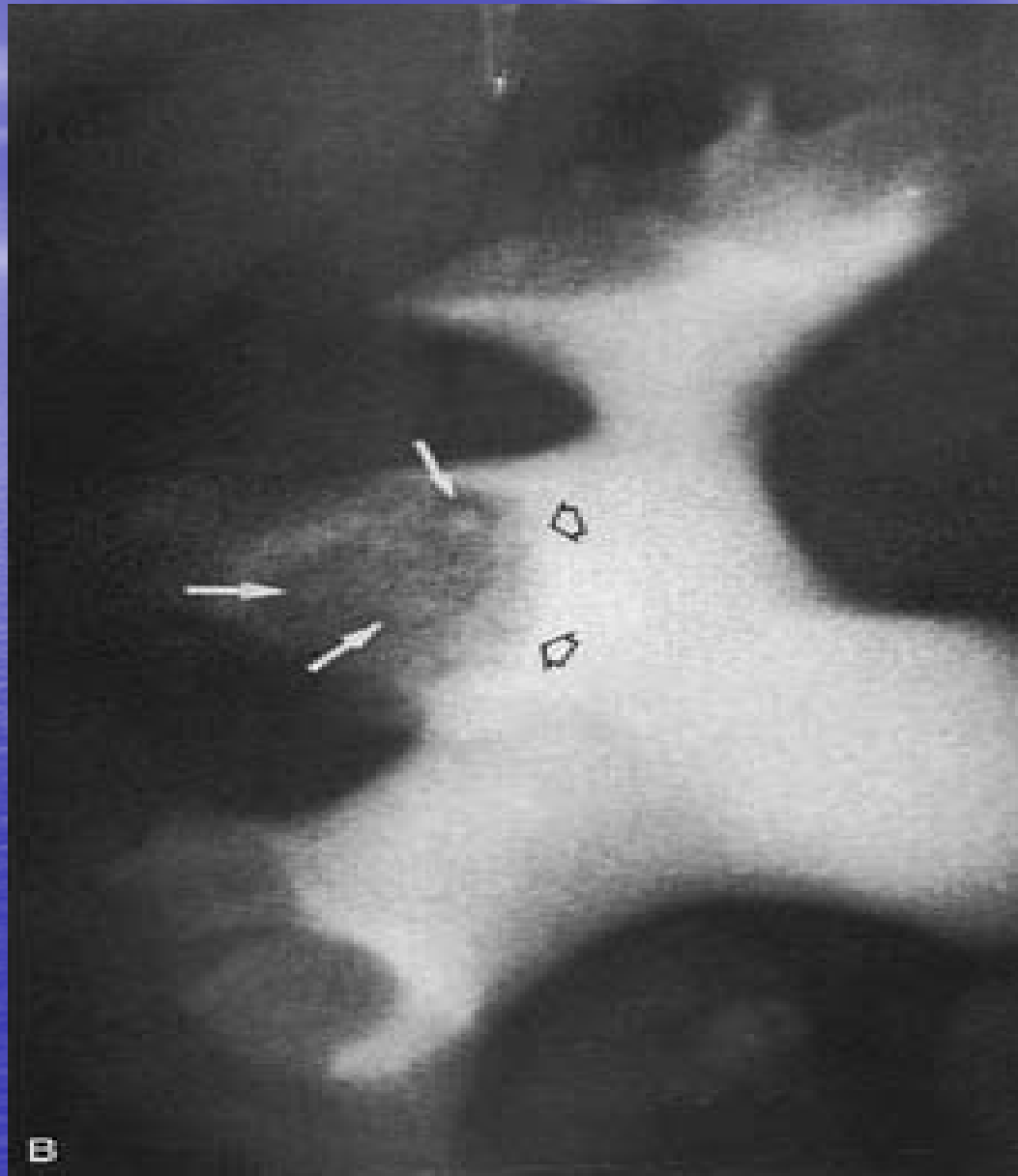

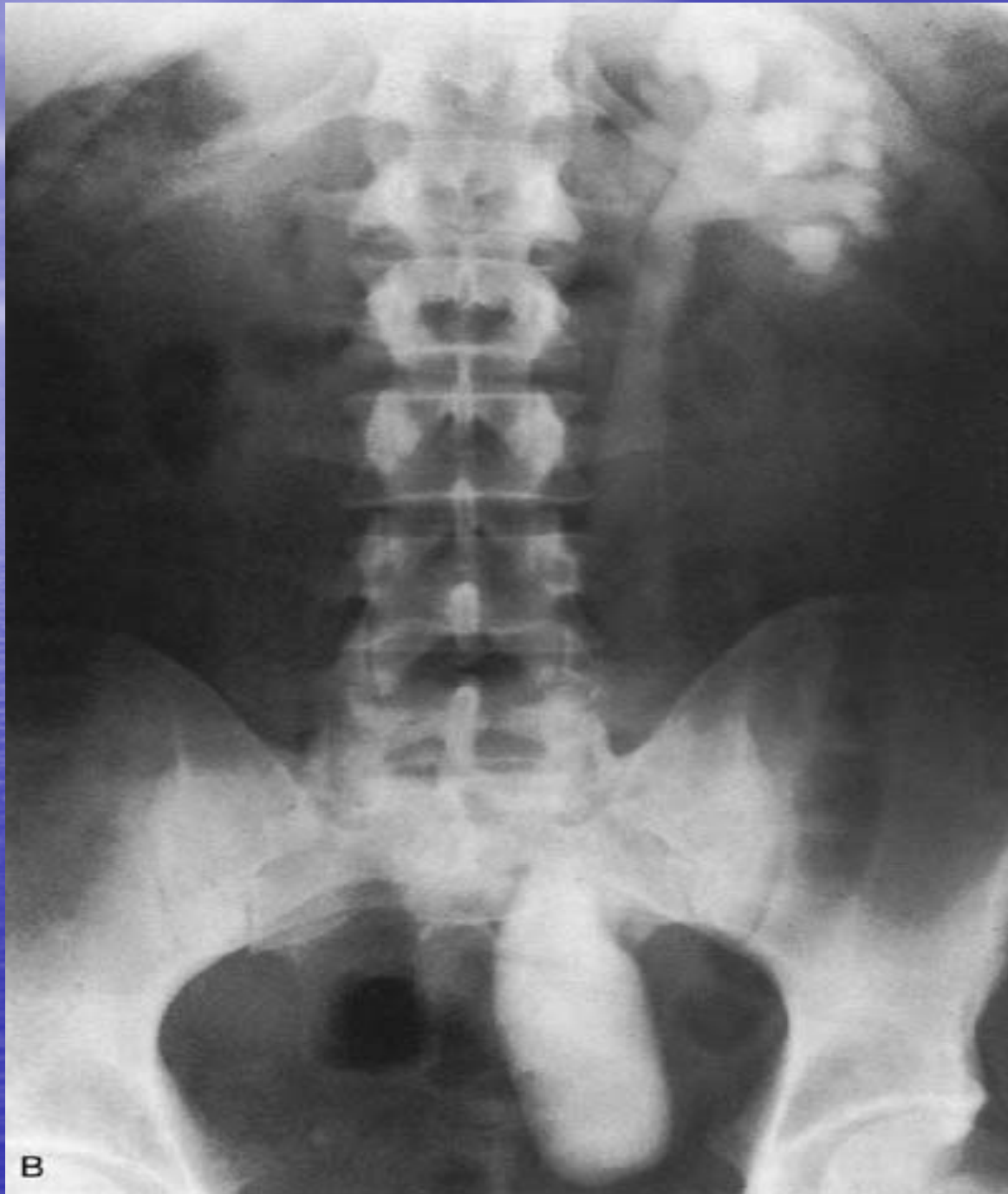

B

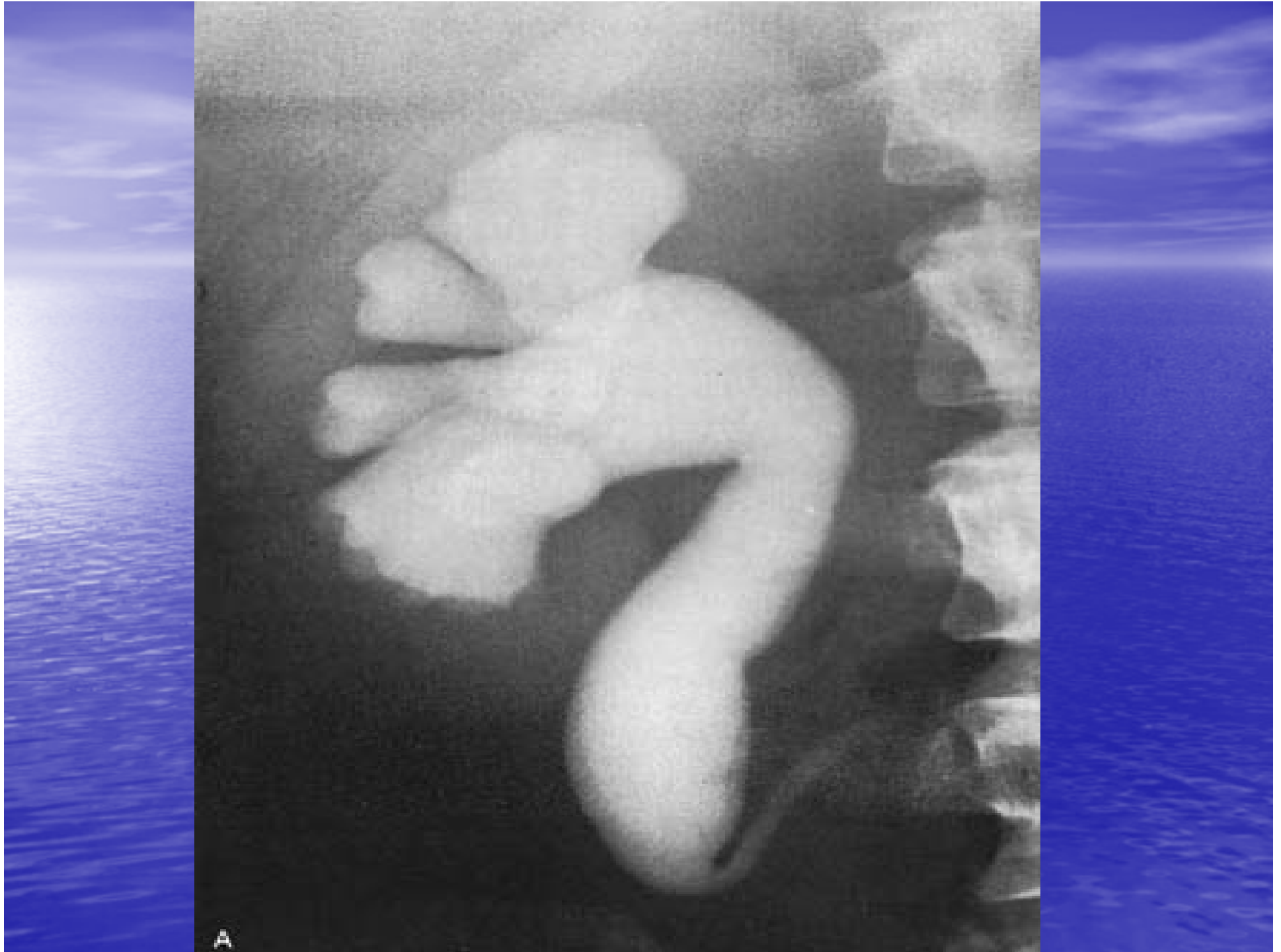

A

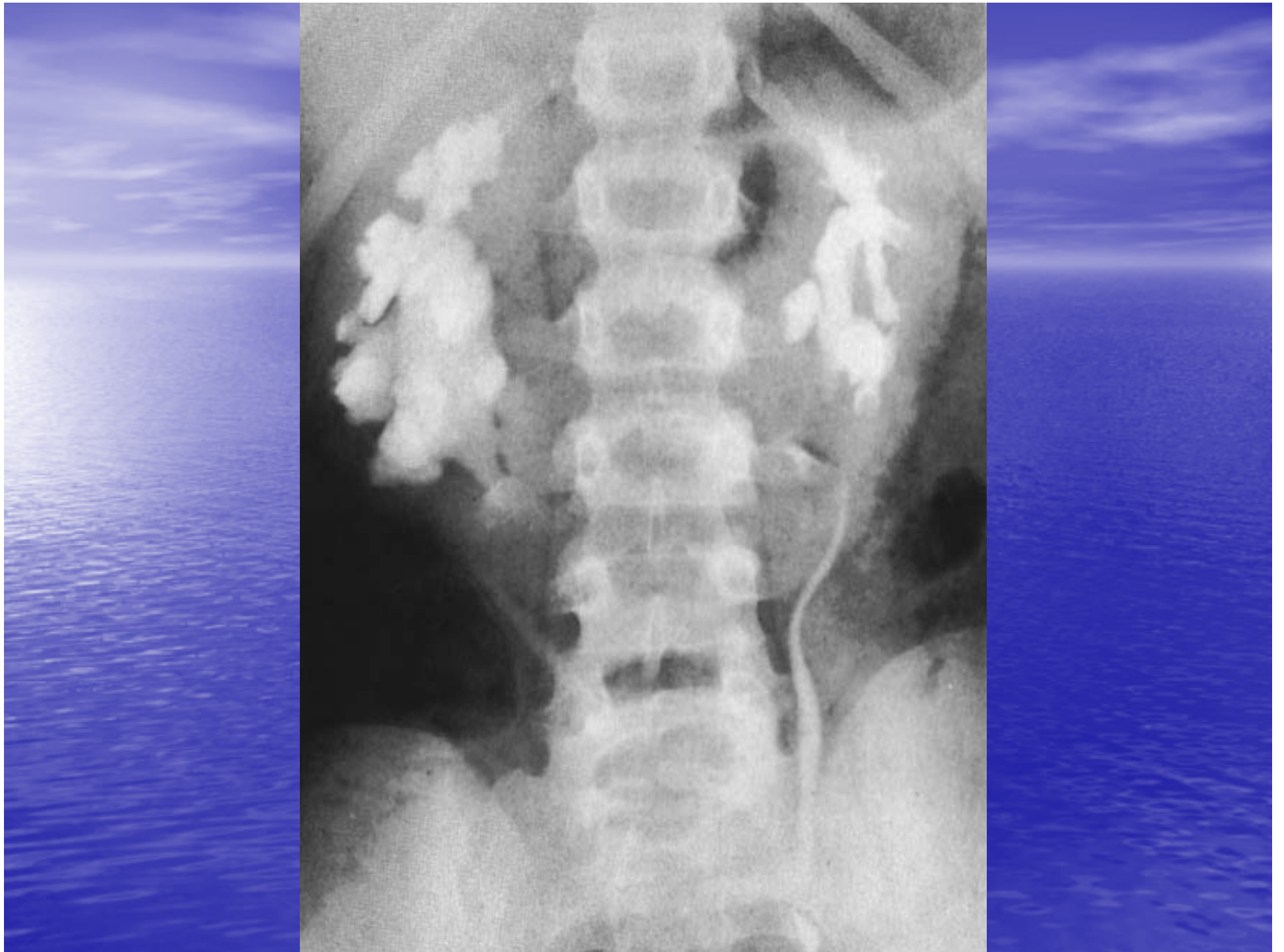

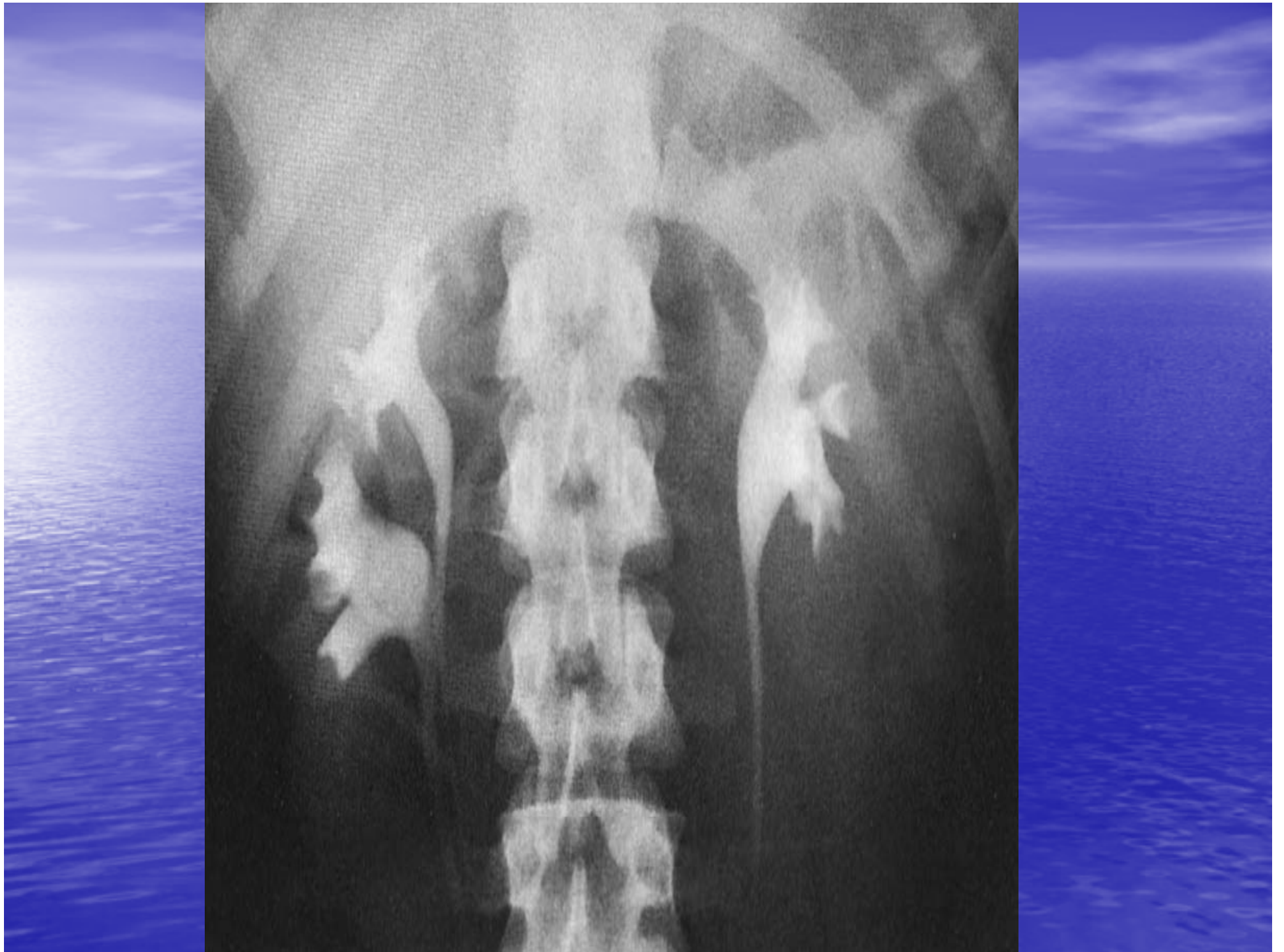

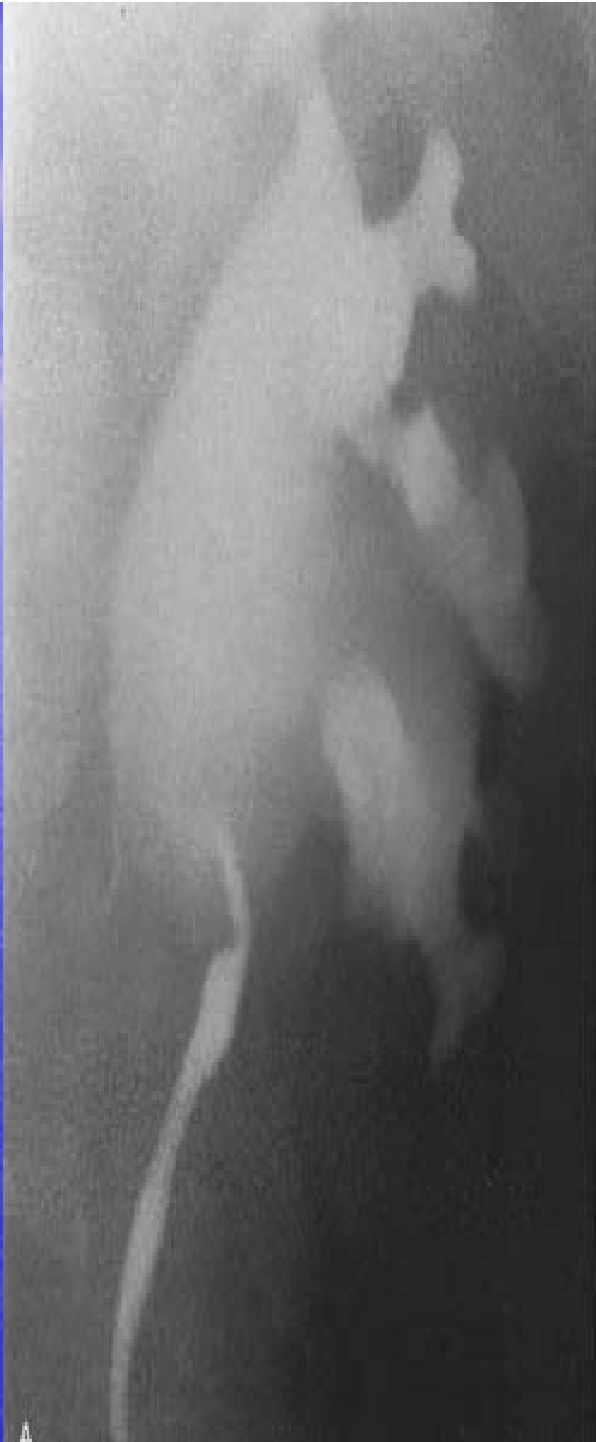

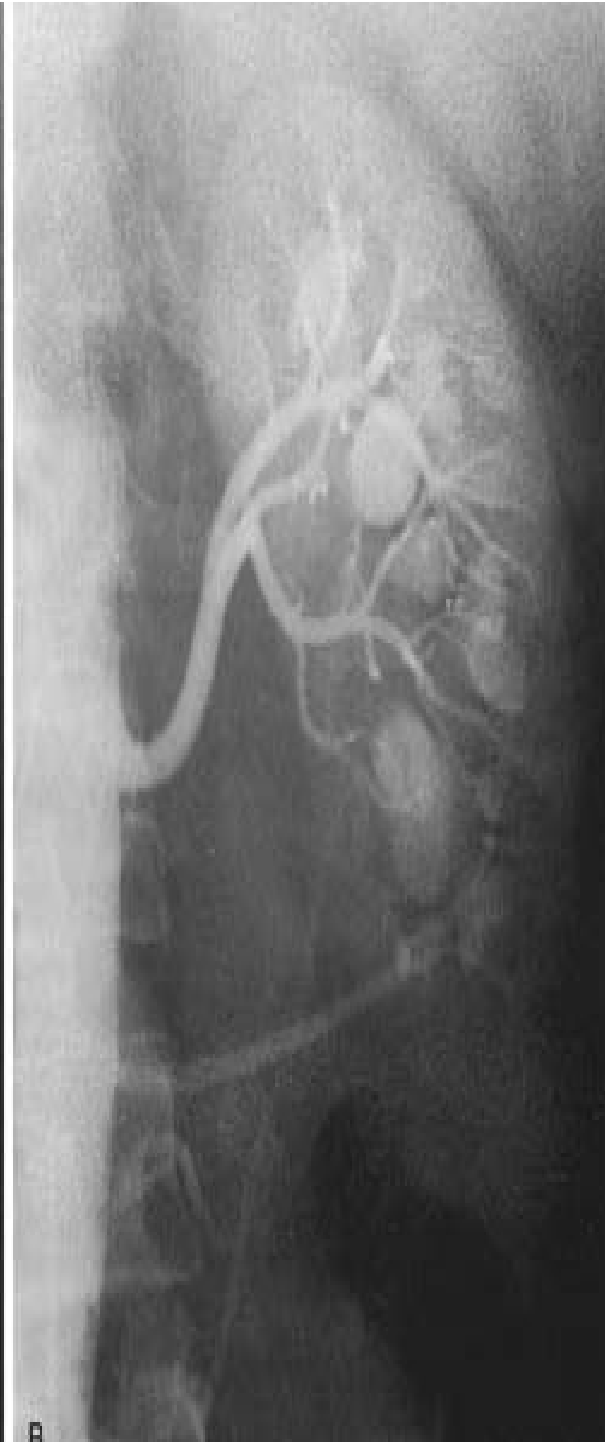

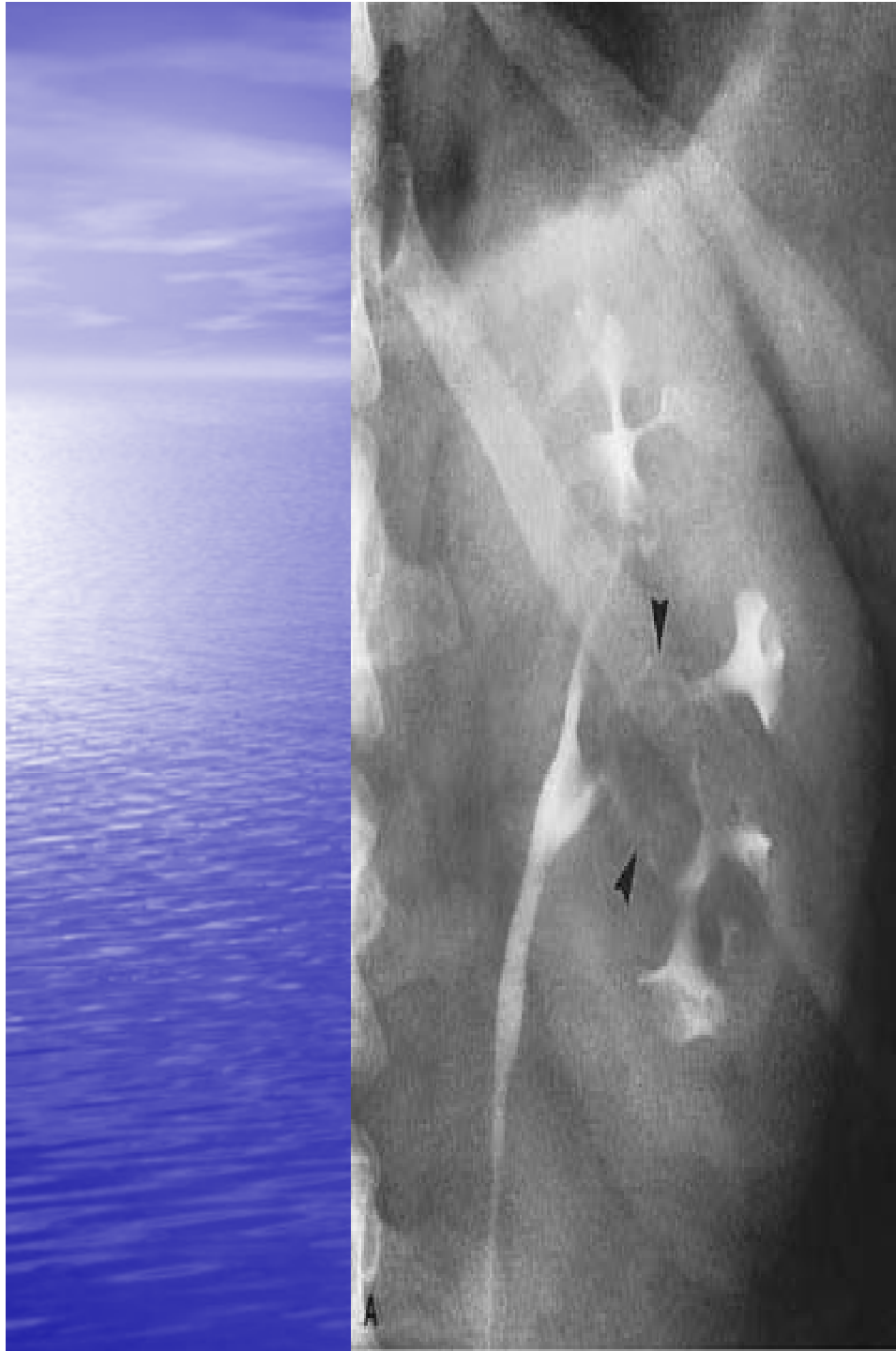

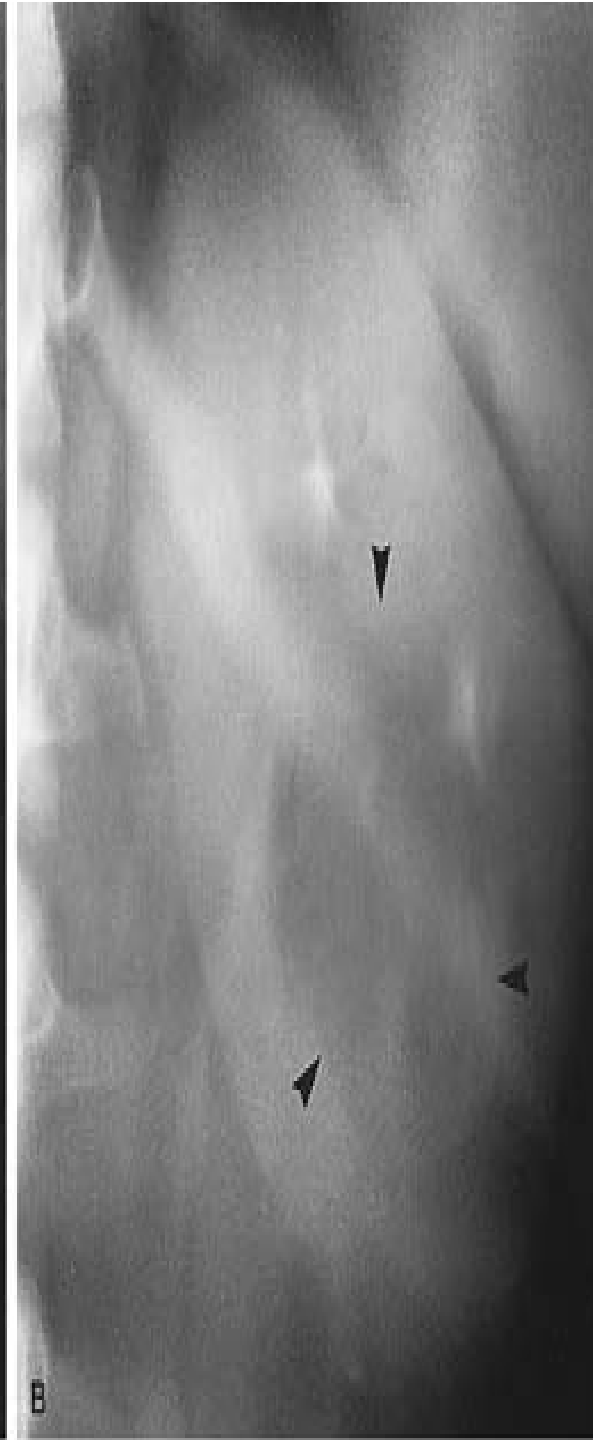

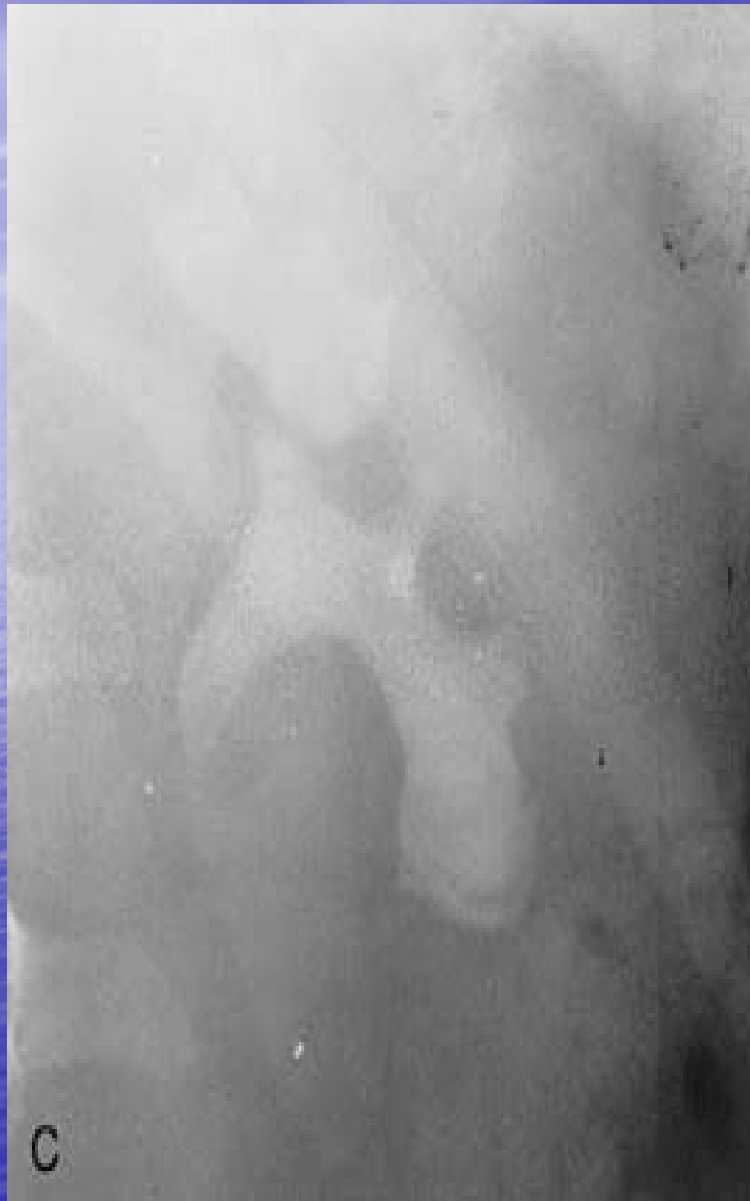

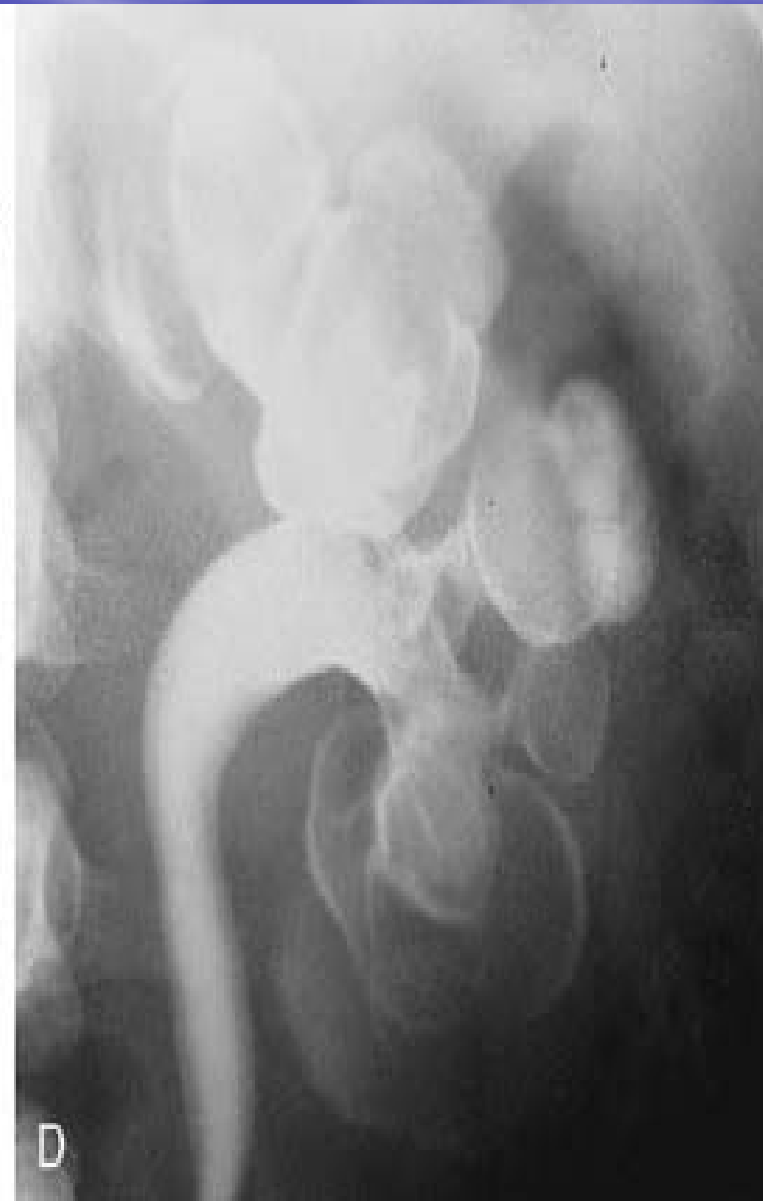

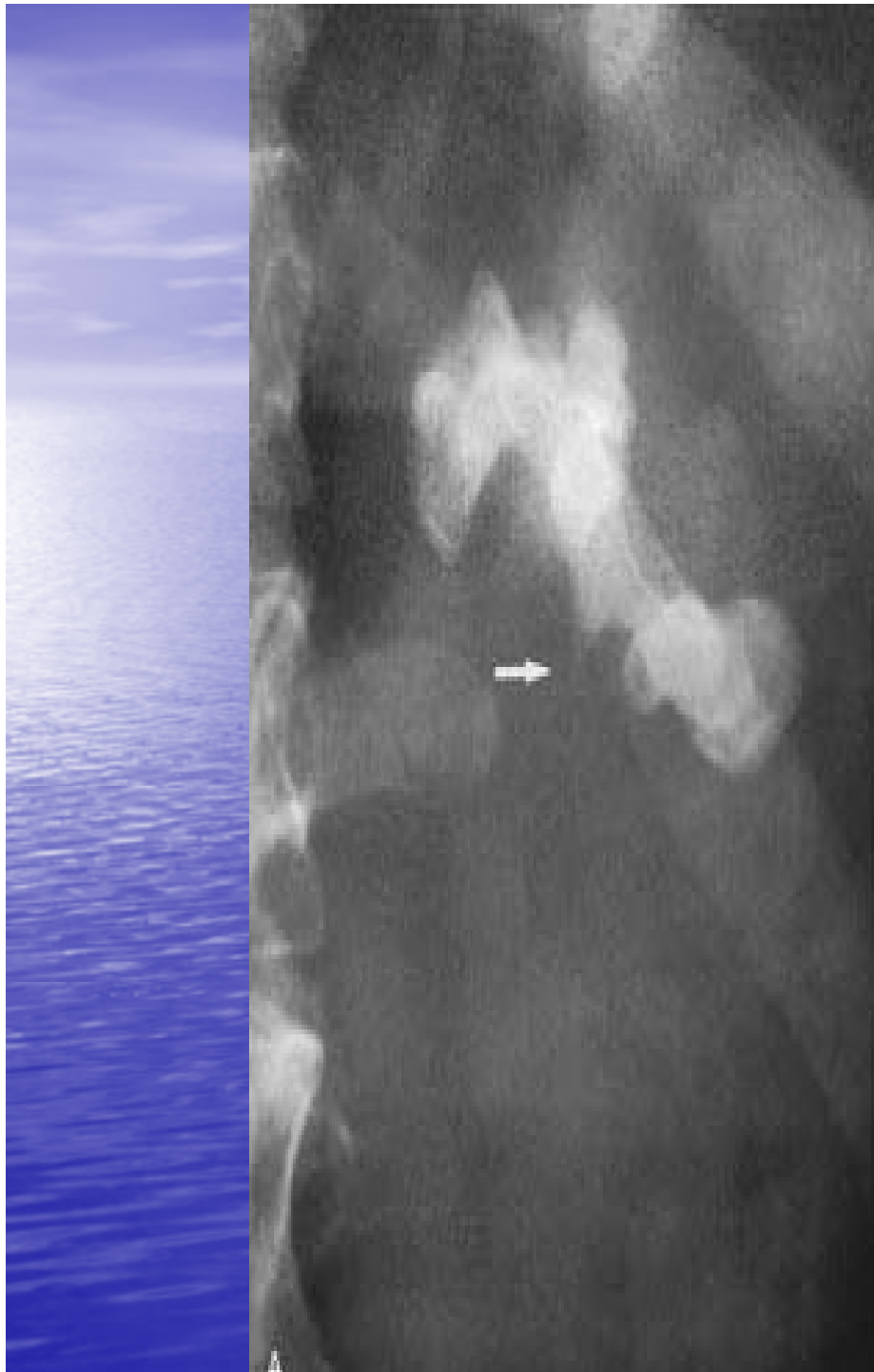

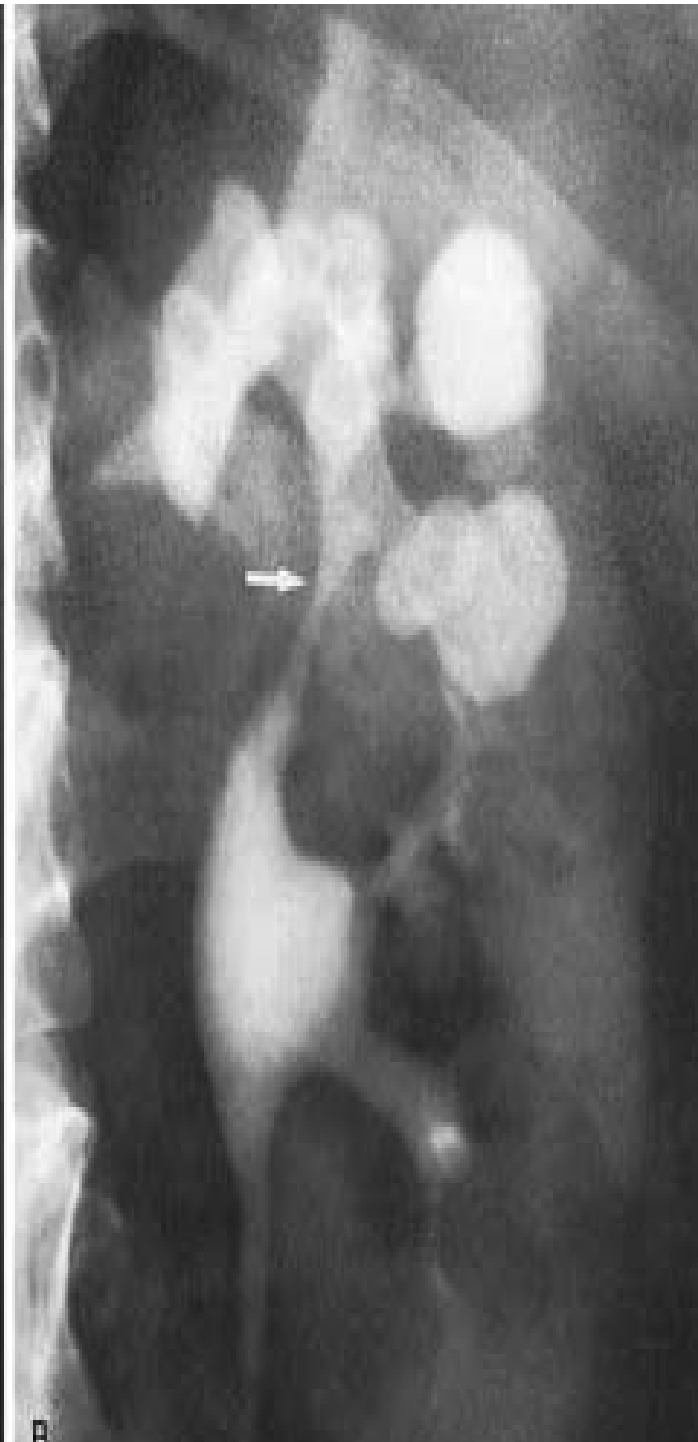

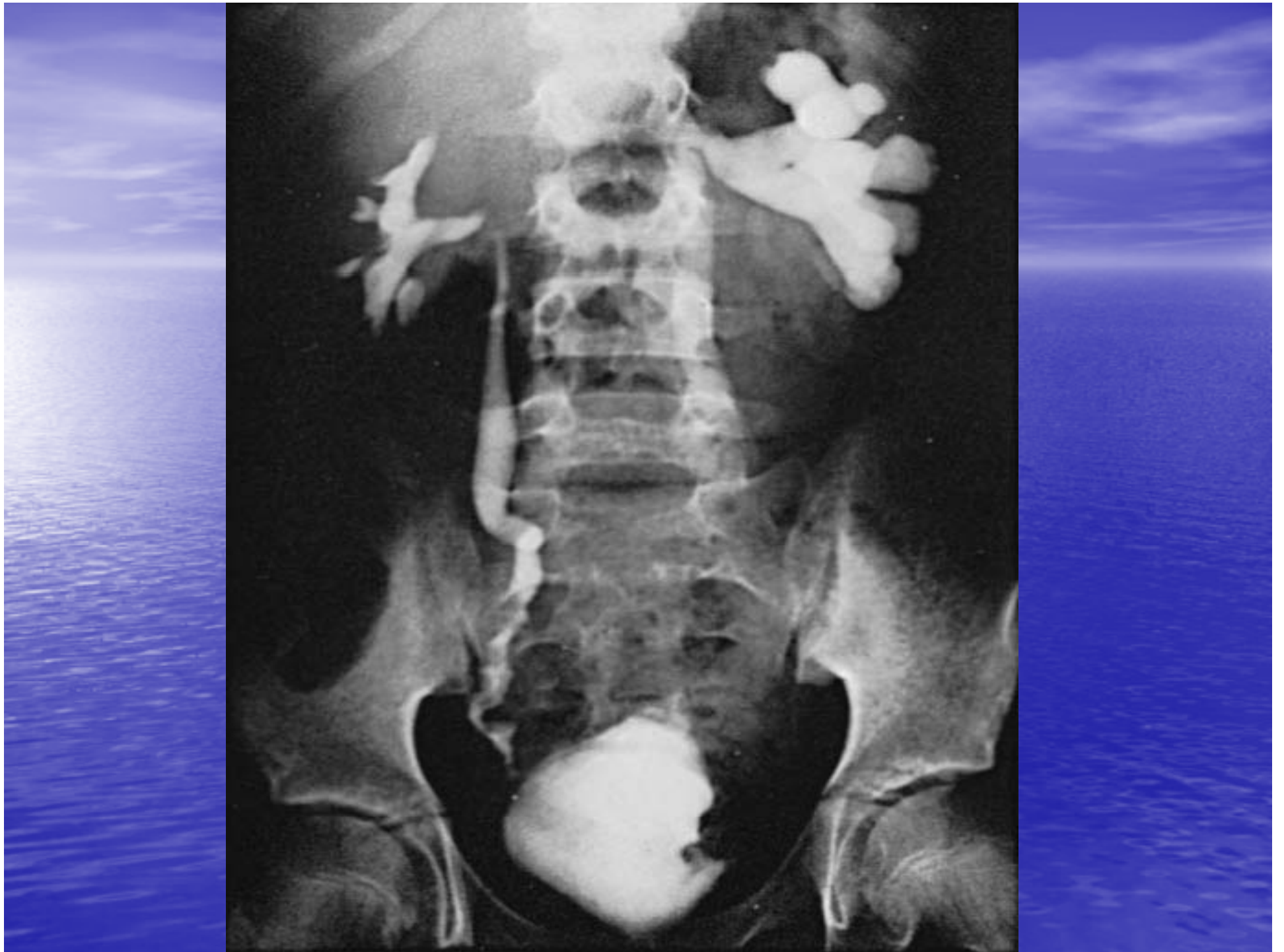

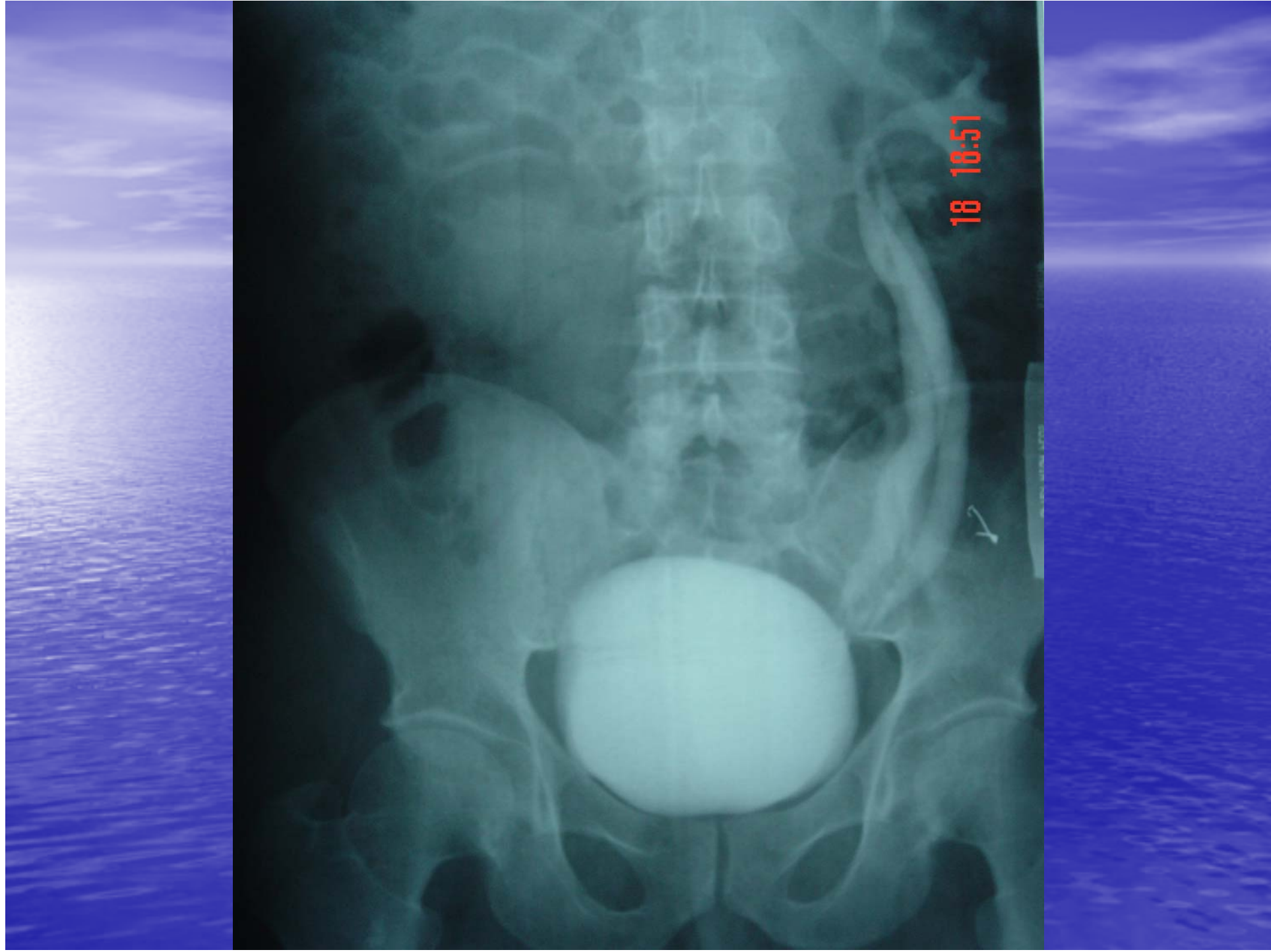

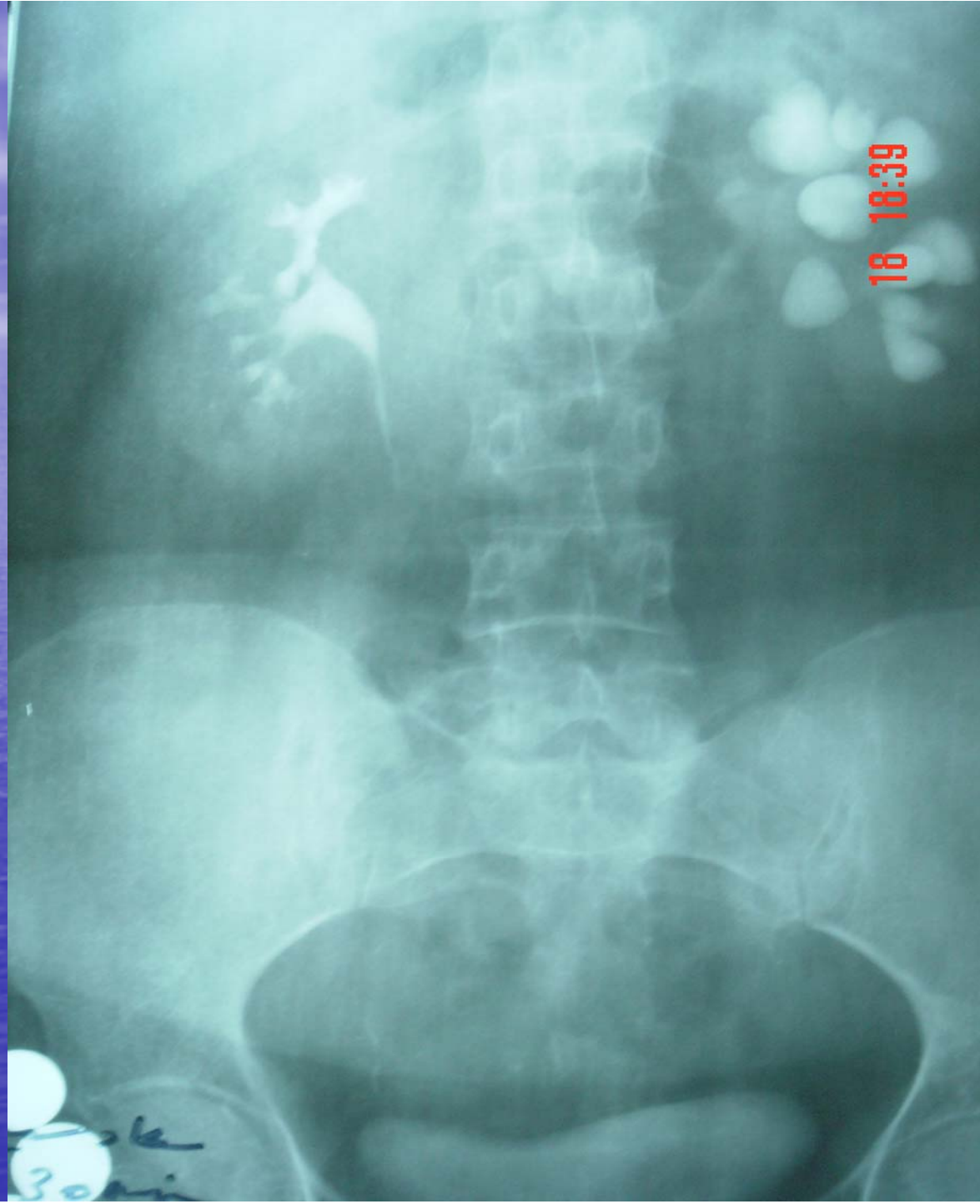

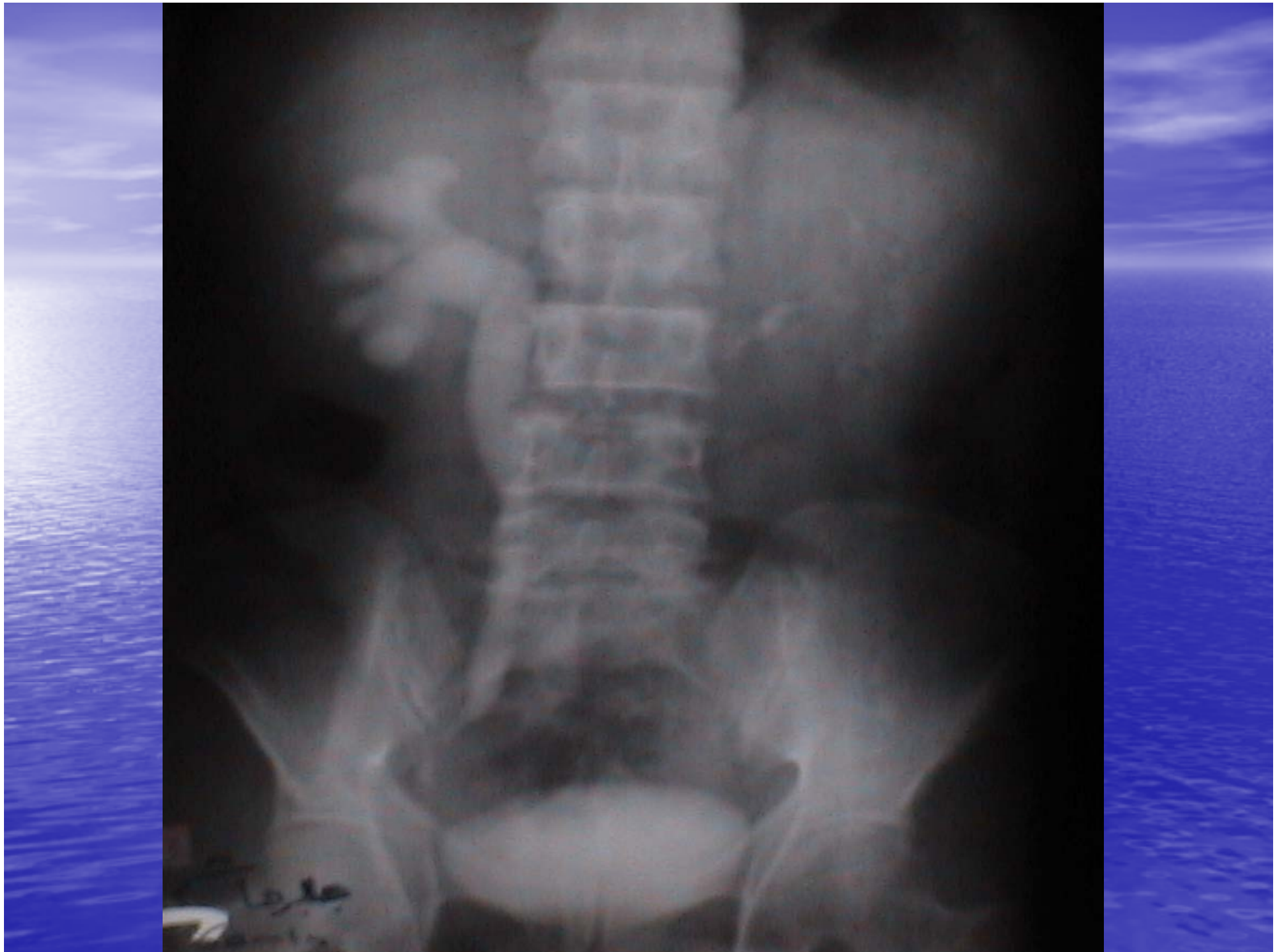

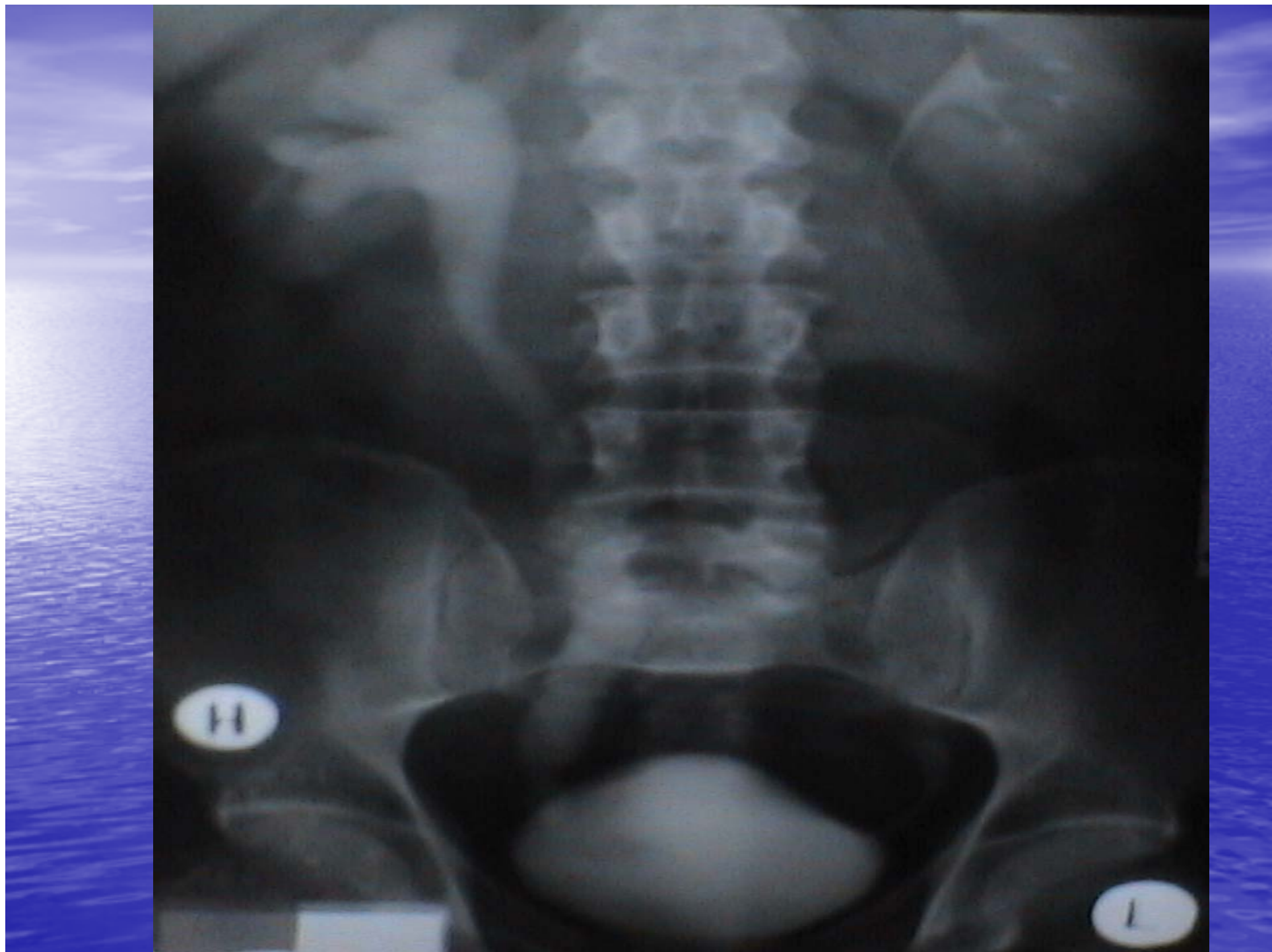

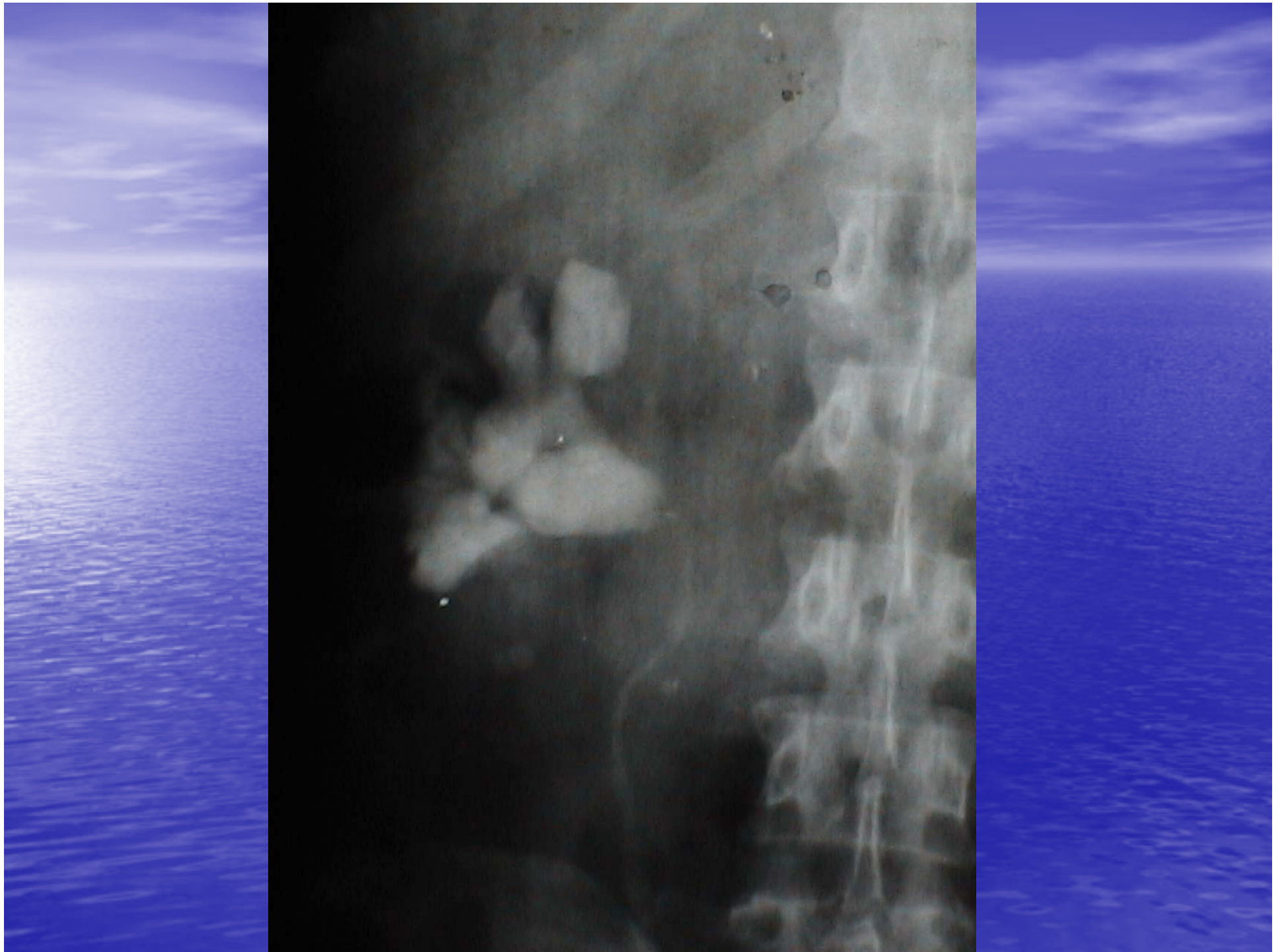

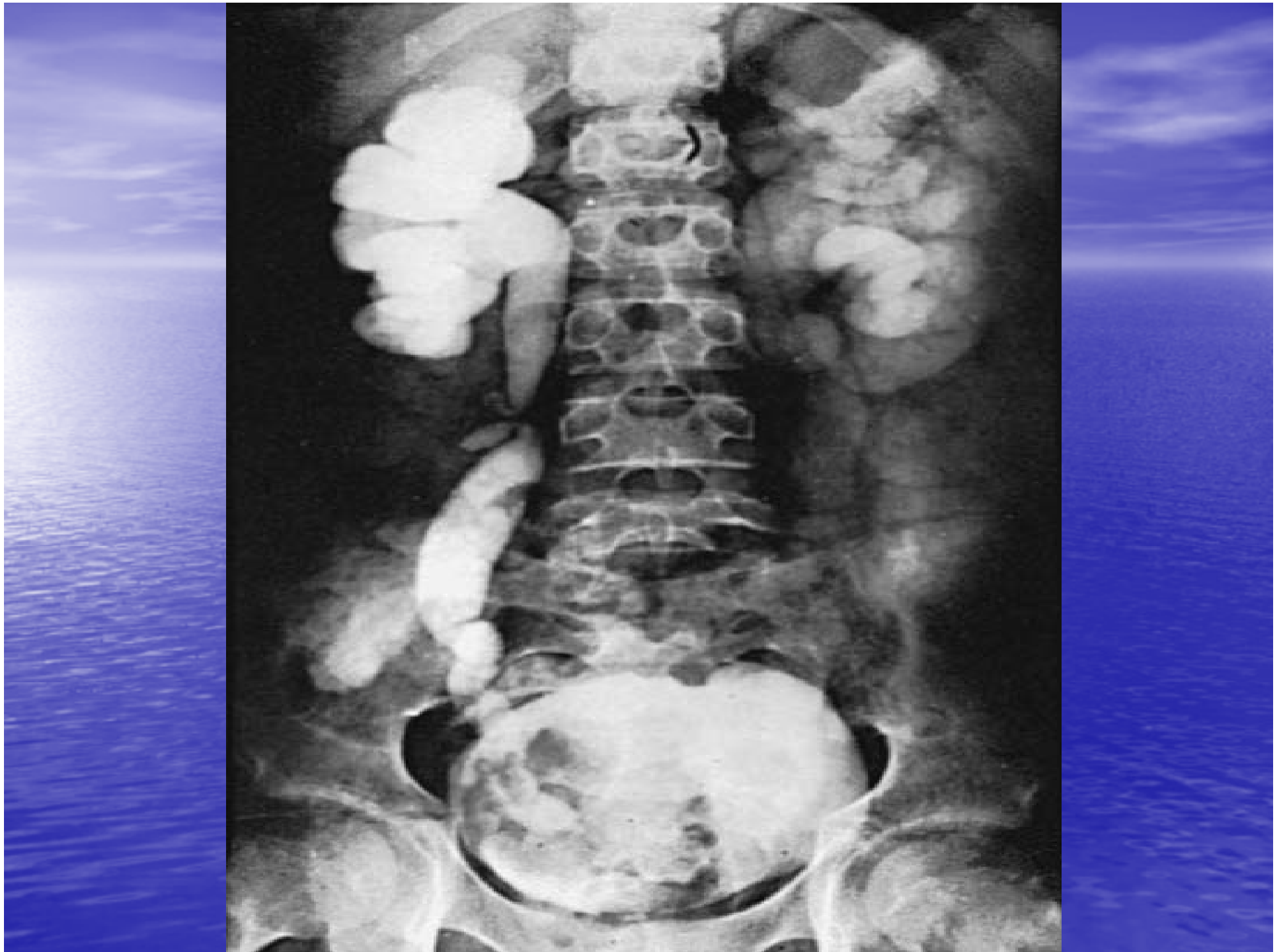



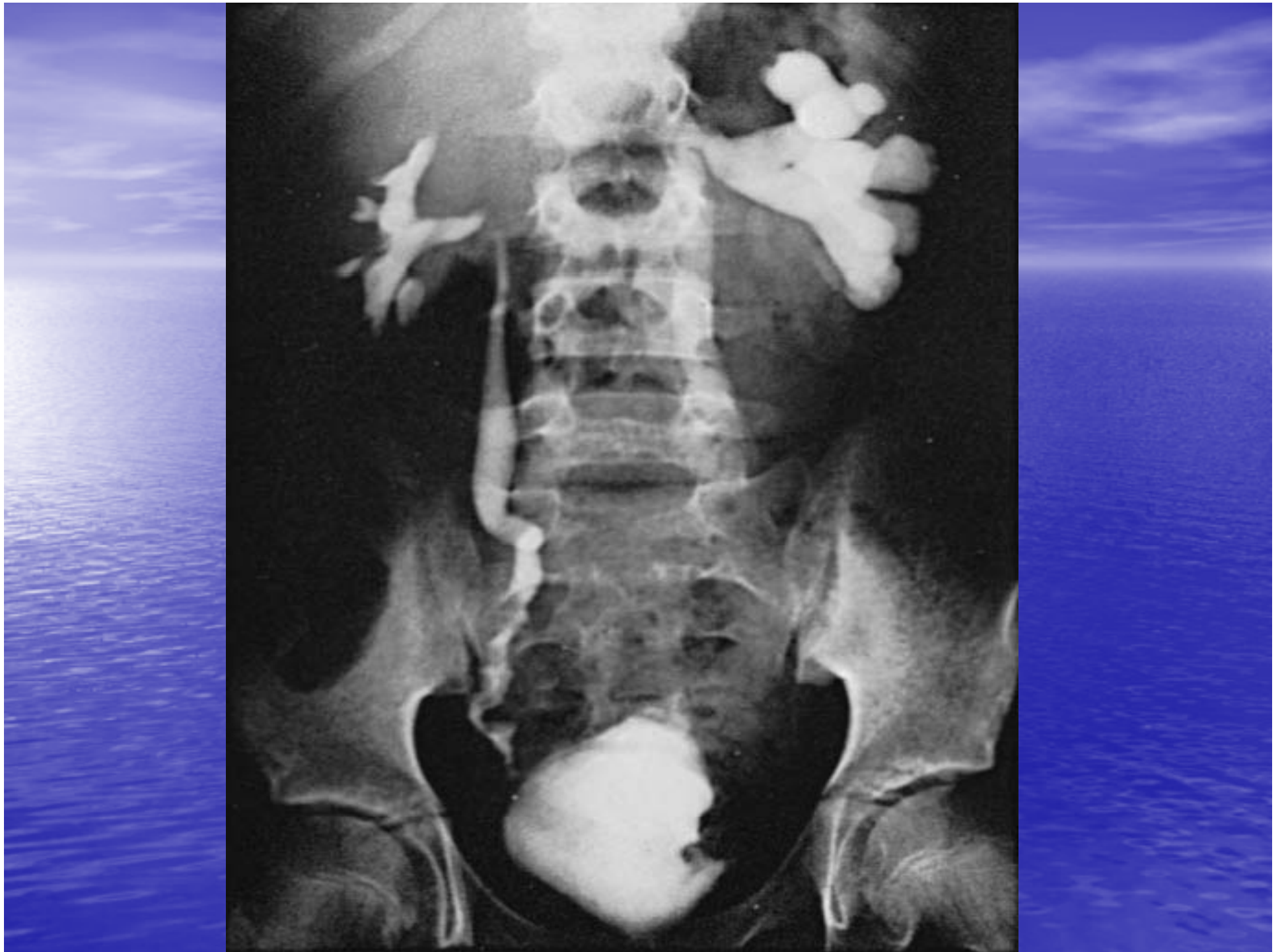

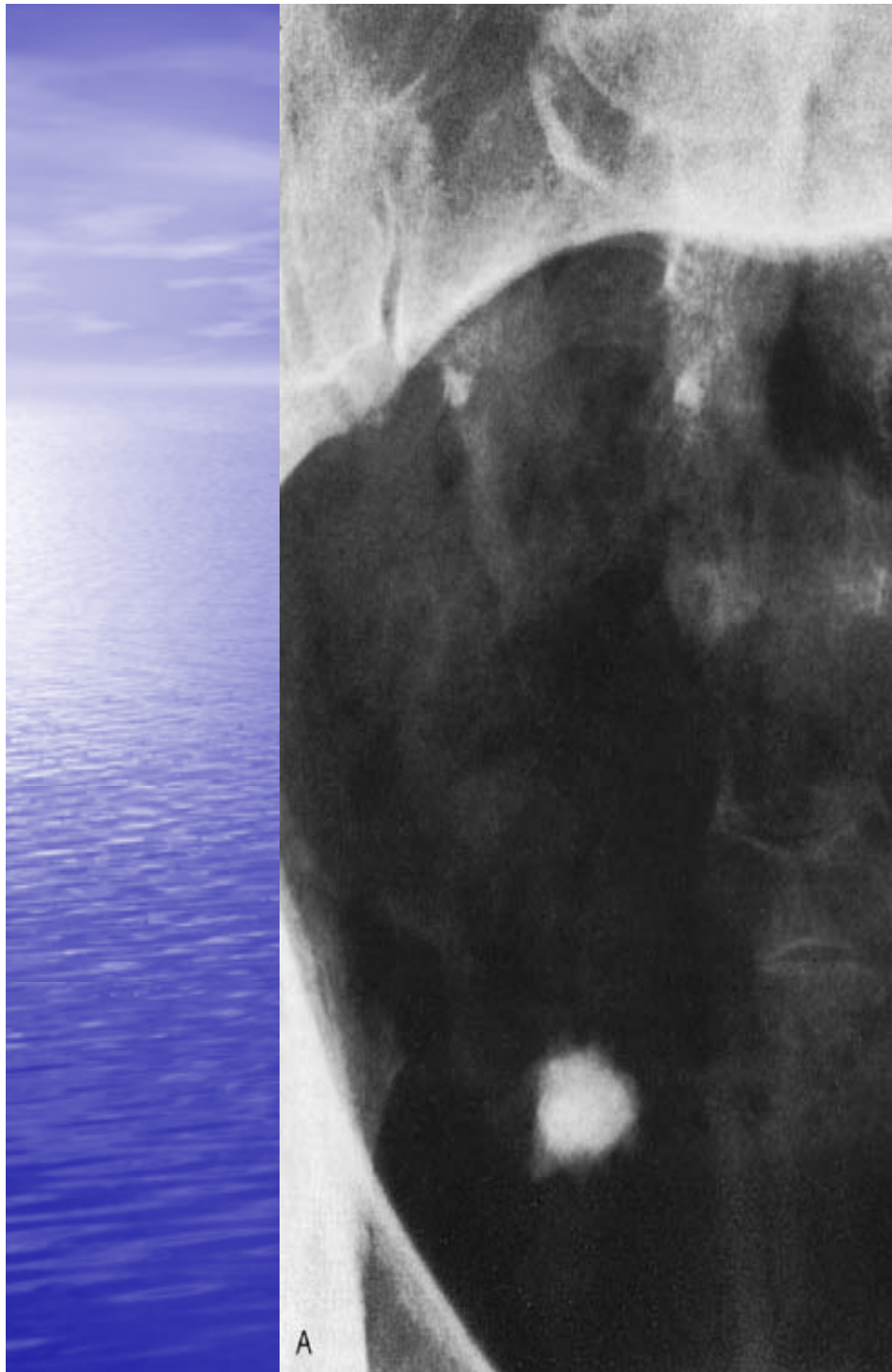

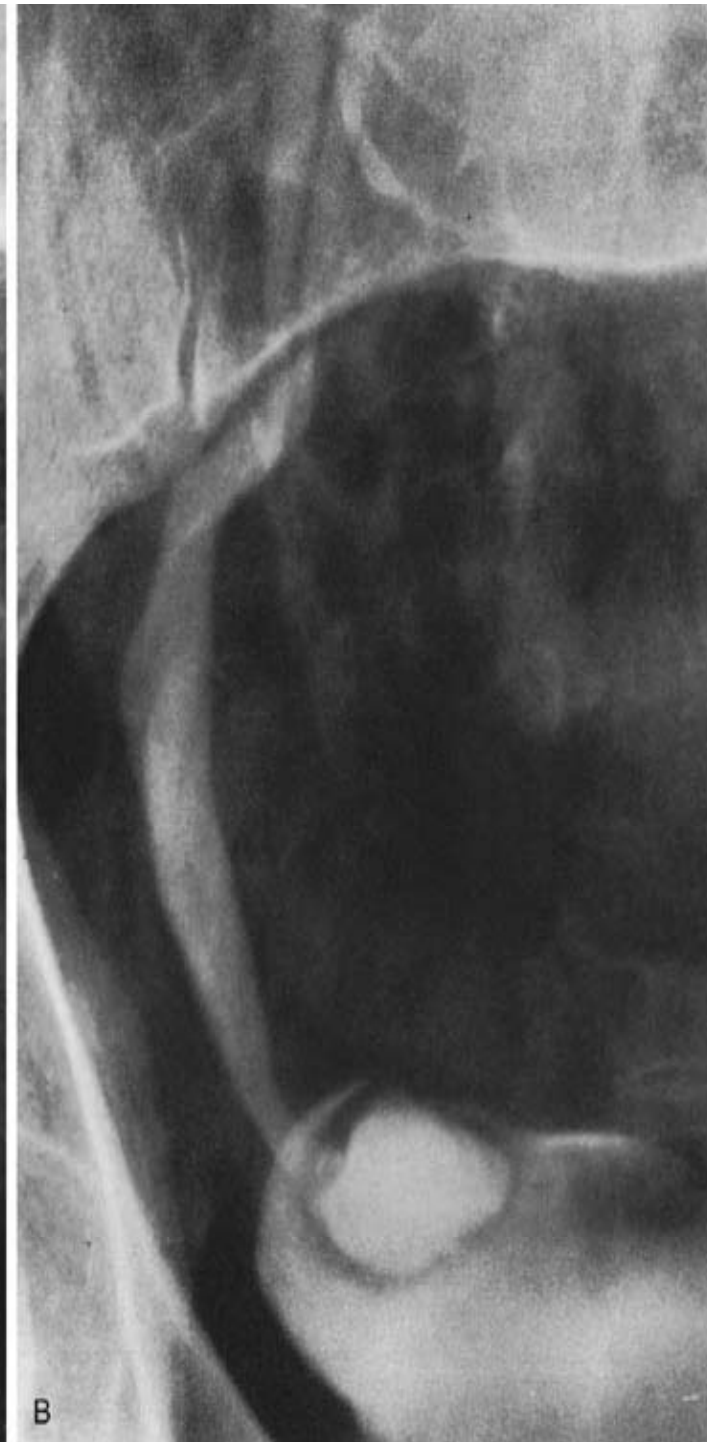

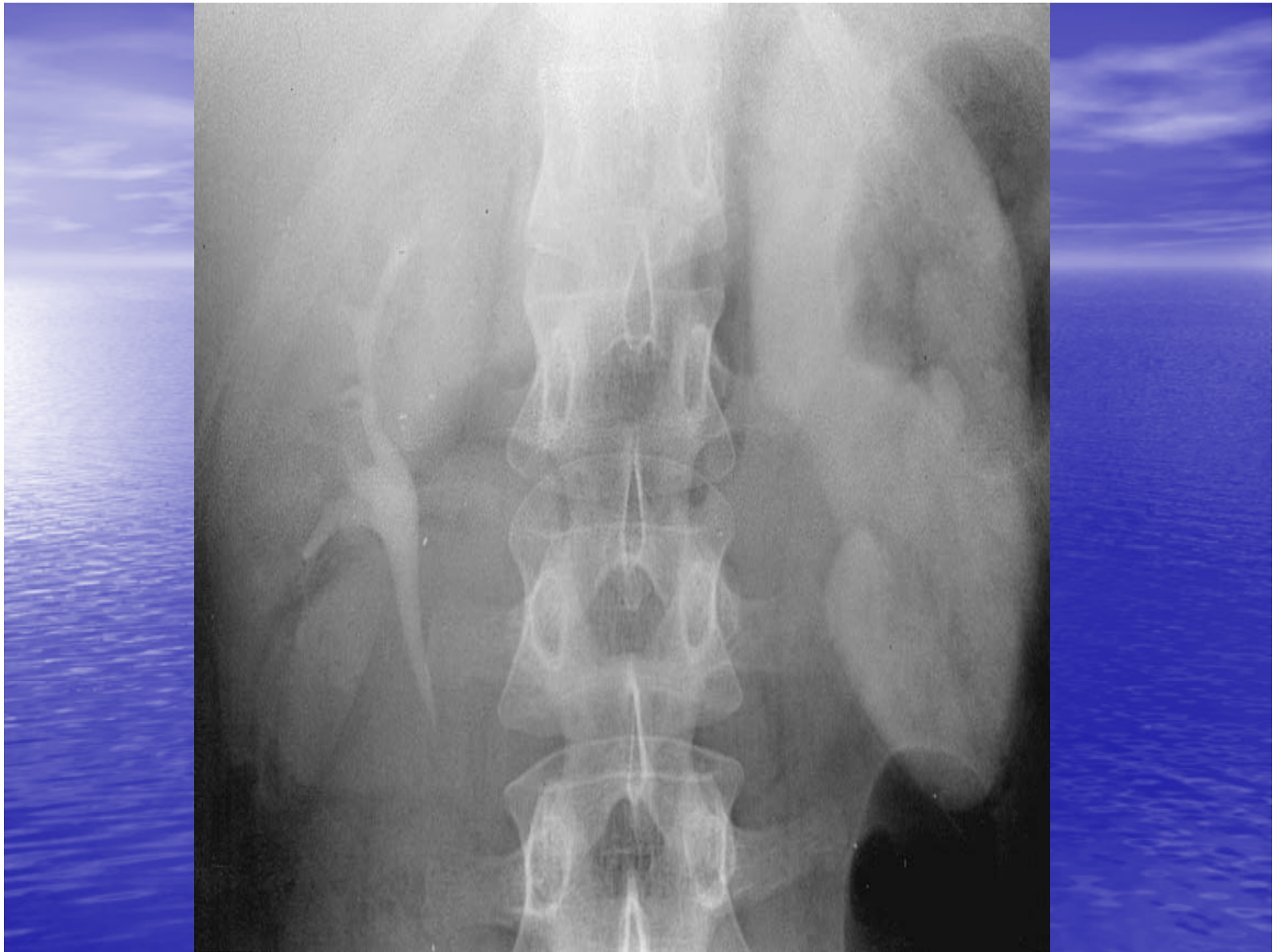

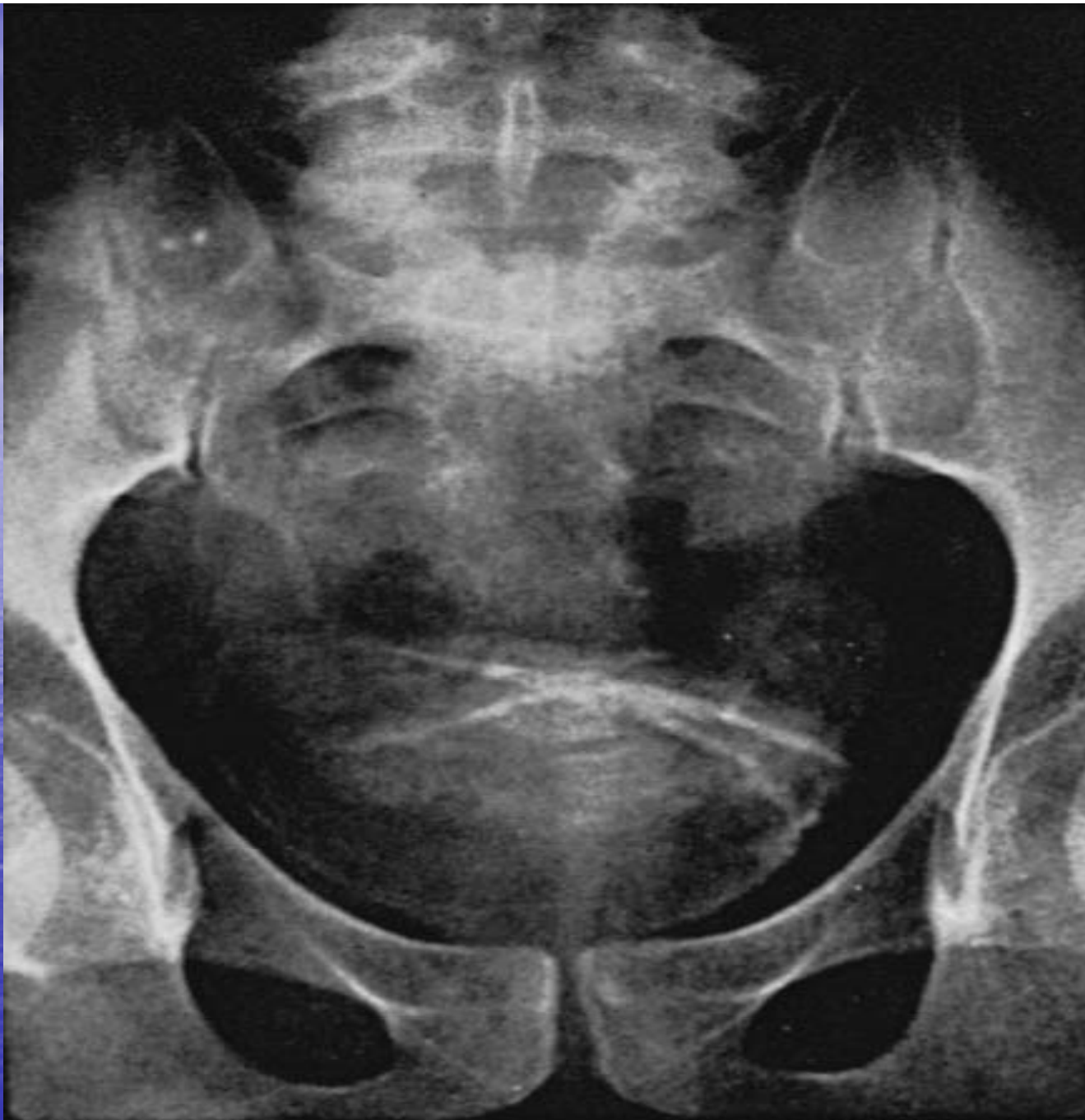

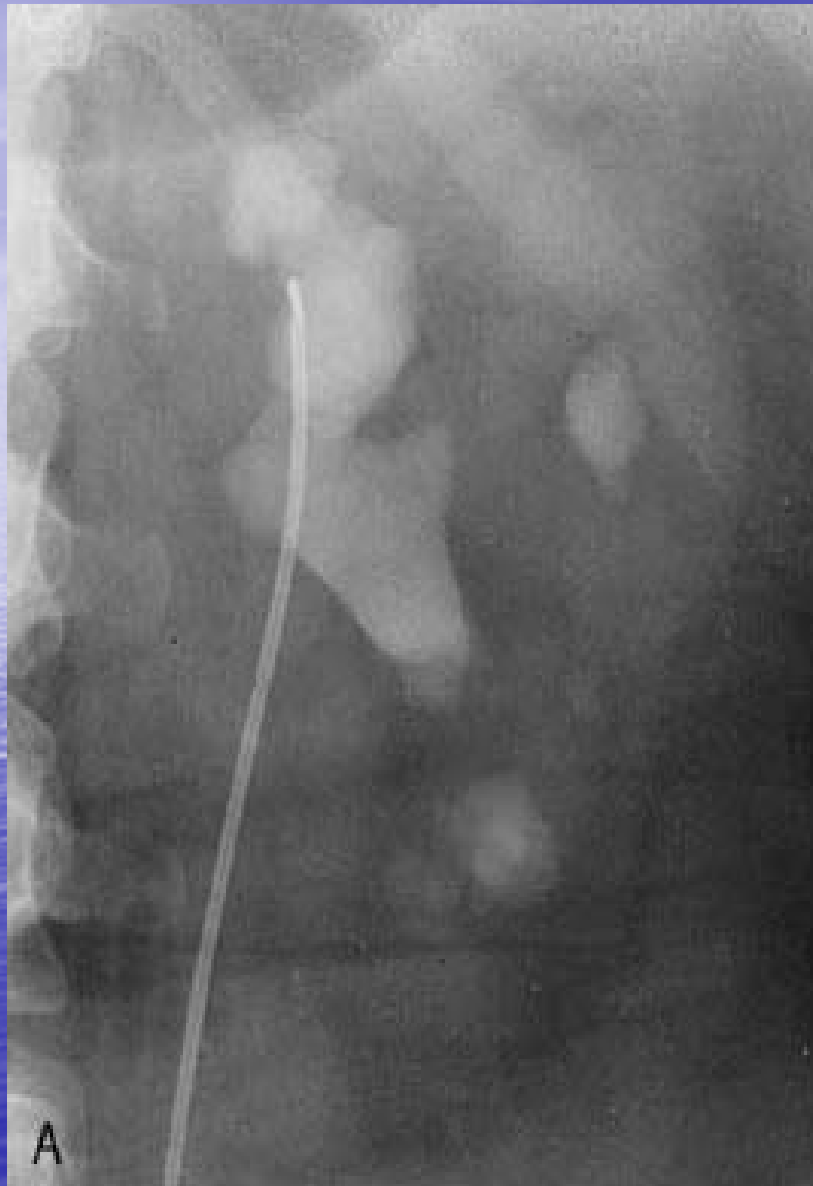

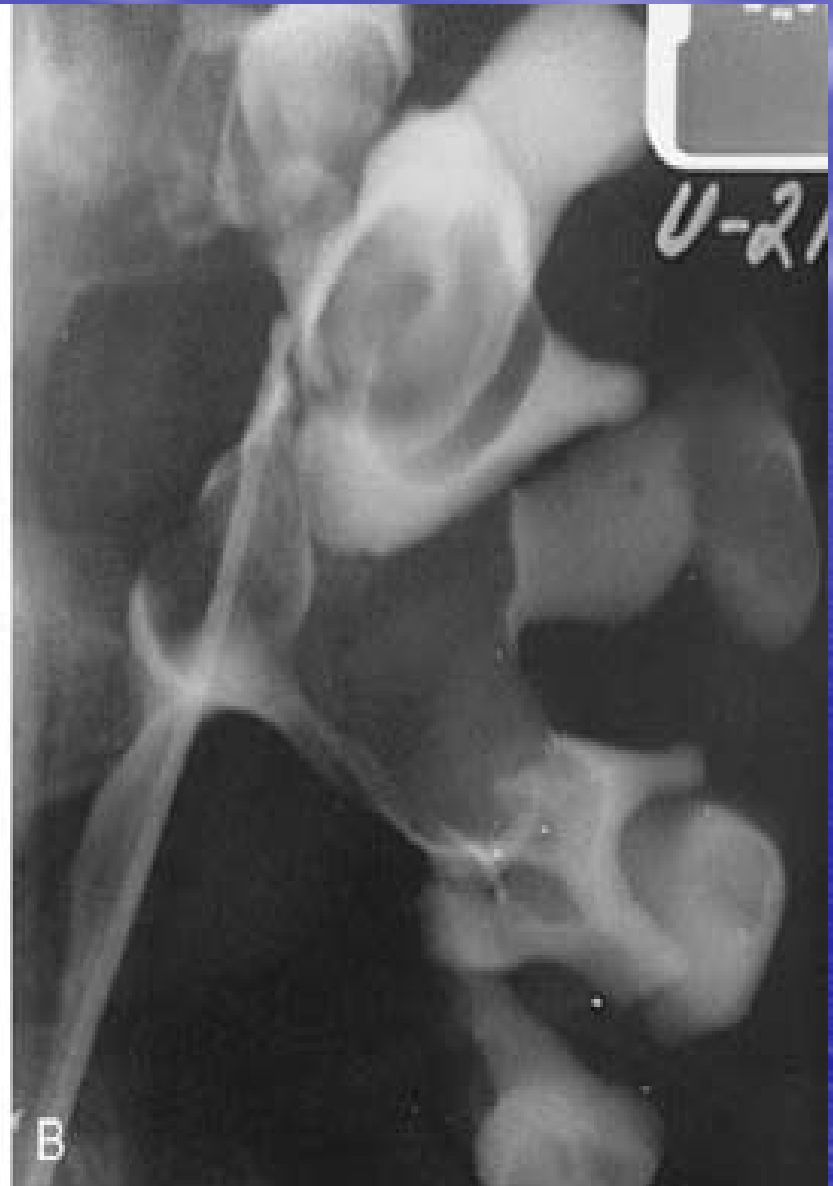

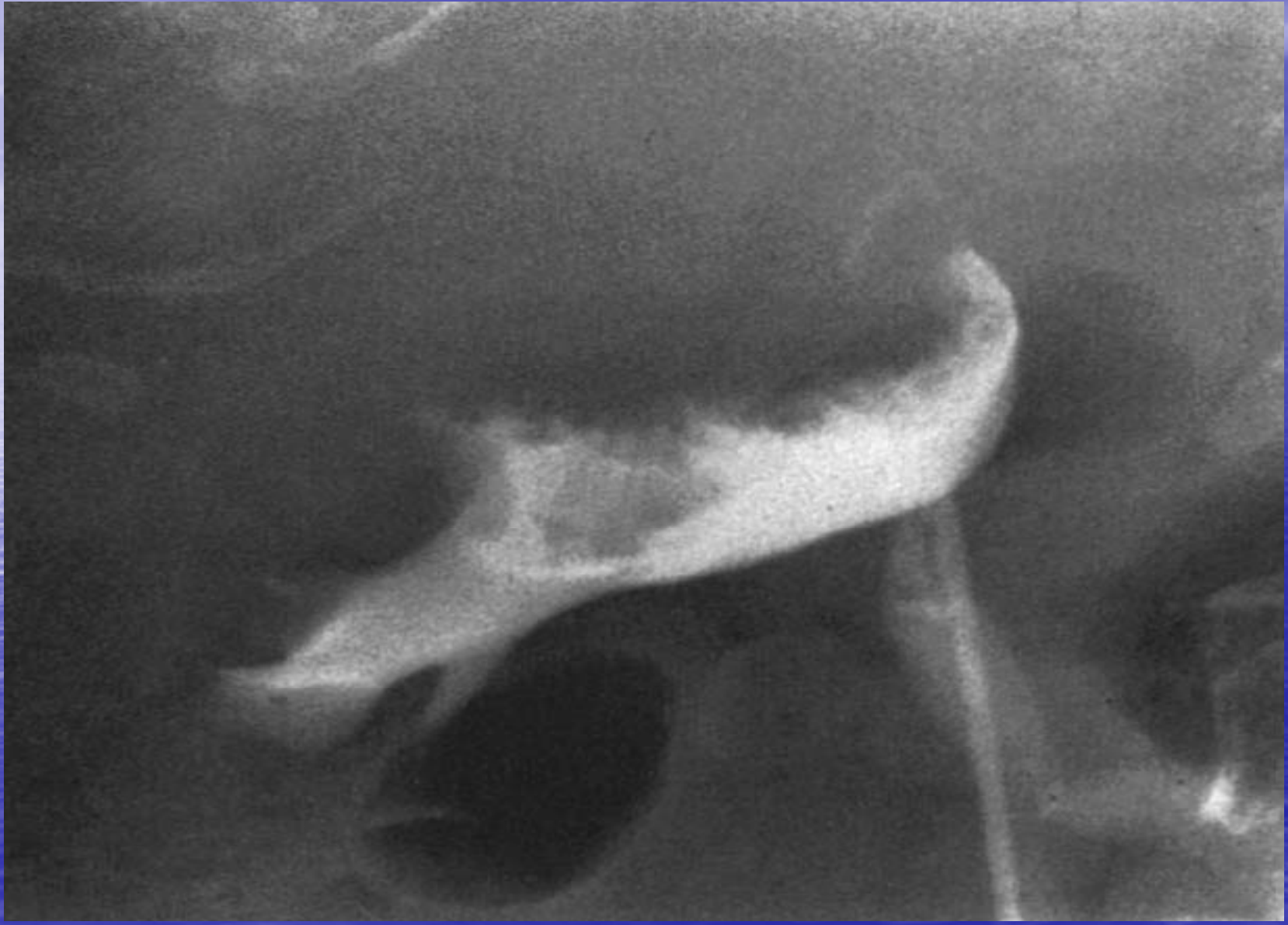

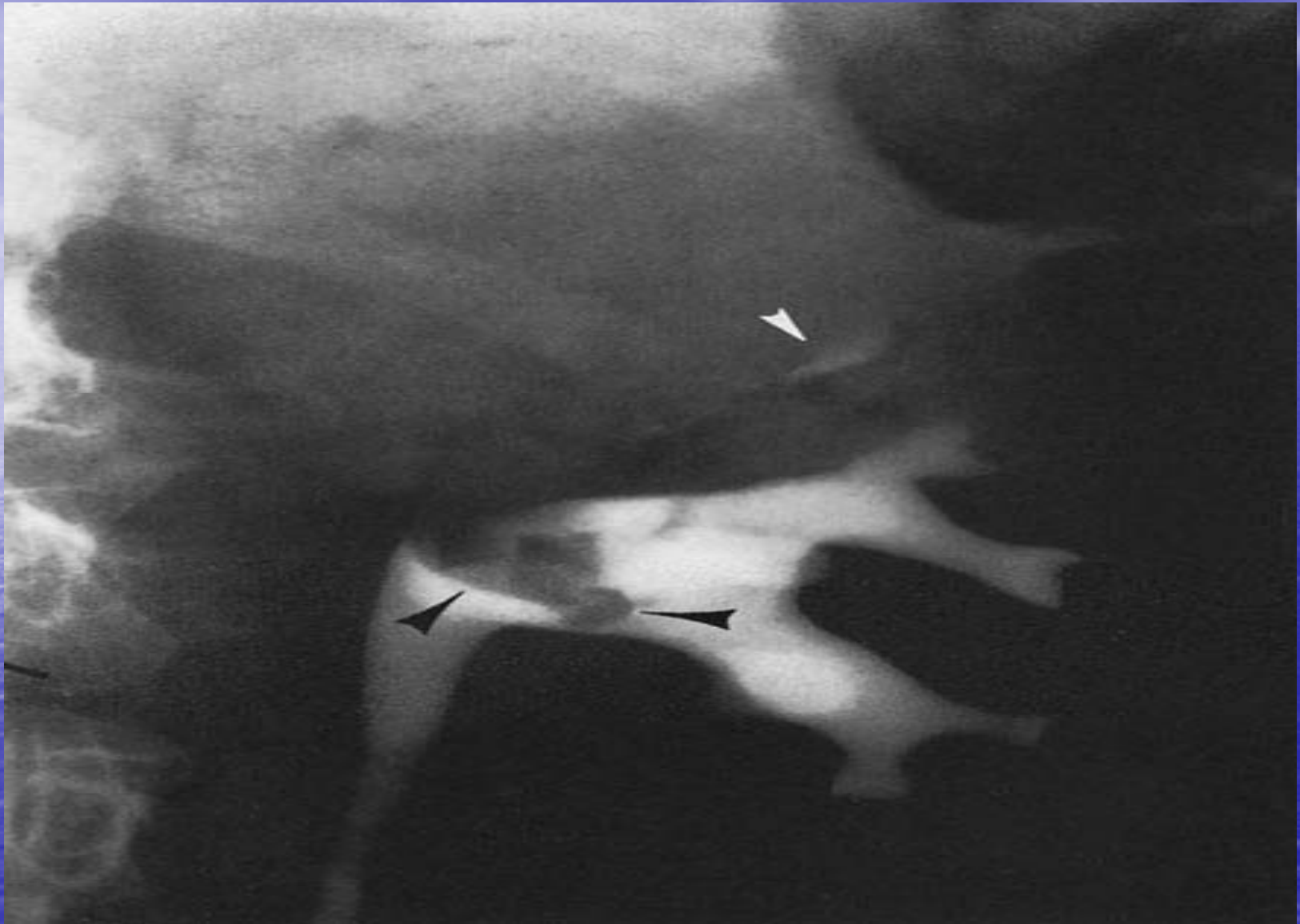

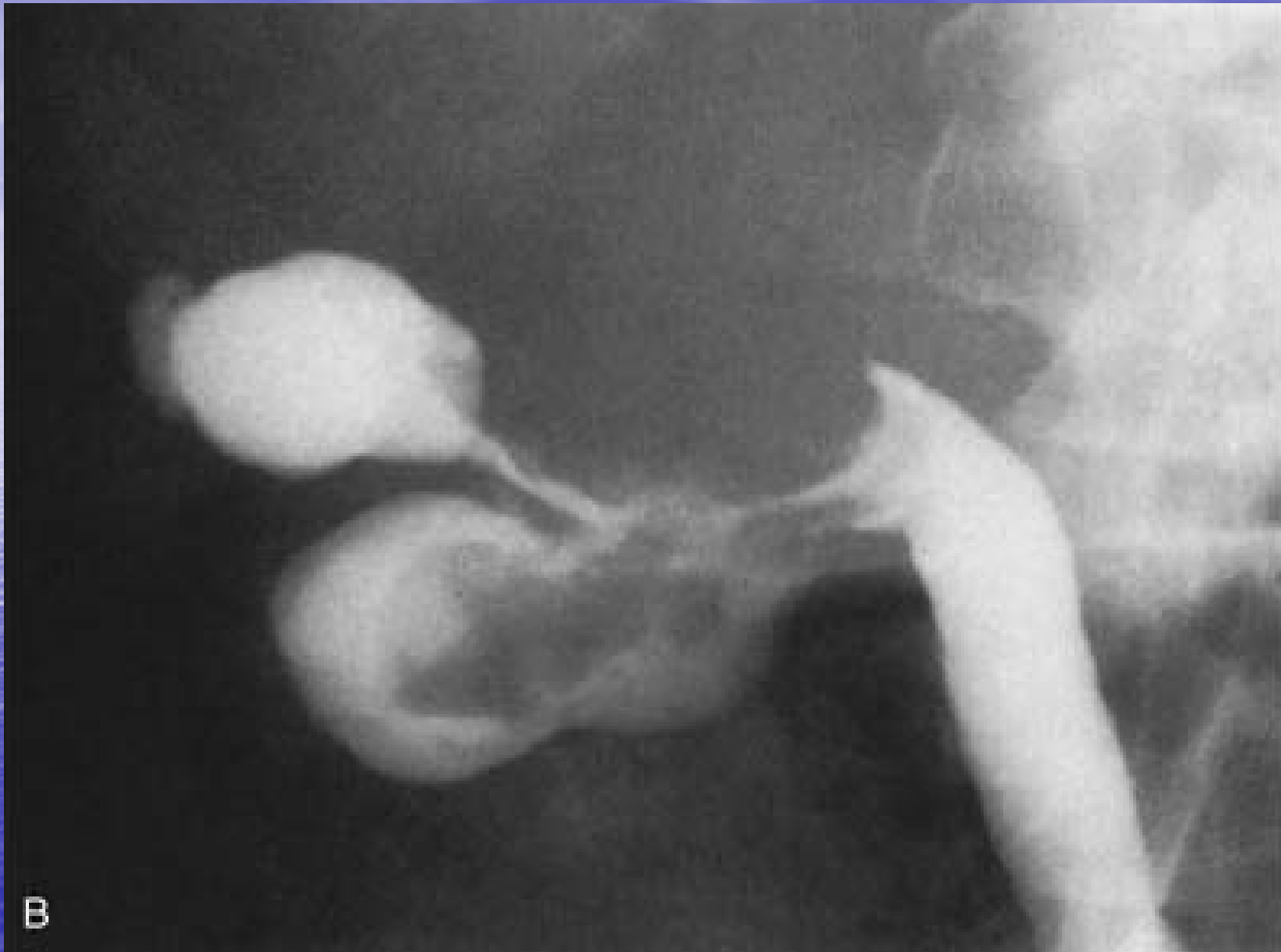

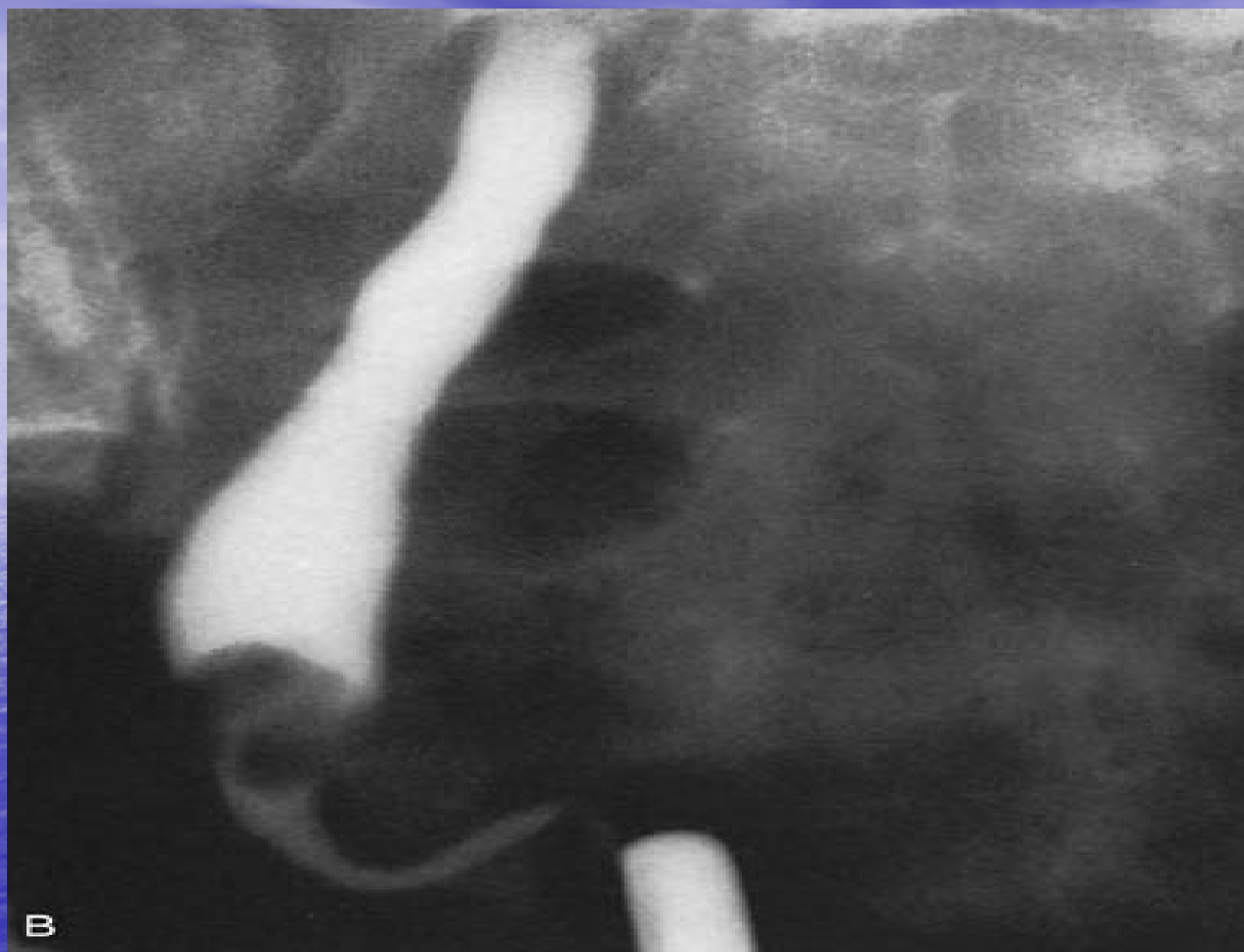

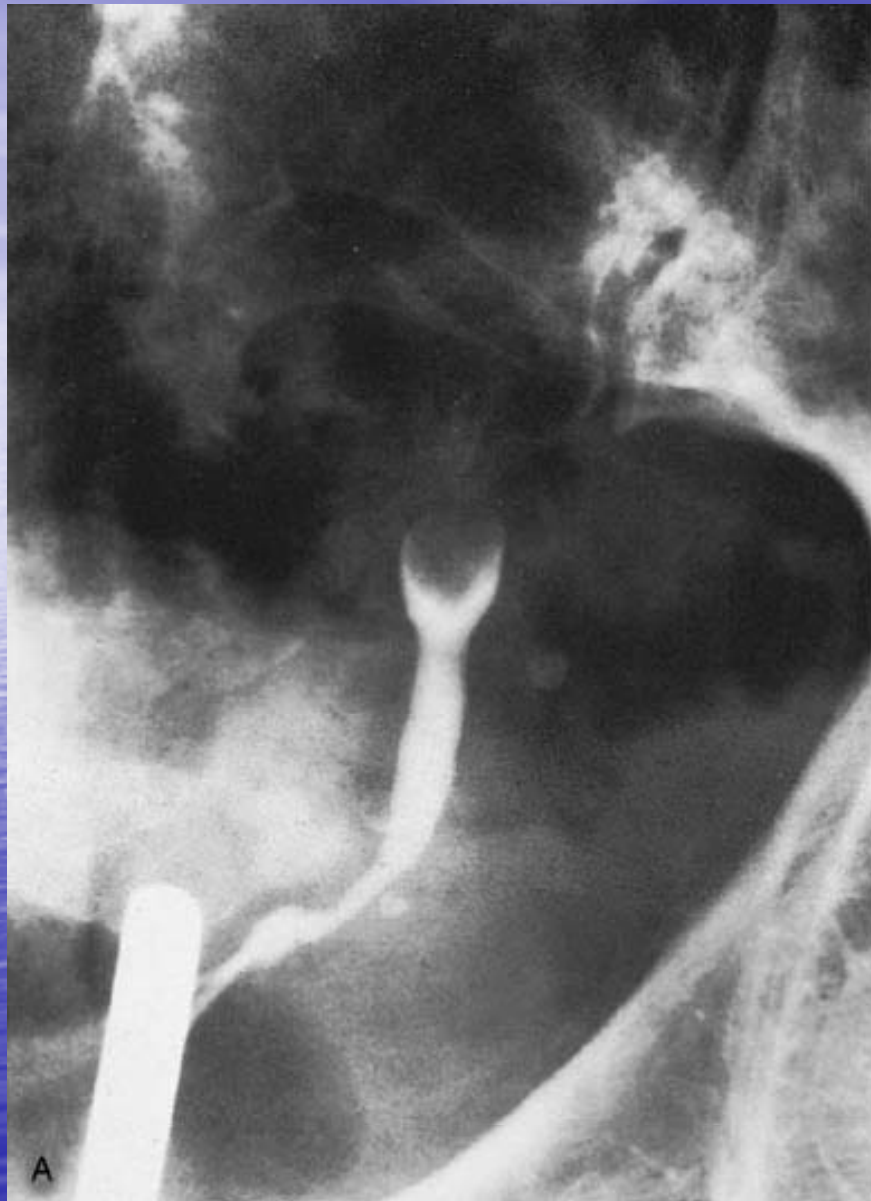

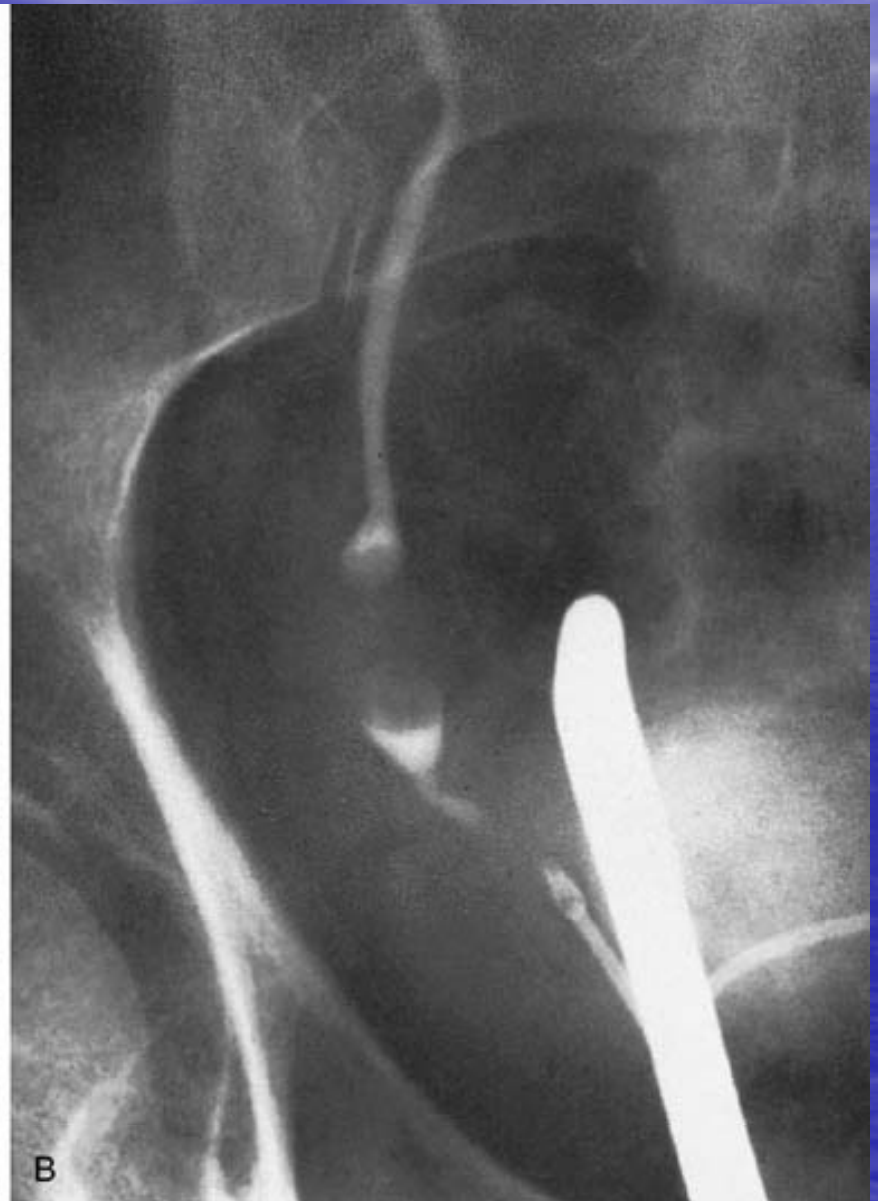

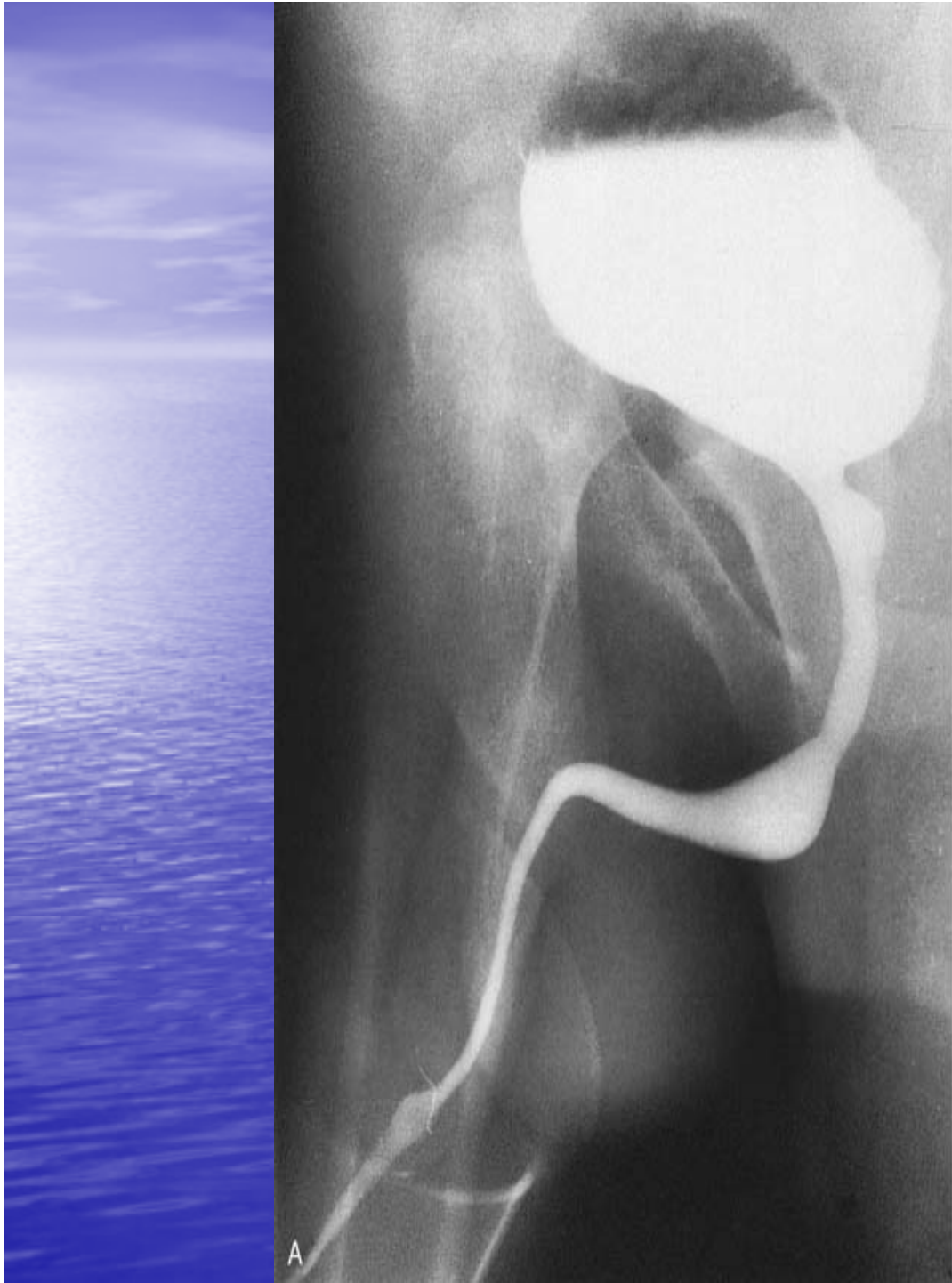

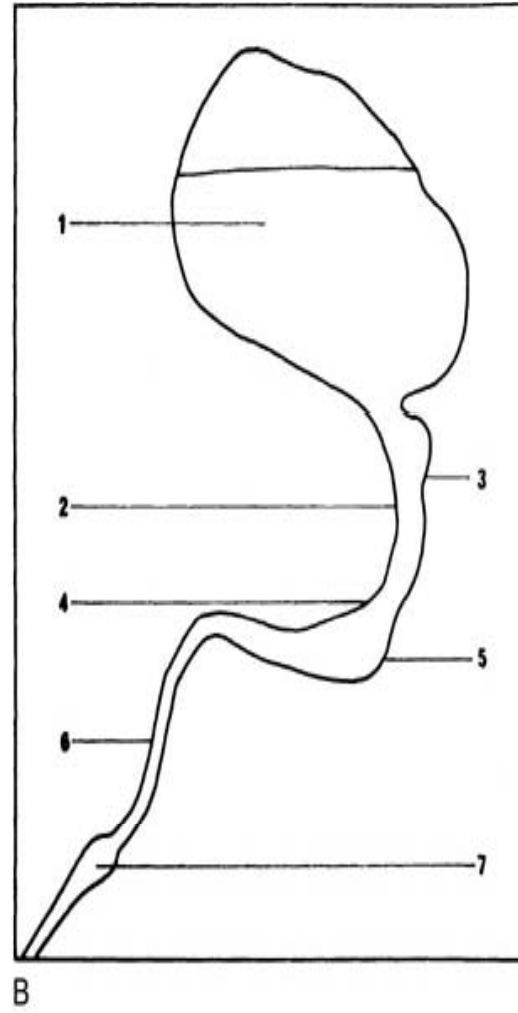

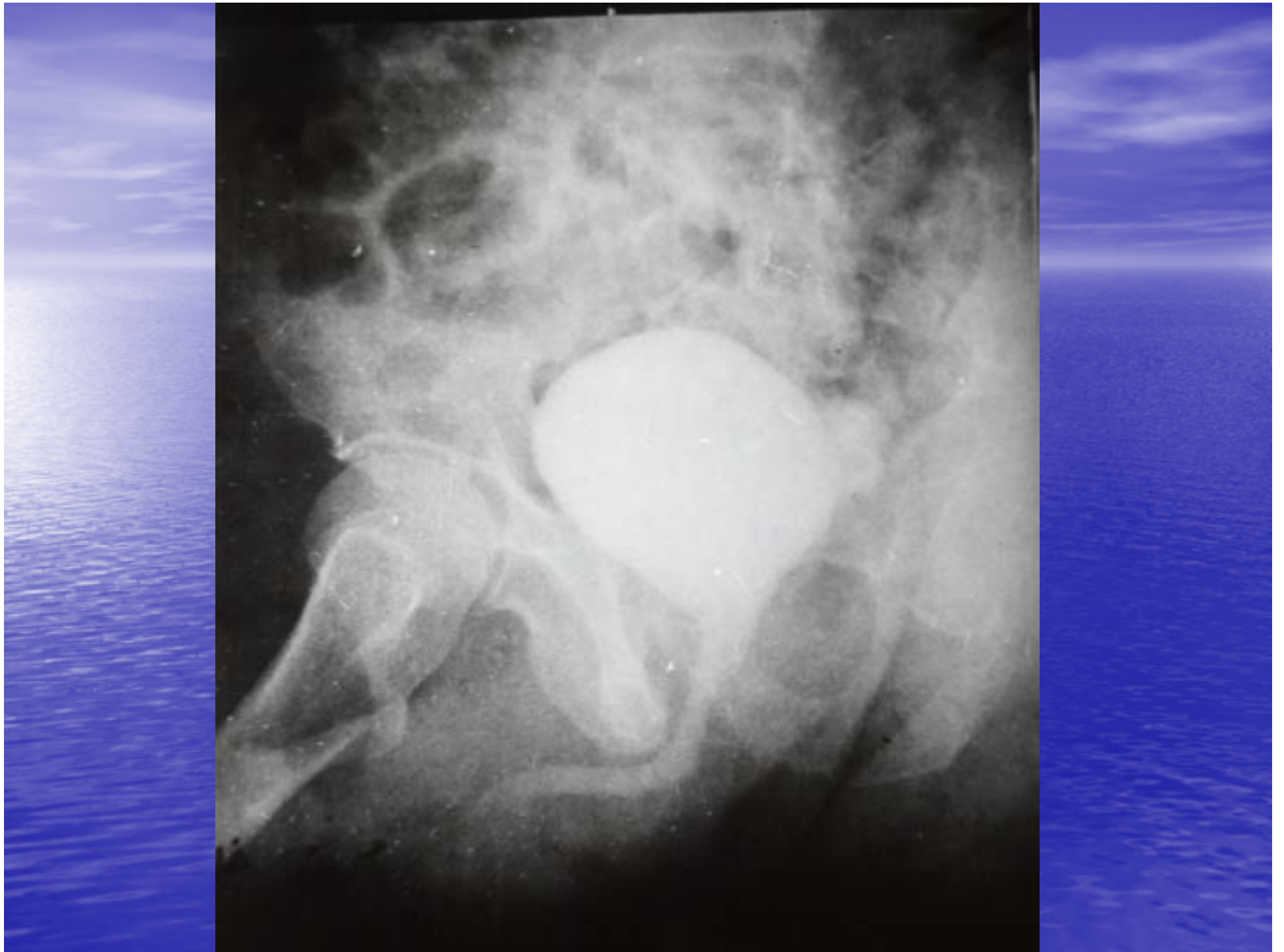

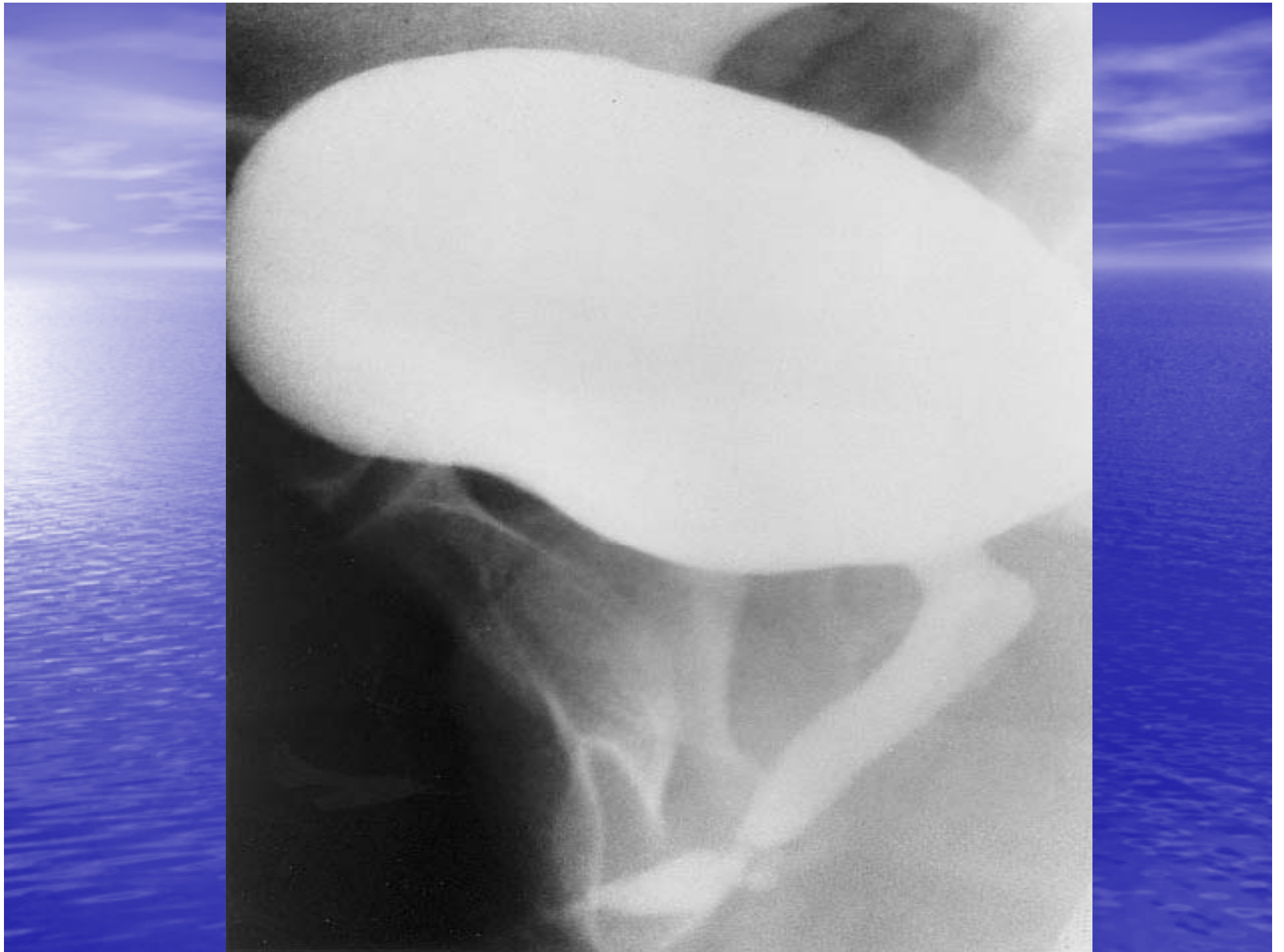

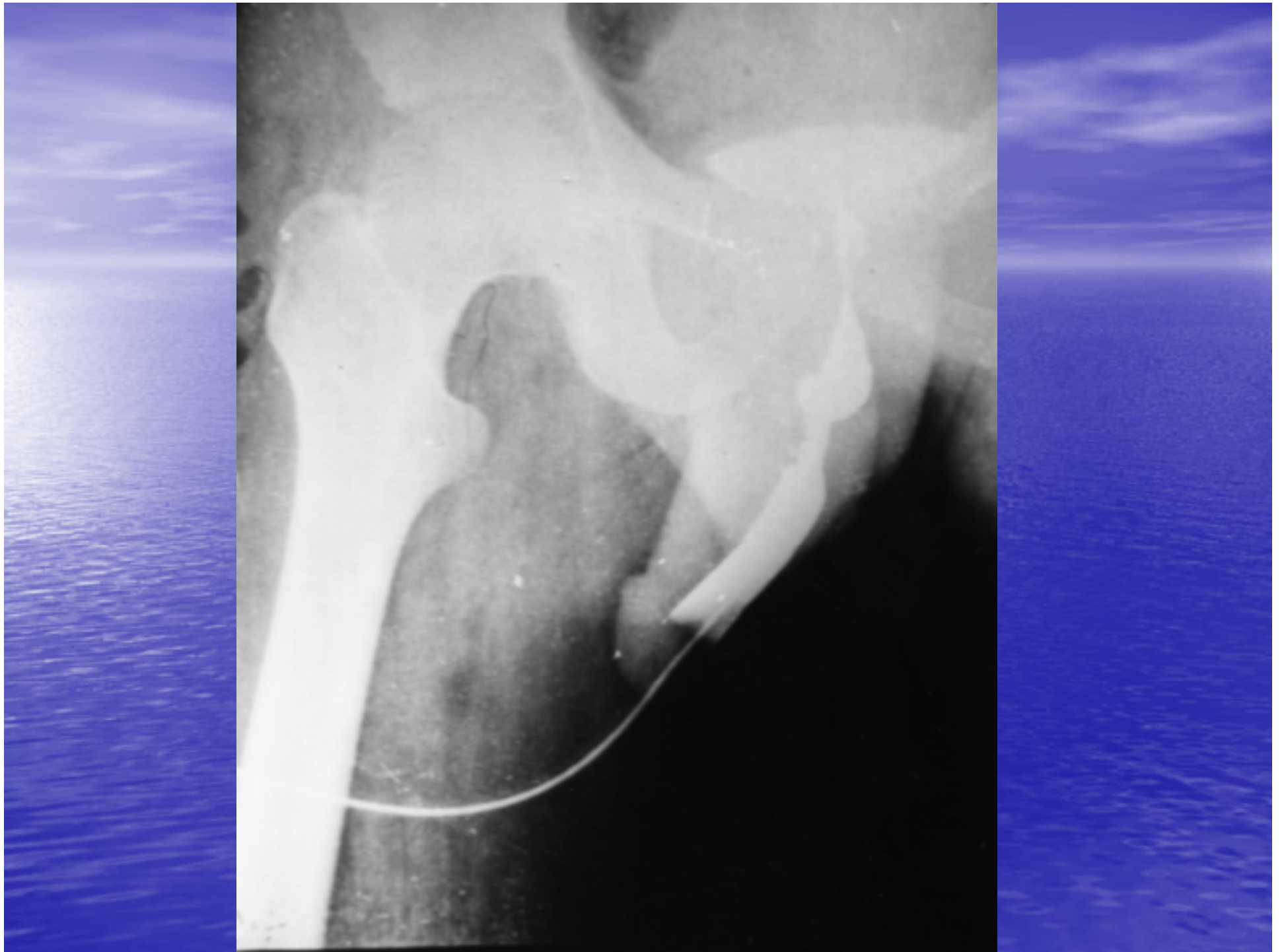

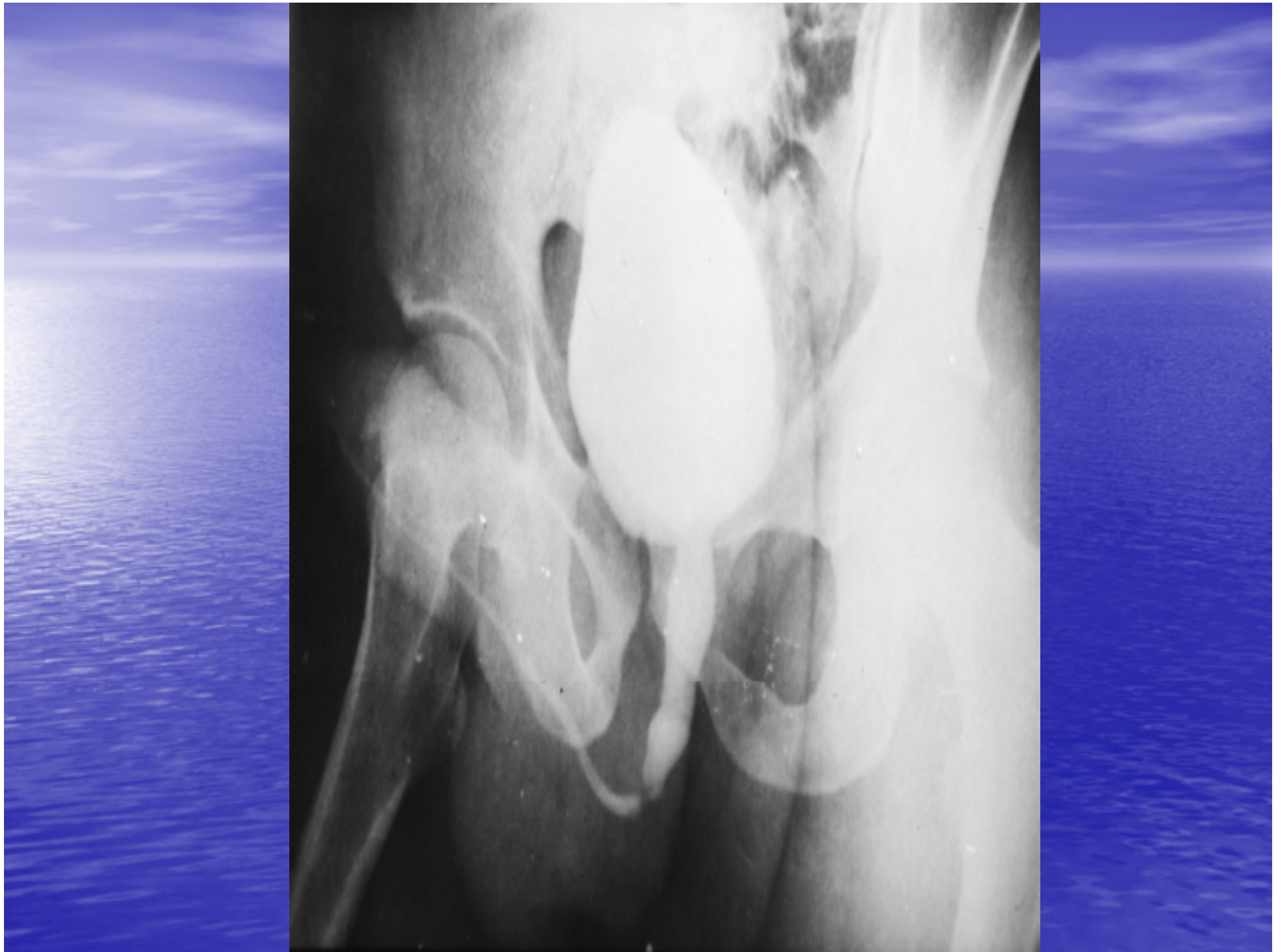

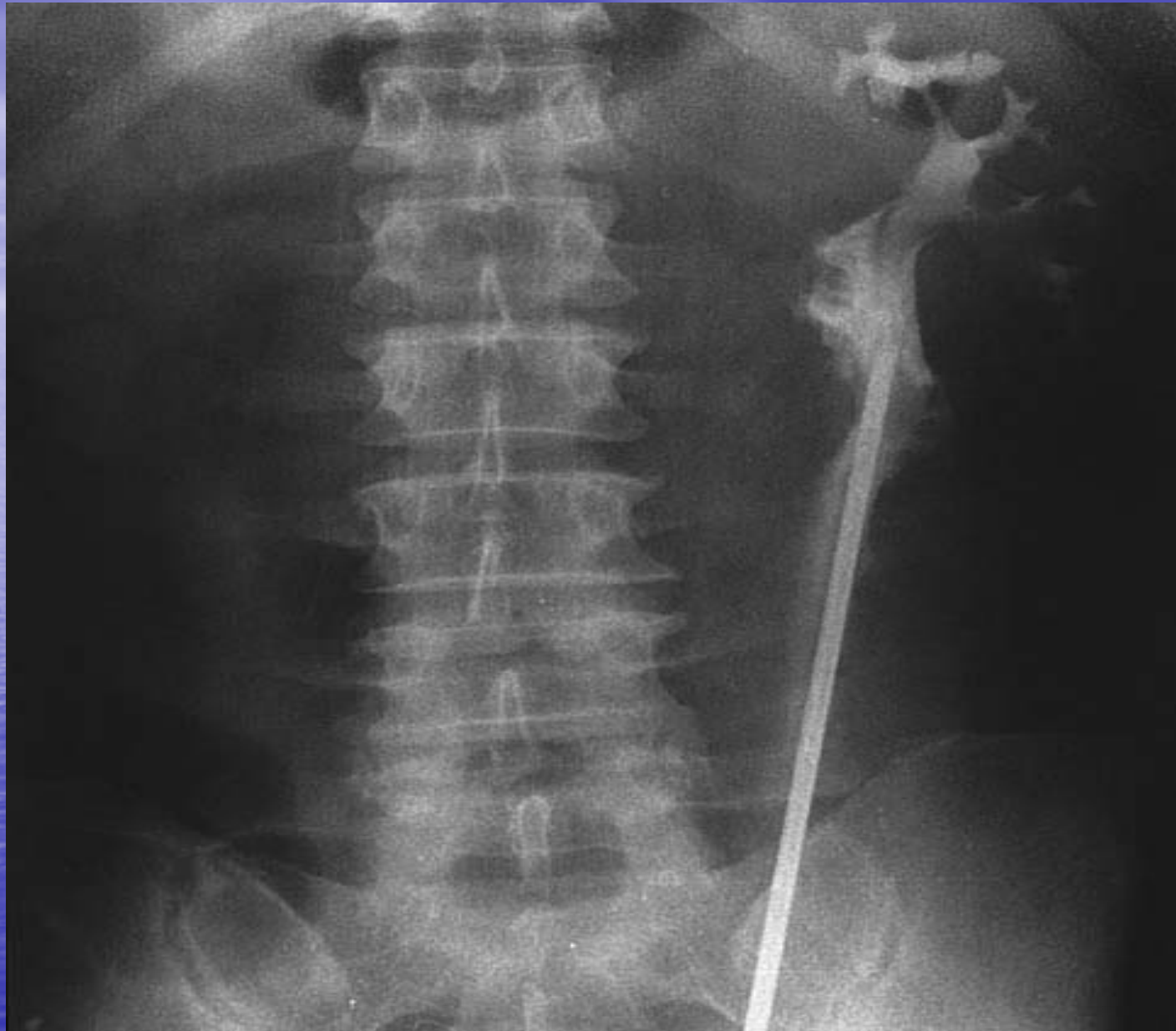

Perforation With Rigid Uretroscope



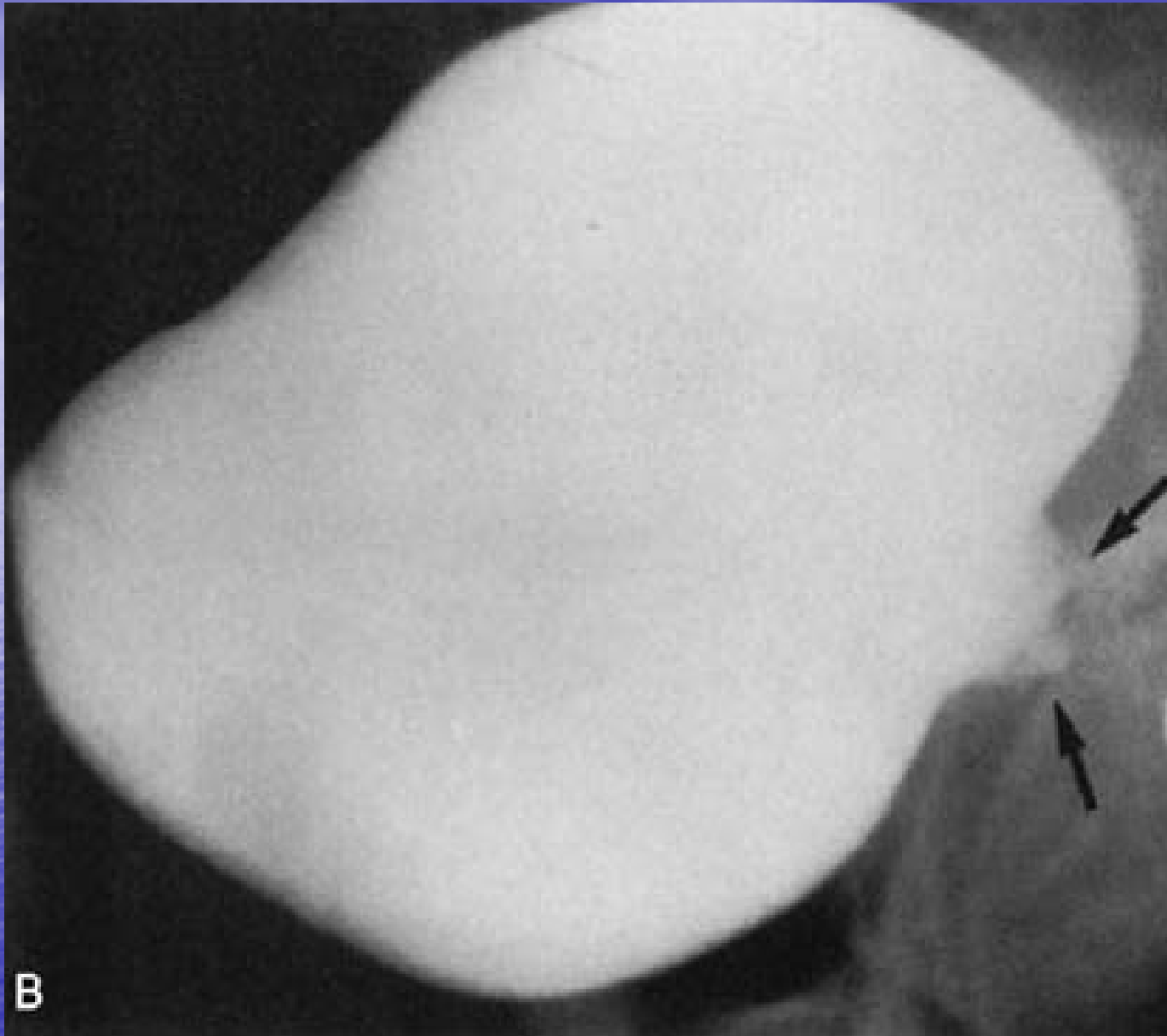

Extraperitoneal rupture of the bladder



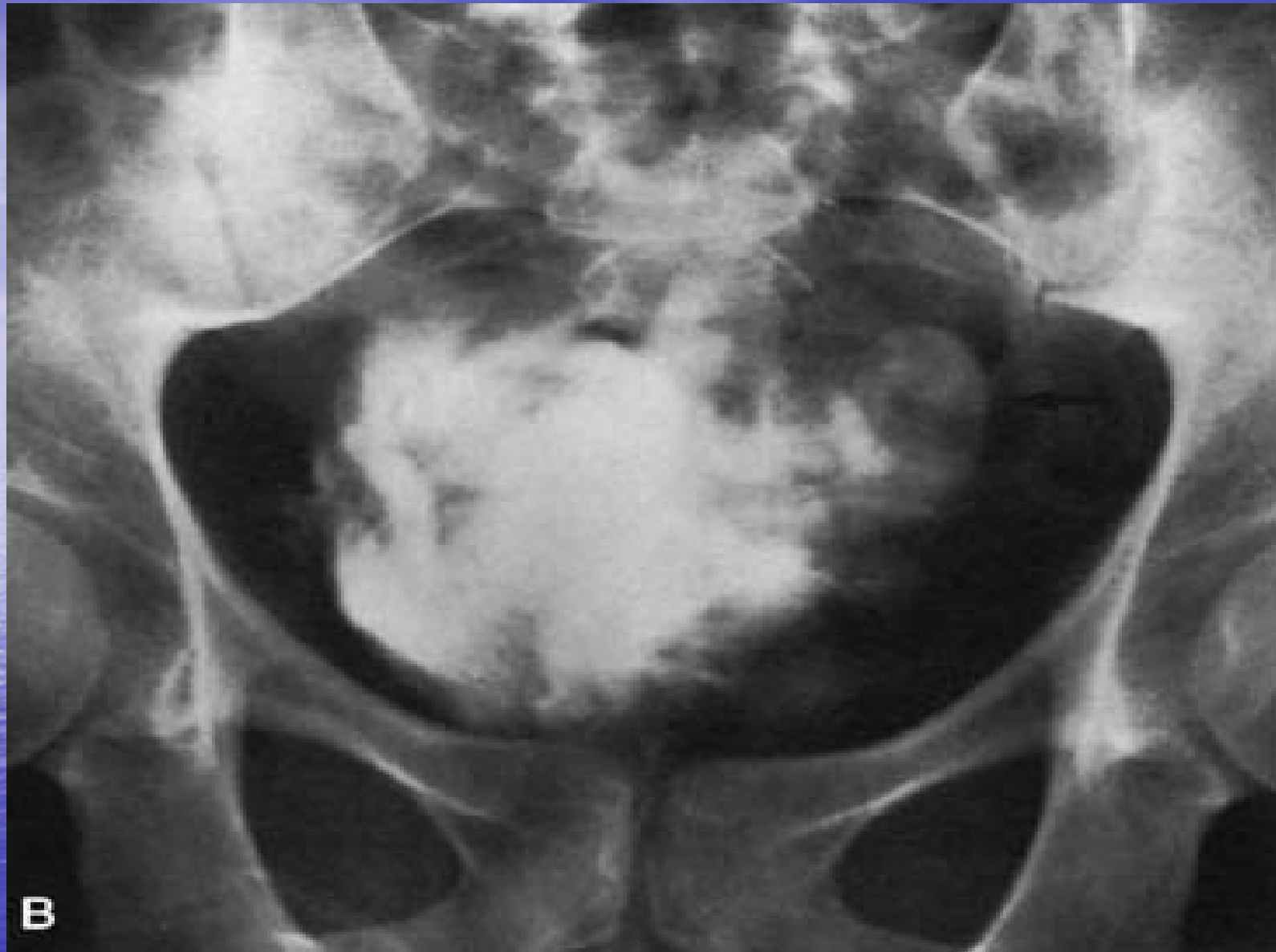

Extraperitoneal rupture of the bladder



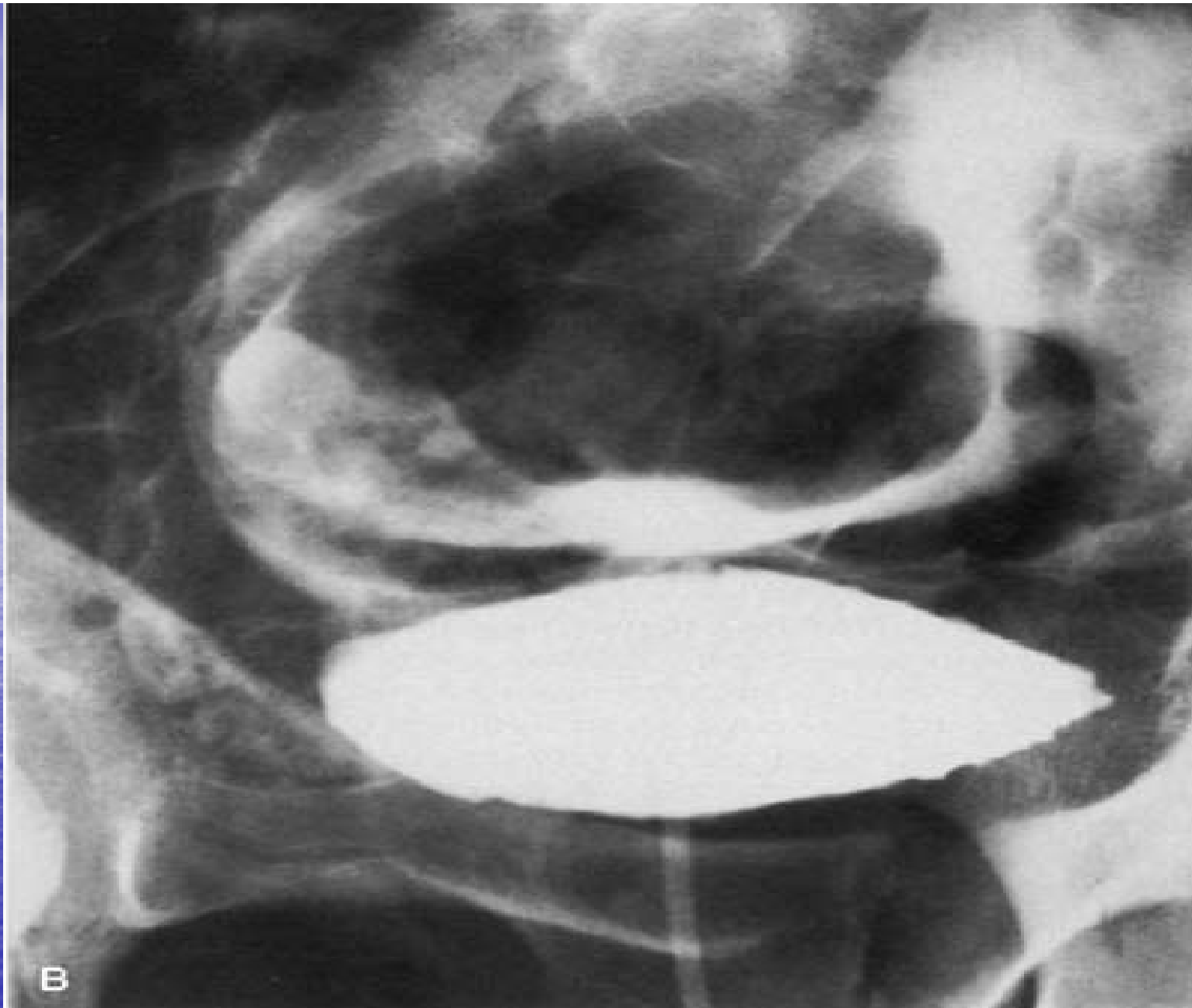

Intraperitoneal rupture of the bladder

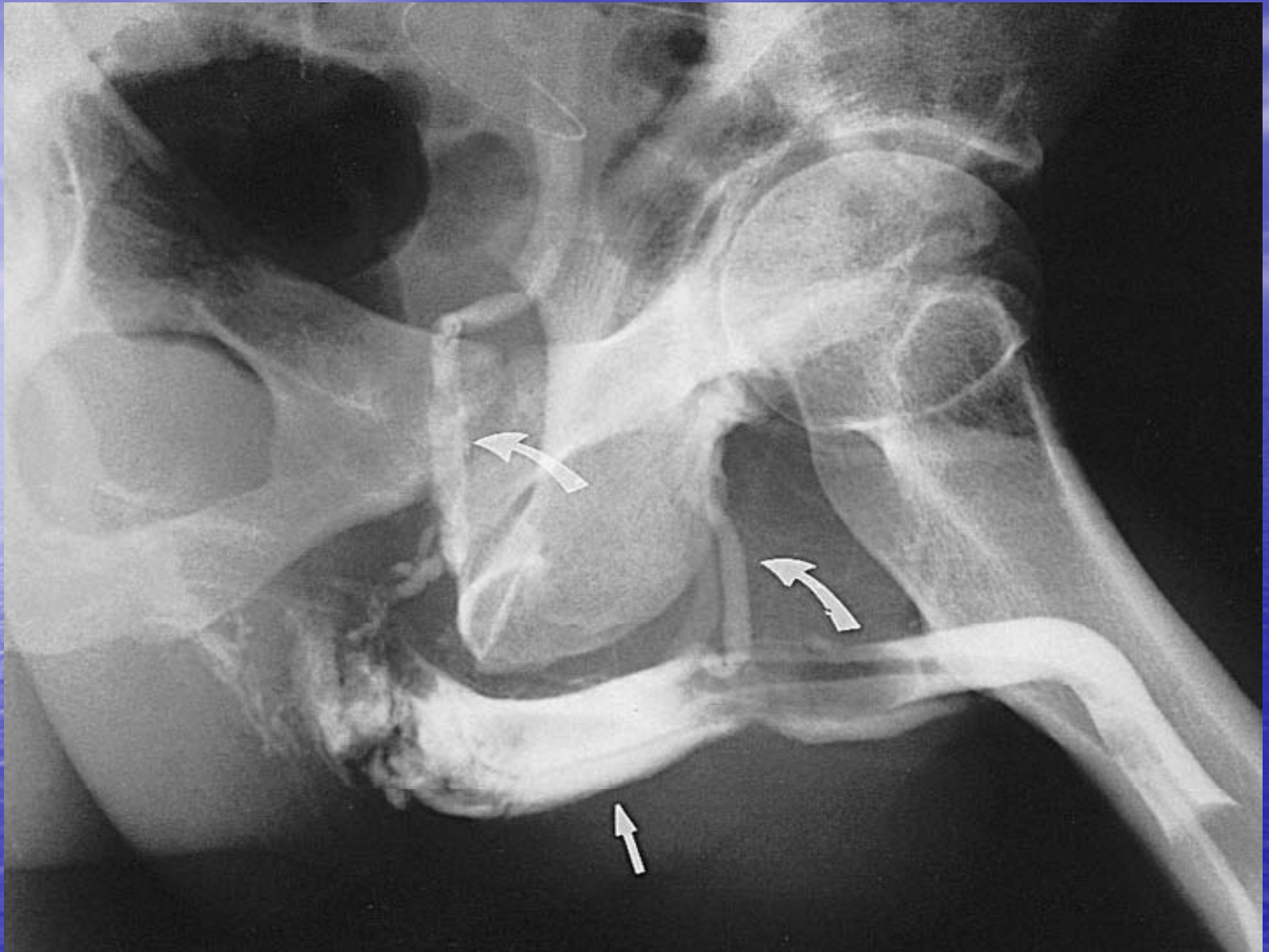

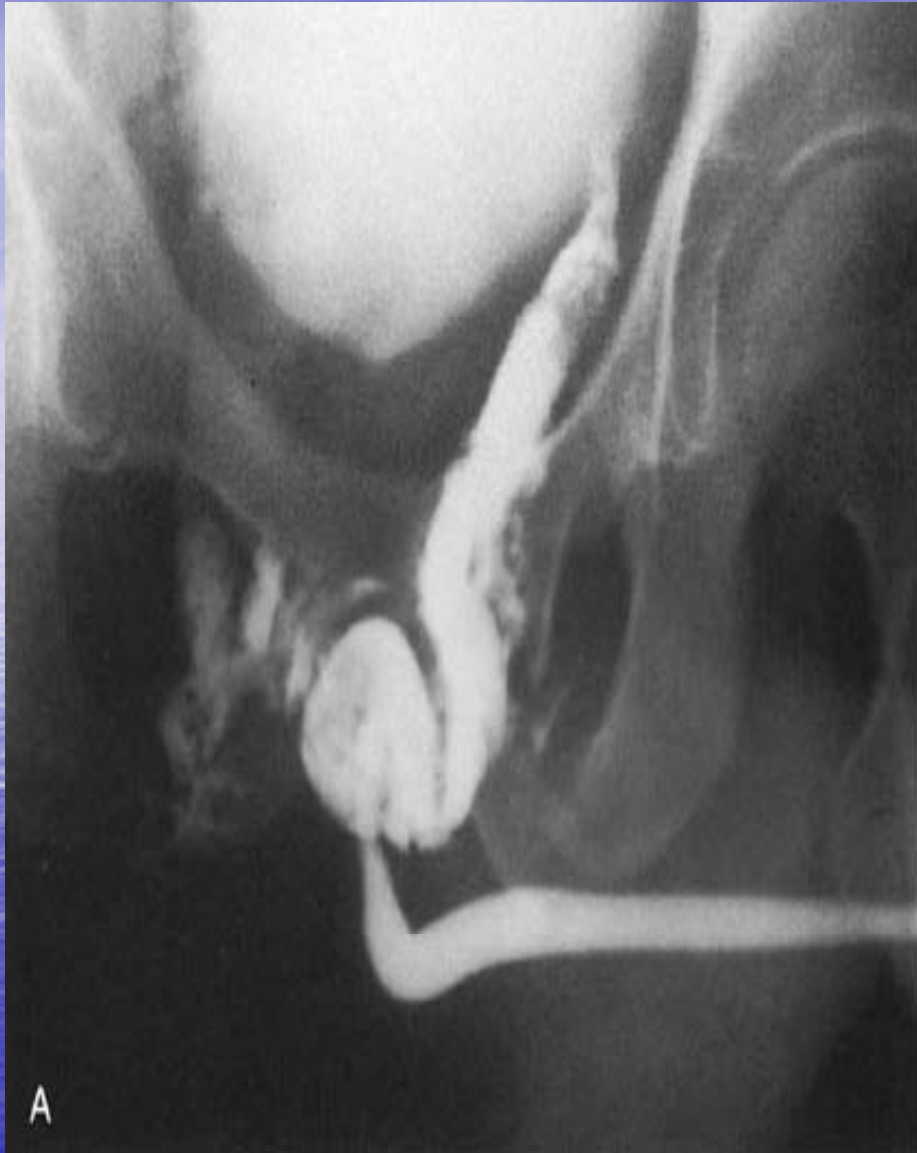

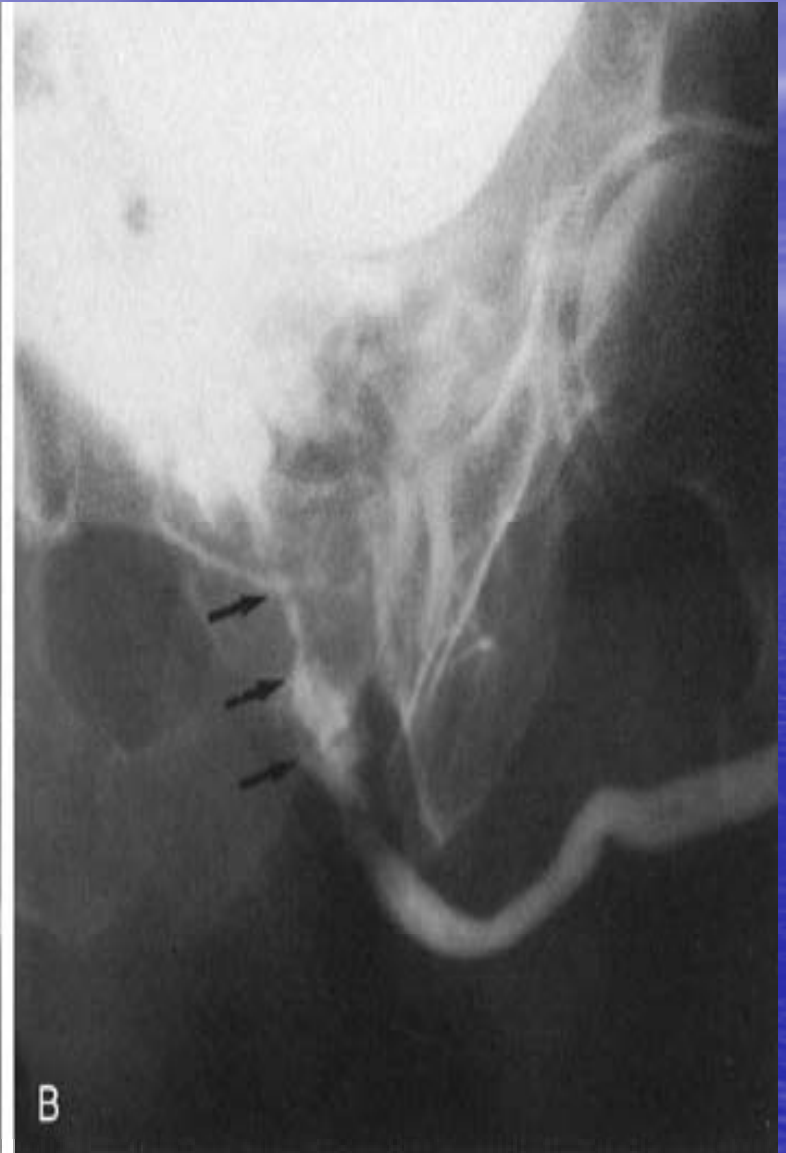

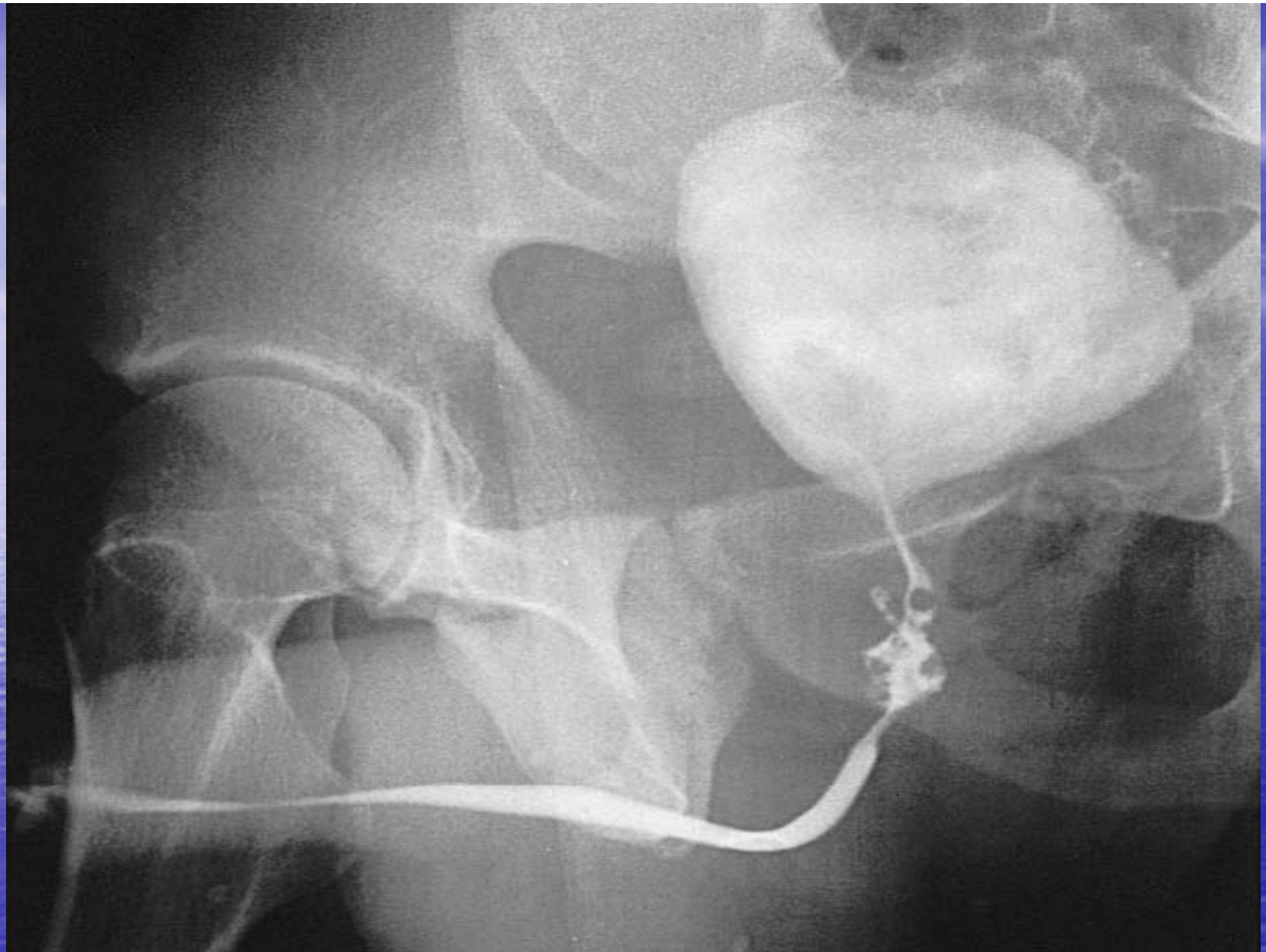

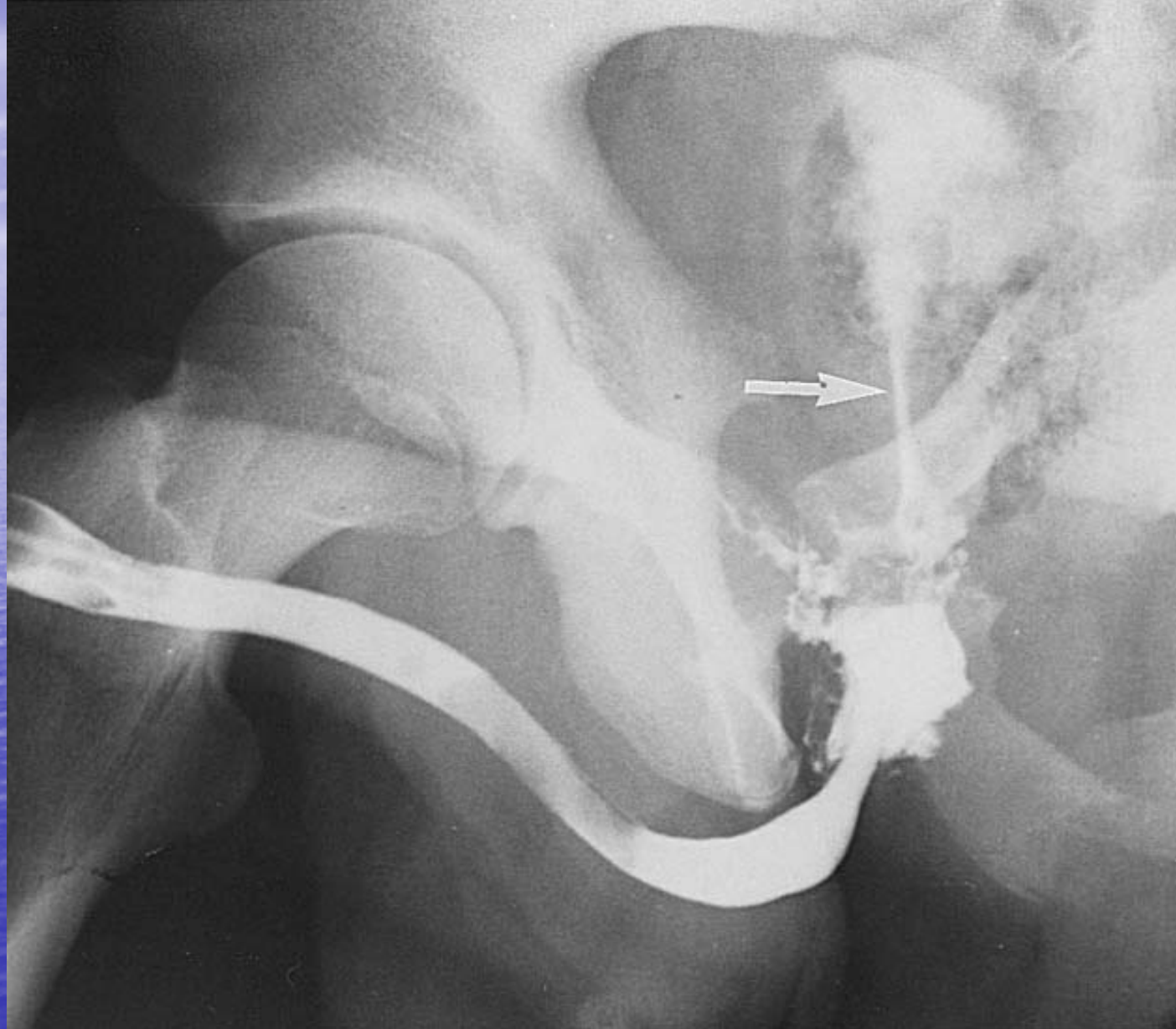

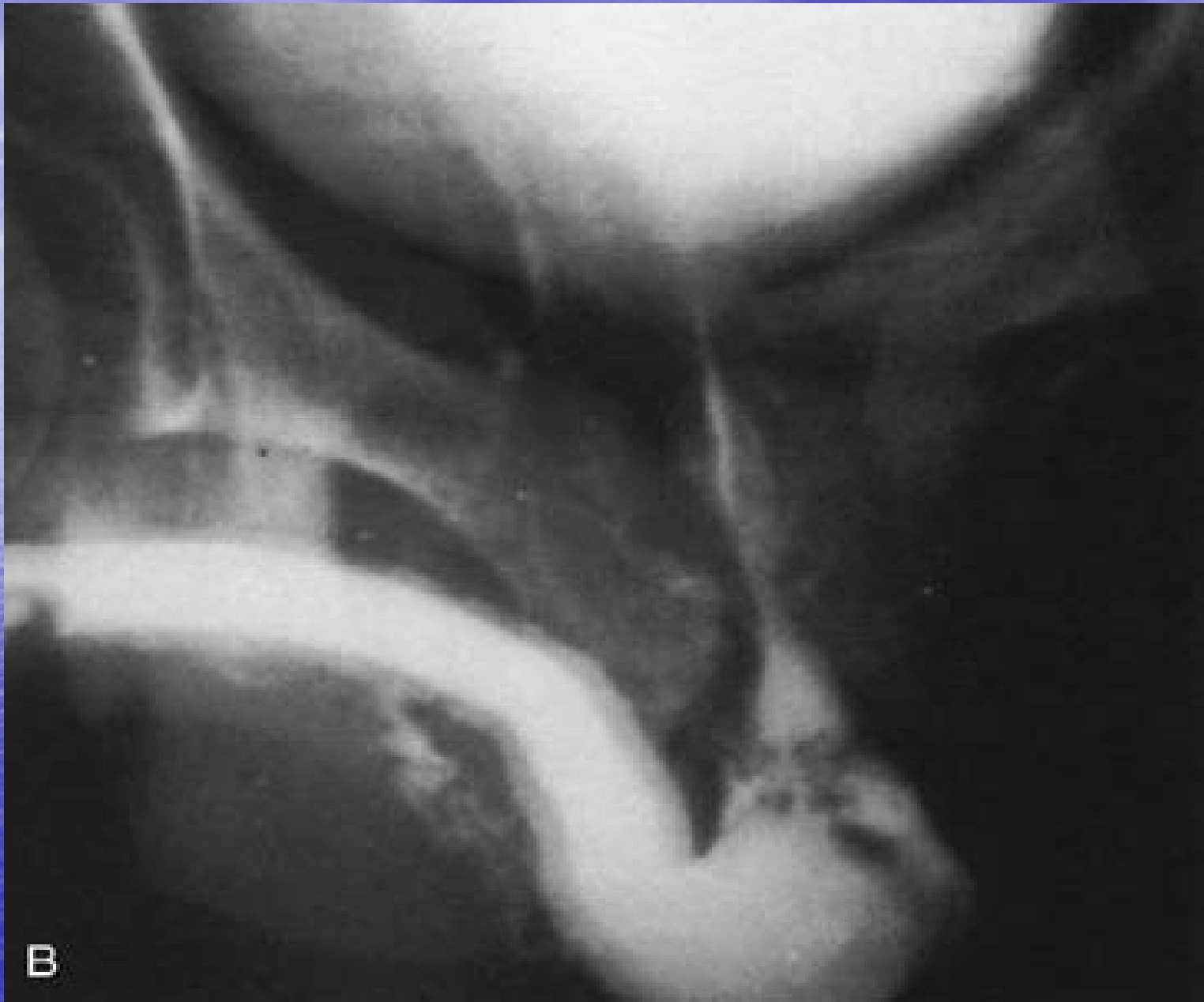

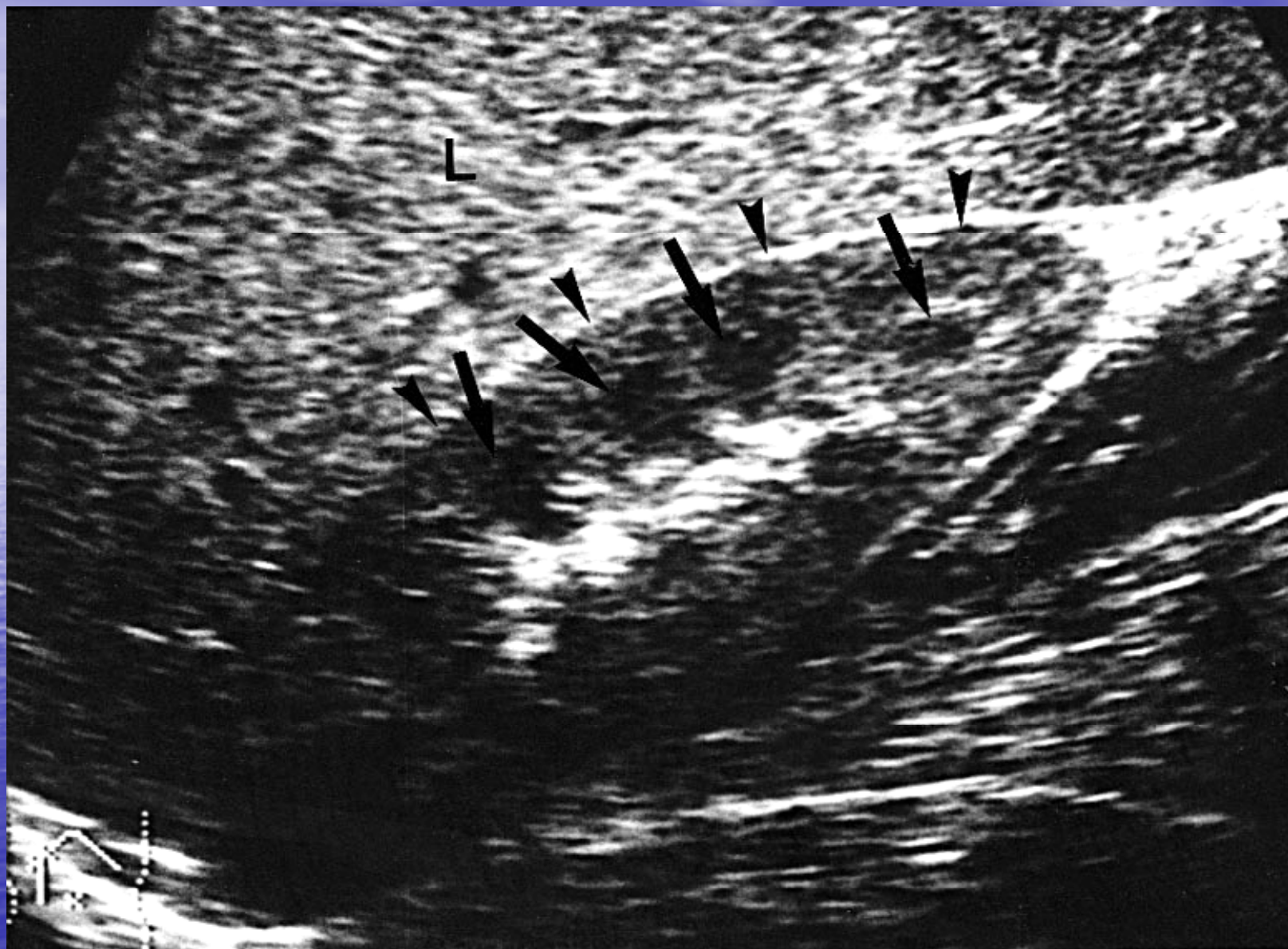

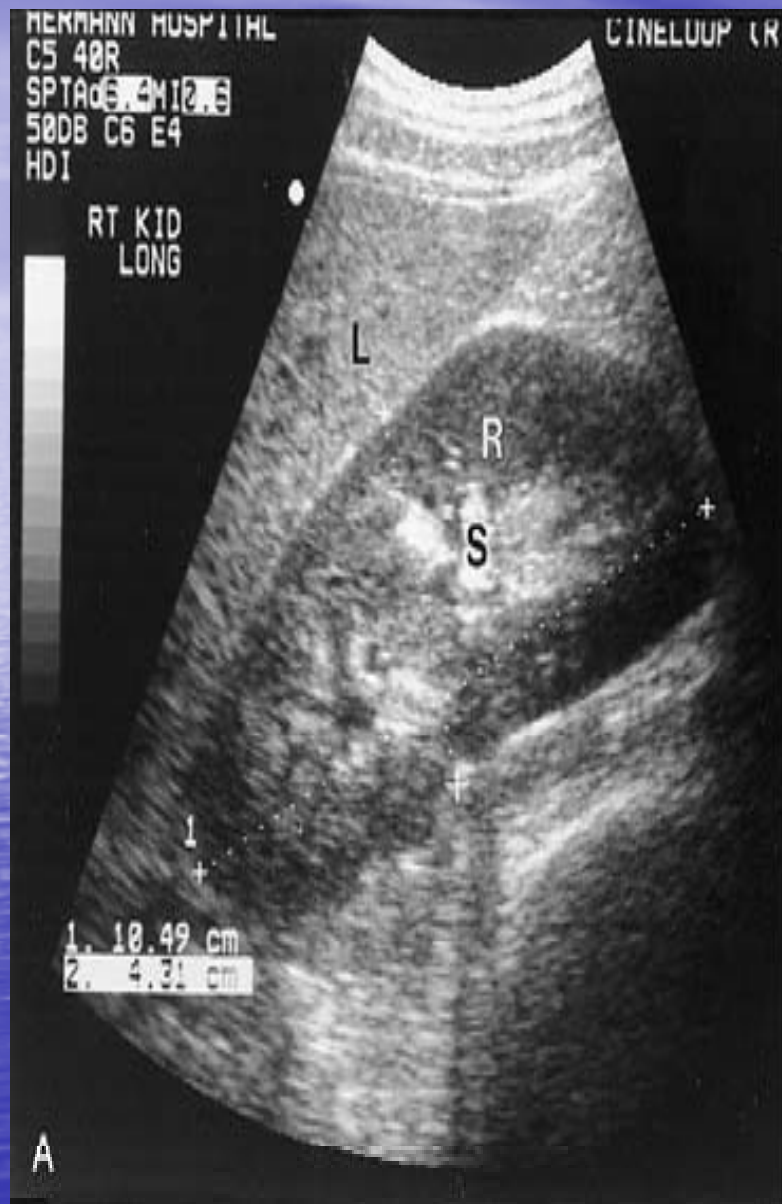

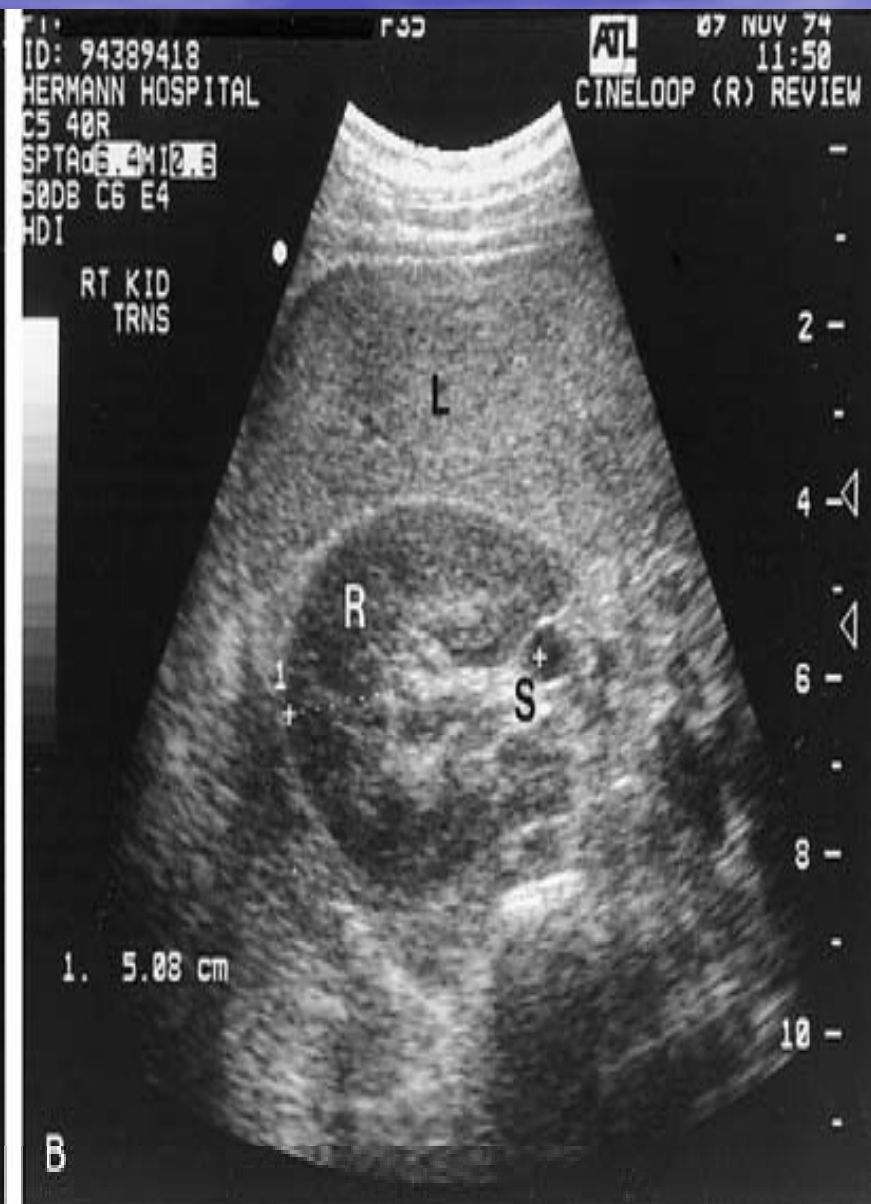

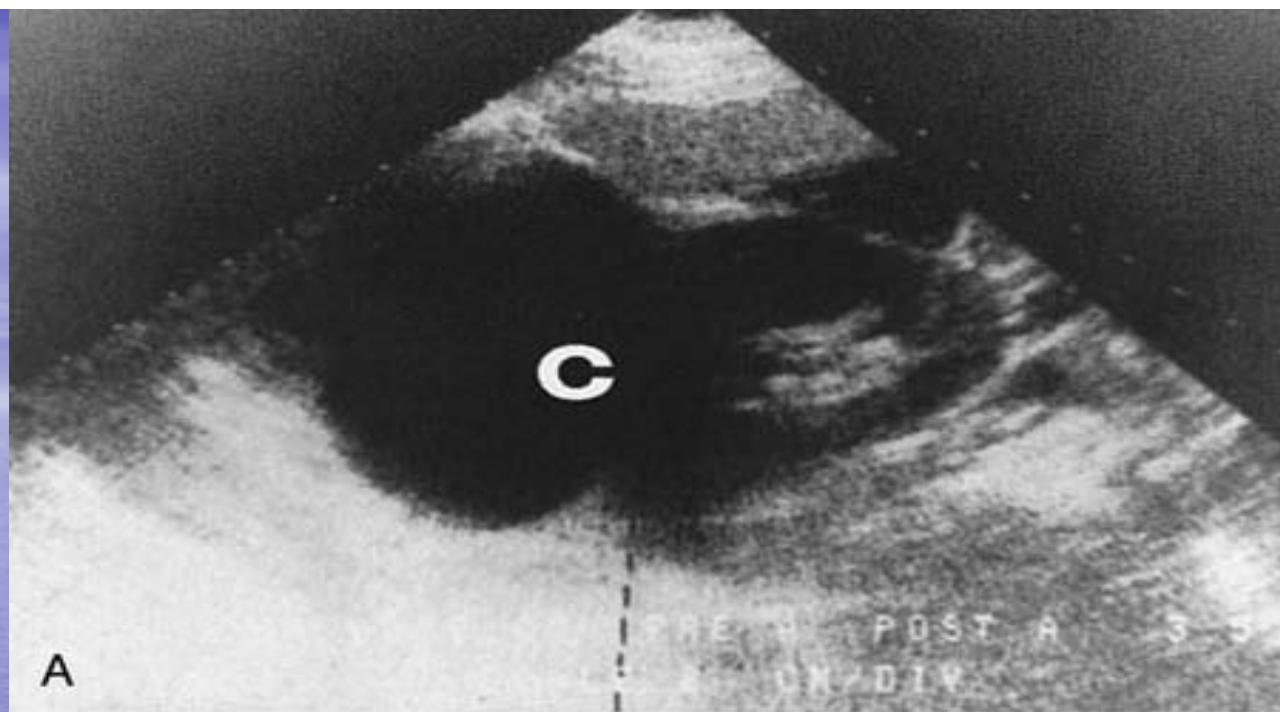

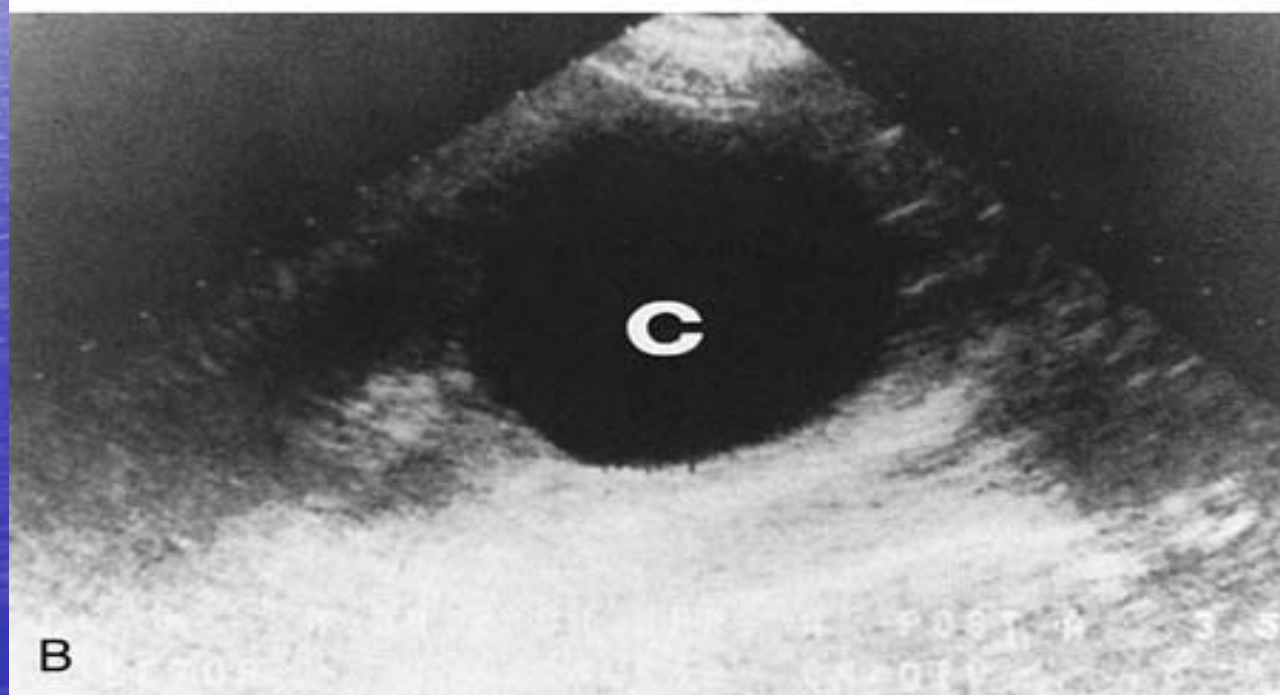

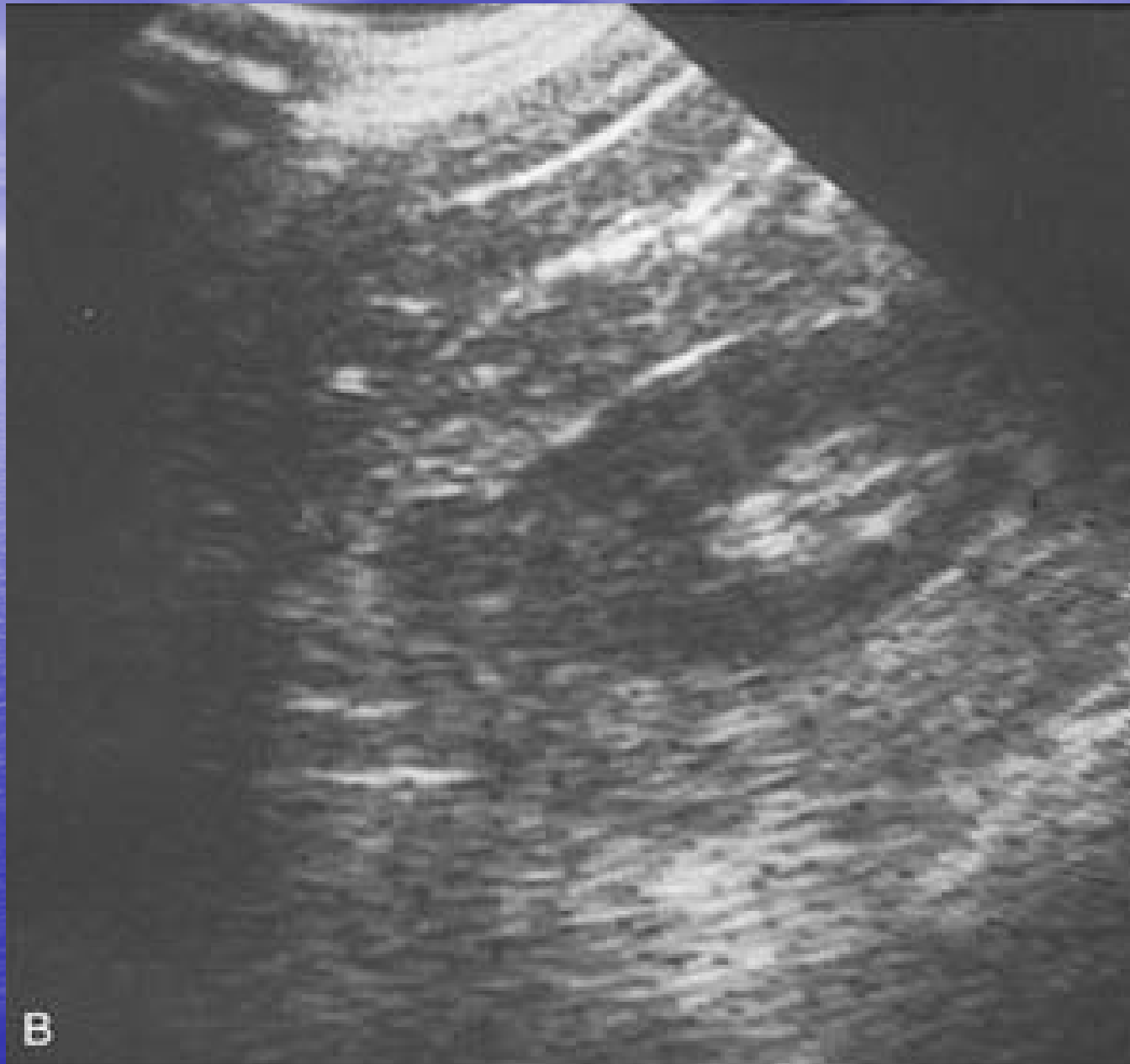

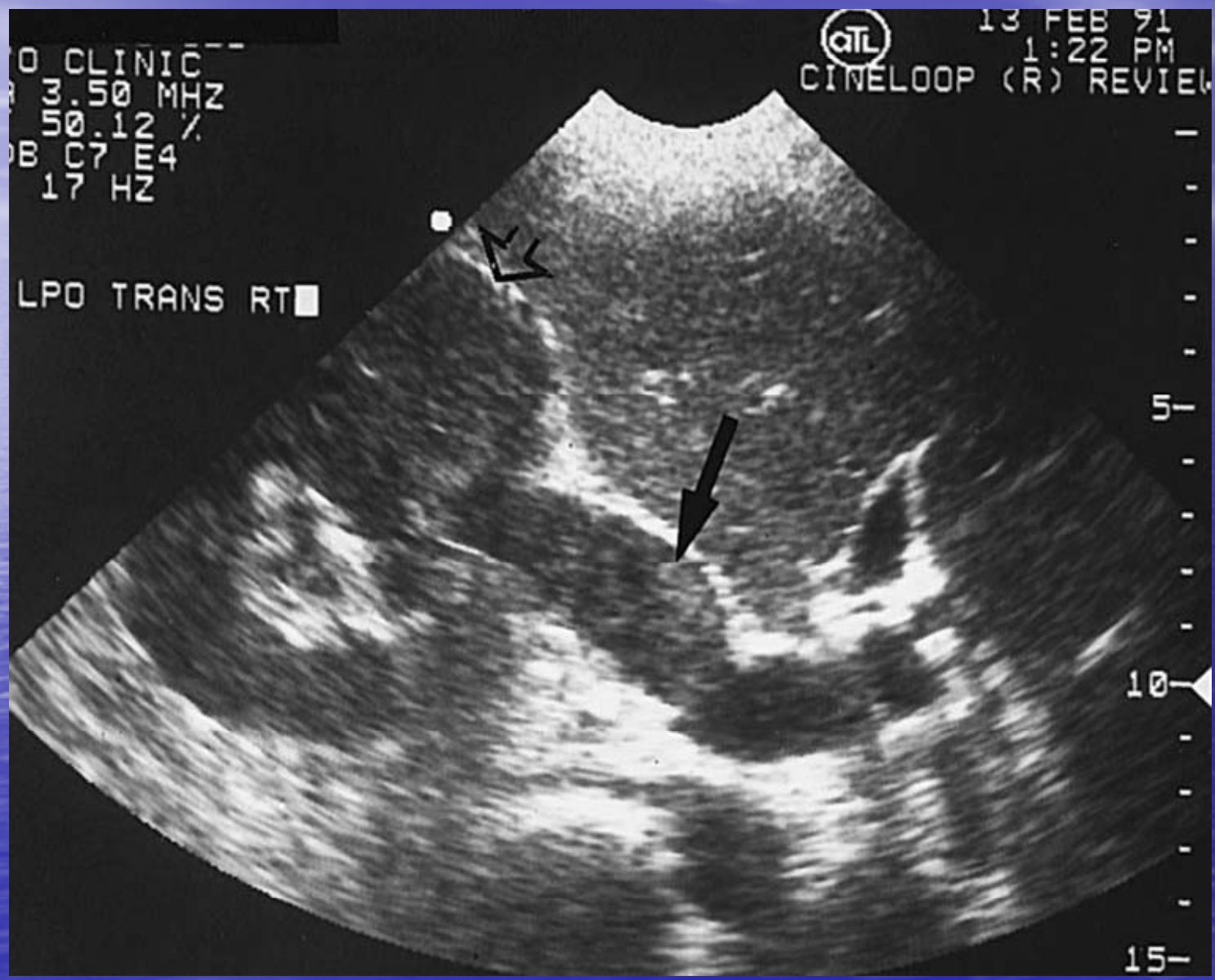

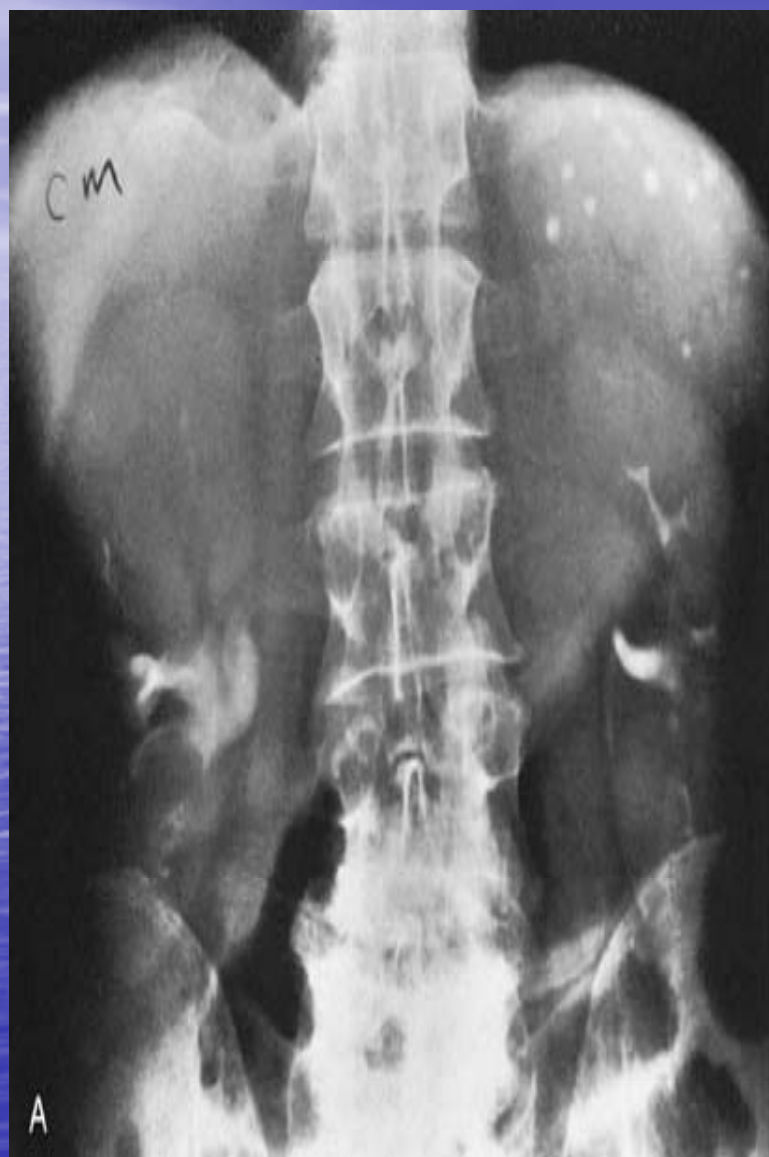

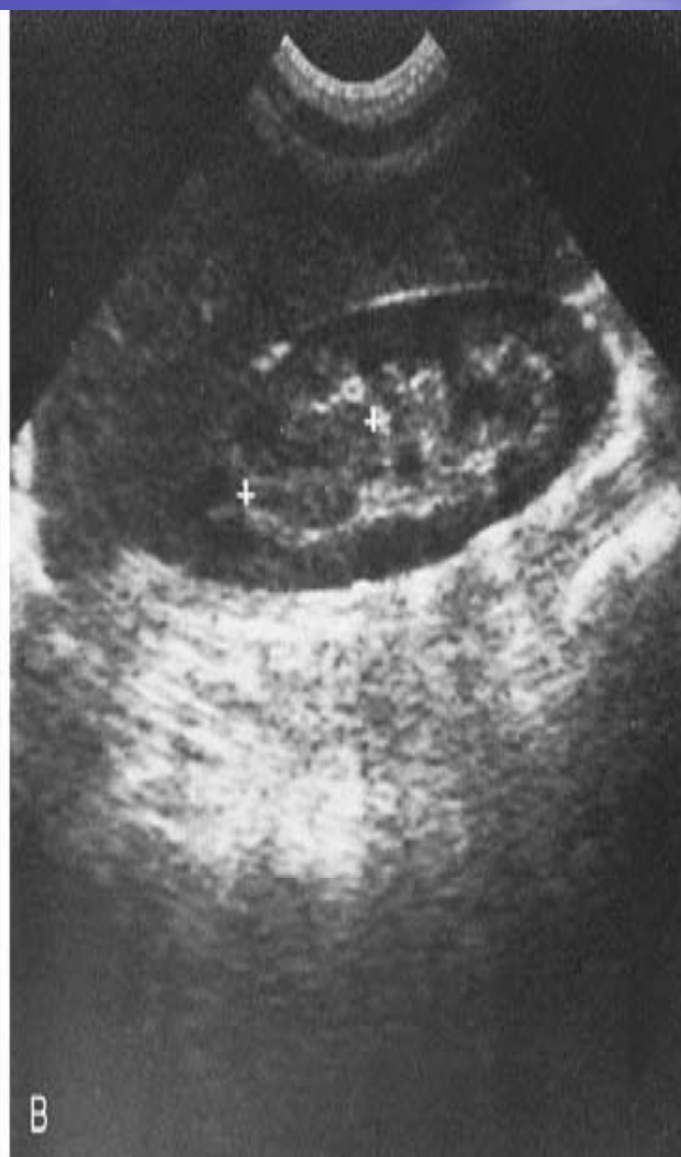

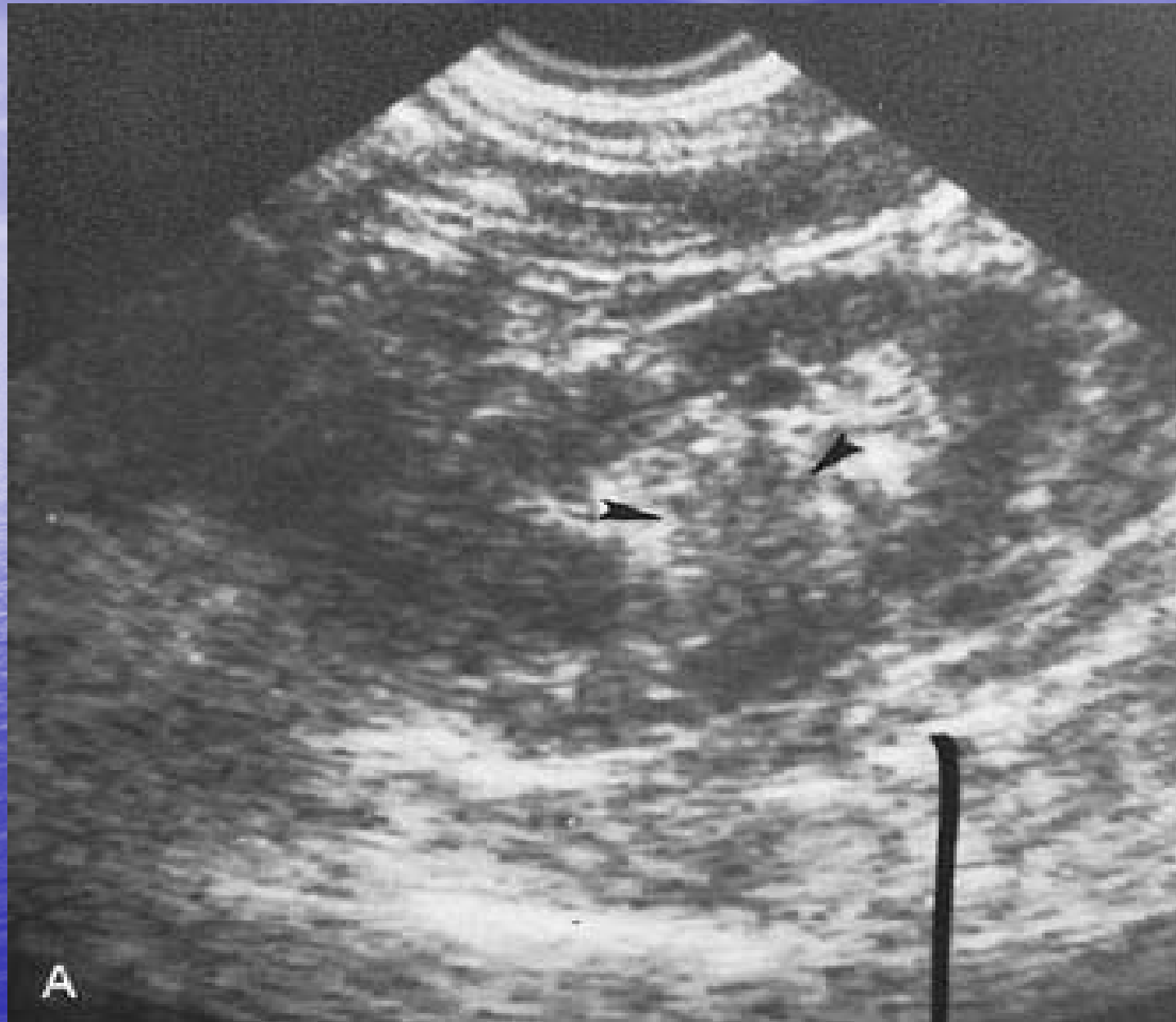

RAYO CLINIC

LIVER HJ

LT Kidney

B







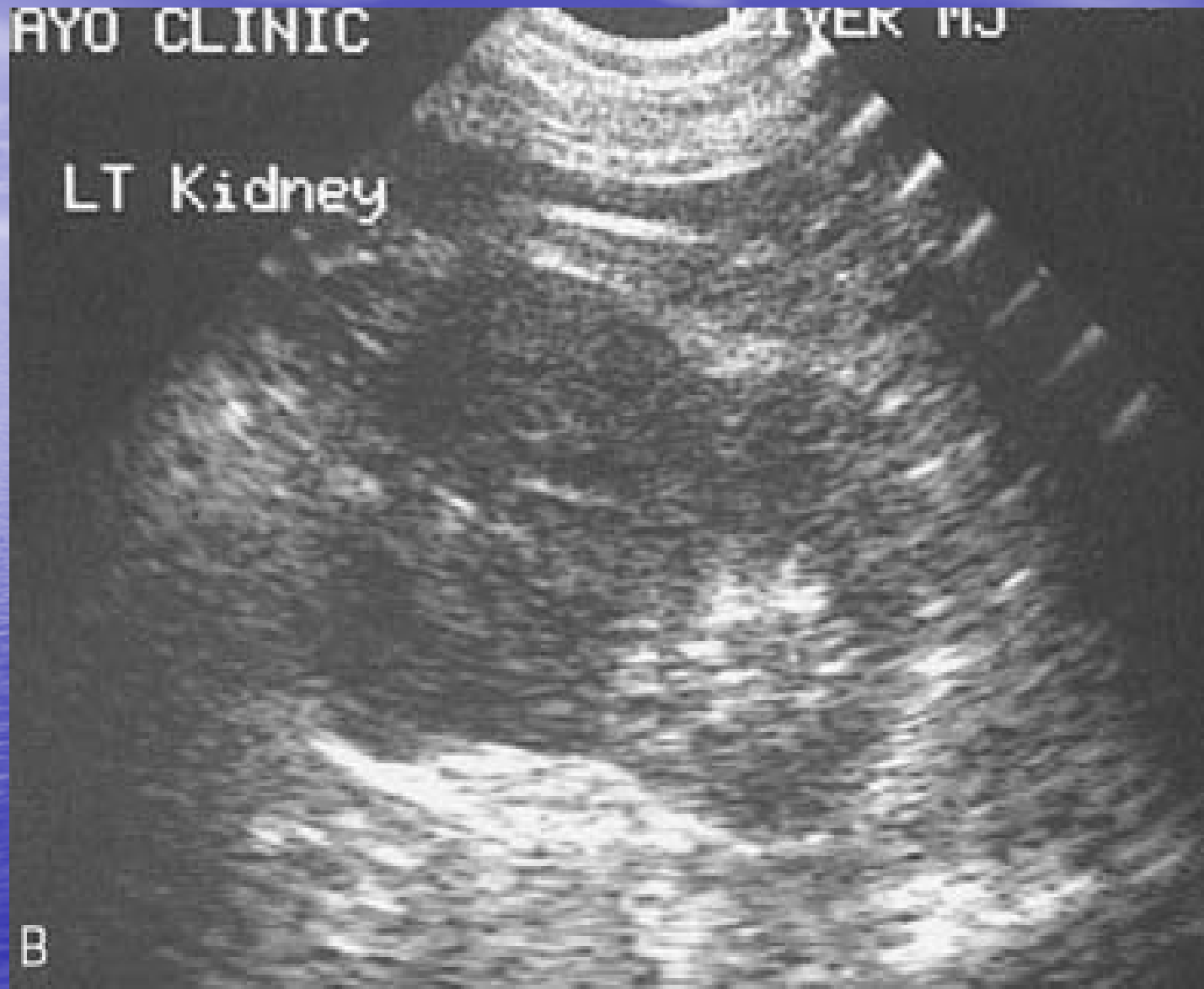

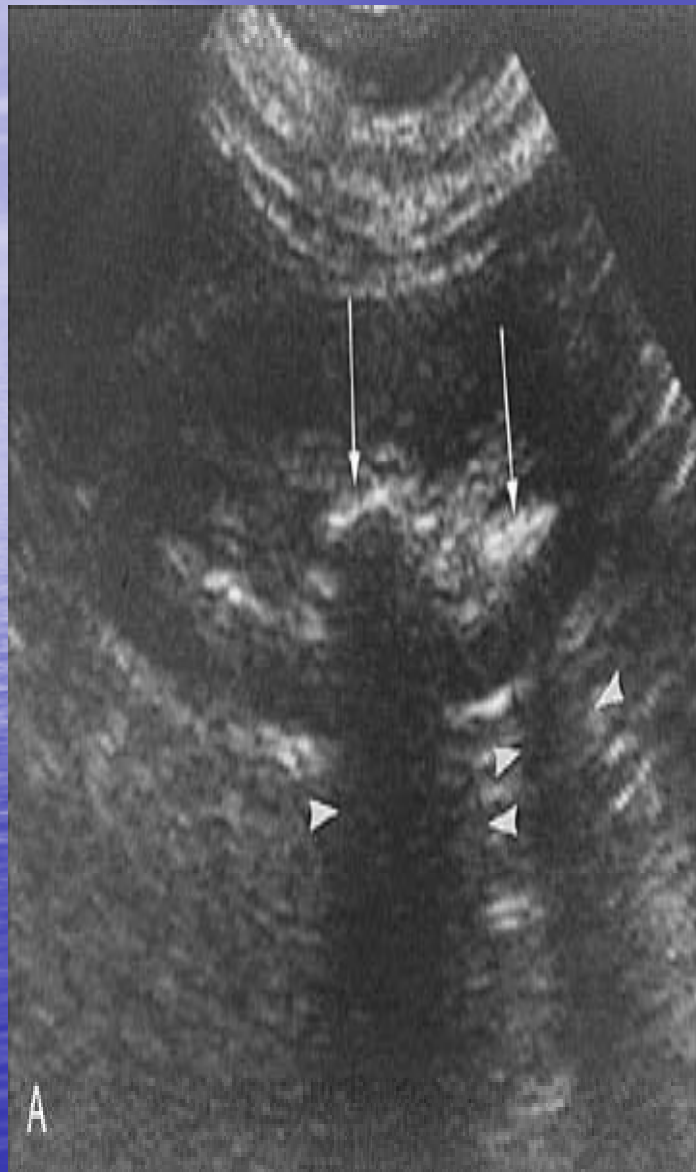

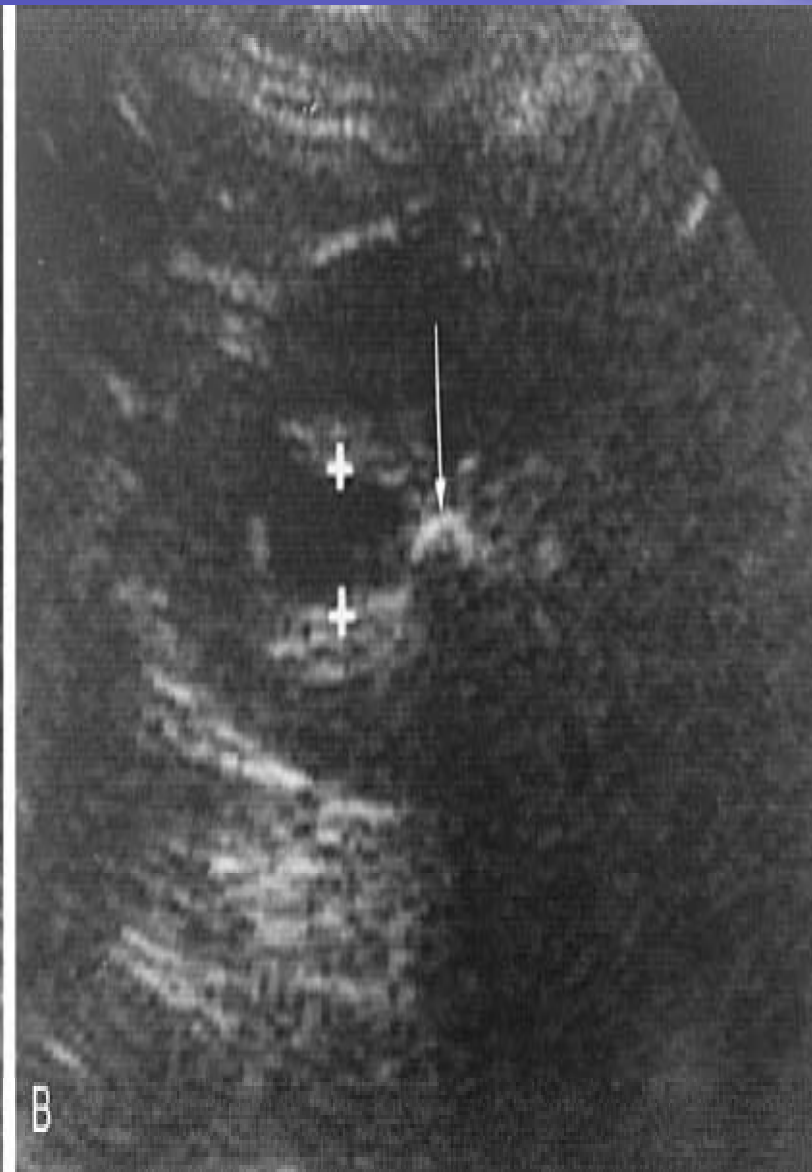

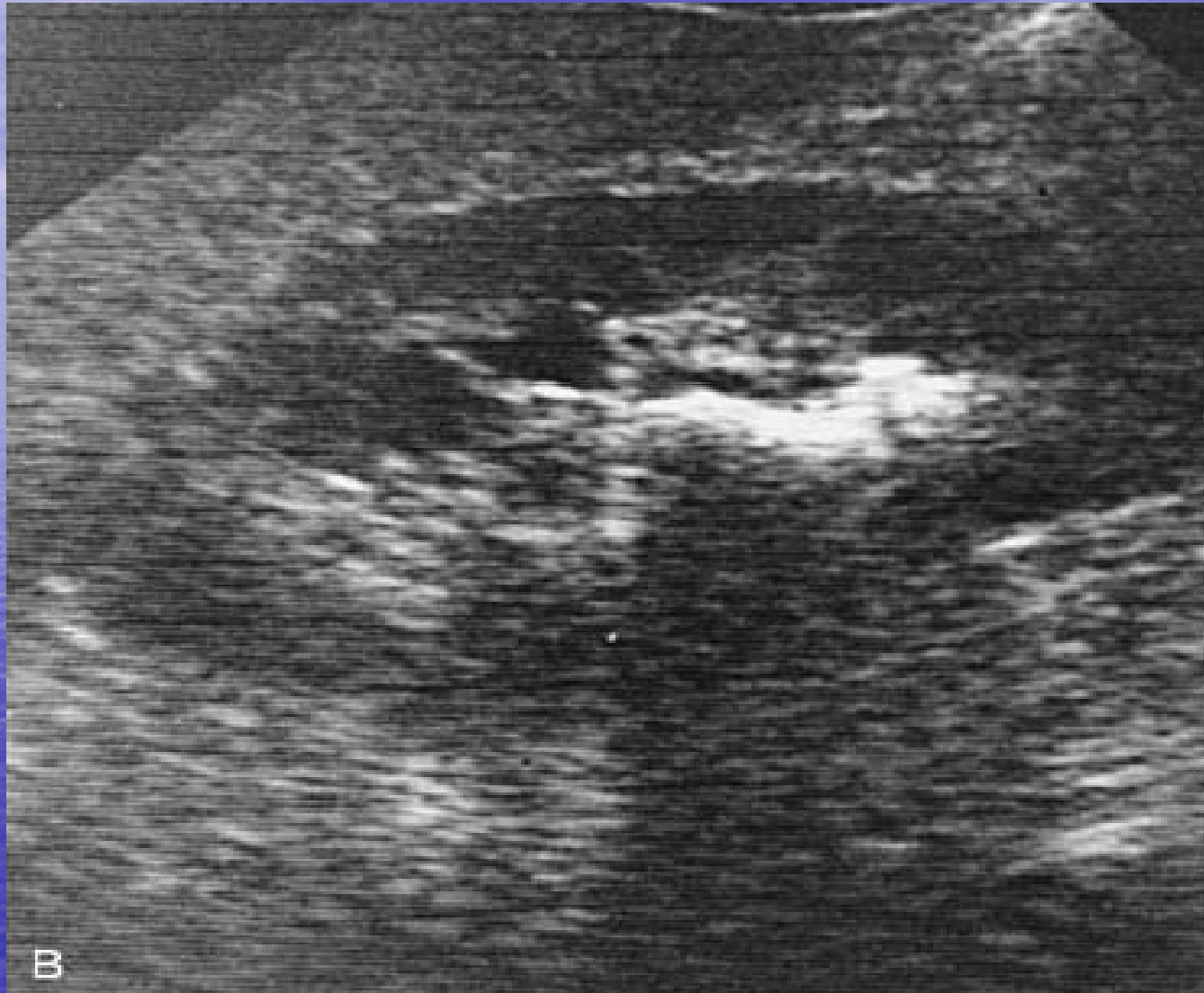

LONG RT KIDNEY
LAT UPPER



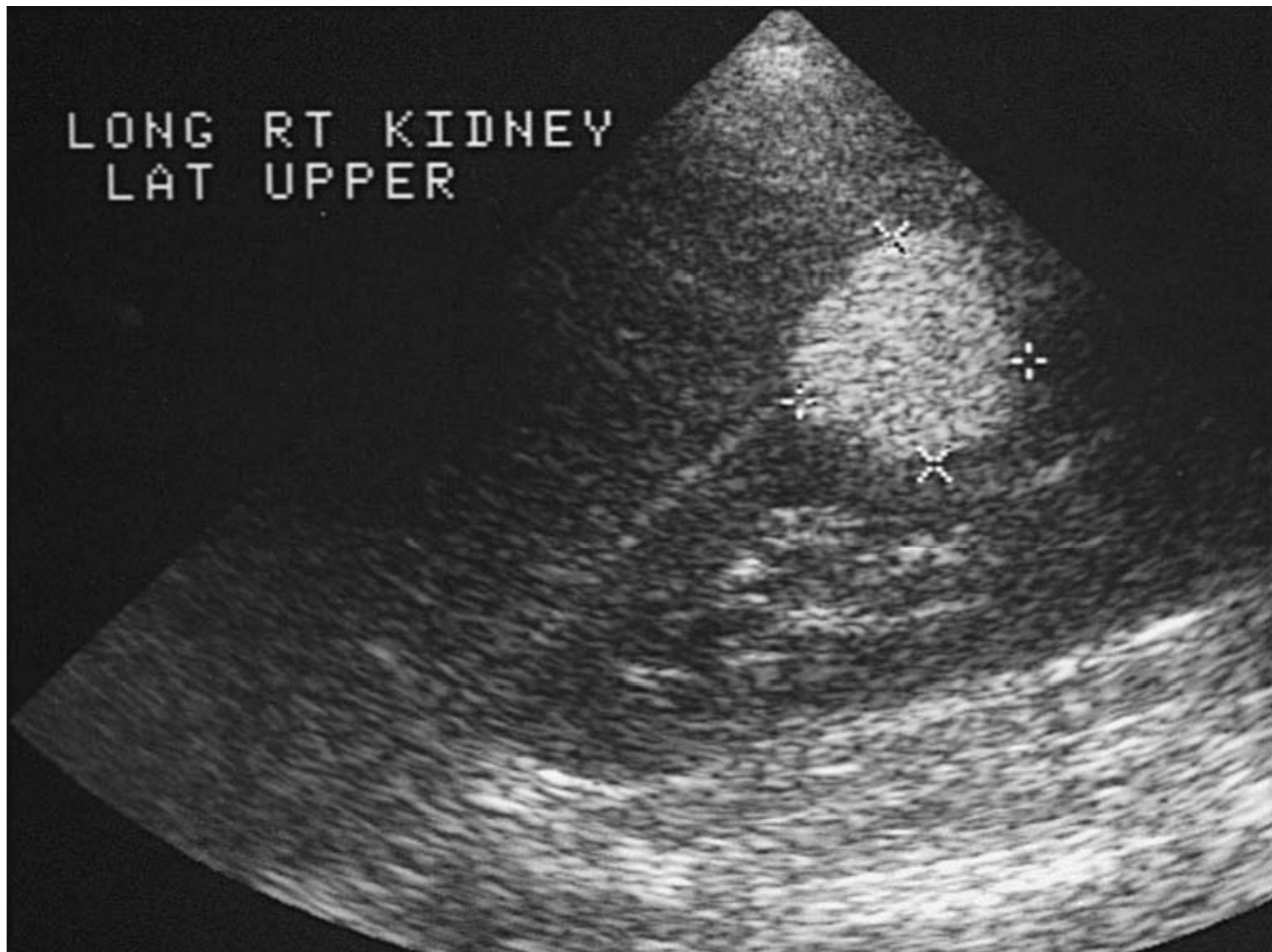

HYO CLINIC

LIVER MS

LT Kidney

B



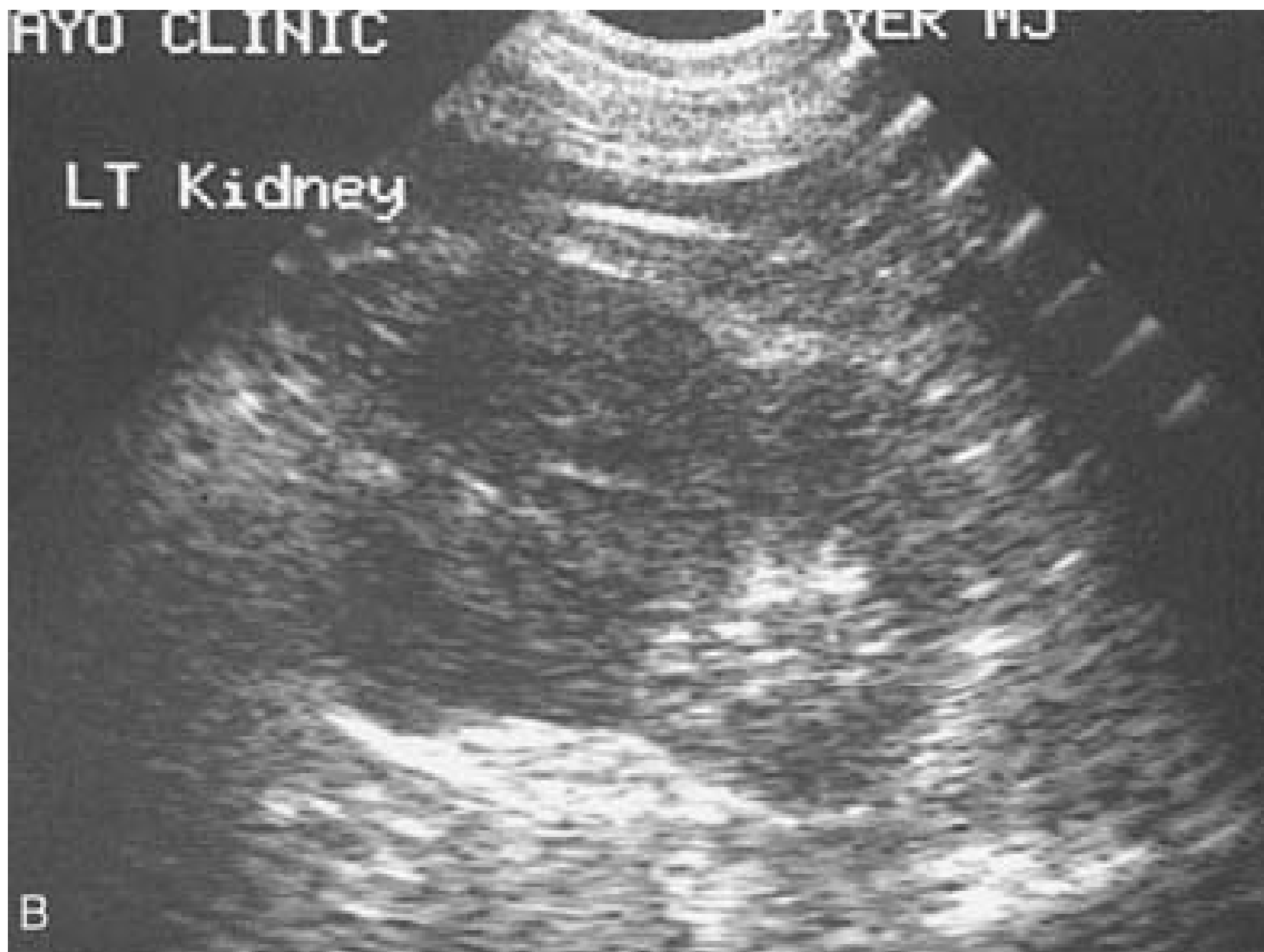

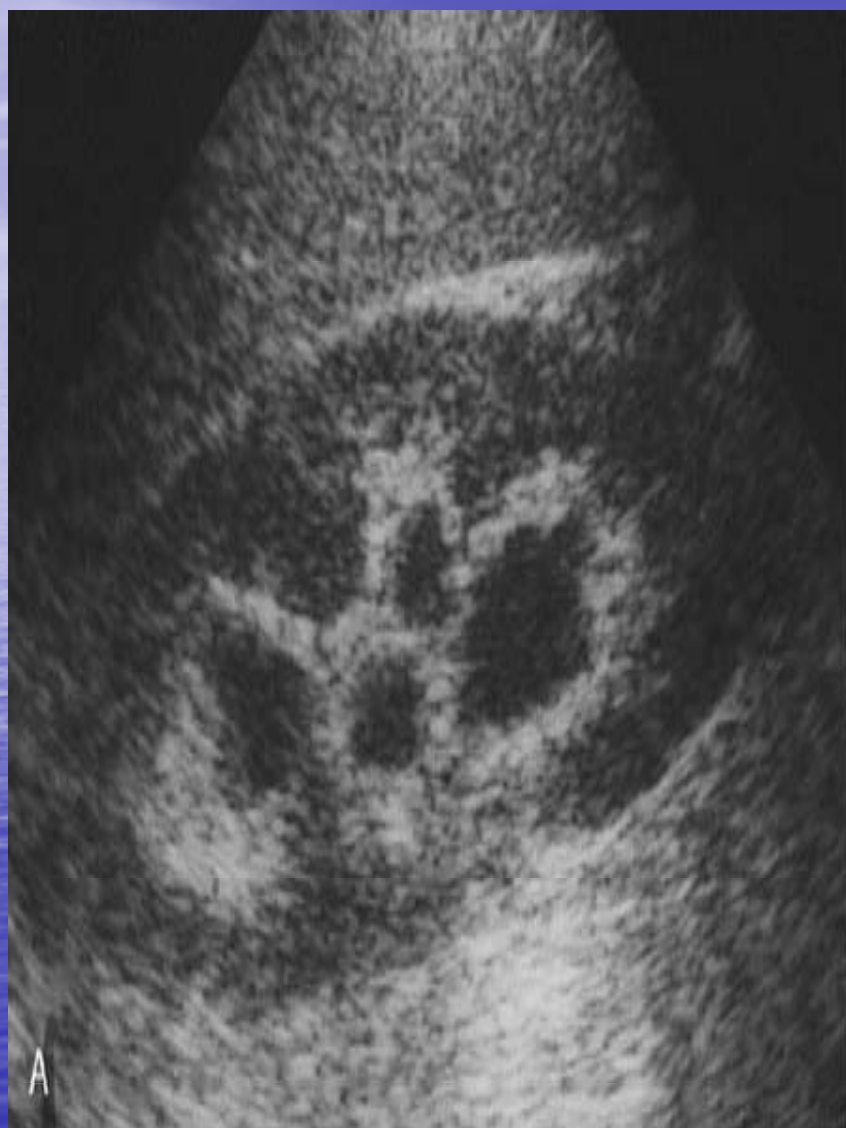

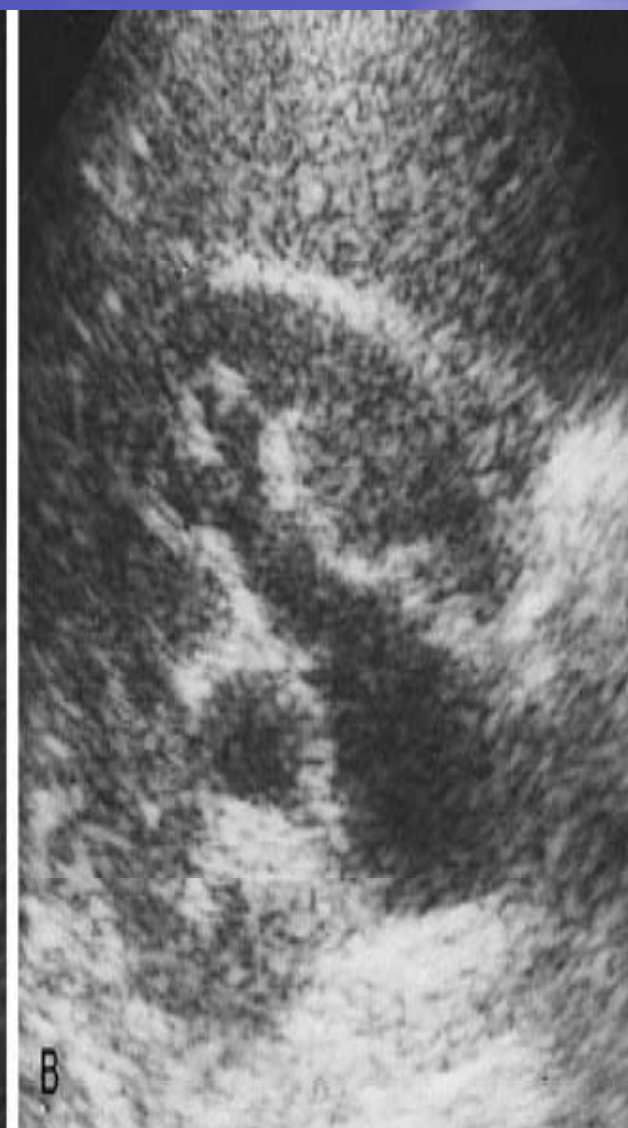

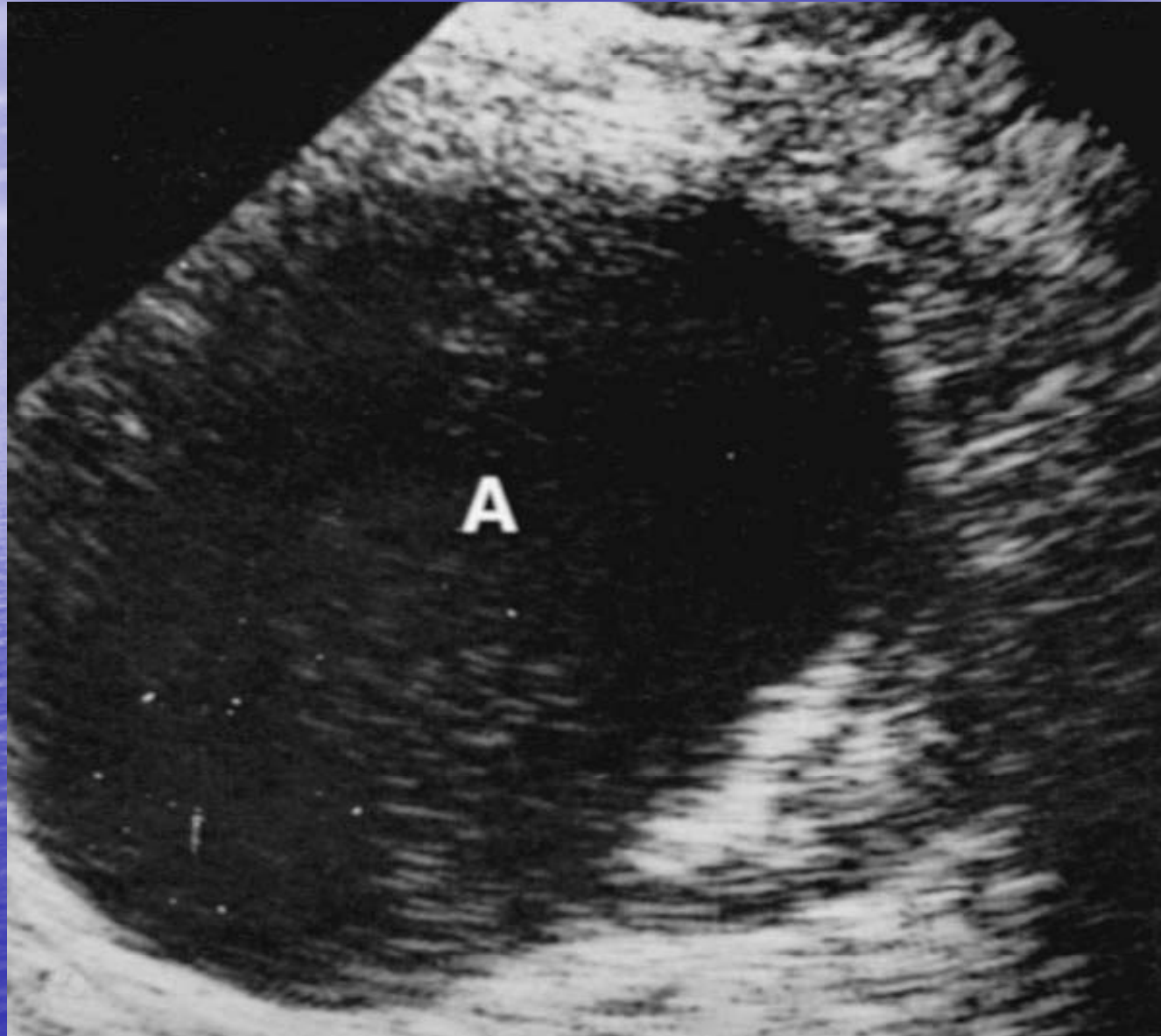

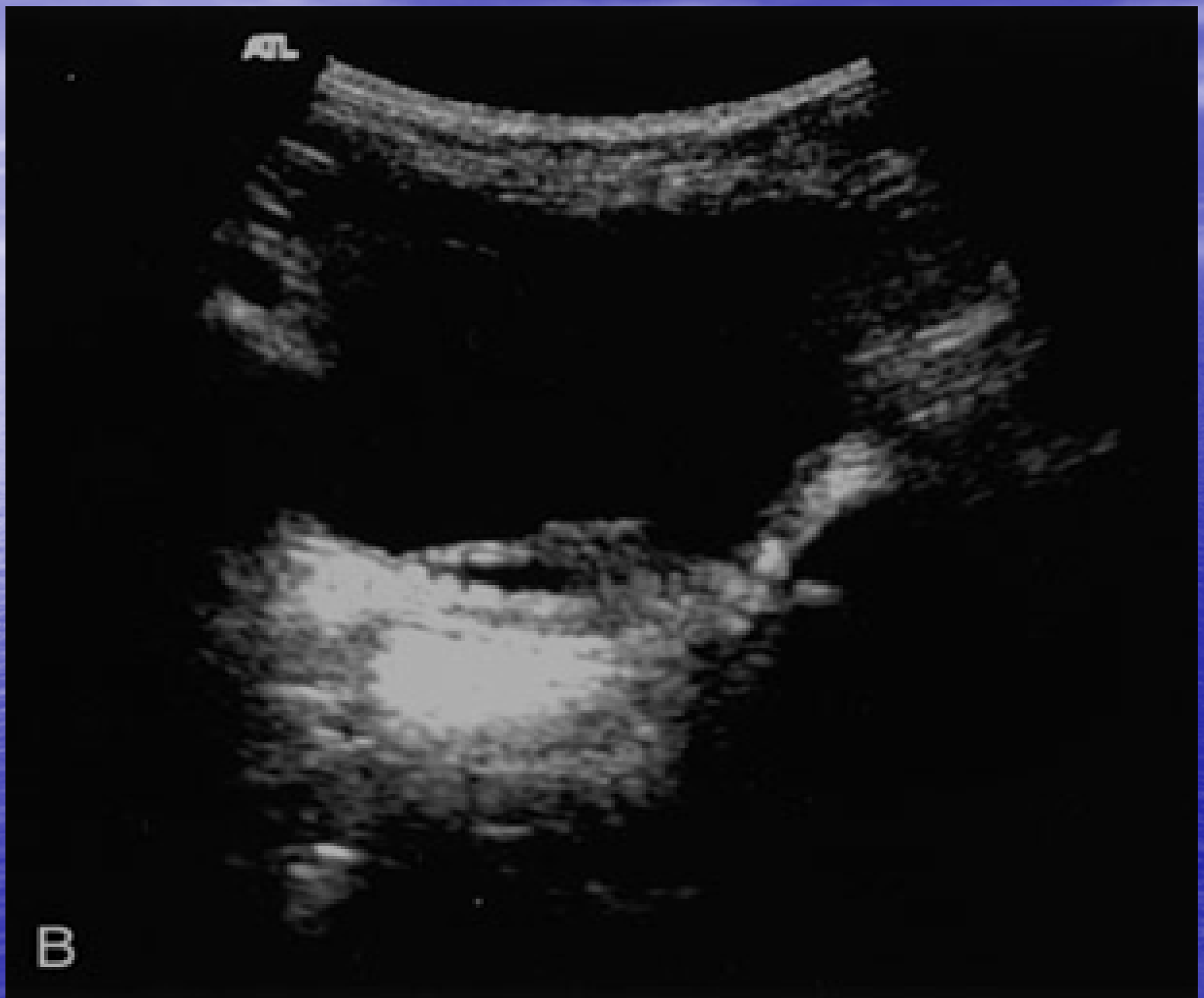

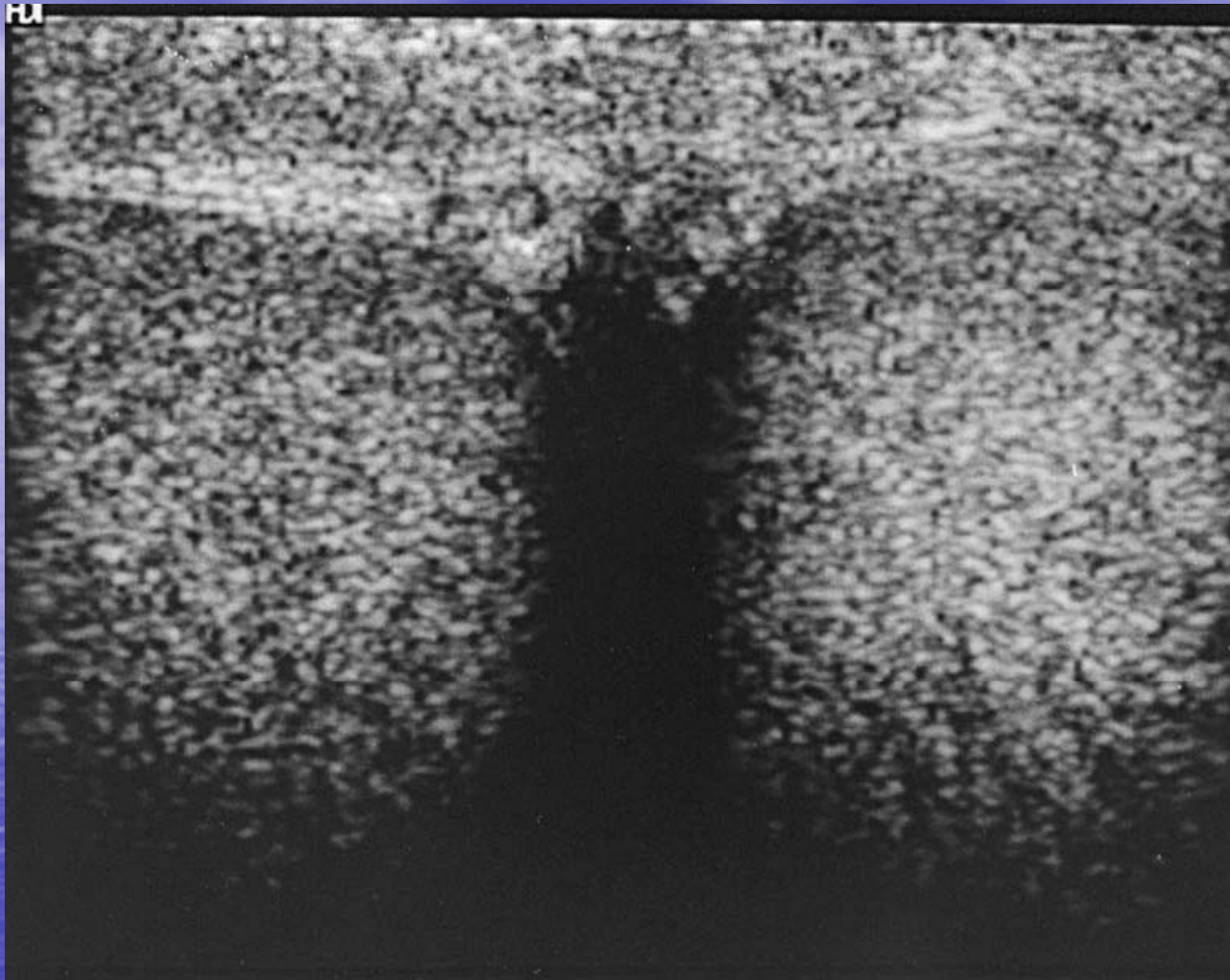

Normal testis are homogenous and symmetrical



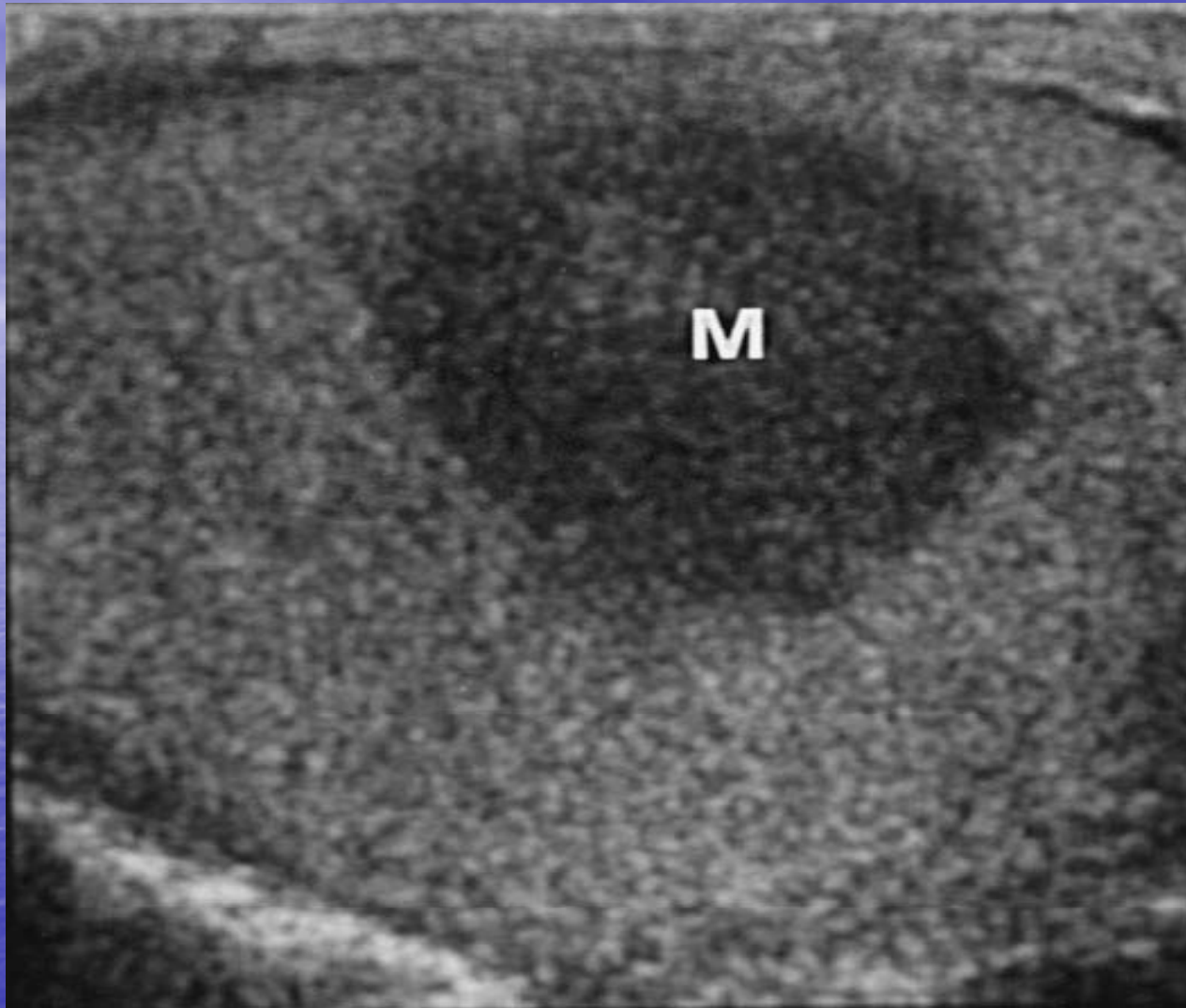

Testicular tumor

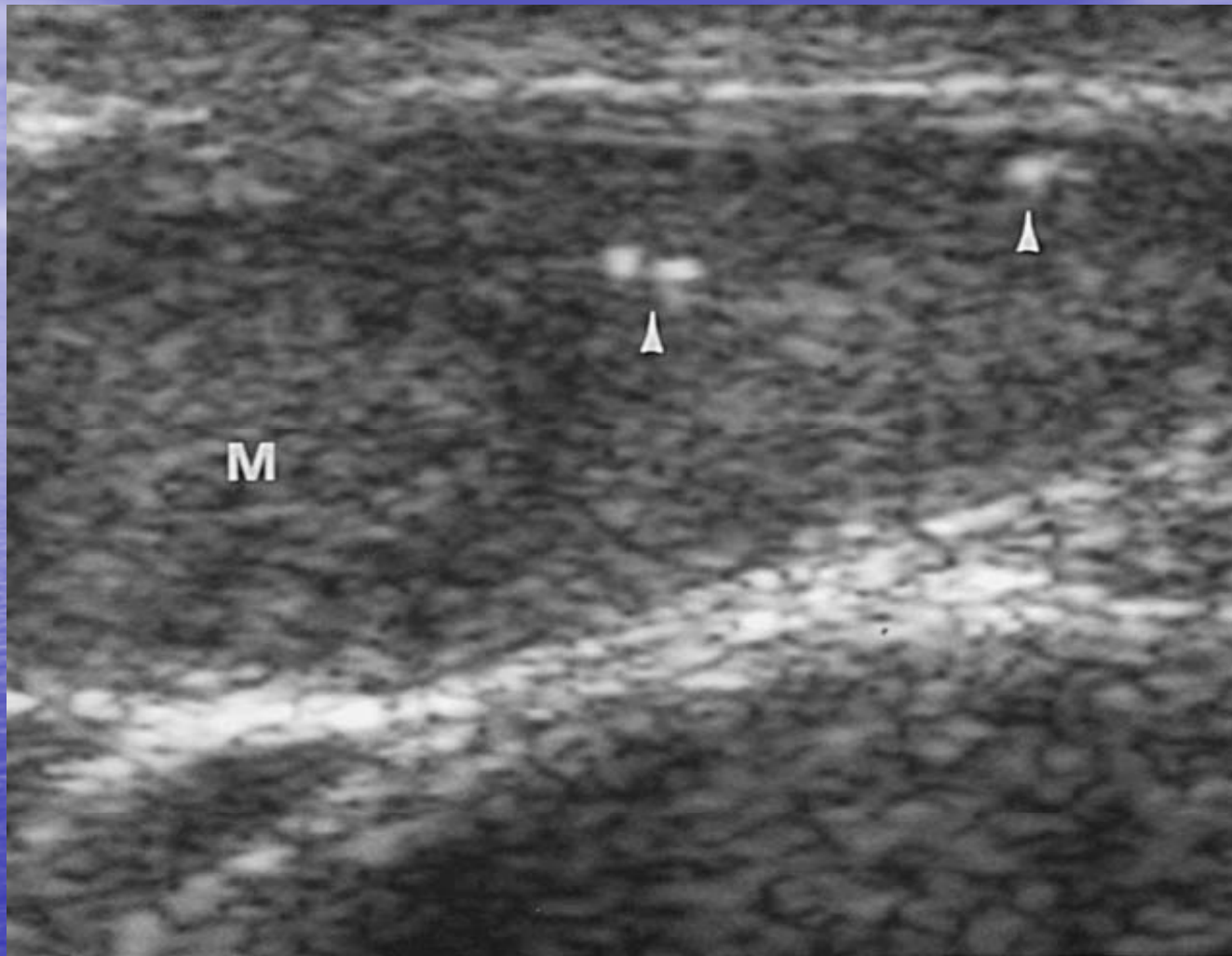

seminoma

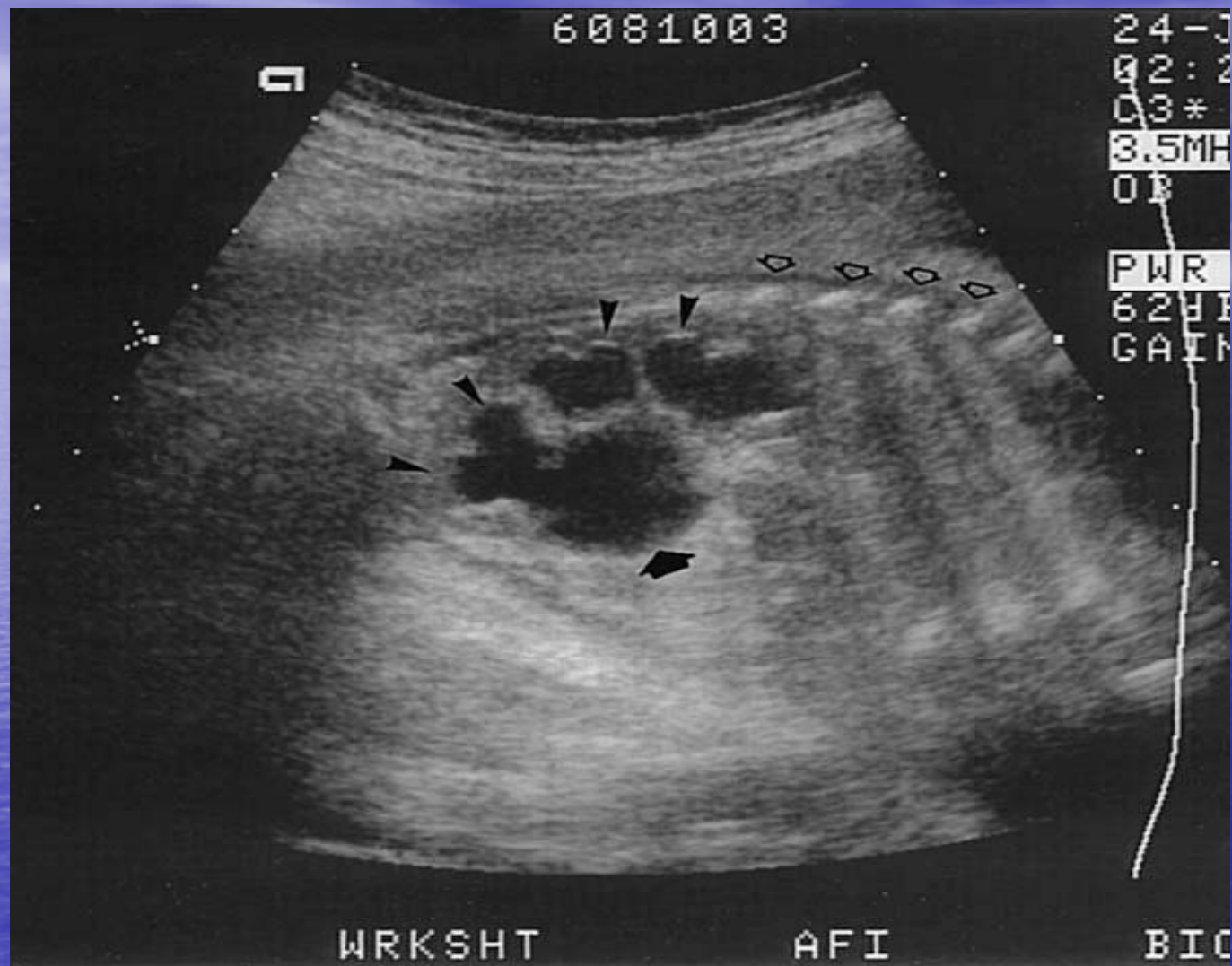

Pre-natal hydronephrosis

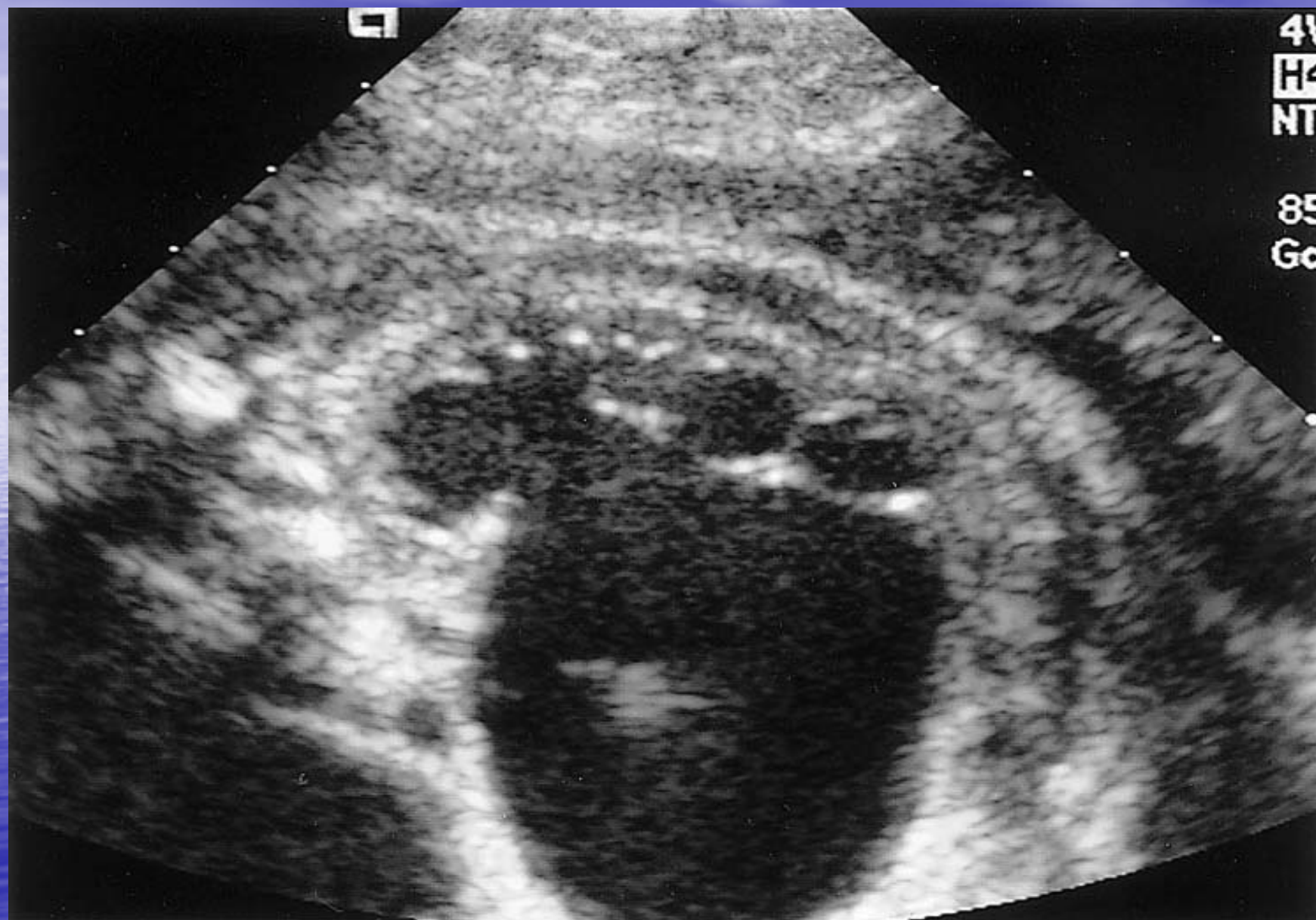

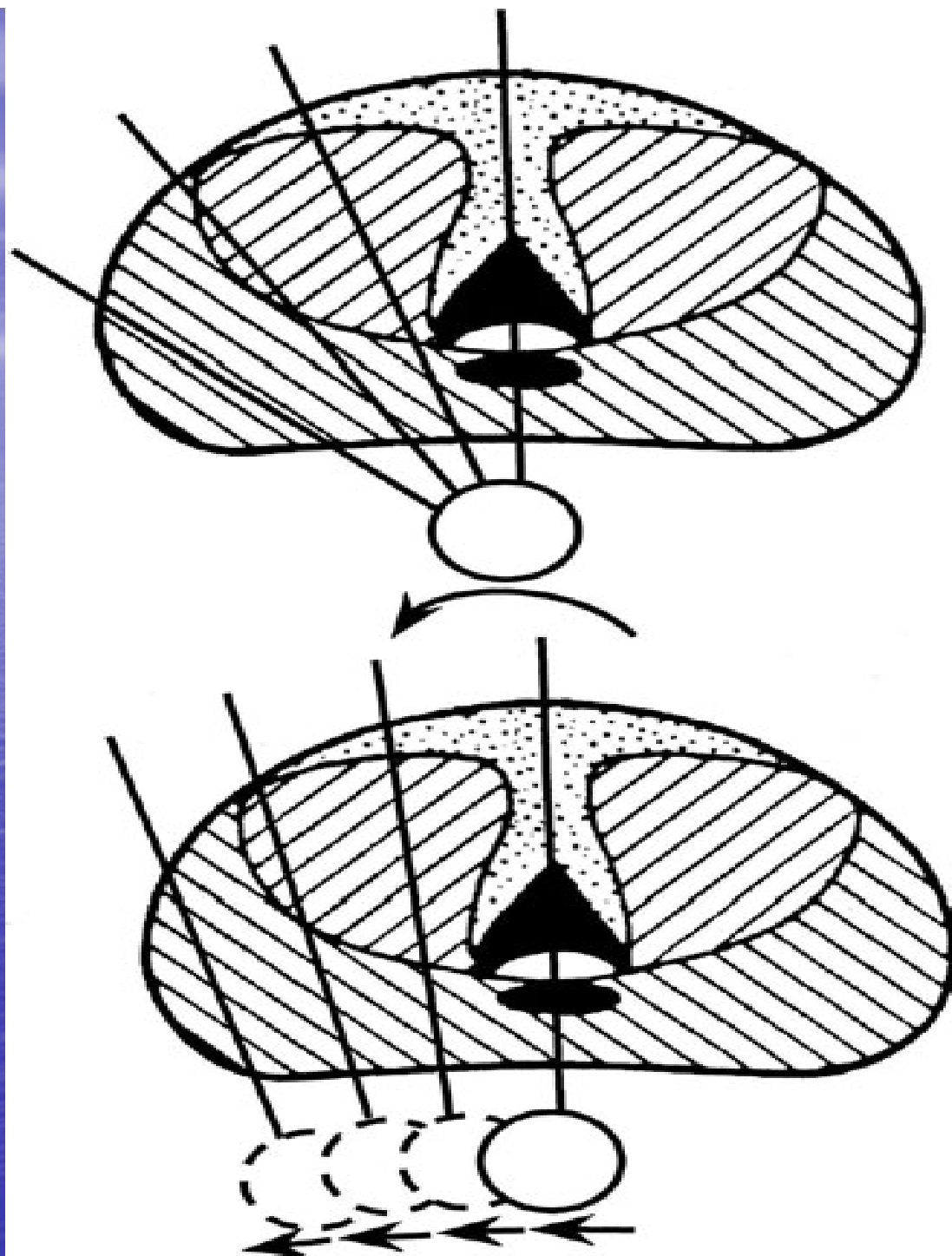

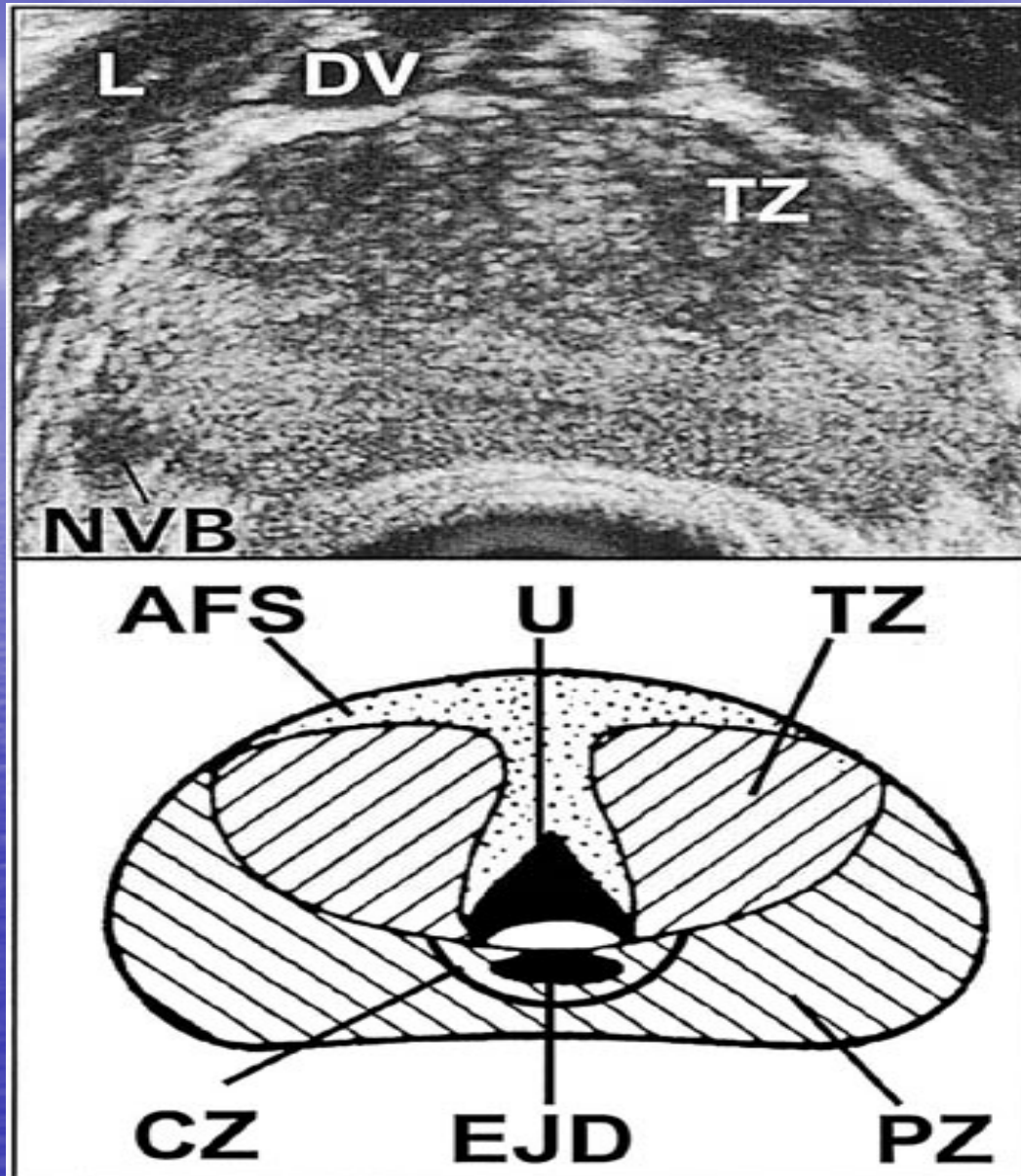

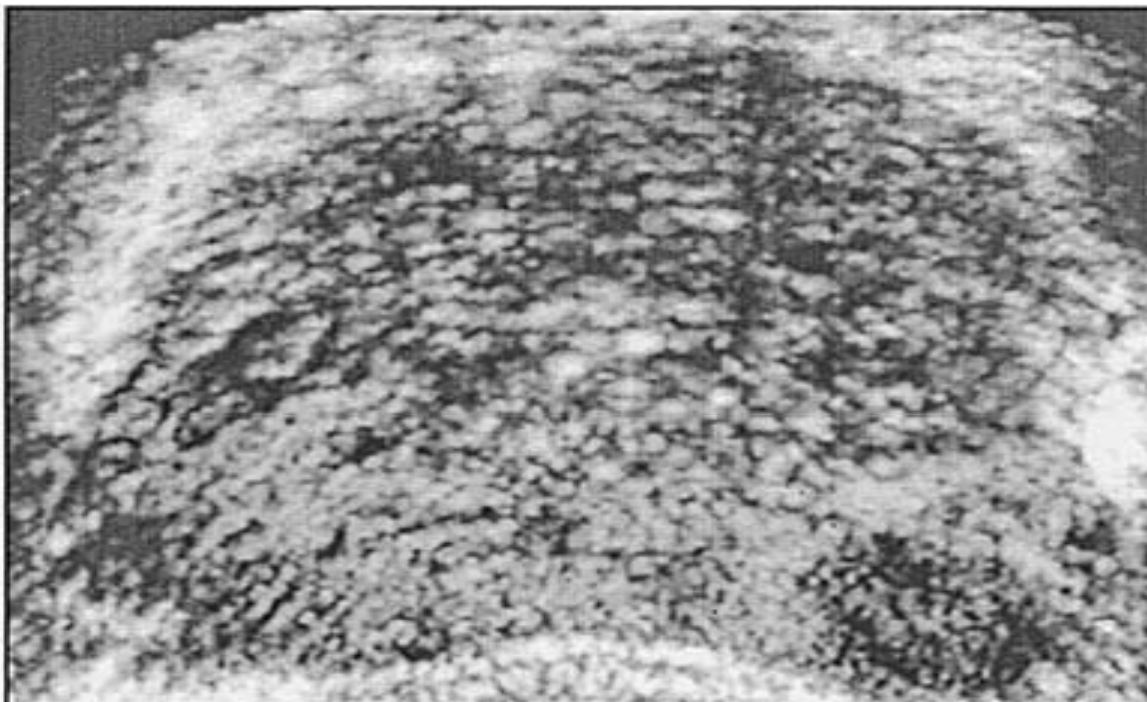

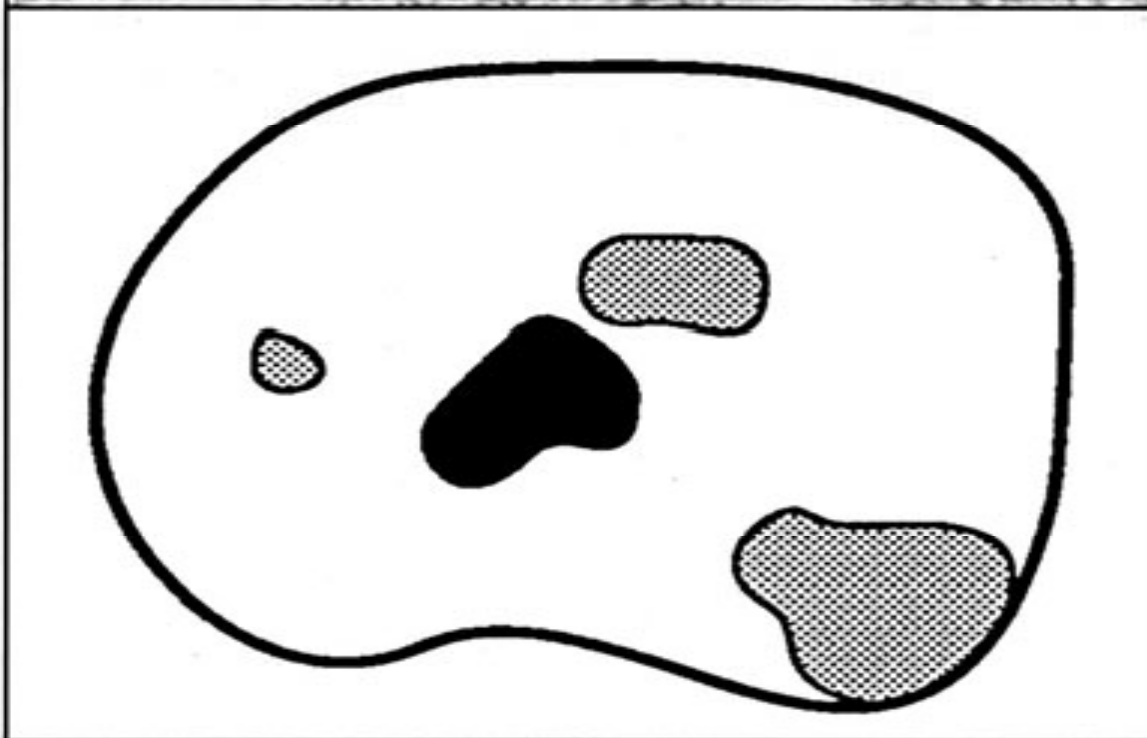

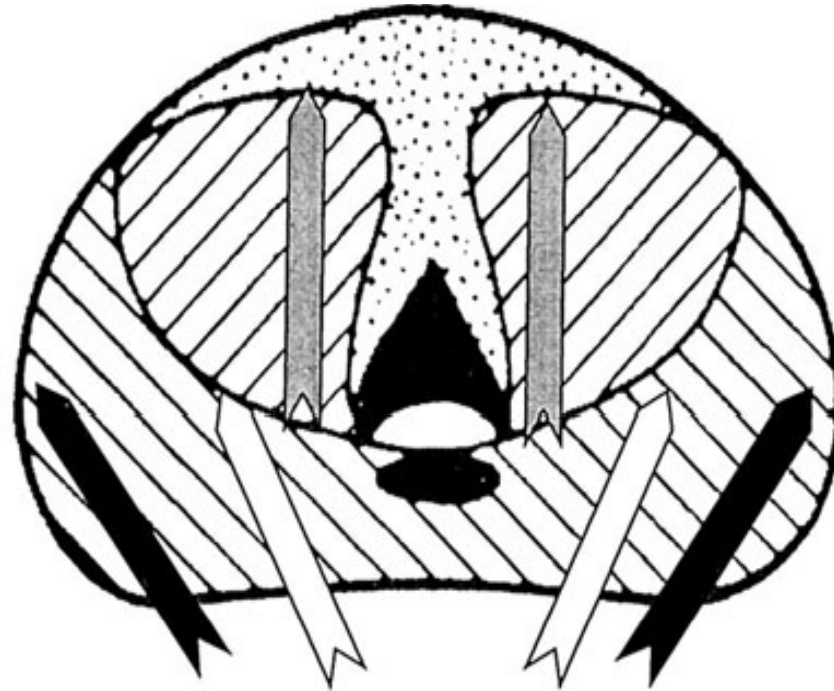

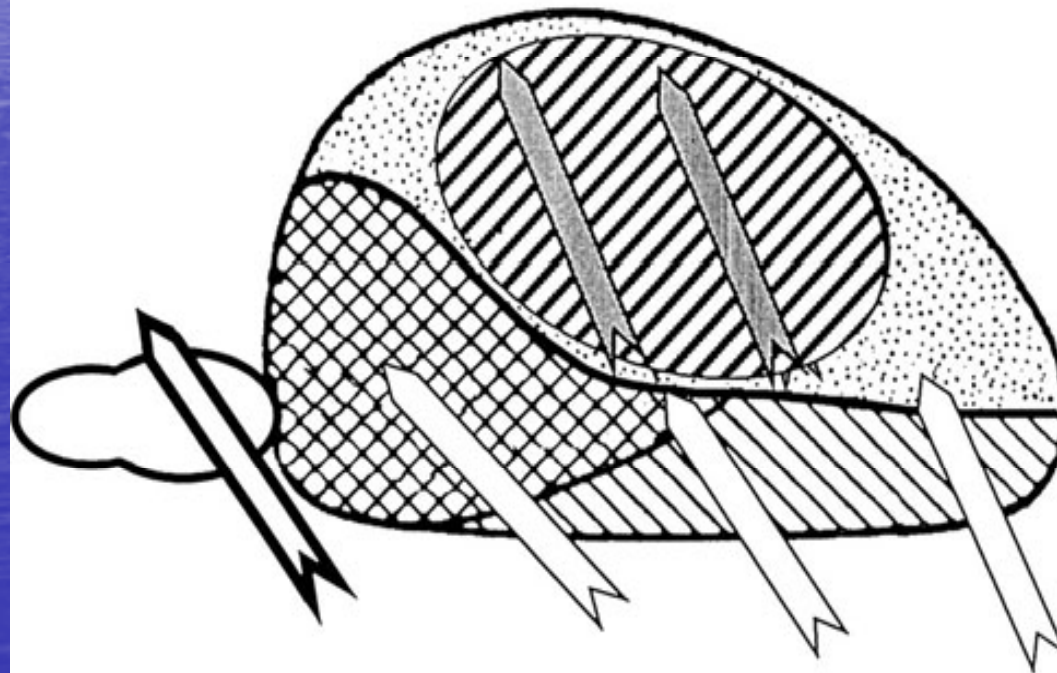

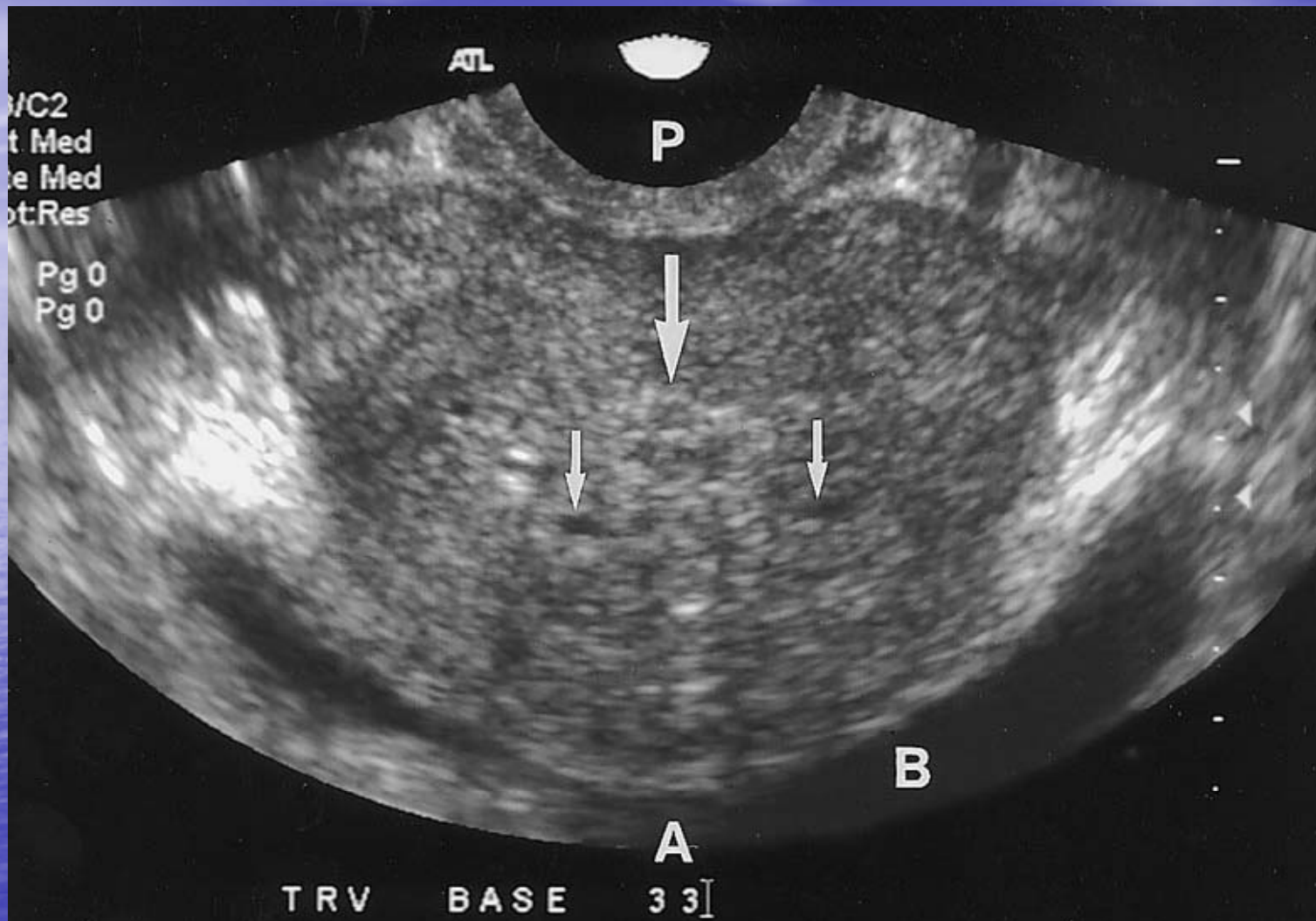

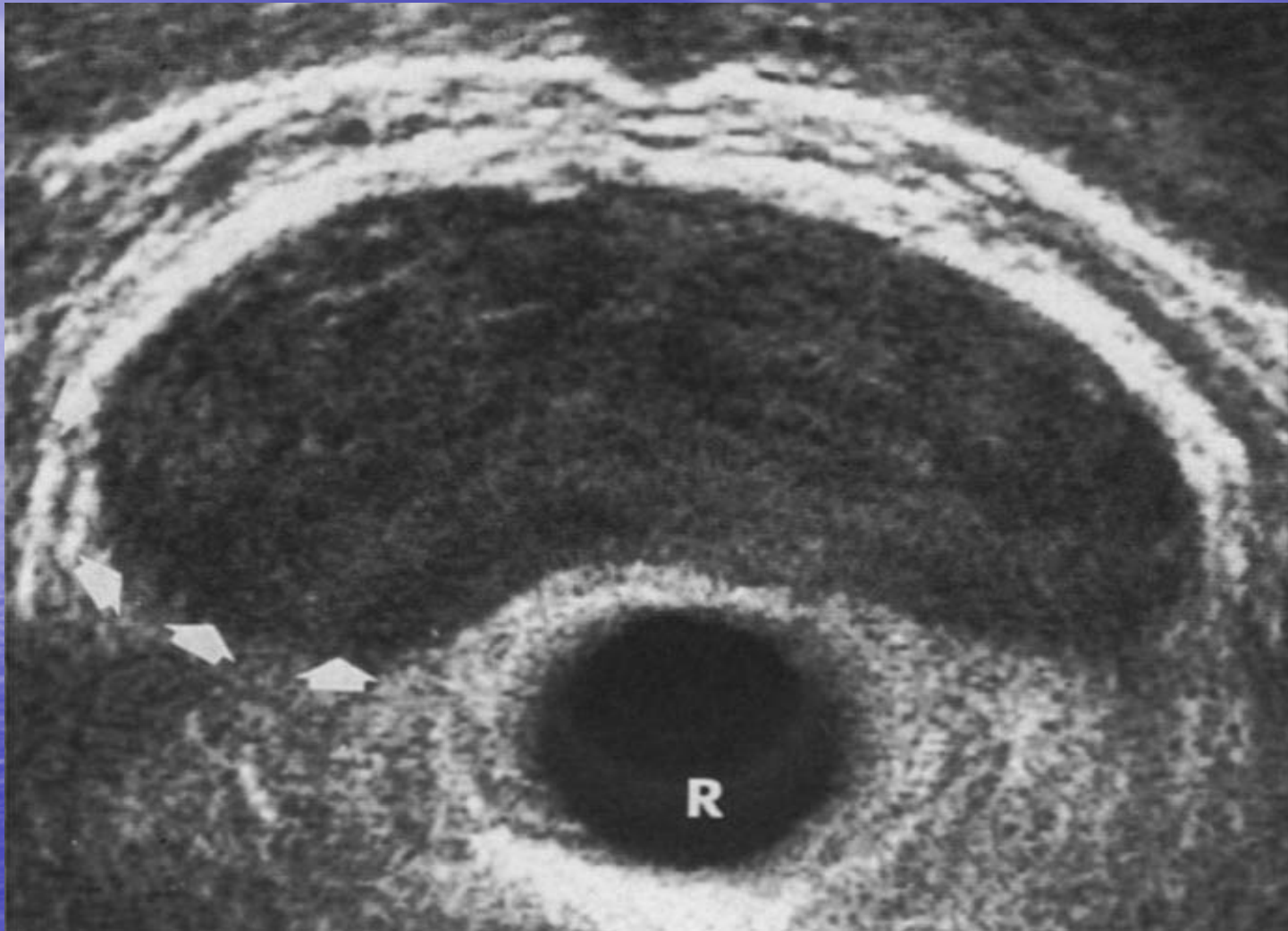

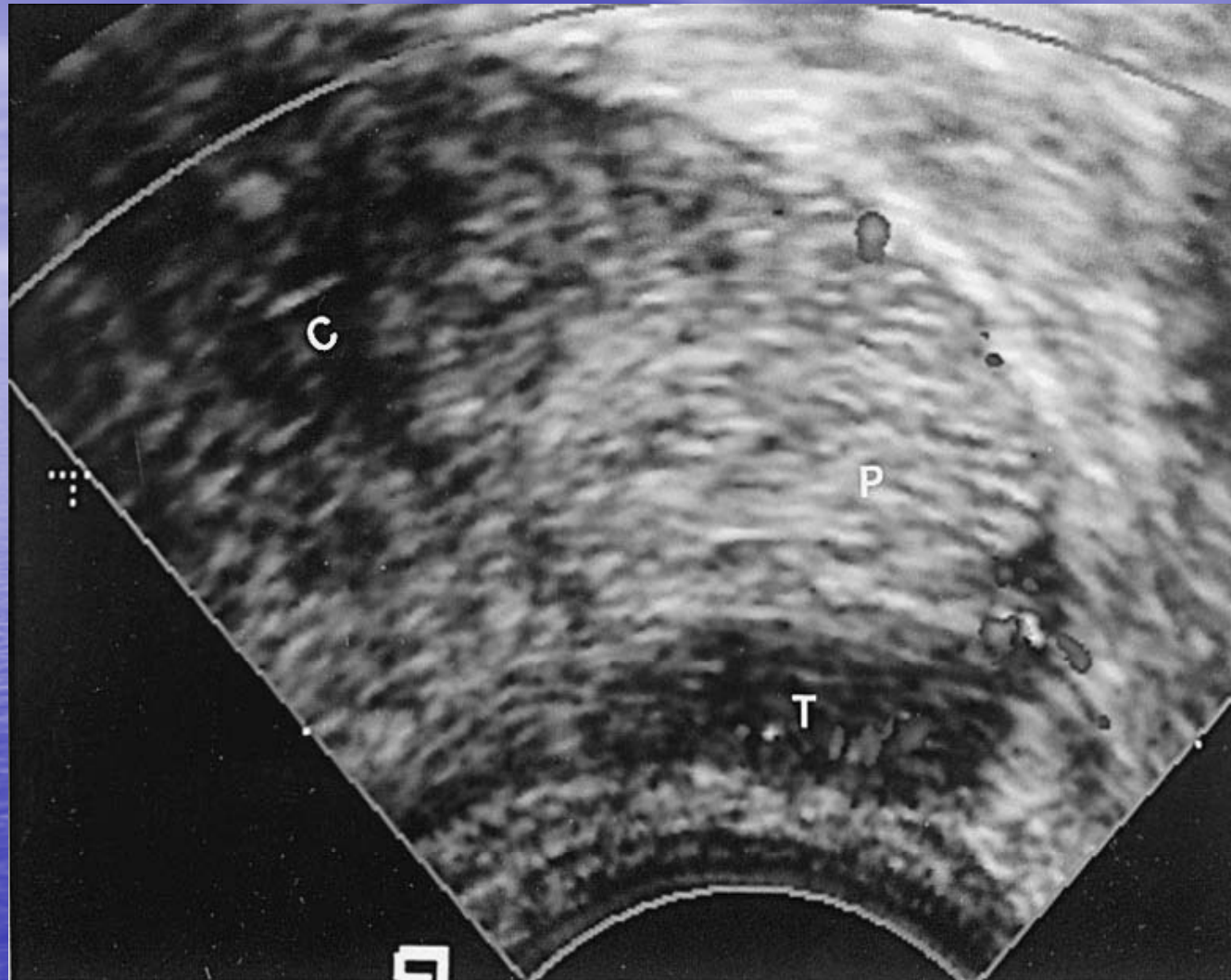

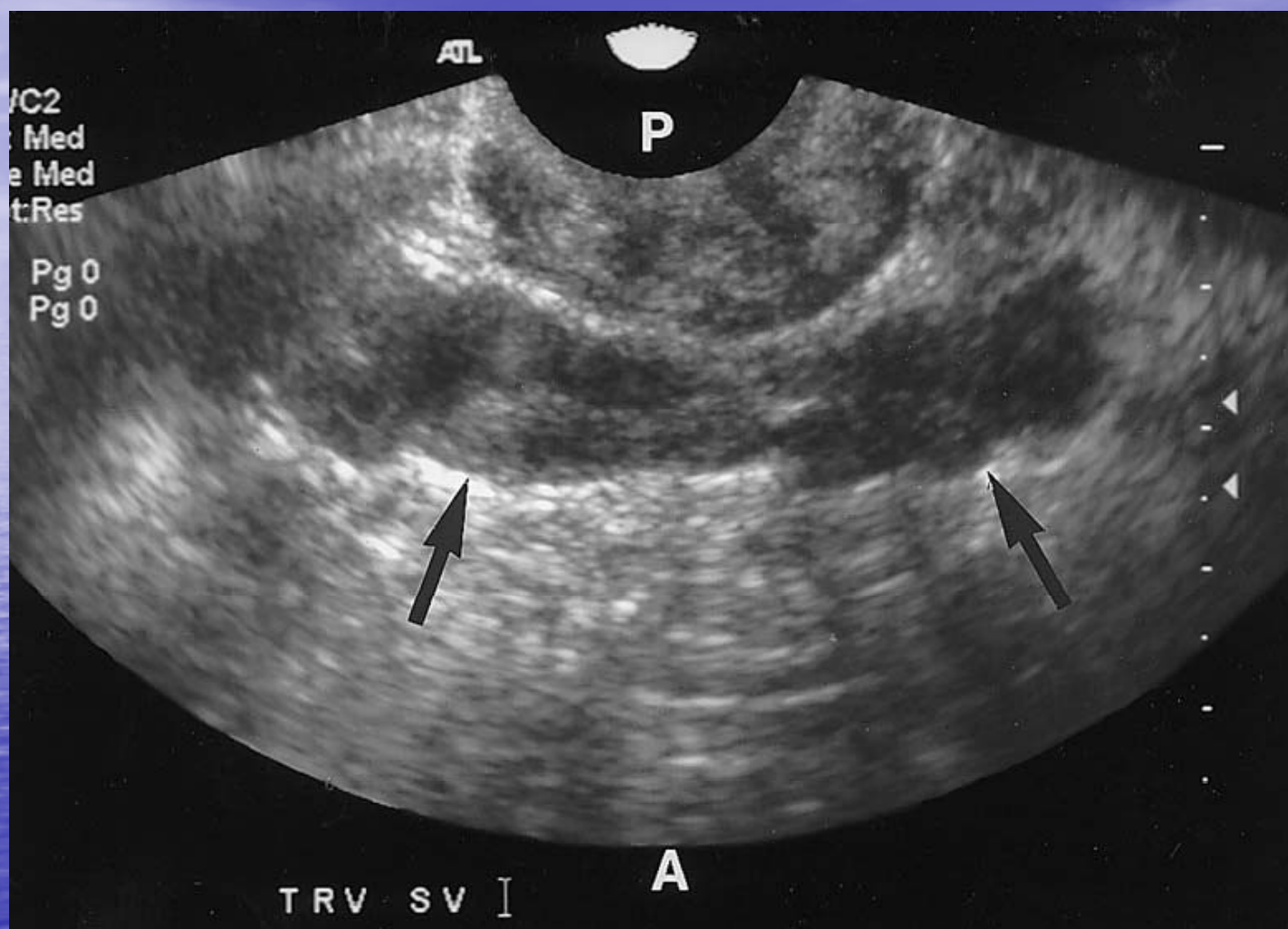

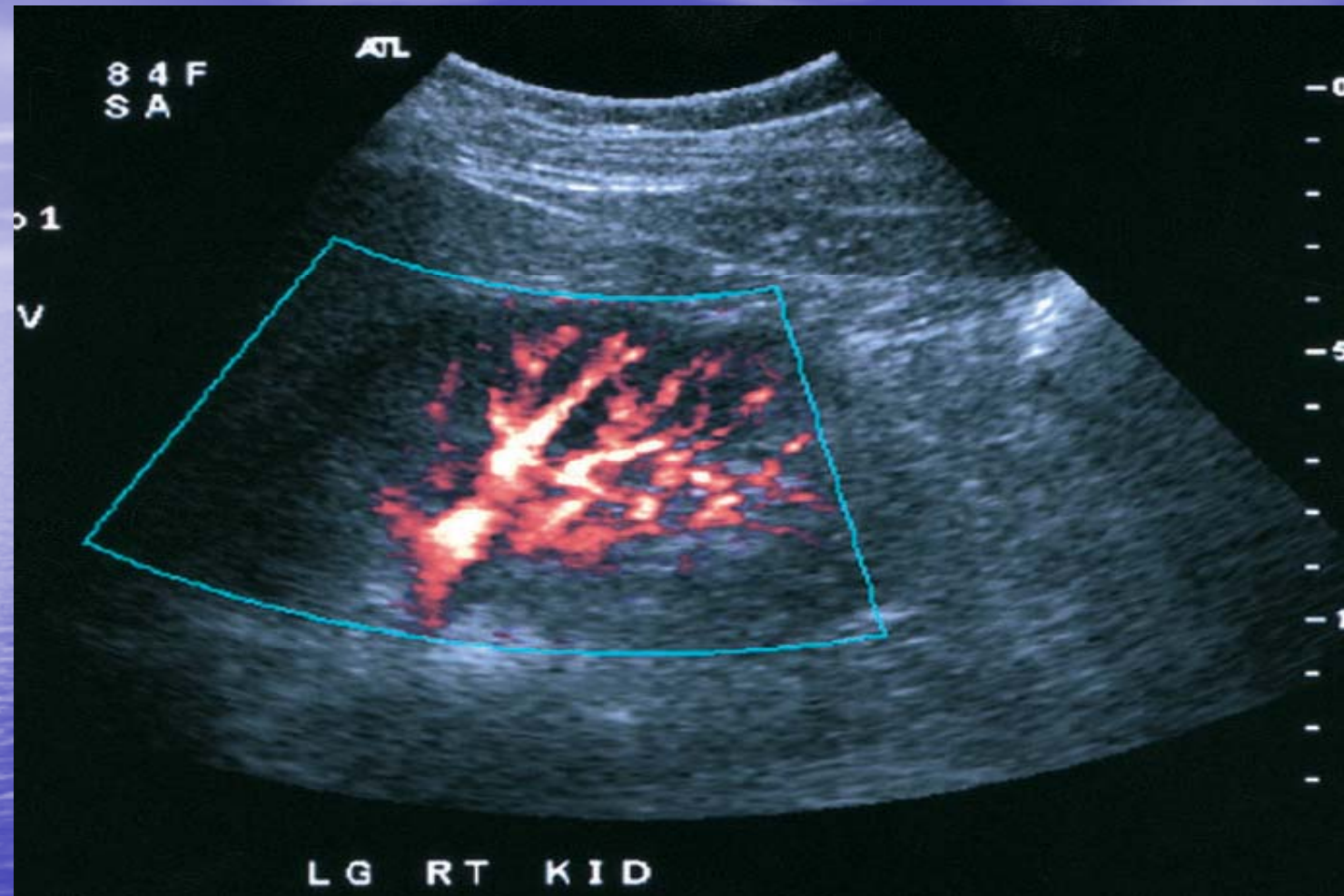

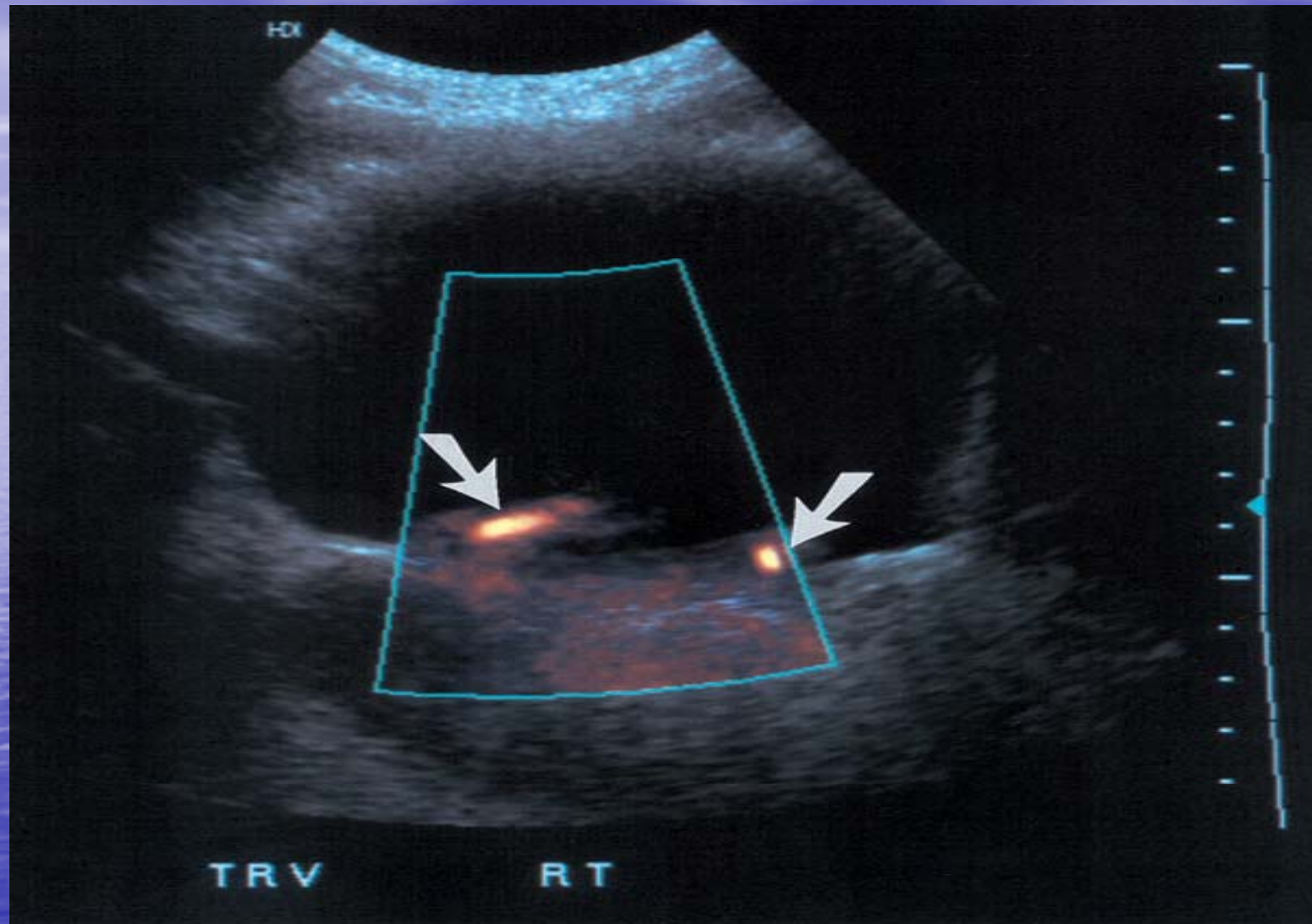

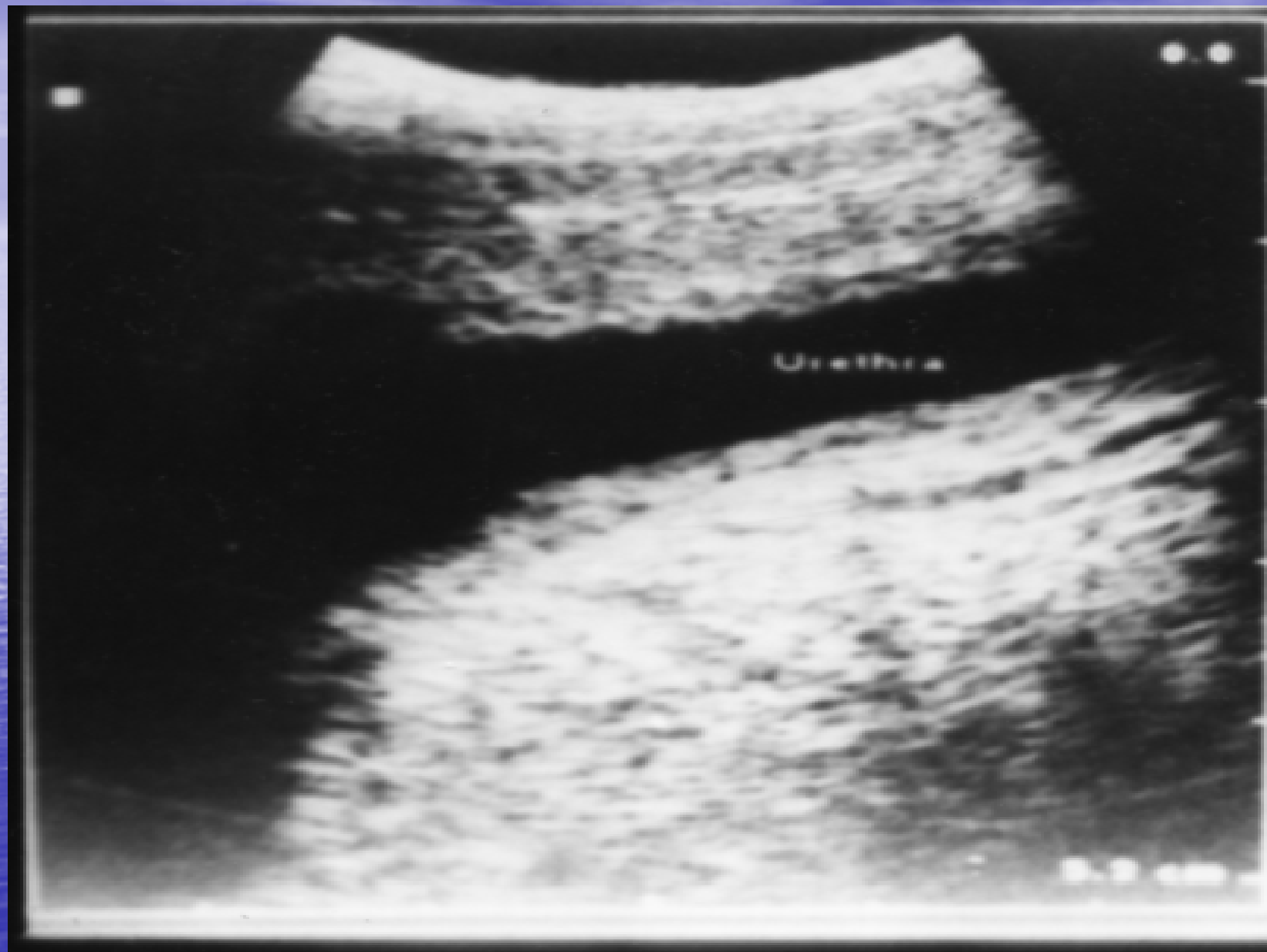

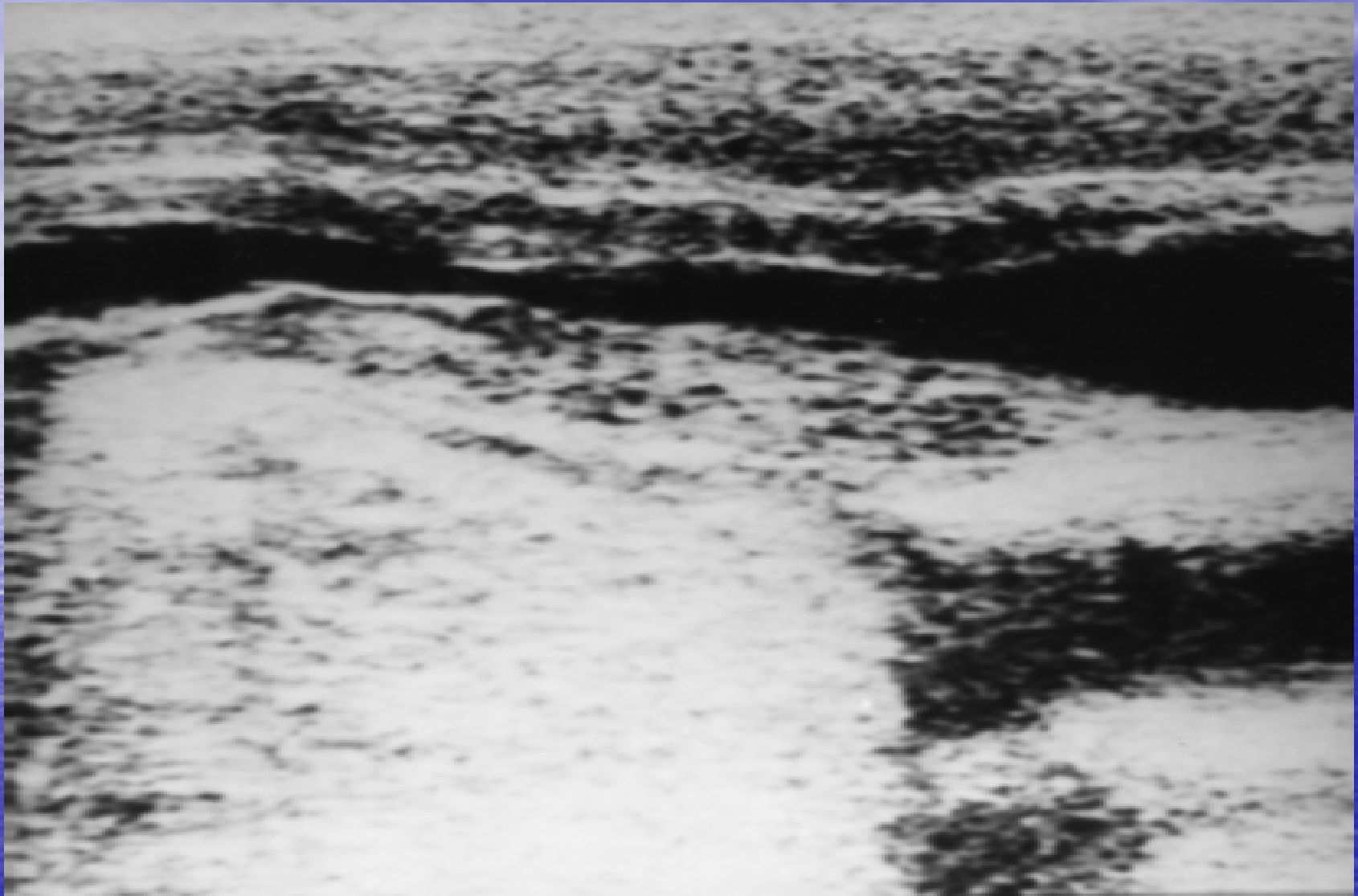

0670
AHMED HEFNY(RE-
NAL)44Y,
GATES RENAL
2 Feb 2003
at 10:29



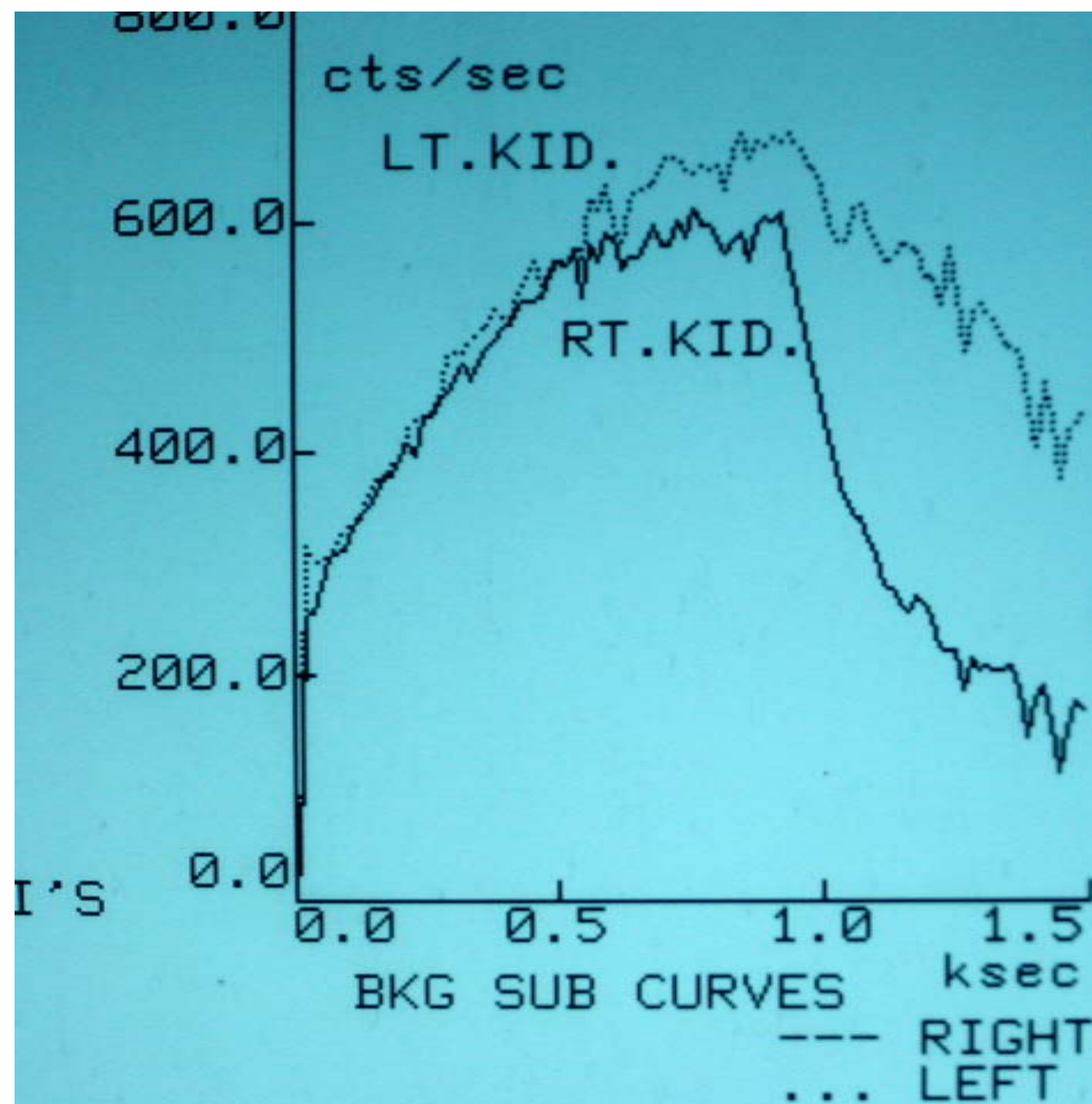

18 18:35





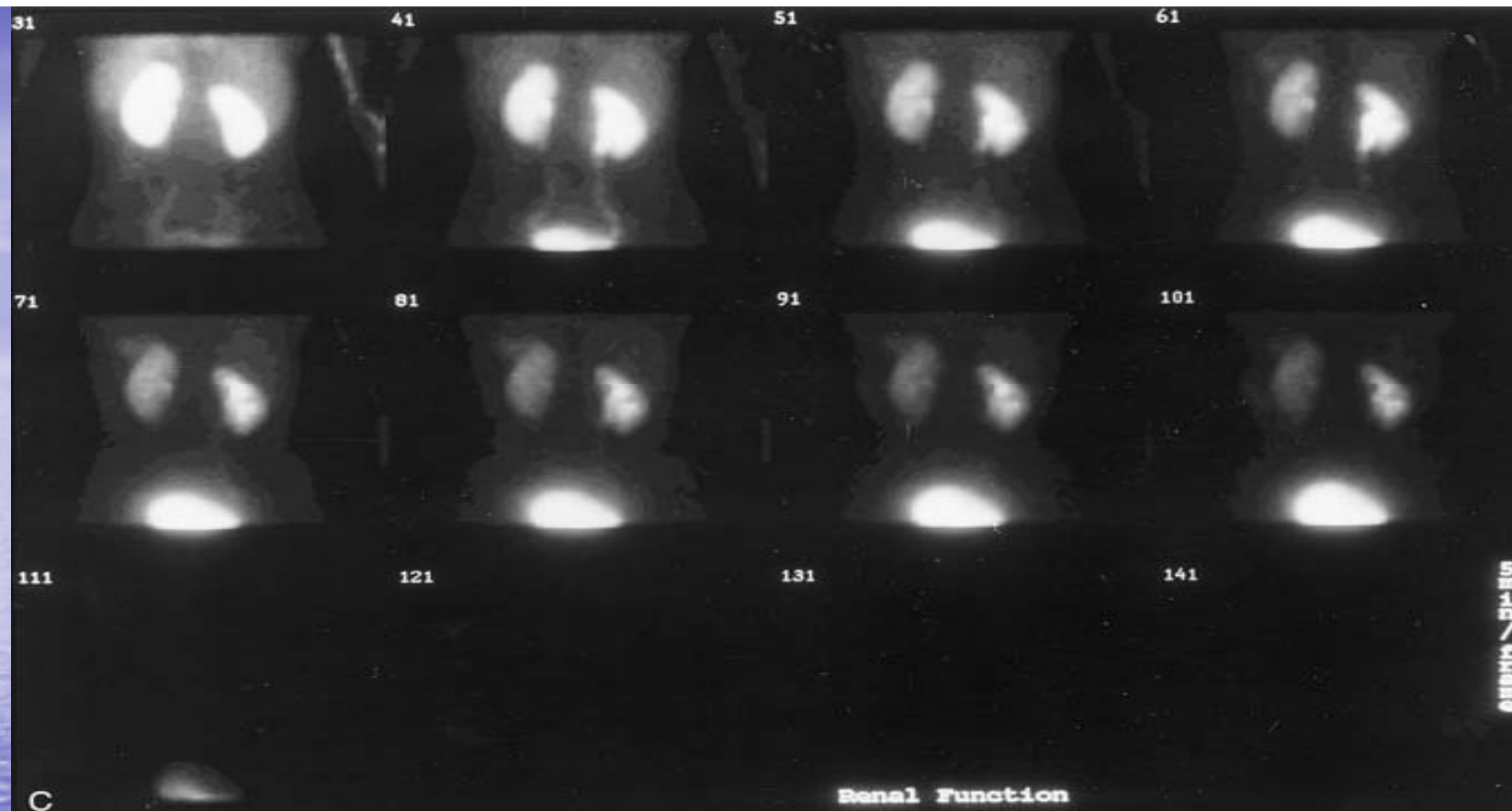

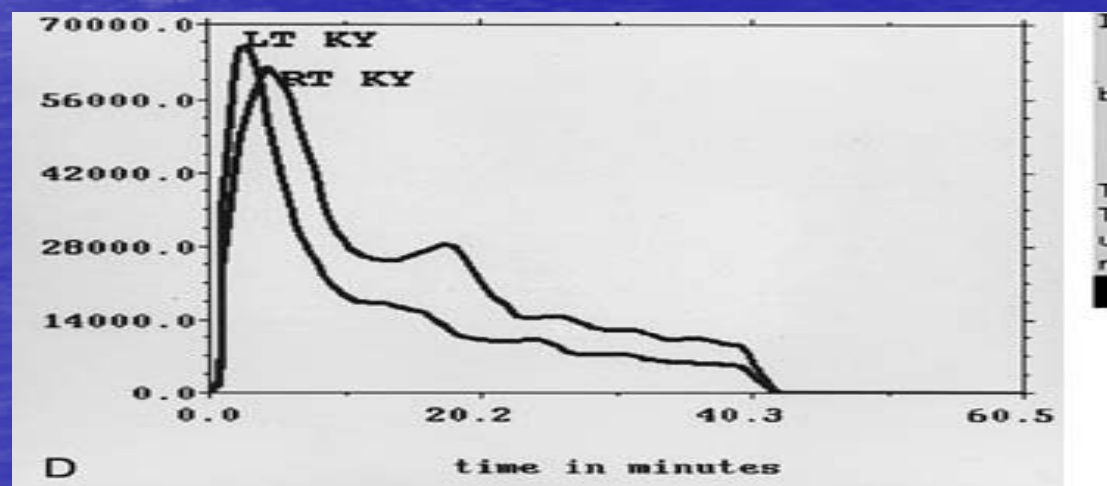

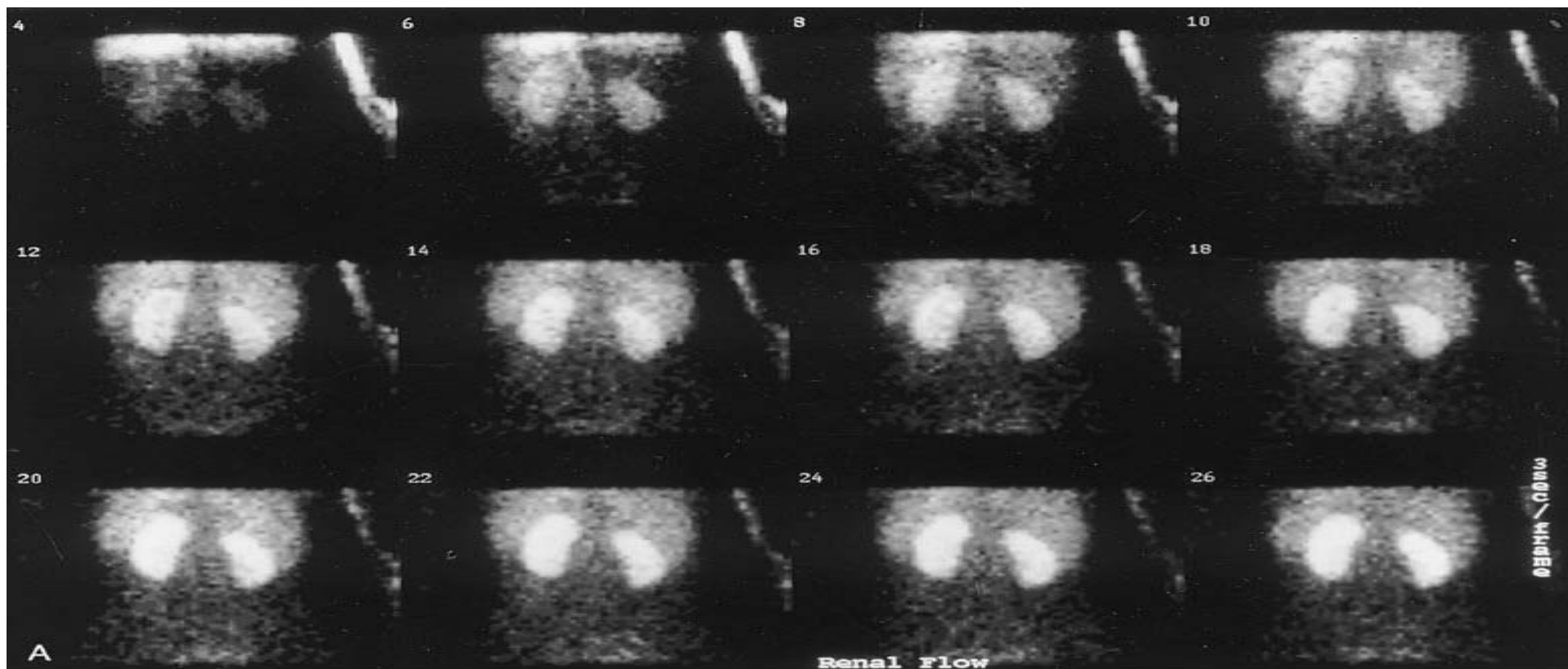

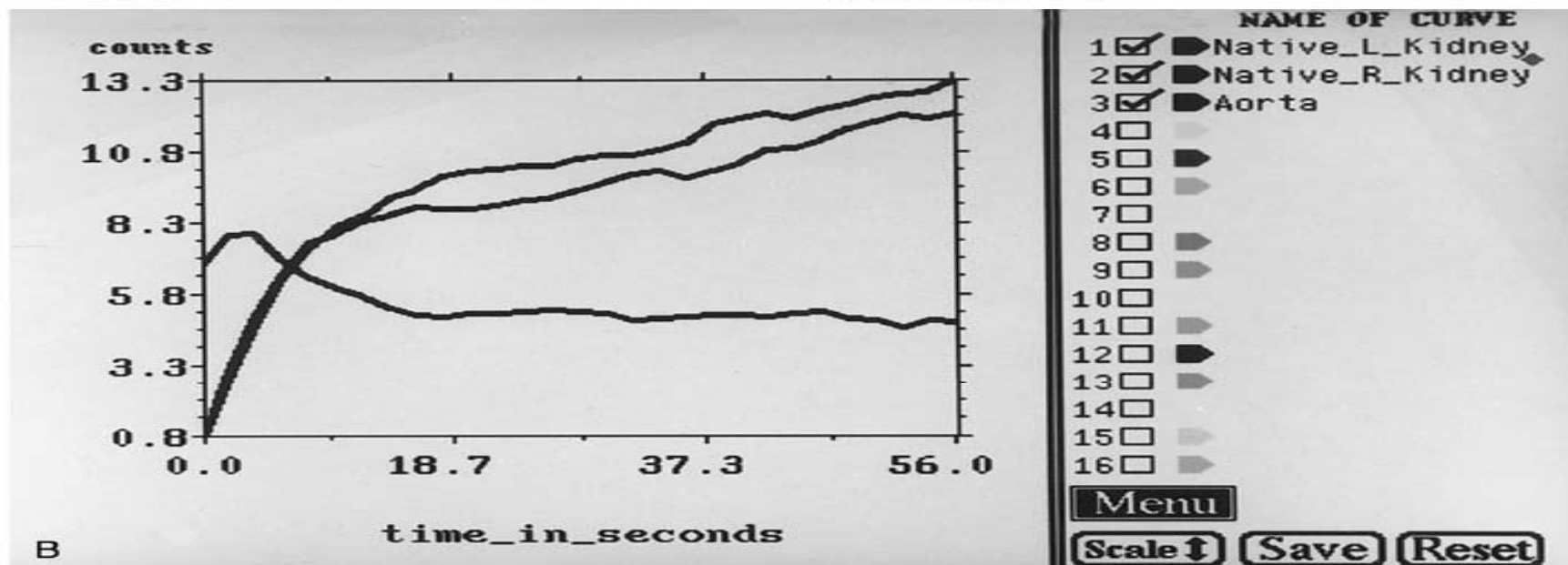

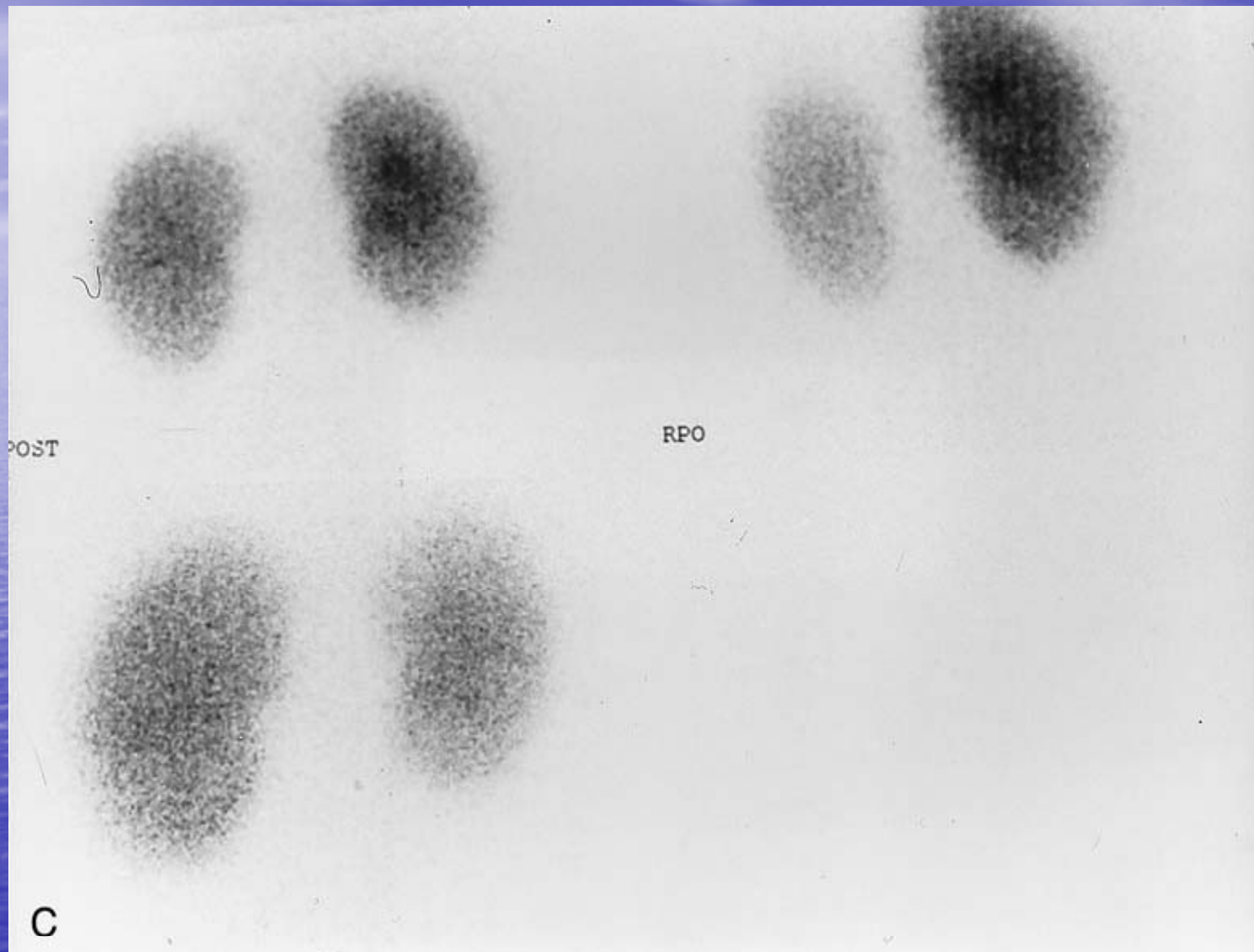

A. SHAMS R
20032
SAYID MOH
RENAL) 25Y
GATES REN
15 Sep 20
at 10:28



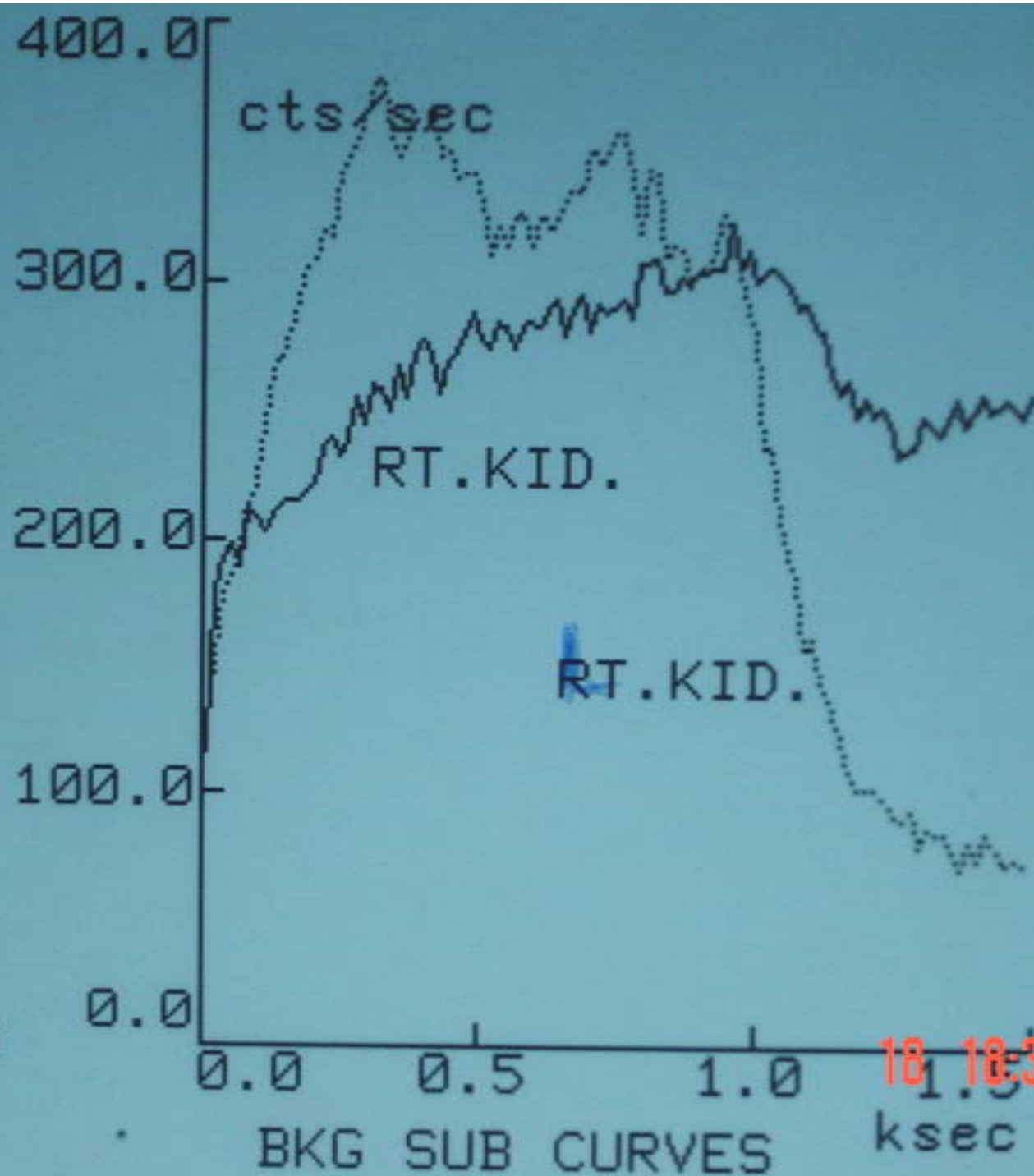

ITH ROI'S

18 18:35



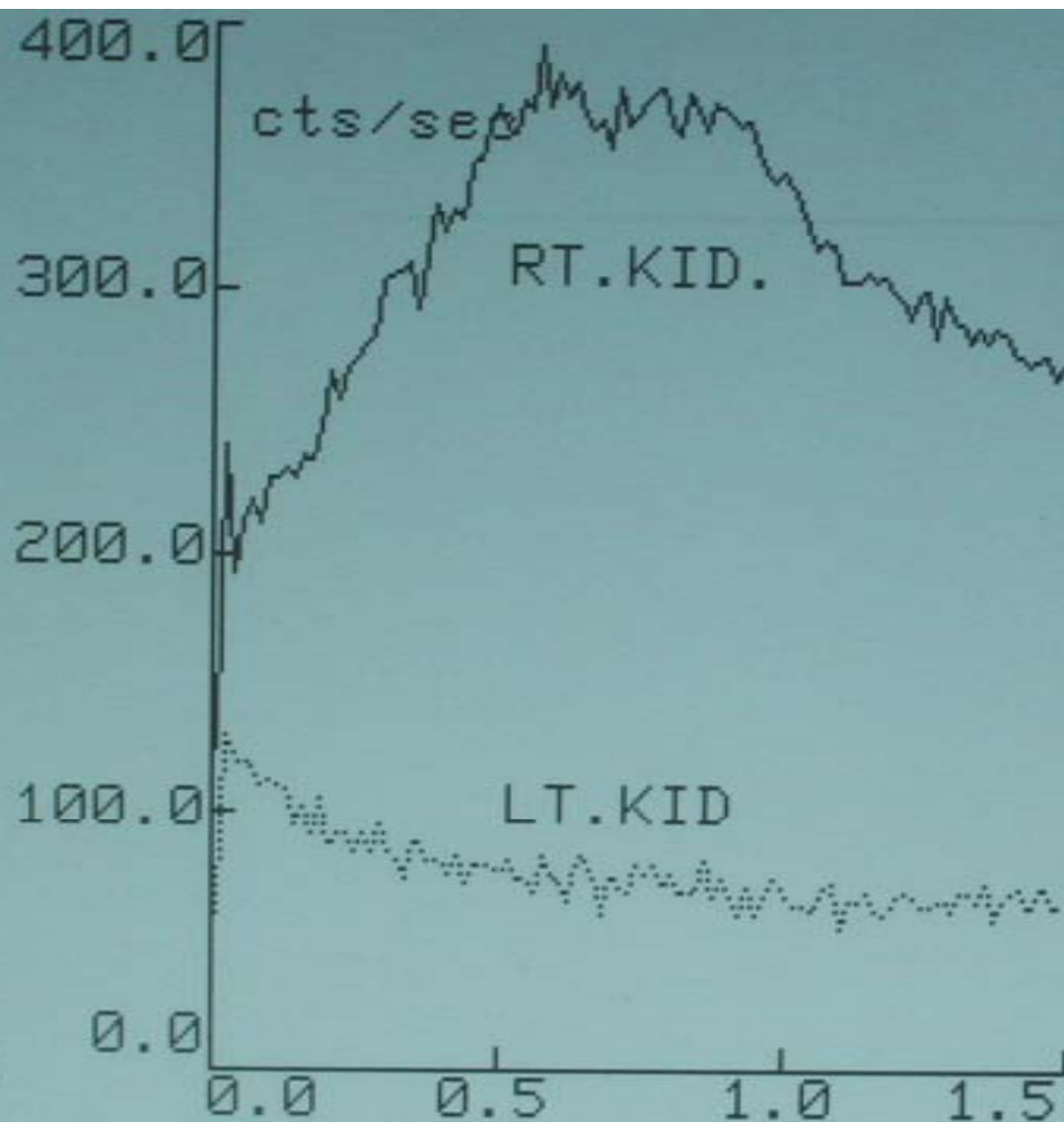

A.SHAMS RADIO.DPT
24450
HAMEDA A/ELKER-
EM(RENAL)80
GATES RENAL
17 Nov 2002
at 10:54

H ROI'S

BKG SUB CURVES

--- RIGHT
... LEFT

18 18:34

G) = 78.000
(MCT) = 5.0000

AGE(YRS) = 80.000
HYDRATED

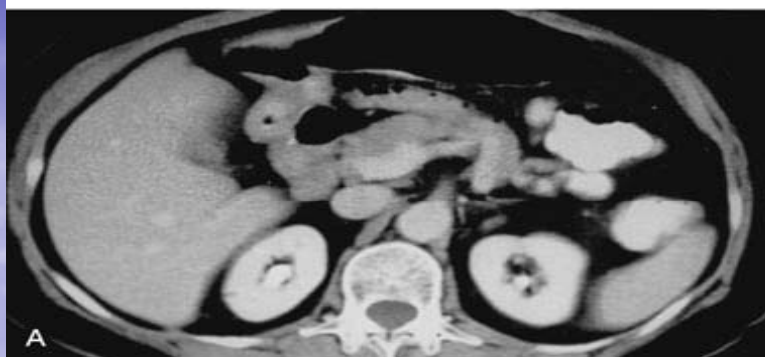

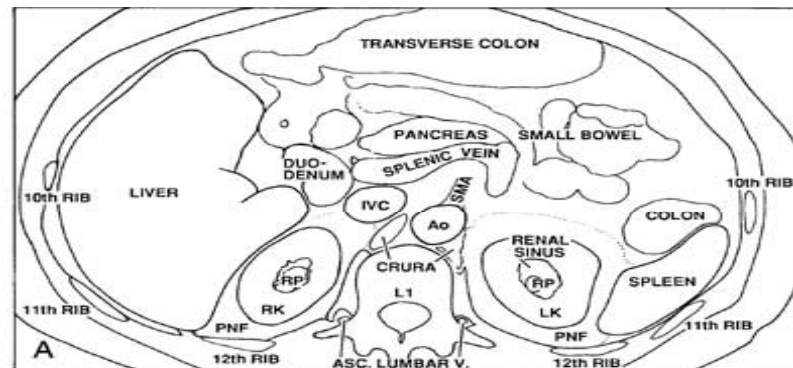

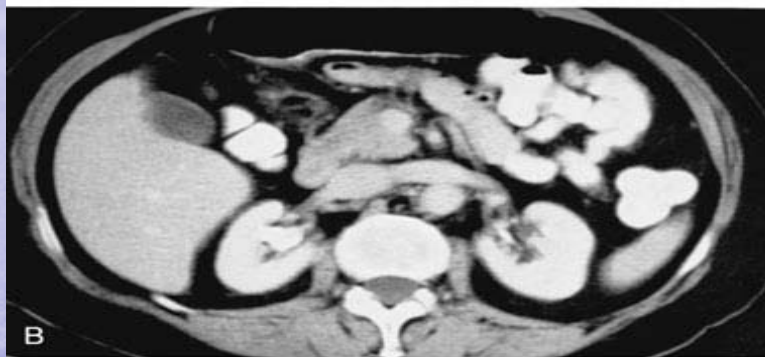

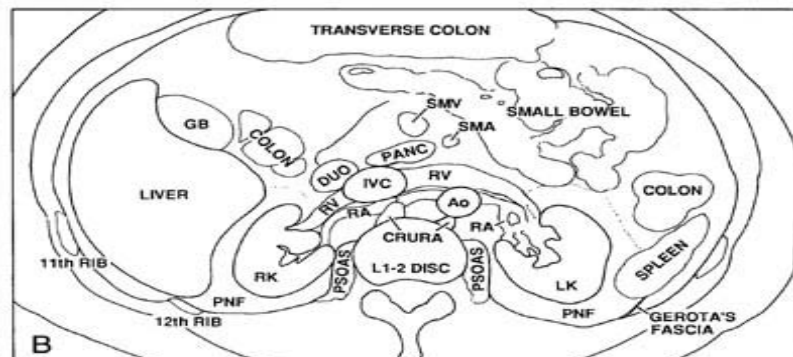

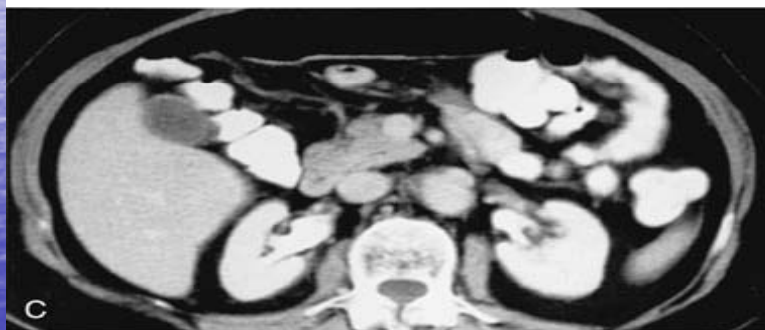

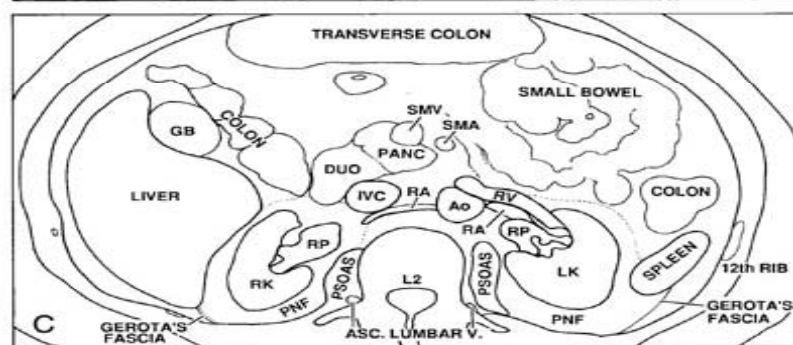

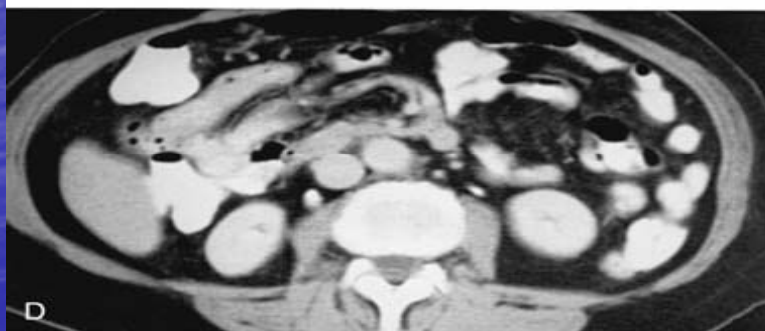

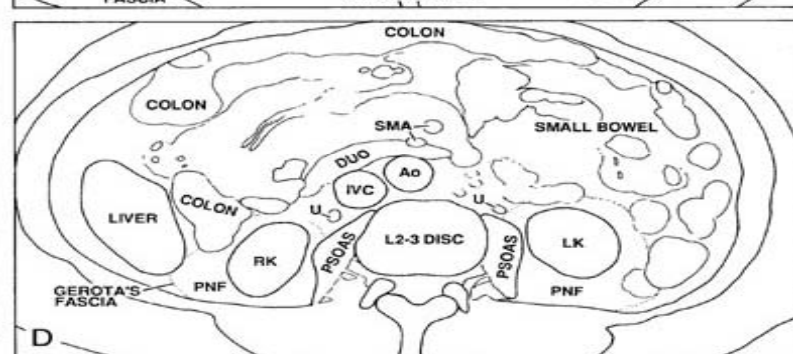

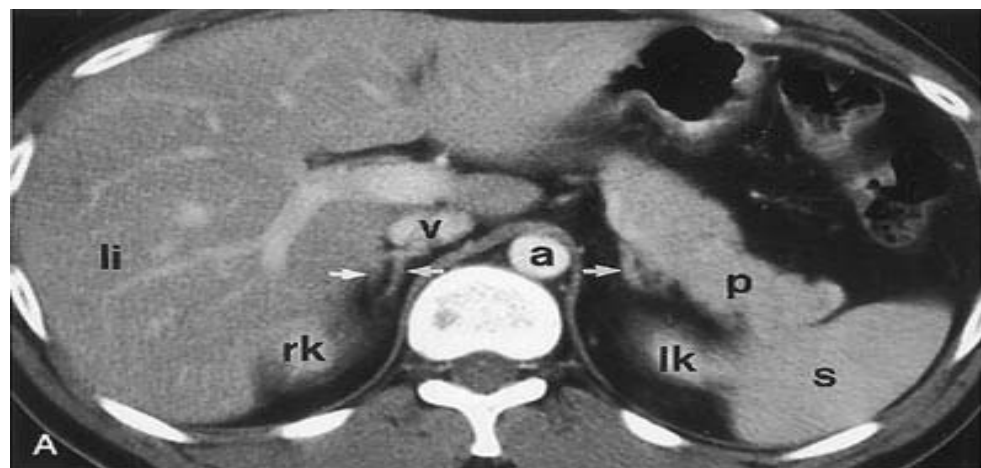

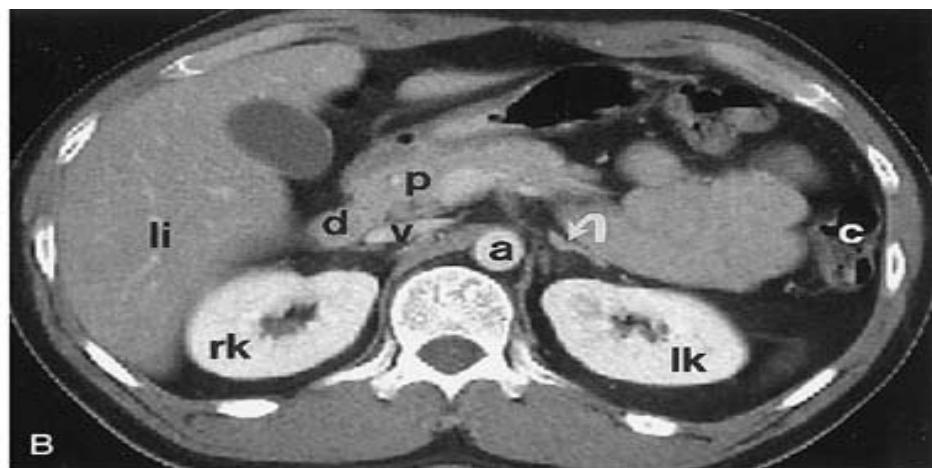

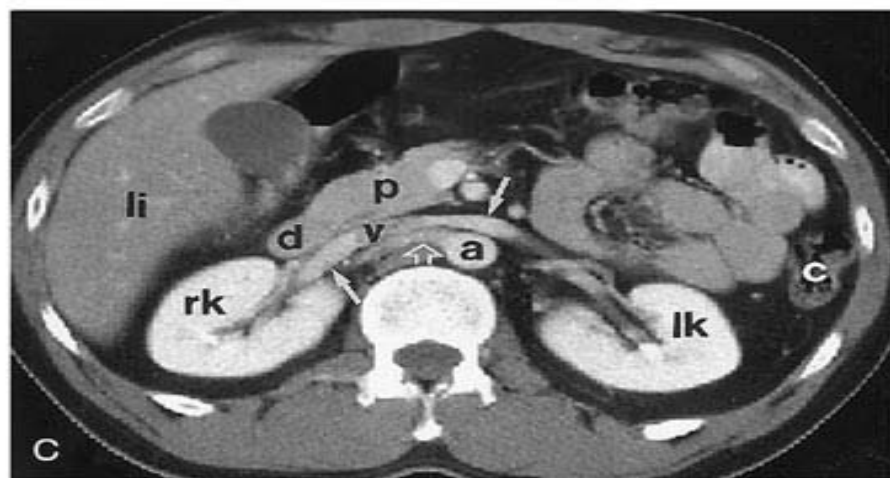

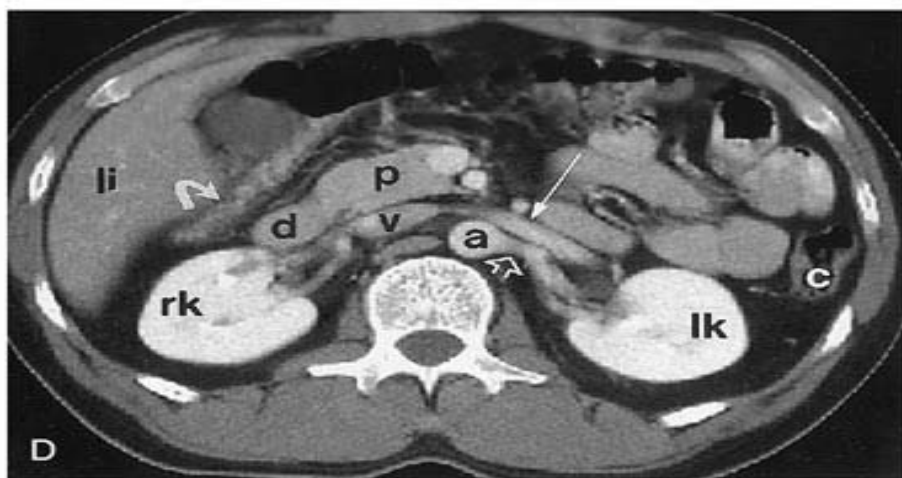

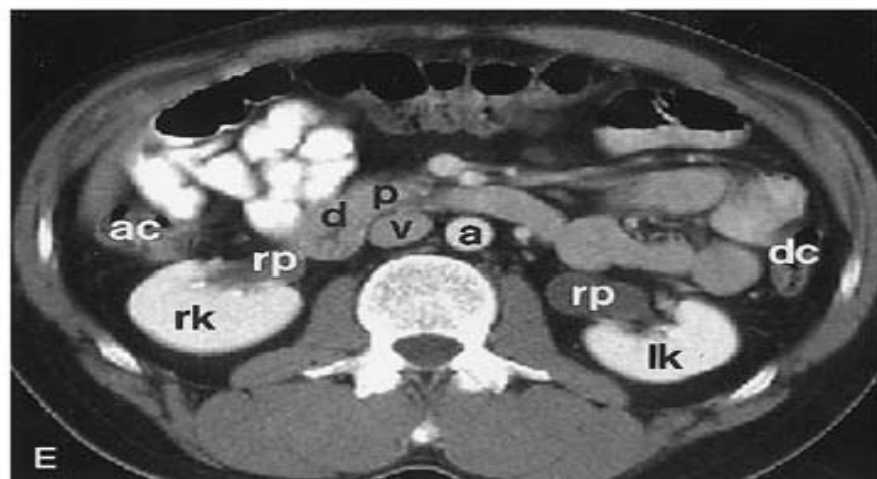

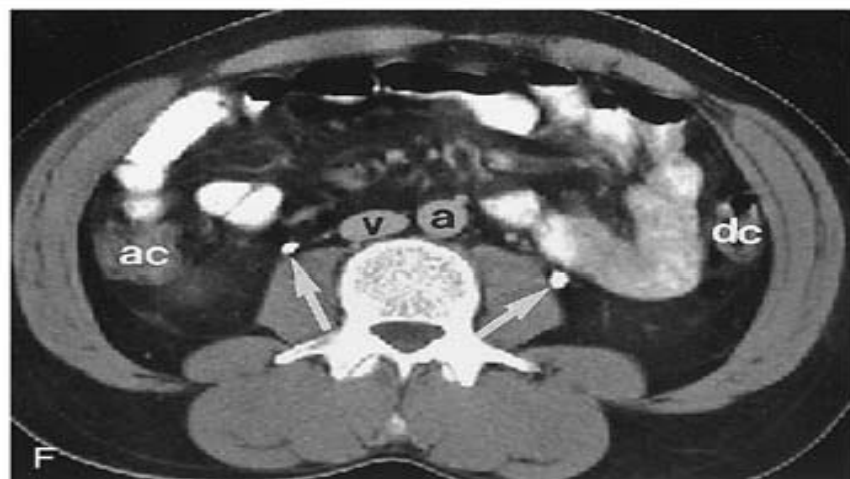

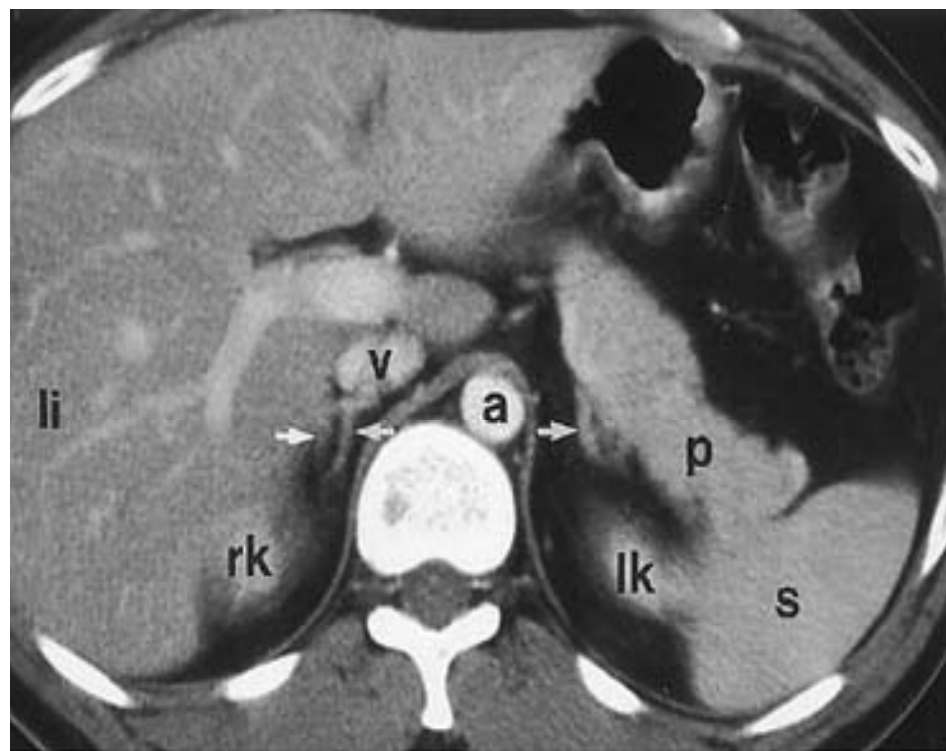

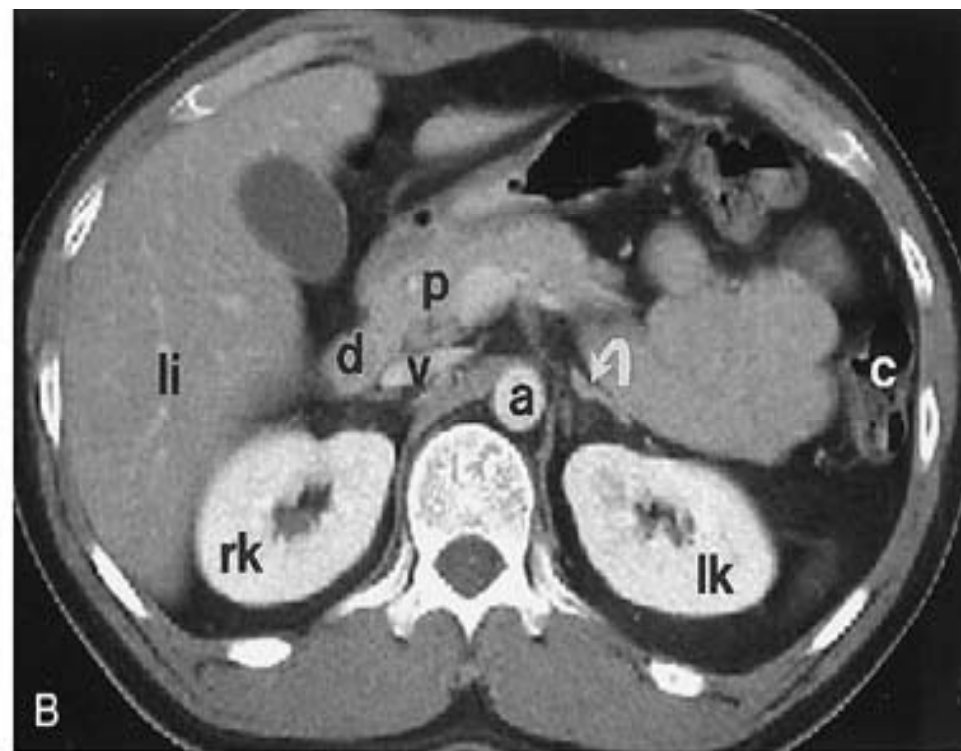

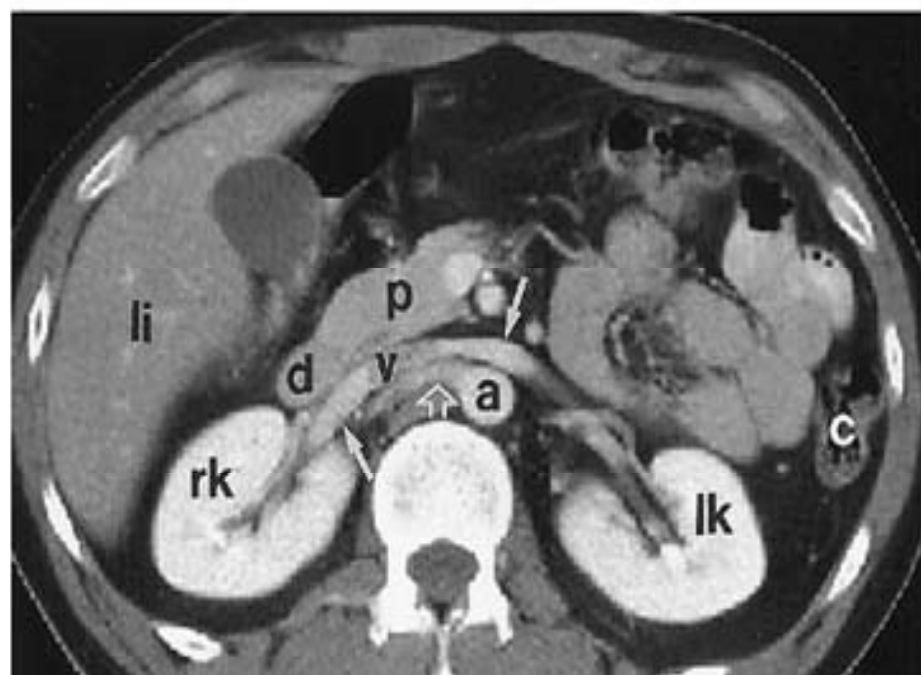

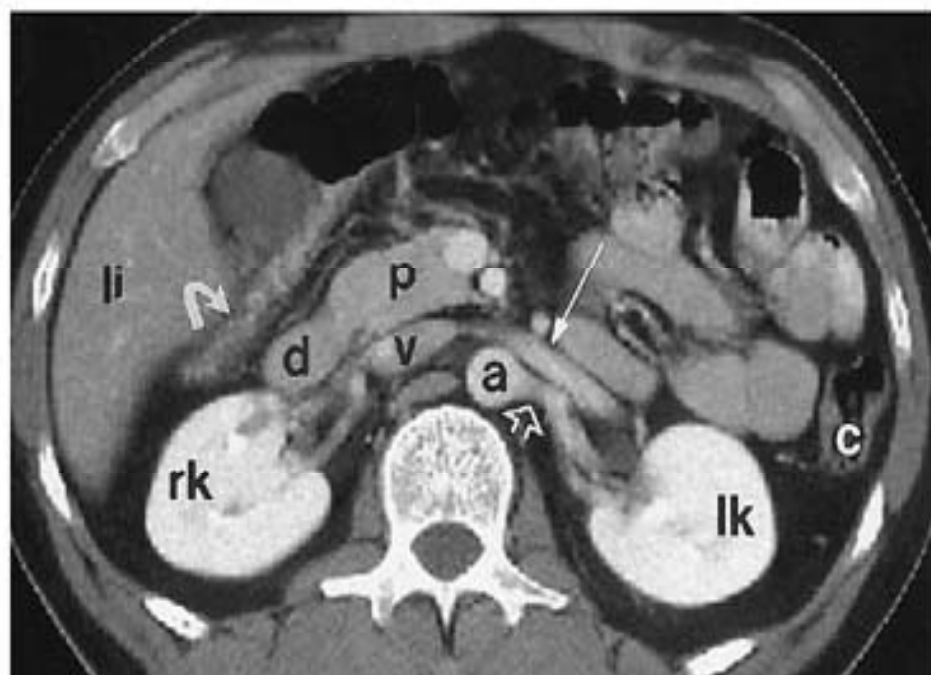

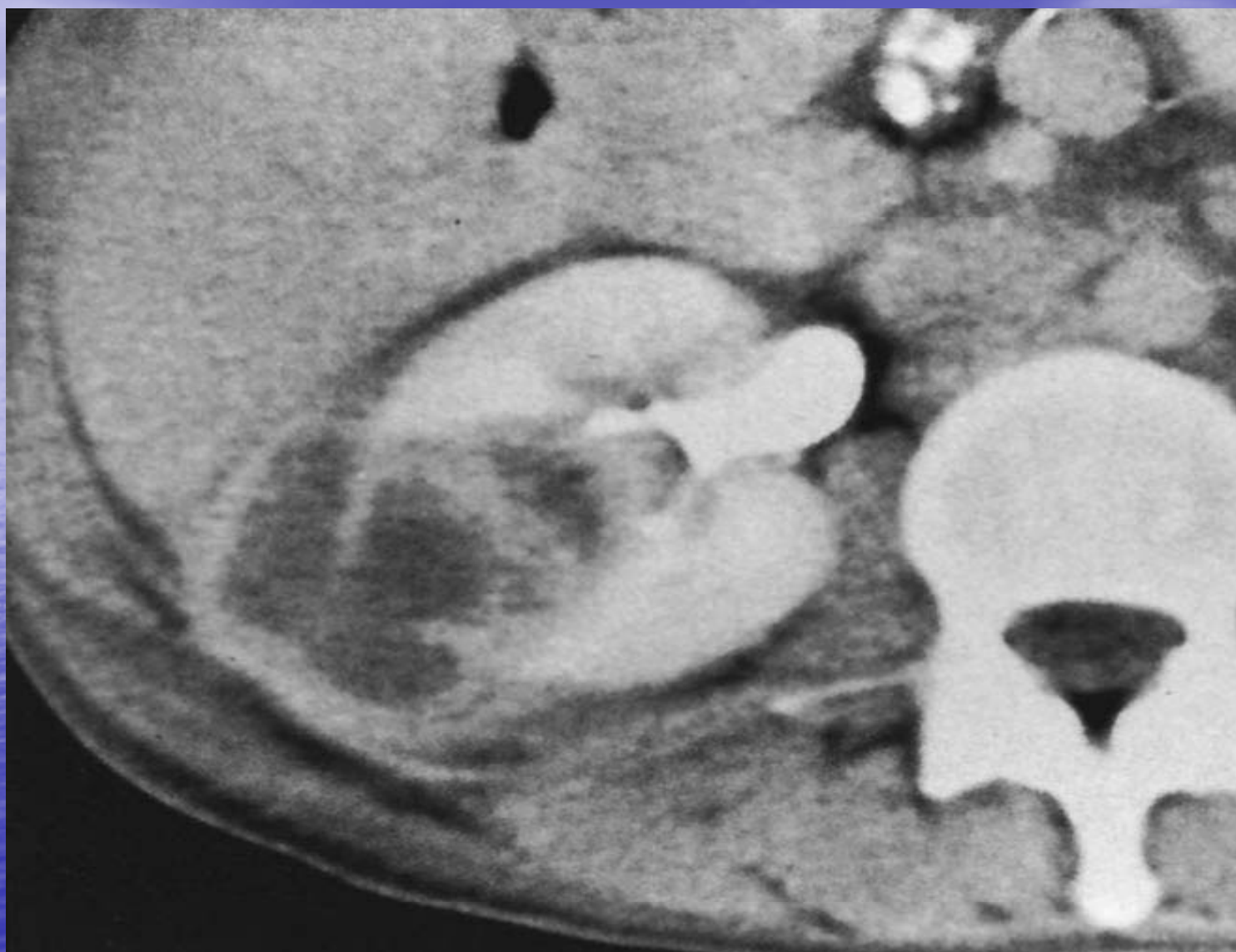

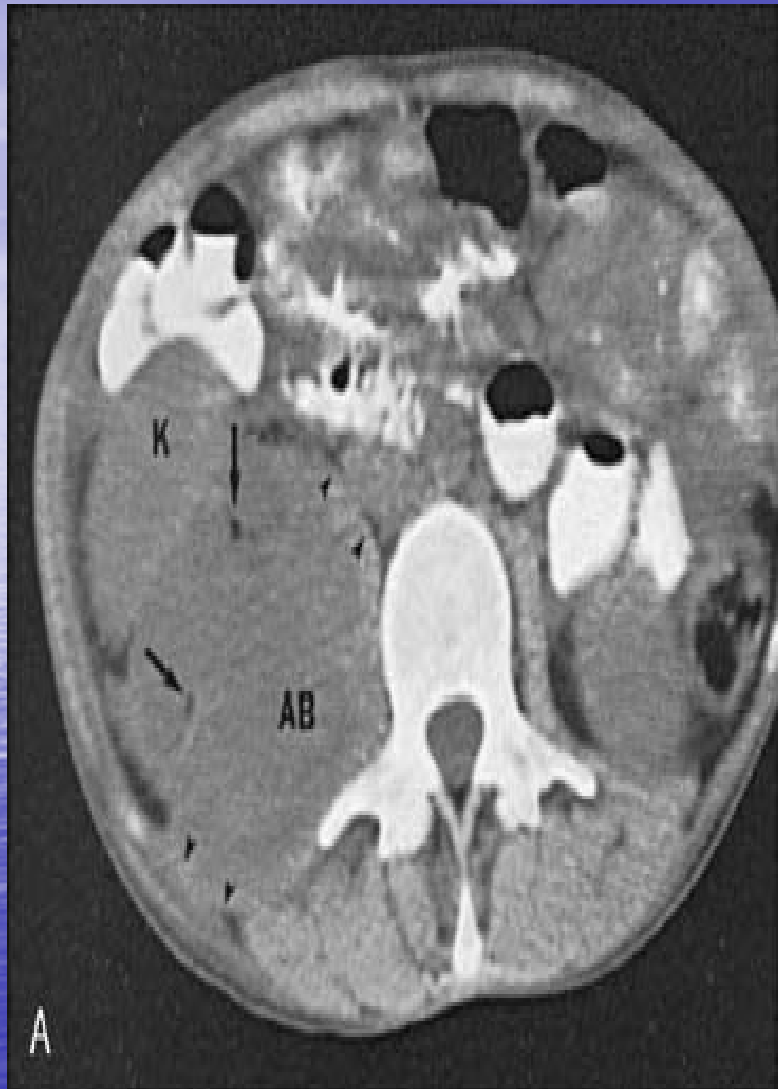

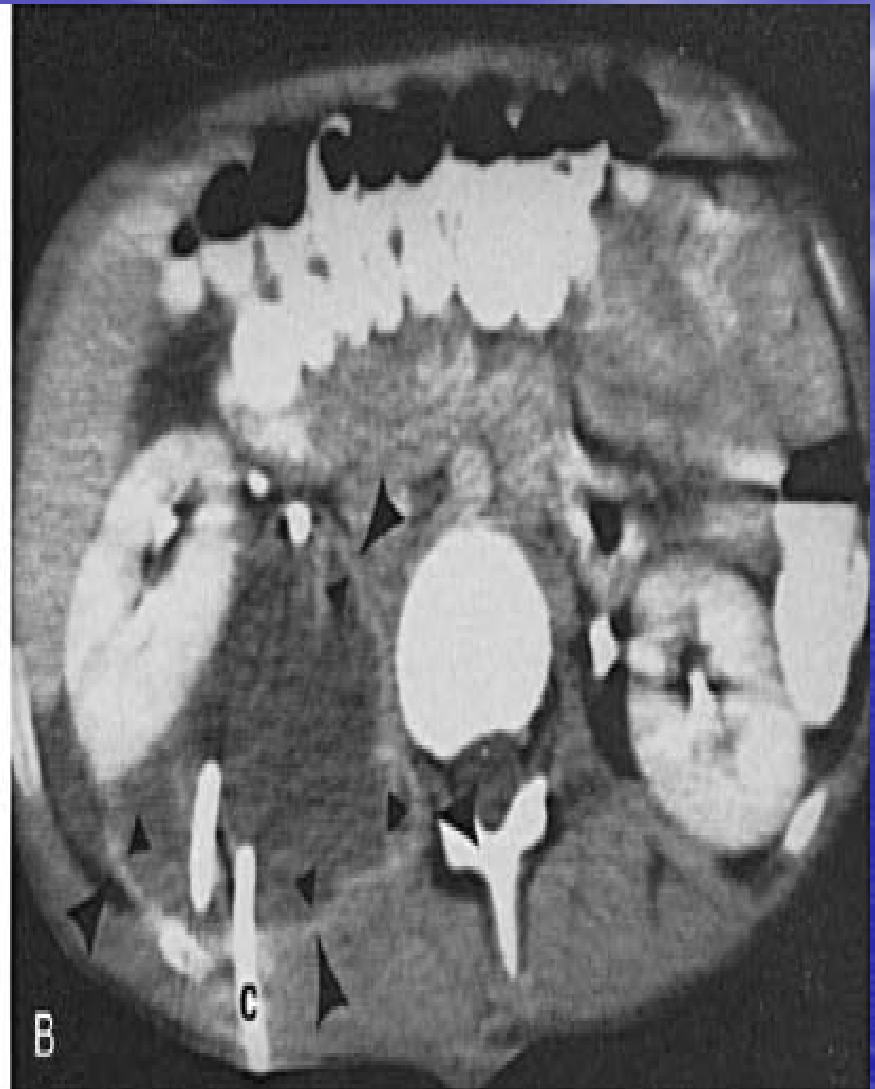

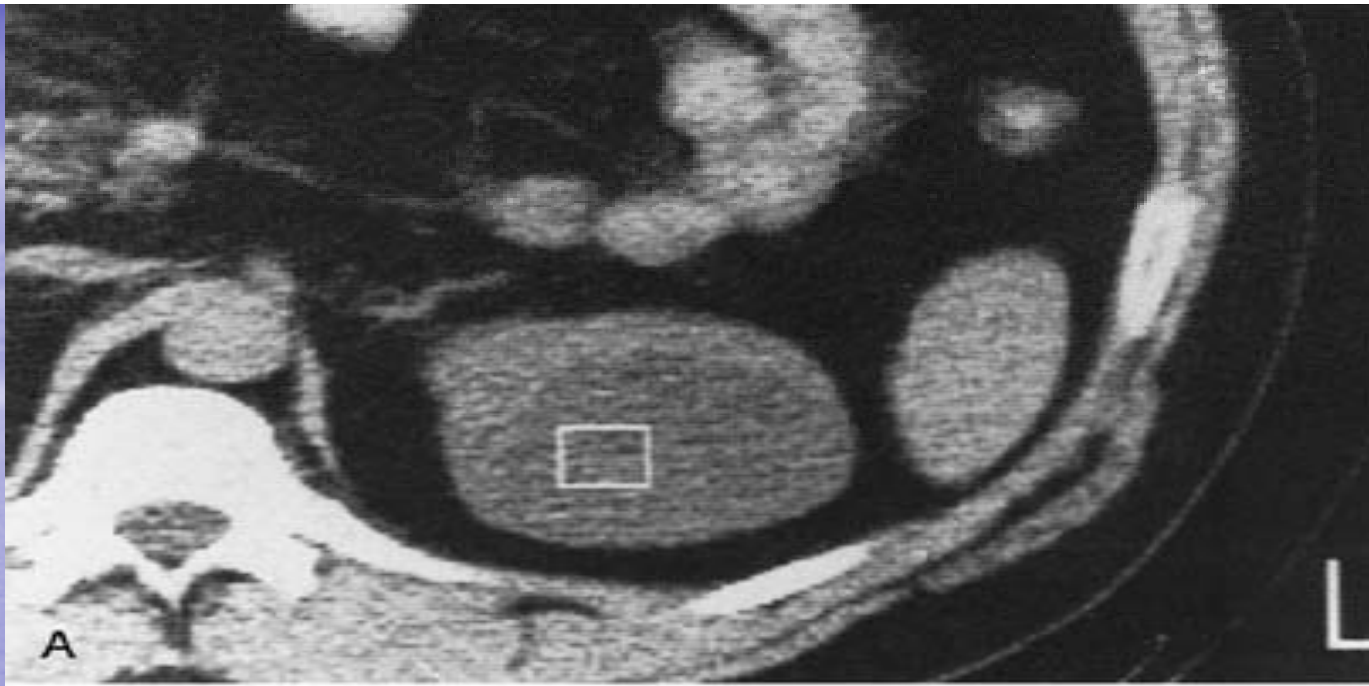

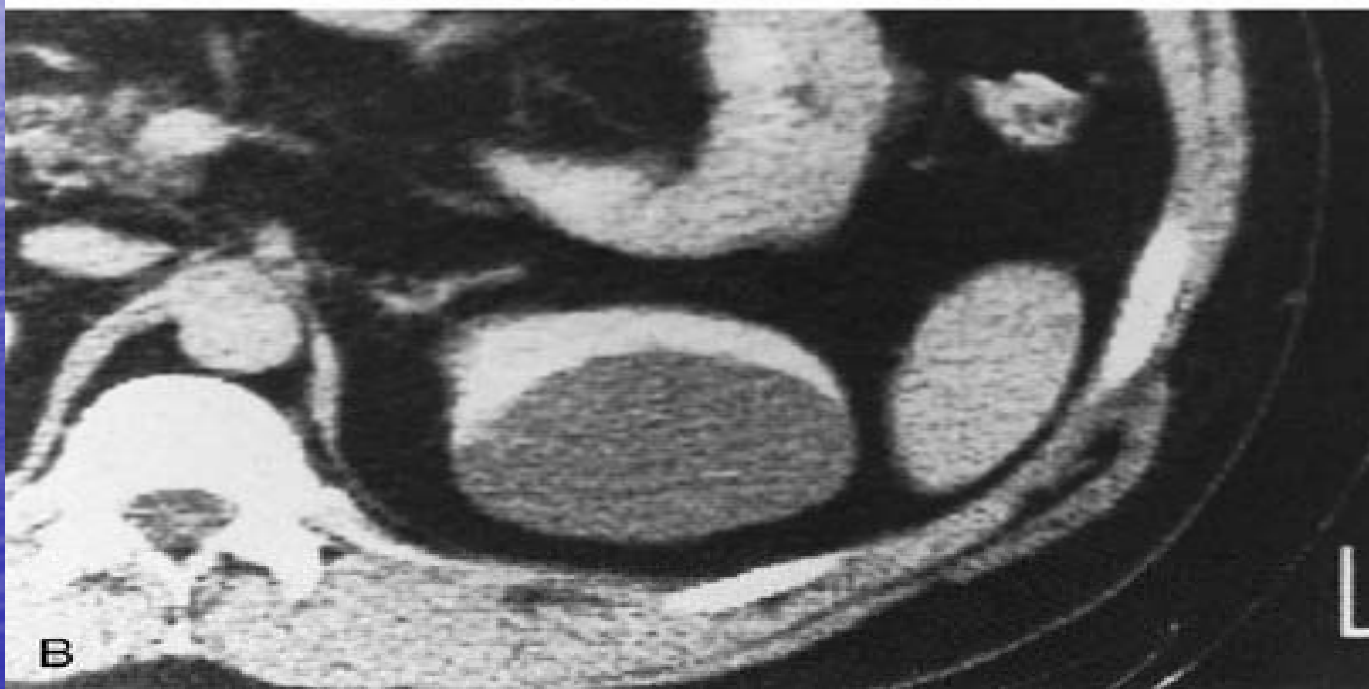

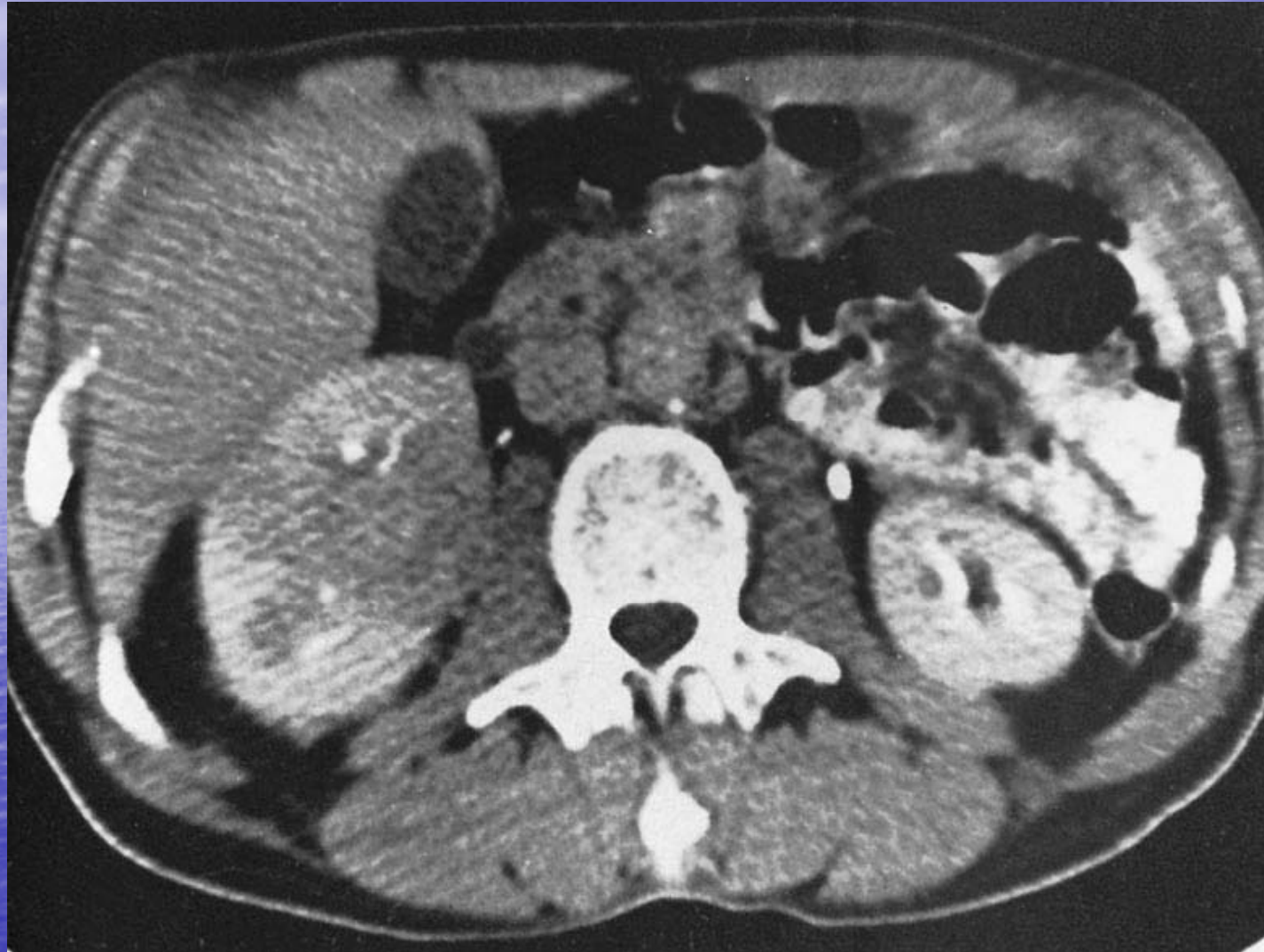

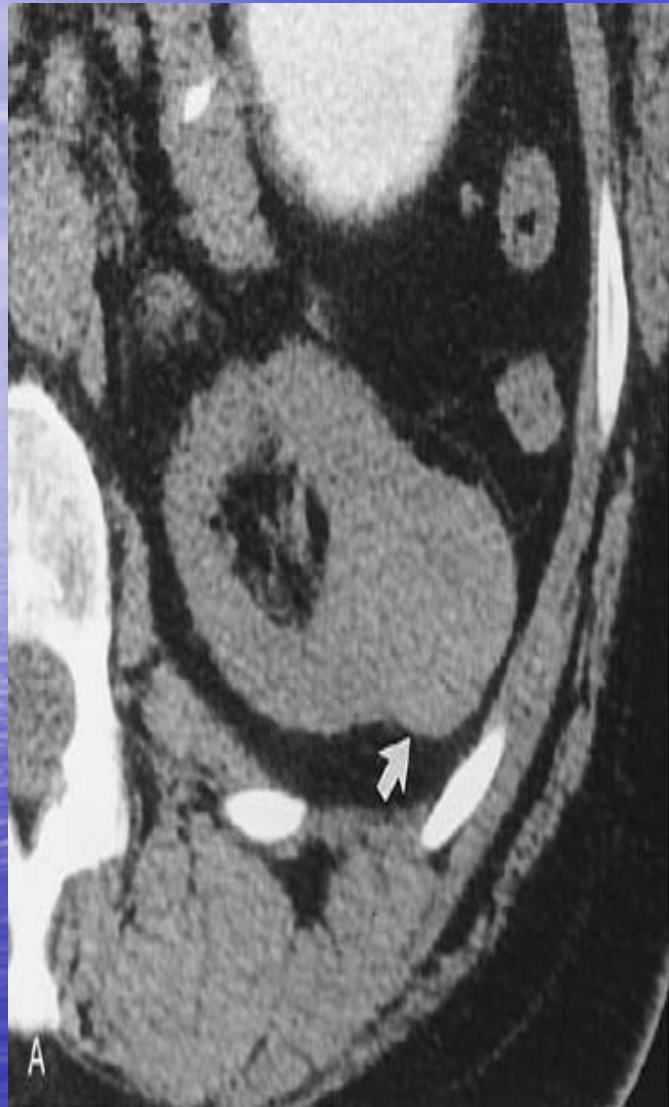

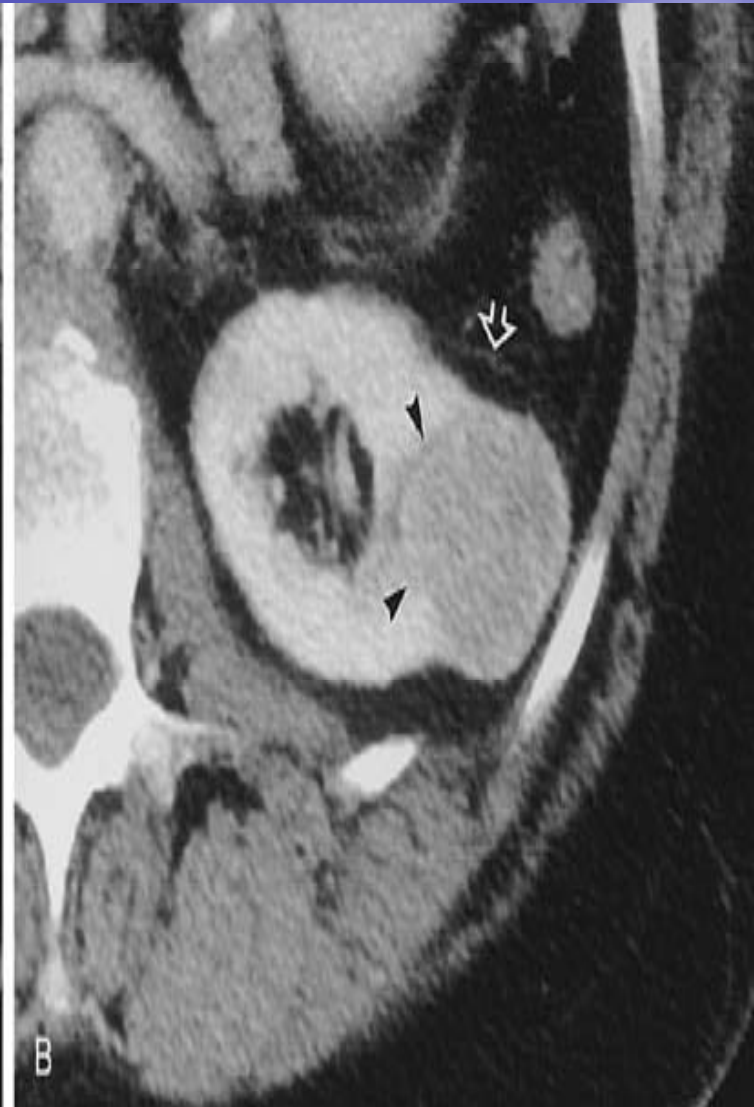

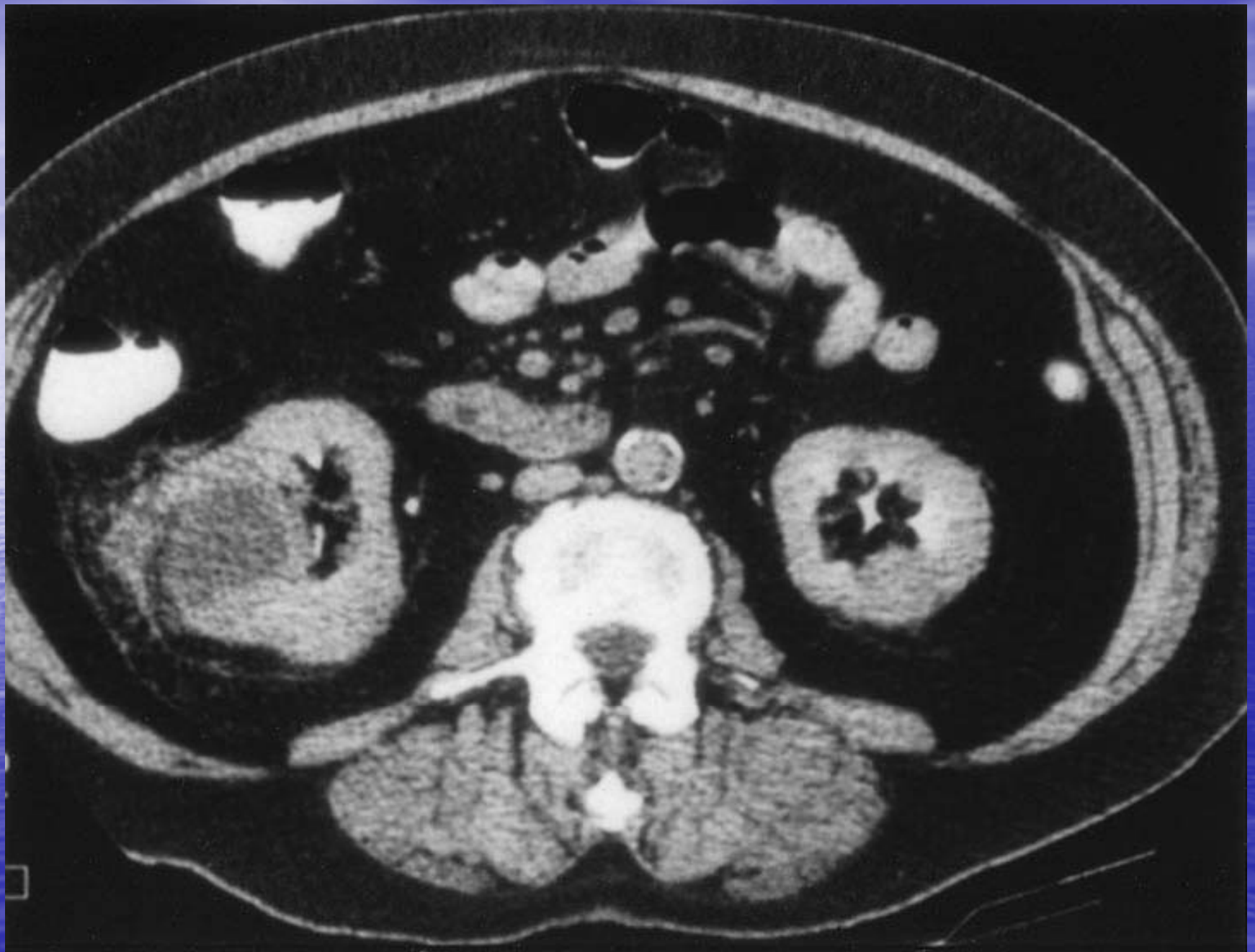

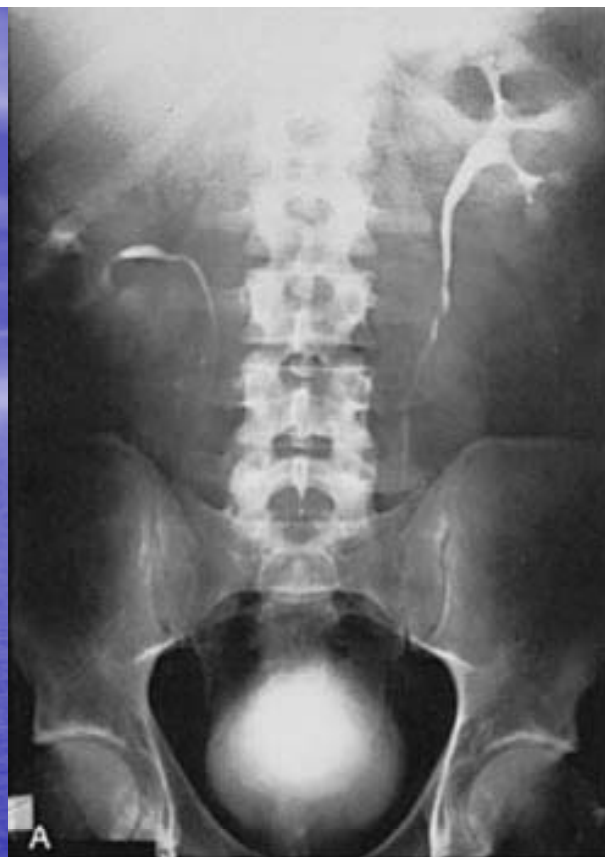

A



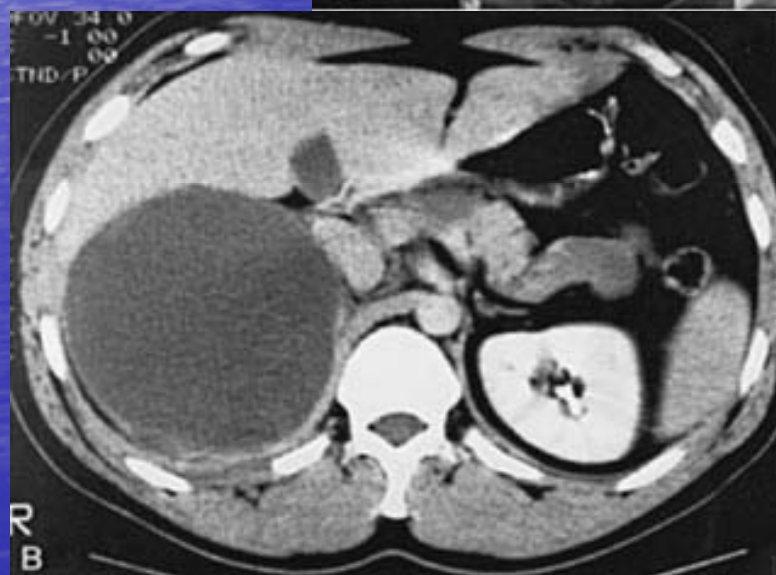

B



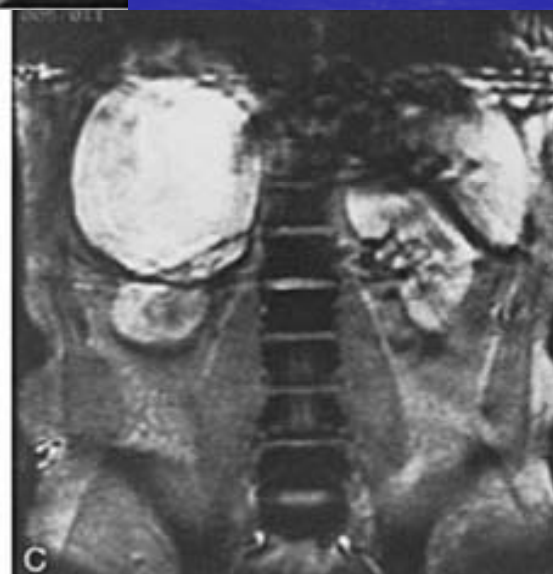

C

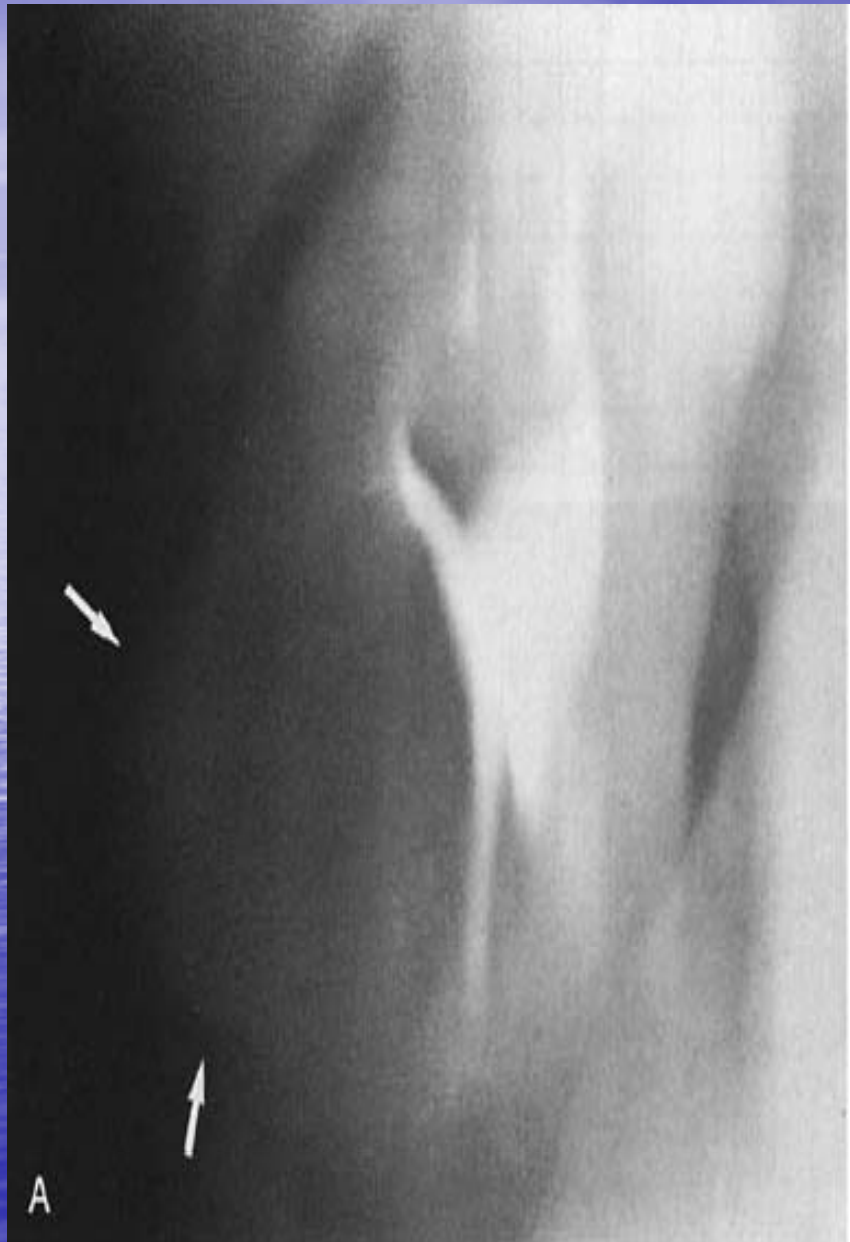

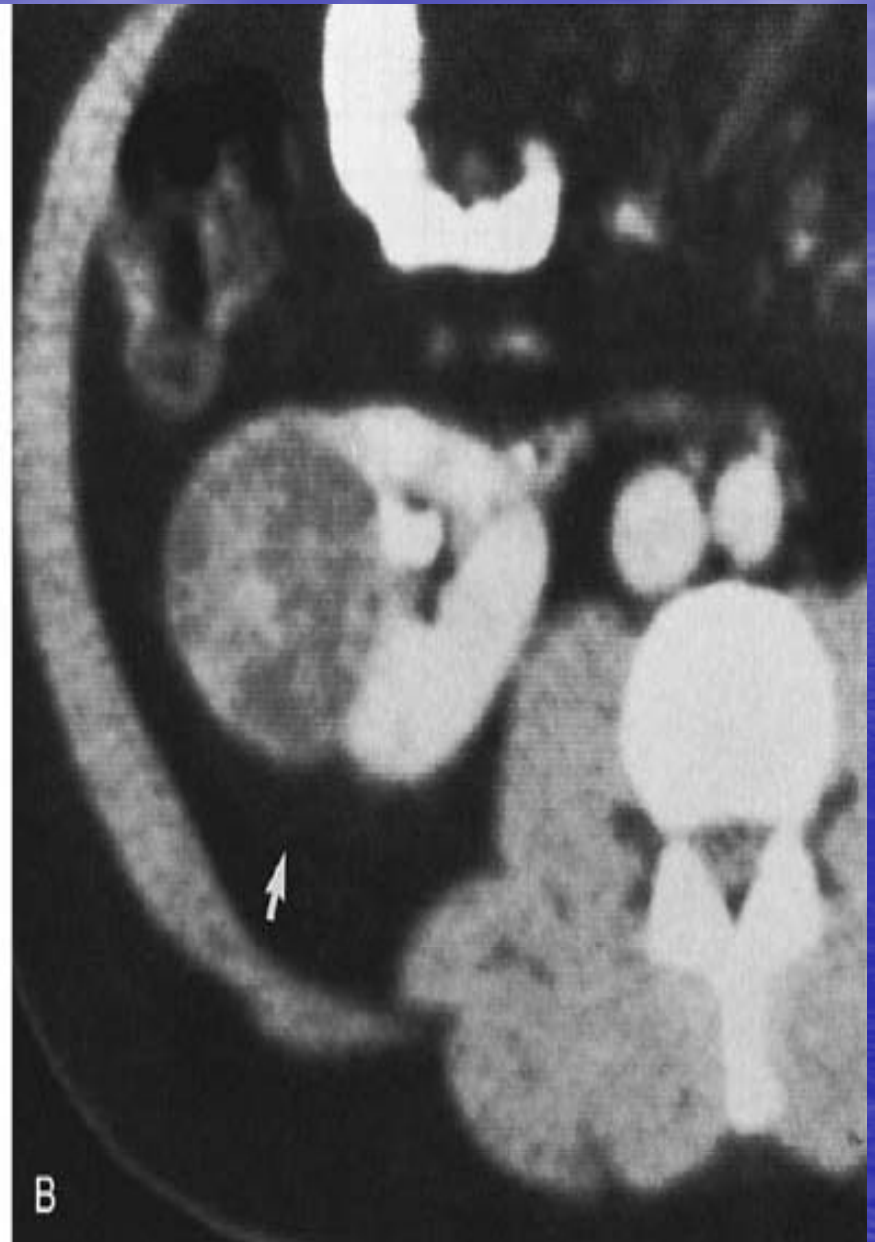

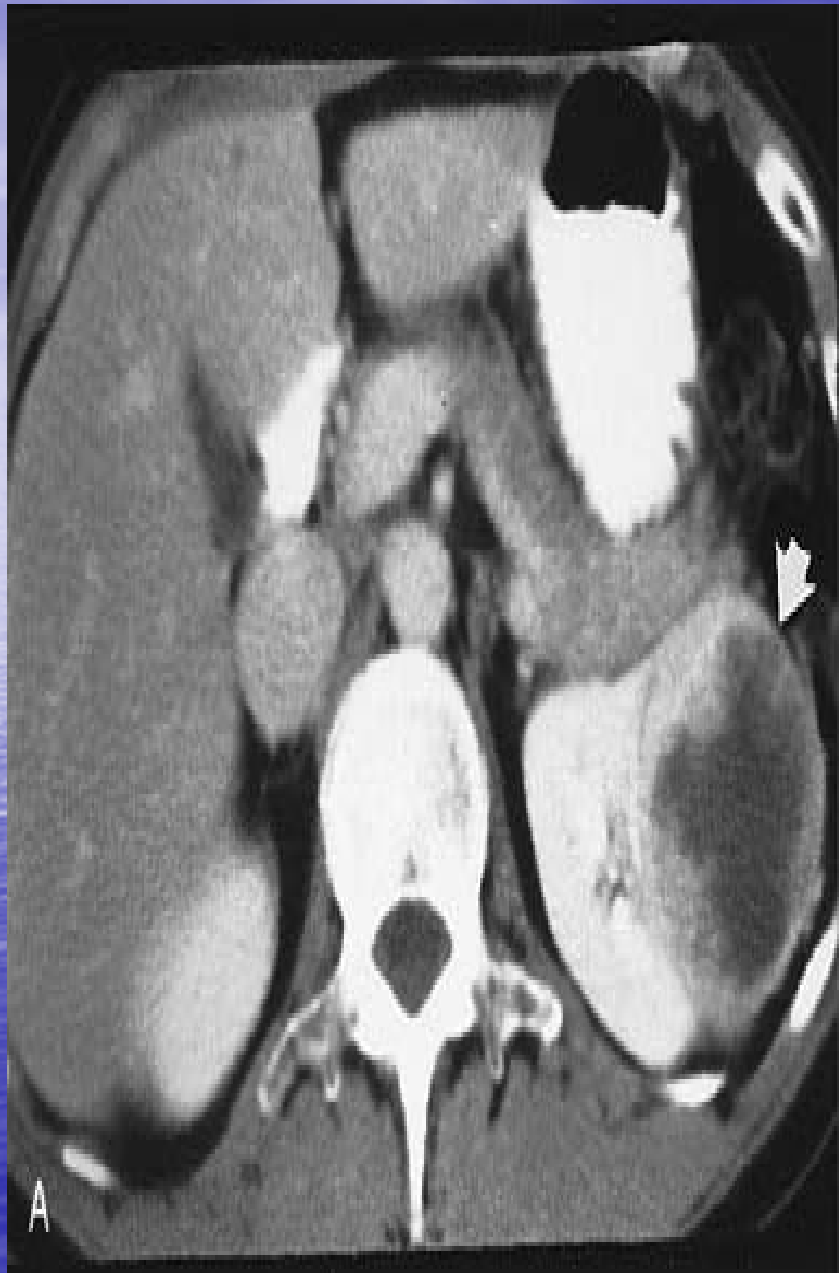

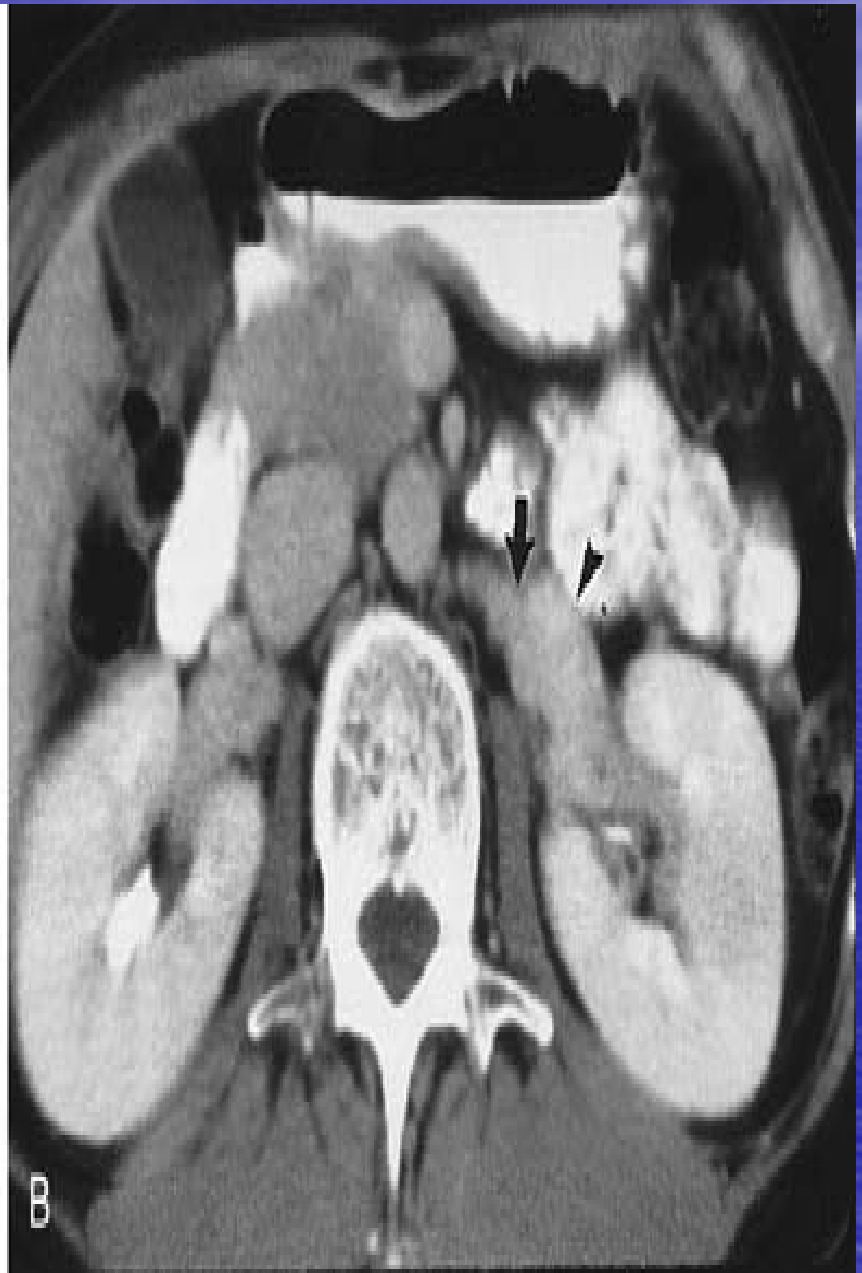

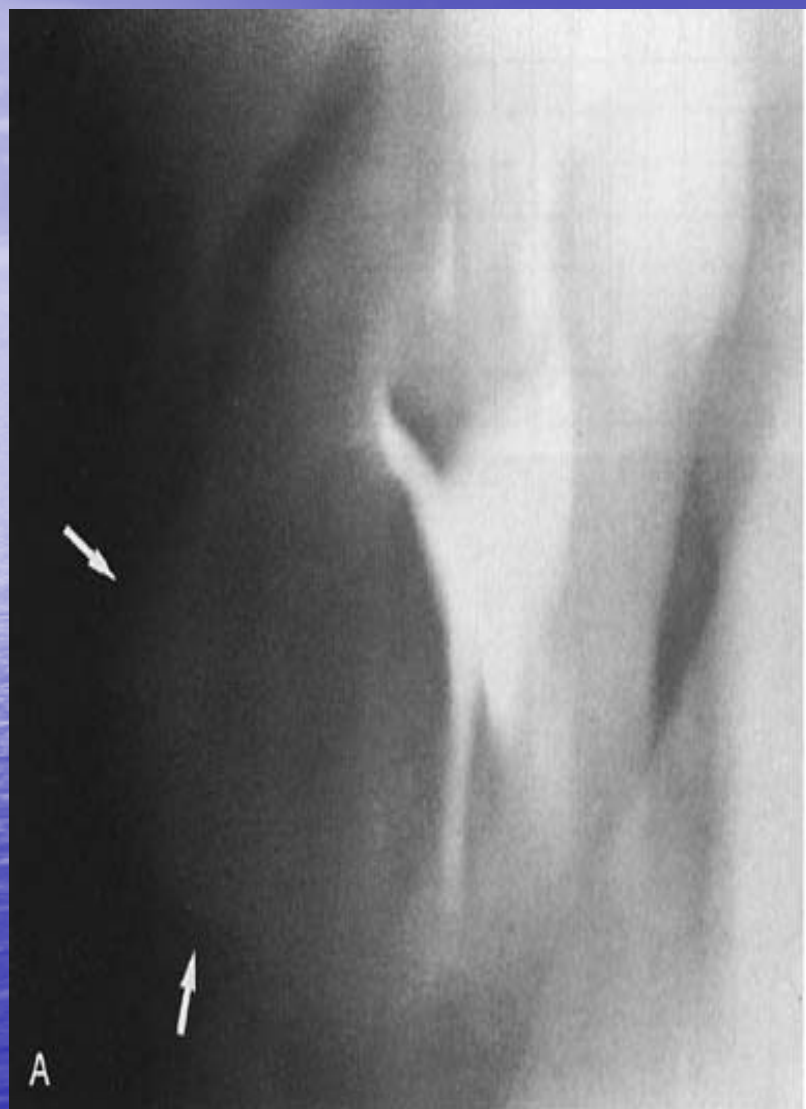

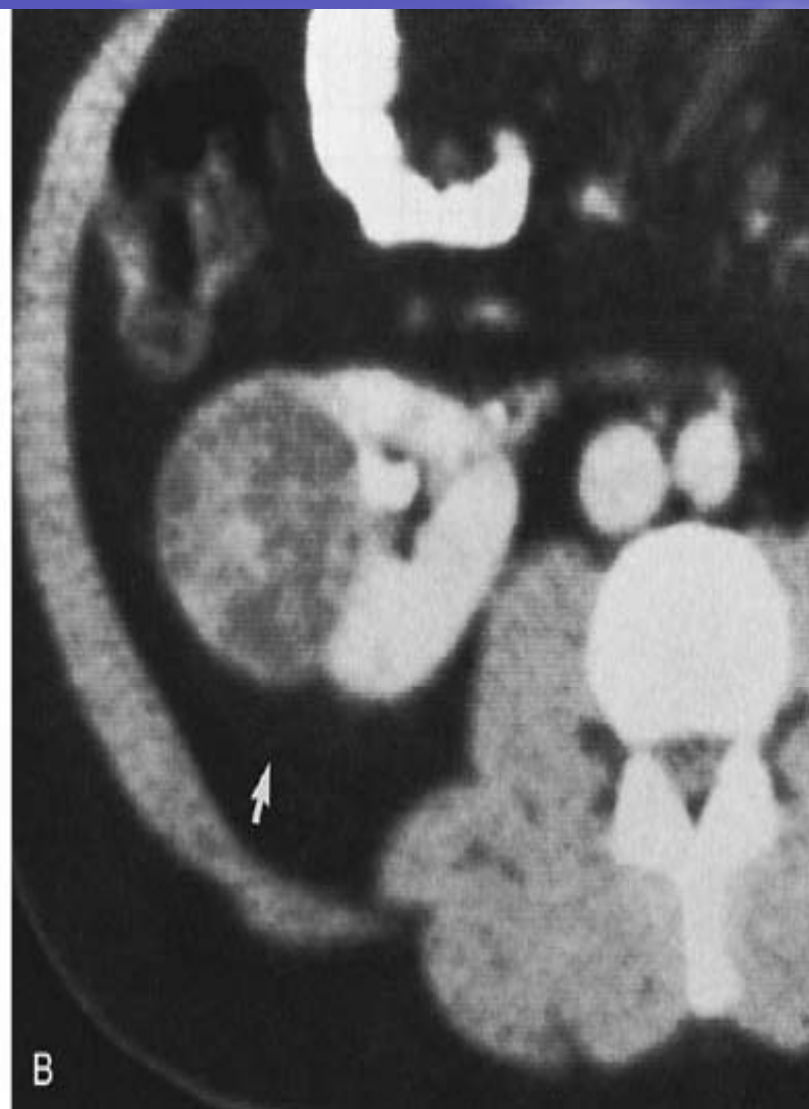

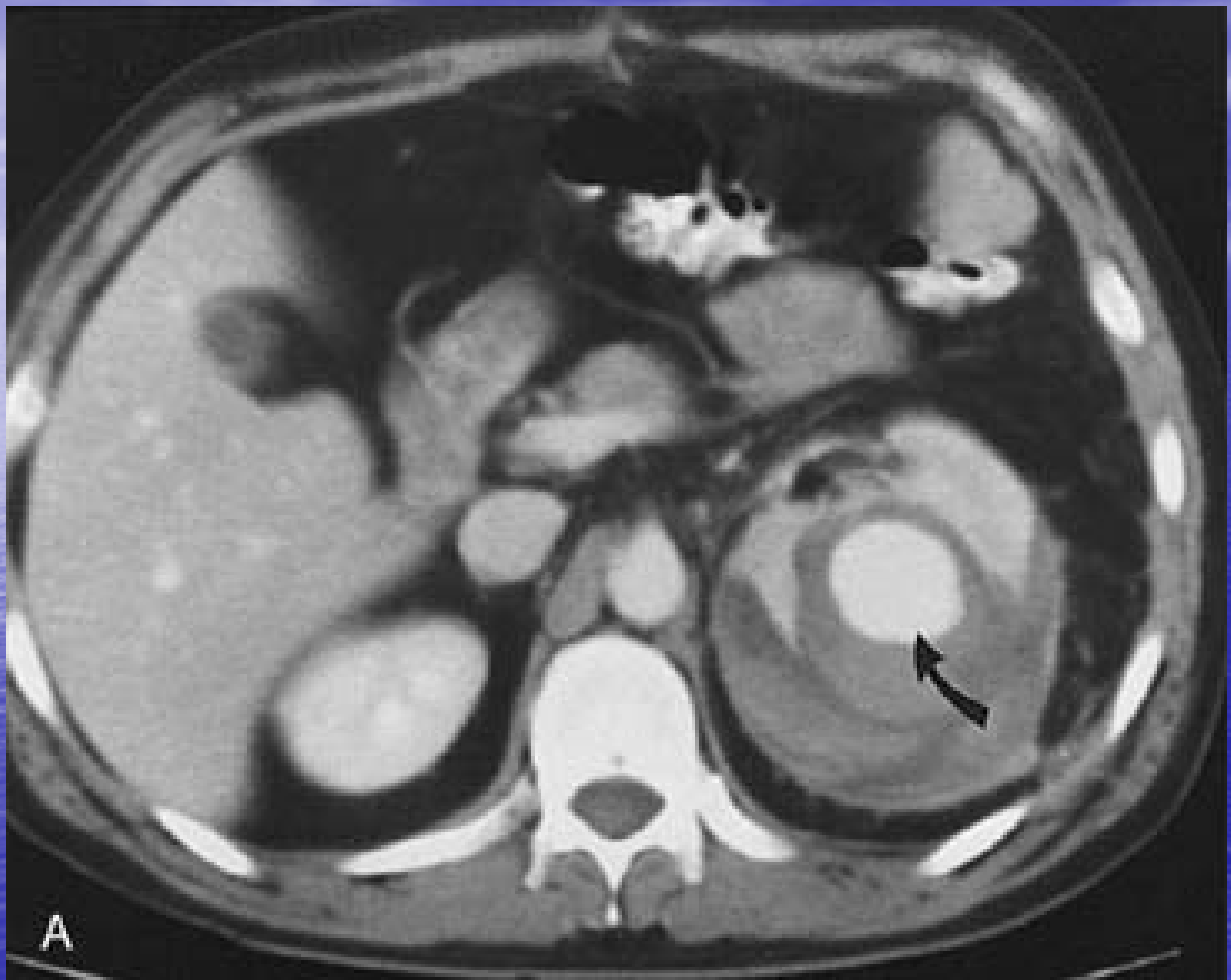

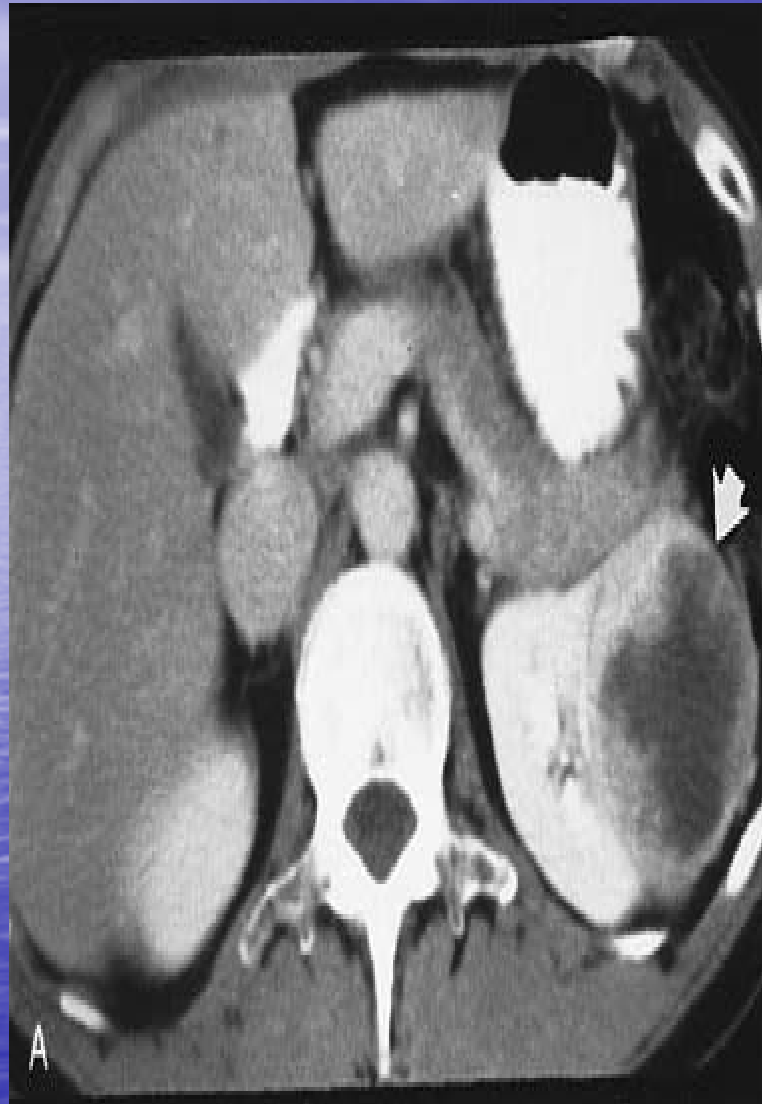

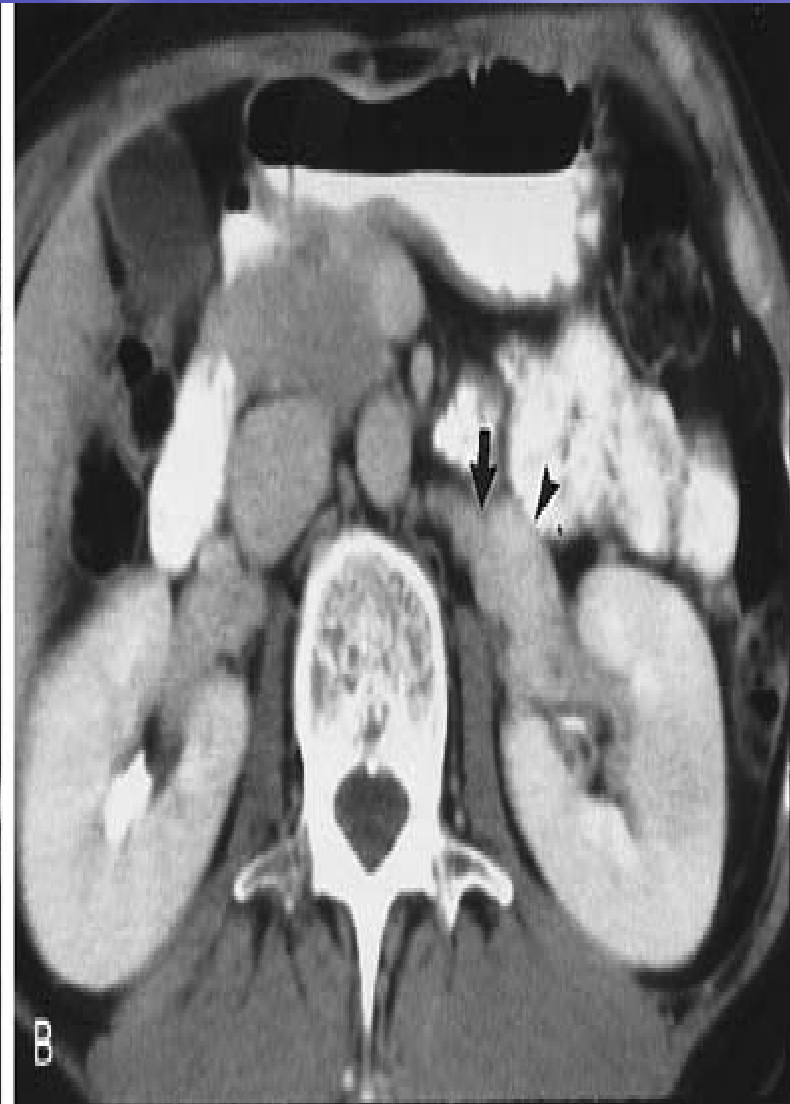

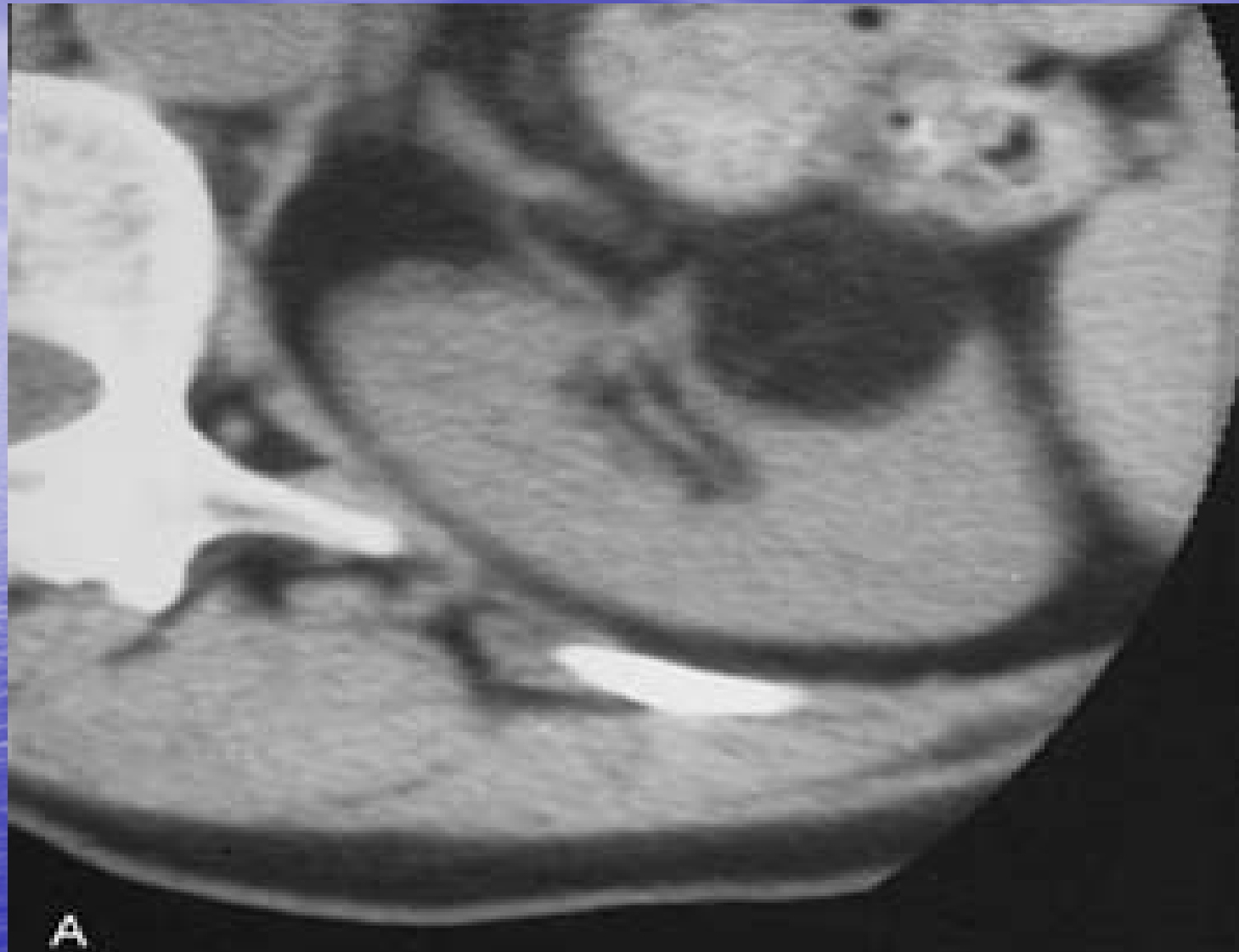

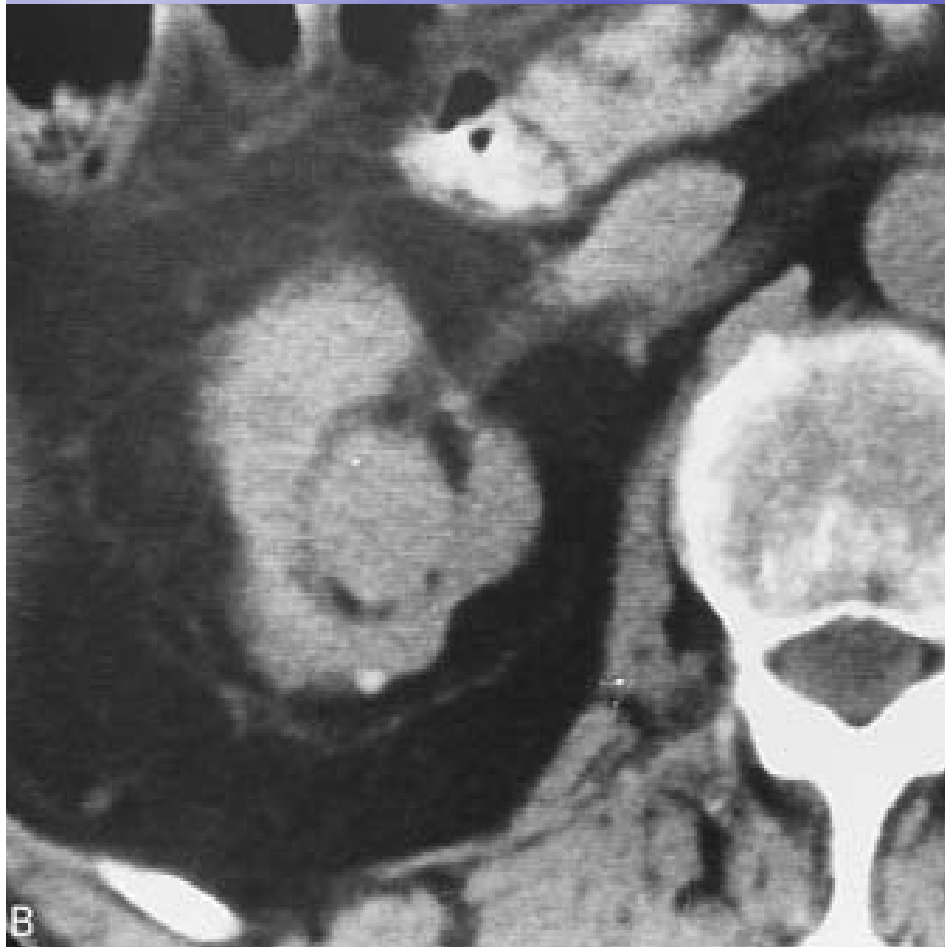

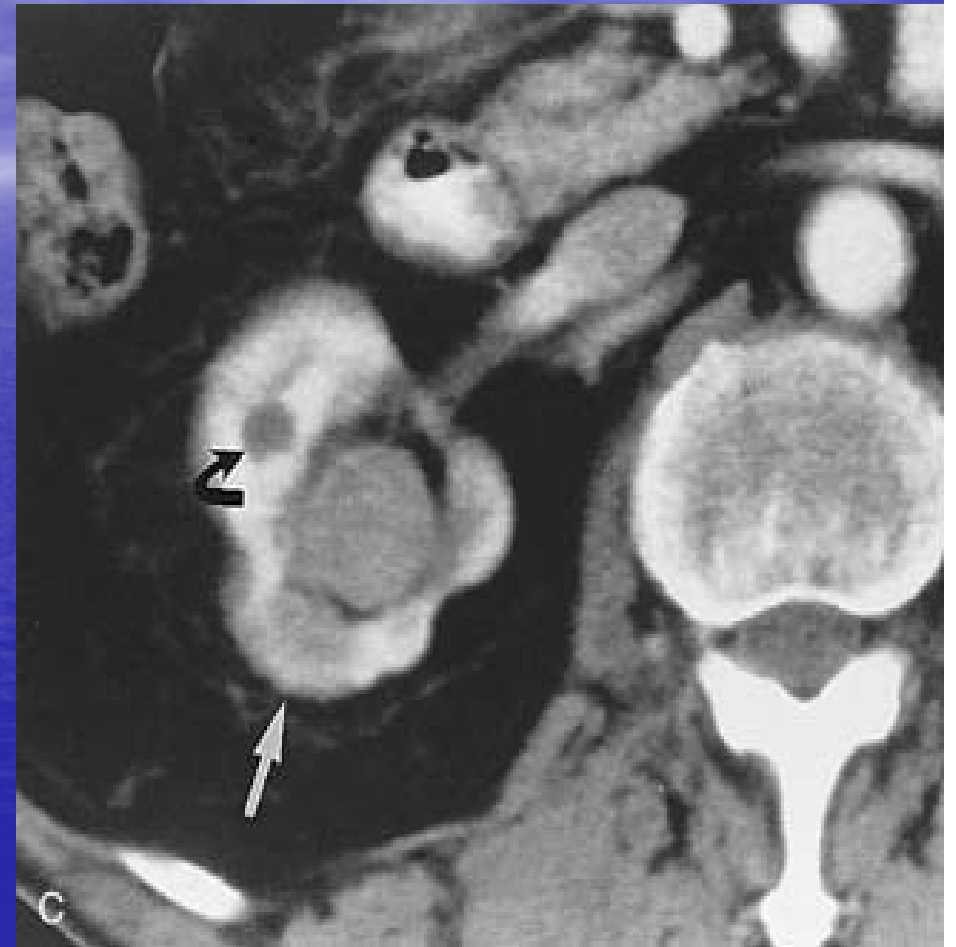

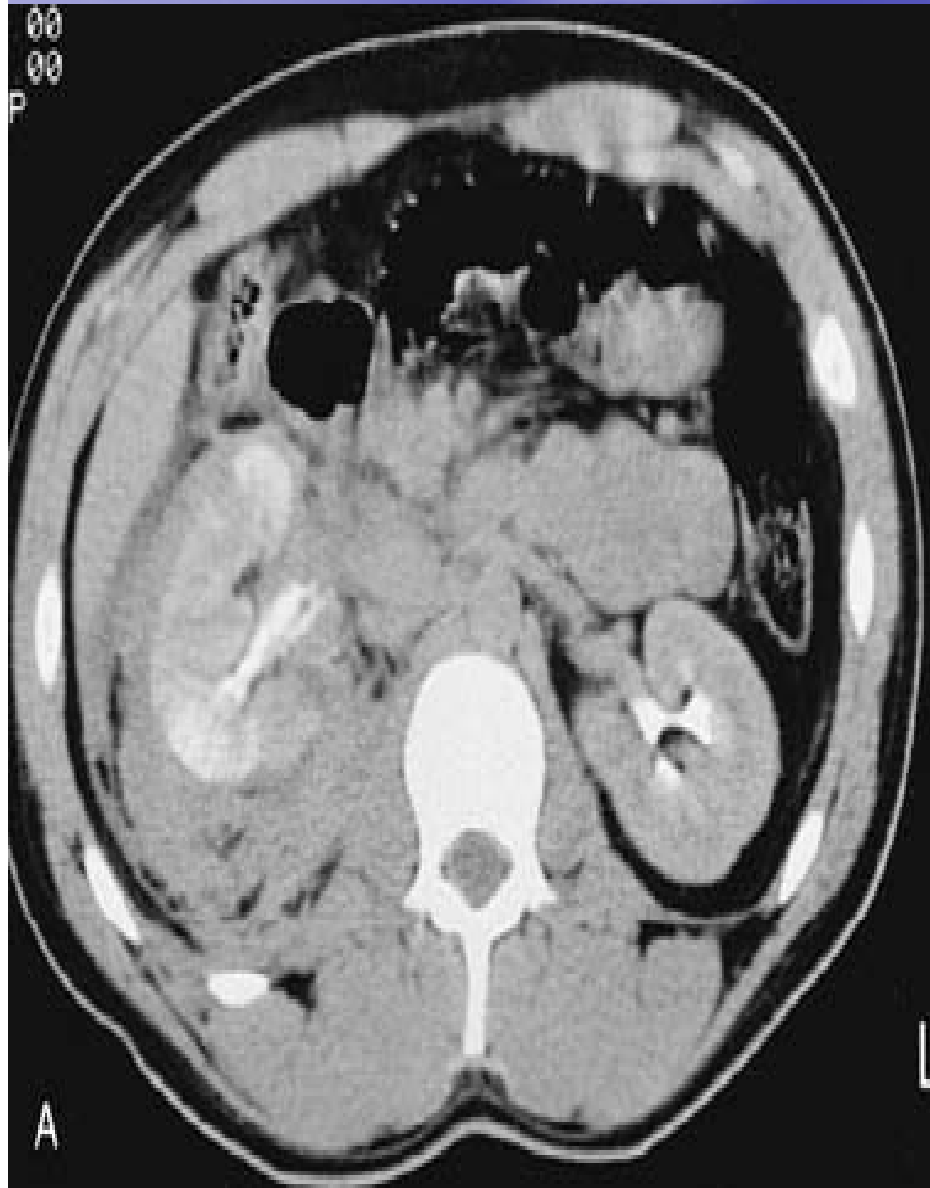

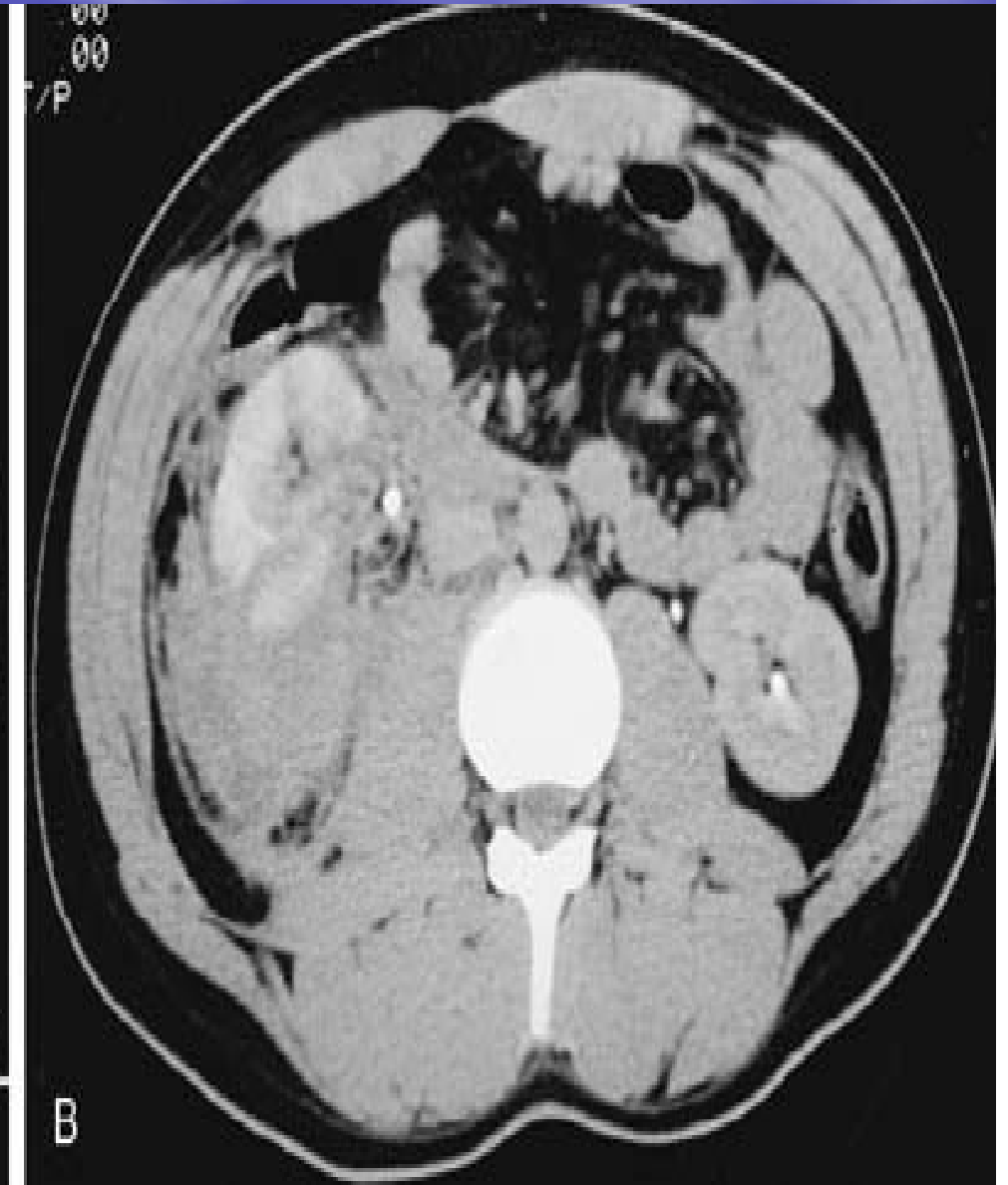

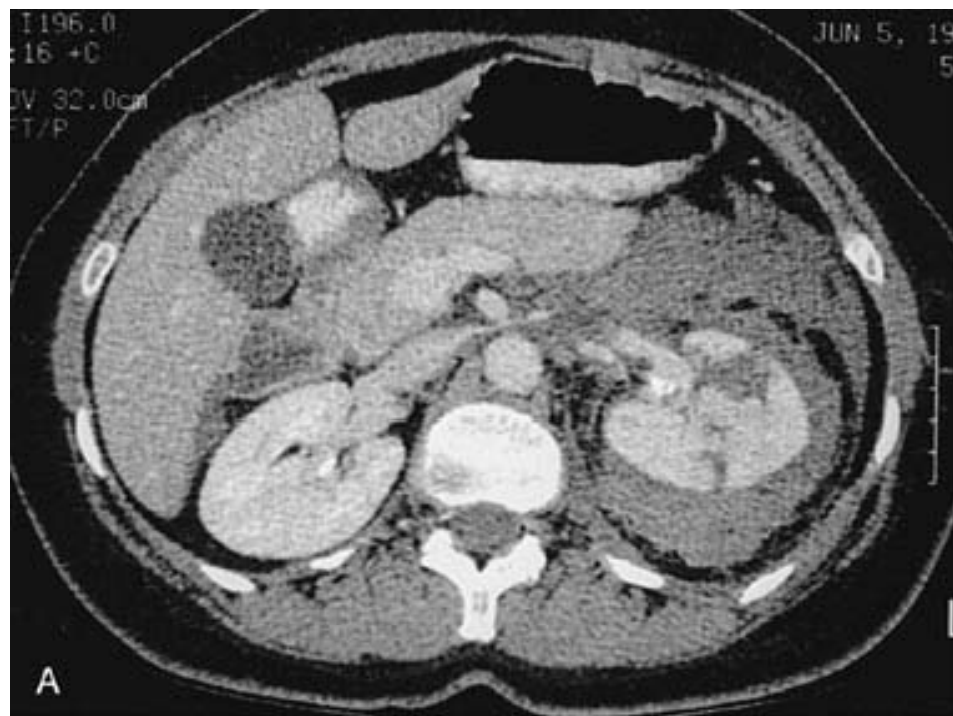

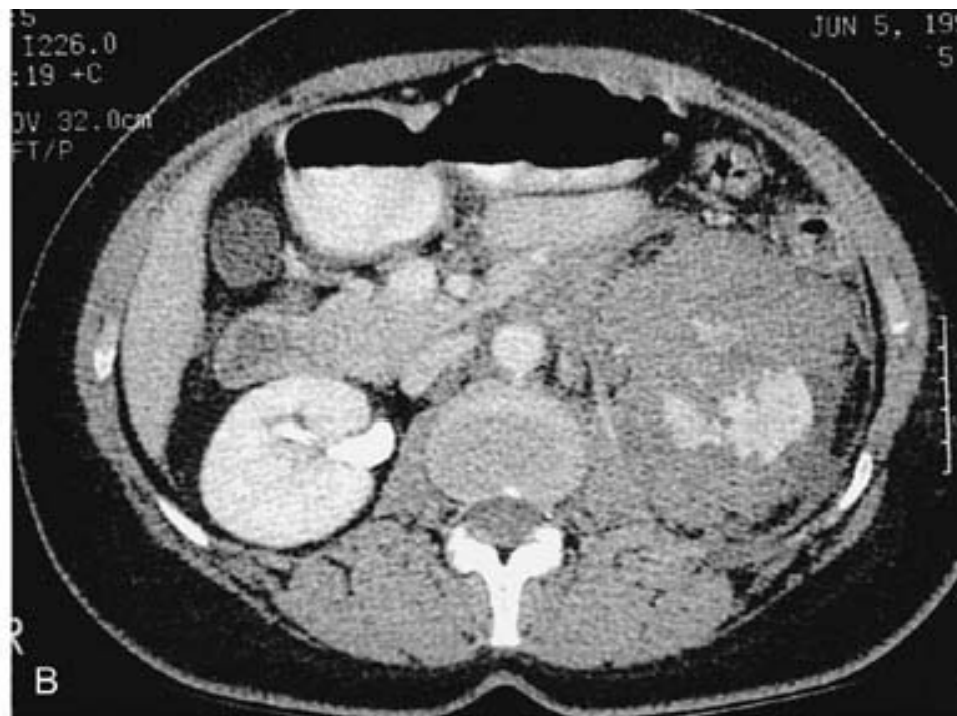

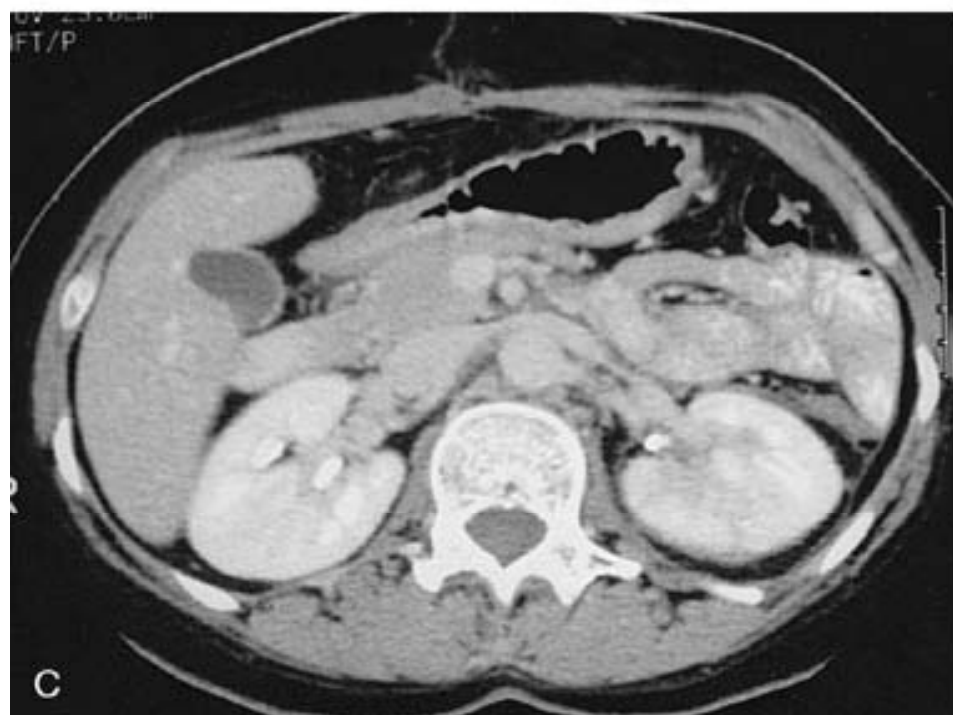

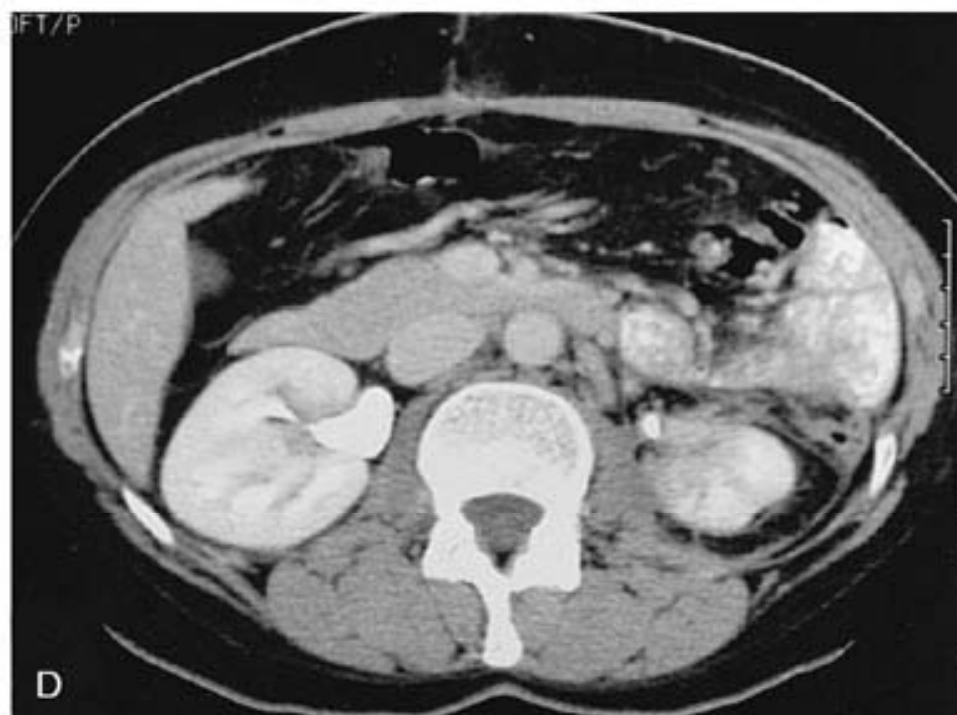

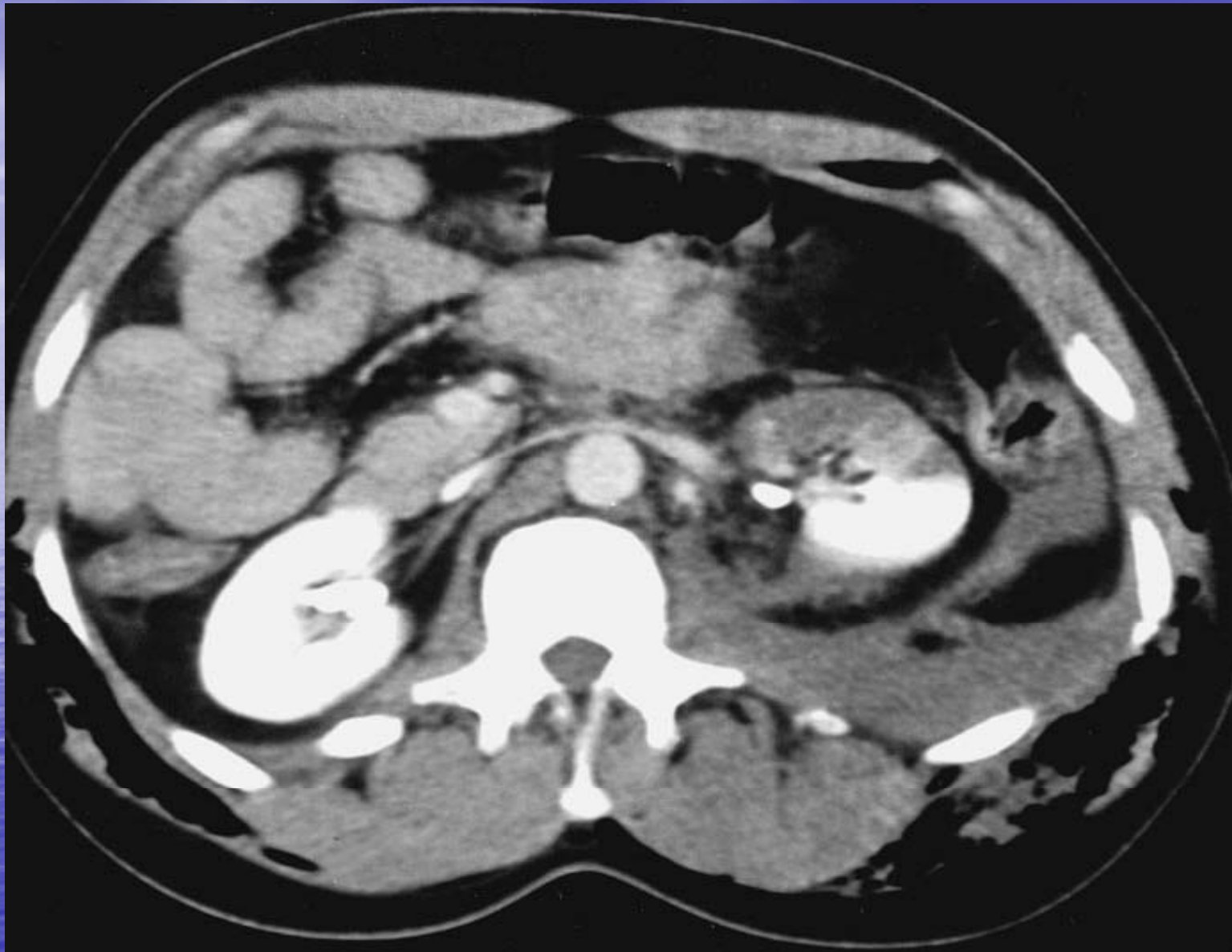

SEGMENTAL RENAL INFARCTION

FOV 34.0cm
SOFT



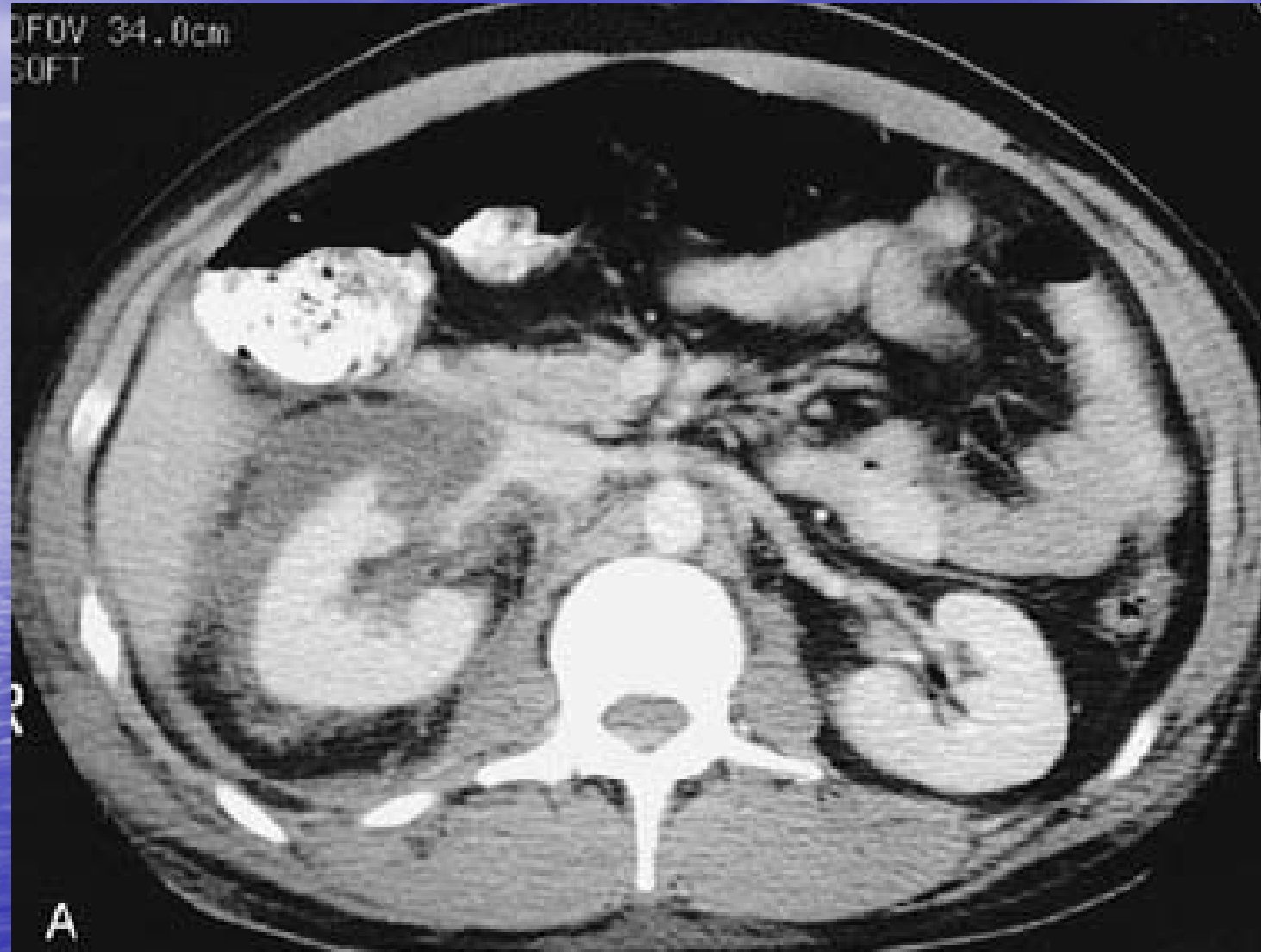

A





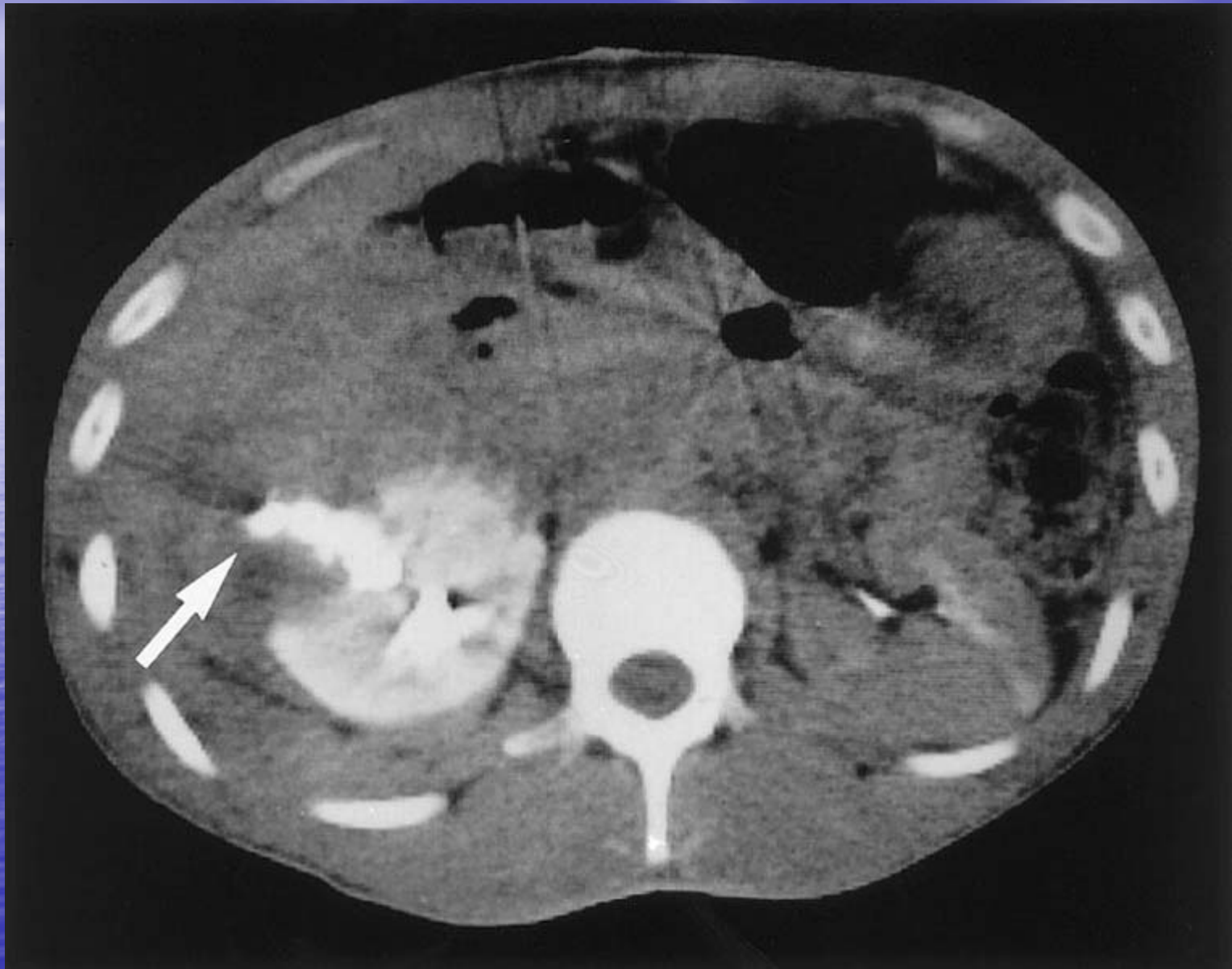

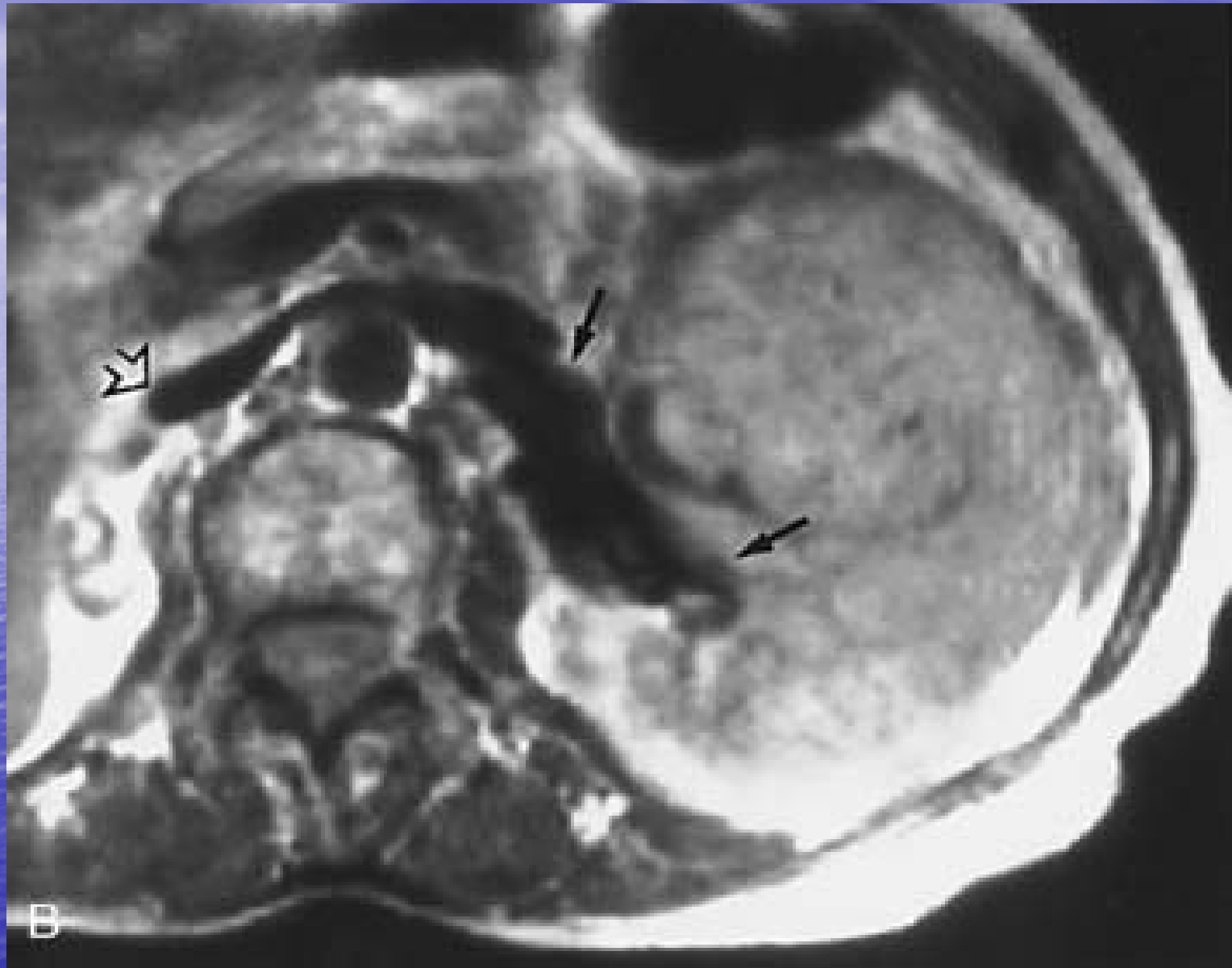

/99
40. 9+C



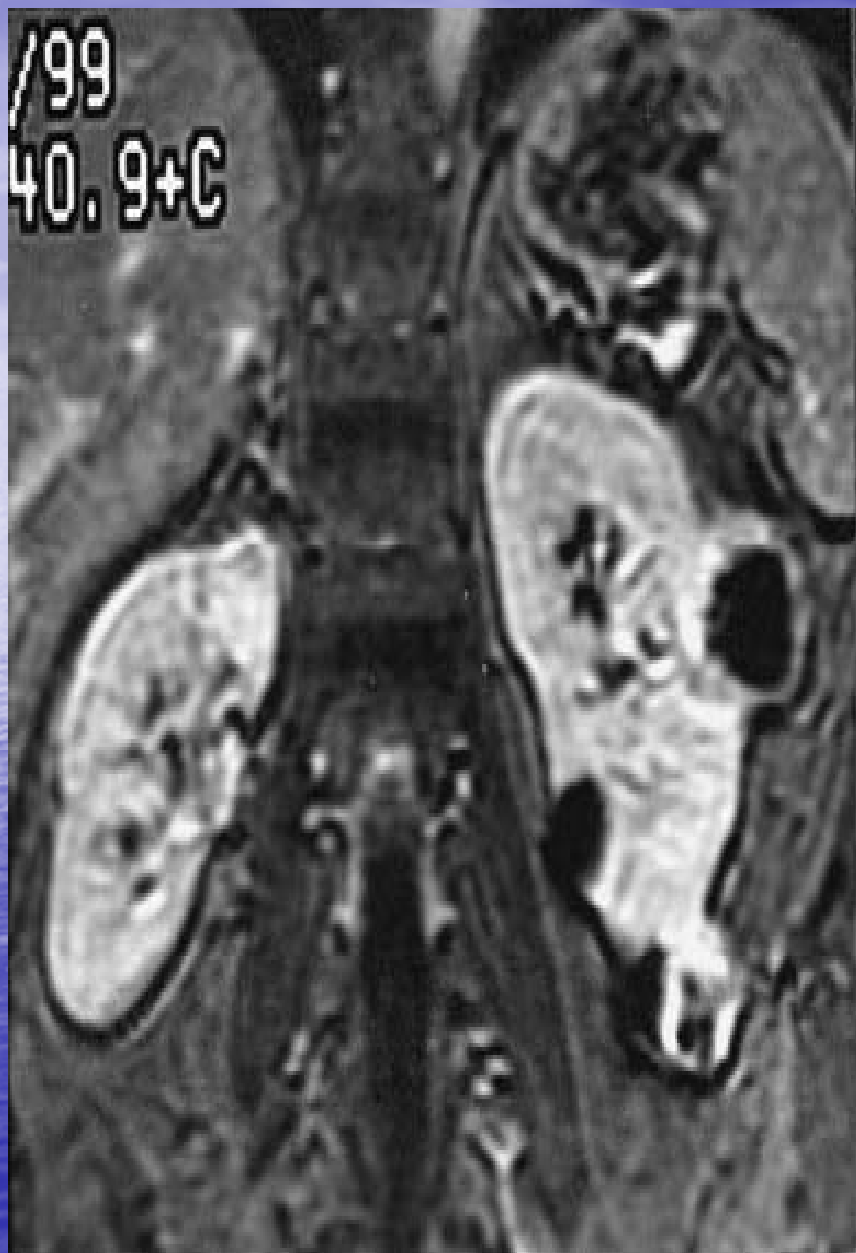

6/100
P37. 9+C

